

Review

Not peer-reviewed version

---

# Early Rectal Cancer: Advances in Diagnosis and Management Strategies

---

[Huda Mohammed Abdalrahman Mohammed](#) , [Hadeel Mohamed](#) , Nusyba Mohamed , [Rajat Sharma](#) , [Jayesh Sagar](#) \*

Posted Date: 3 January 2025

doi: 10.20944/preprints202501.0002.v1

Keywords: Early rectal cancer; local resection (LR); total mesorectal excision (TME); endoscopic mucosal resection (EMR); endoscopic submucosal dissection (ESD); transanal endoscopic microsurgery (TEM); transanal minimally invasive surgery (TAMIS); transanal endoscopic operations (TEO)



Preprints.org is a free multidisciplinary platform providing preprint service that is dedicated to making early versions of research outputs permanently available and citable. Preprints posted at Preprints.org appear in Web of Science, Crossref, Google Scholar, Scilit, Europe PMC.

Copyright: This open access article is published under a Creative Commons CC BY 4.0 license, which permit the free download, distribution, and reuse, provided that the author and preprint are cited in any reuse.

Review

# Early Rectal Cancer: Advances in Diagnosis and Management Strategies

Huda Mohammed <sup>1</sup>, Hadeel Mohamed <sup>2</sup>, Nusyba Mohamed <sup>1</sup>, Rajat Sharma <sup>1</sup> and Jayesh Sagar <sup>1,\*</sup>

<sup>1</sup> Surgery Department, Colorectal surgery, Luton and Dunstable Hospital, Bedfordshire, UK

<sup>2</sup> University of Khartoum, Khartoum, Sudan

\* Correspondence: Jayesh.Sagar@bedsft.nhs.uk. Tel: 07875104480

**Abstract:** Colorectal cancer (CRC) is the second most prevalent cause of cancer-related death and the third most common cancer globally. Early-stage rectal cancer is defined by lesions confined to the bowel wall, without extension beyond the submucosa in T1 or the muscularis propria in T2, with no indication of lymph node involvement or distant metastasis. The gold standard management of rectal cancer is total mesorectal excision (TME) however, it is linked to considerable risks, including genitourinary dysfunction, faecal incontinence, permanent stoma, and impaired quality of life. There is a rising interest in local resection and non-operative treatment of early RC for organ preservation. Local resection options include two types of transanal endoscopic surgery (TES); transanal endoscopic microsurgery (TEM), Transanal endoscopic operations (TEO) and transanal minimally invasive surgery (TAMIS), while the endoscopic resection includes endoscopic mucosal resection (EMR), underwater (UEMR) and endoscopic submucosal dissection (ESD). Although the oncological outcome of local resection of early rectal cancer is debatable in the current literature, there are some studies that showed comparable outcomes with radical surgery in selected patients. Use of adjuvant and neoadjuvant chemoradiotherapy in early rectal cancer management is also controversial in the literature, but a number of studies showed promising outcomes. This review focused on discussing variations in staging, diagnostic difficulties, management strategies, and outcomes with possible recommendations.

**Keywords:** Early rectal cancer; local resection (LR); total mesorectal excision (TME); endoscopic mucosal resection (EMR); and endoscopic submucosal dissection (ESD); transanal endoscopic microsurgery (TEM); transanal minimally invasive surgery (TAMIS); transanal endoscopic operations (TEO)

## 1. Introduction

Colorectal cancer (CRC) is the second most prevalent cause of cancer-related mortality and the third most common cancer globally [1]. Of about 1.8 million CRC cases that happen annually, 704,000 are discovered in the rectum [2]. After implementation of CRC screening programs, the rate of early-stage CRC detection has increased dramatically from 5% to 17% [3,4]. A study utilizing data from the United States Surveillance, Epidemiology, and End Results program found that while CRC incidence is declining by 3.1% annually in individuals over 50 years old, the incidence of early-onset CRC in patients aged below 50 years is rising by 1.4% per year for unclear reason. [5,6]. Inequities in rectal cancer (RC) incidence and outcomes are evident within the early-onset population with Black and Hispanic individuals experience higher rates of the disease compared to other groups [7,8]. Furthermore, younger patients are more likely to present with aggressive forms of RC and might require emergency surgical interventions but despite these challenges, patients with early onset RC often achieve comparable surgical outcomes to late onset patients [5,7].

Early-stage rectal cancer is any malignant lesions that remain confined to mucosa, submucosa and muscularis propria [9]. Colorectal adenomas can transform into carcinoma based on the

histopathological type of adenoma. Incidence of transformation into invasive carcinoma is reported in up to 30% of villous adenomas but in only about 4% of tubular adenomas [10].

The standard treatment model is radical surgery but often led to high rates of permanent stomas and a wide range of morbidities [11,12]. The management of rectal cancer has considerably evolved by incorporating neoadjuvant chemoradiotherapies and focusing on organ-preservation approaches including surgical and non-surgical options for curative treatment of rectal cancer [11,13].

Although the introduction of local excision has provided alternative management option for early rectal cancer, local and nodal recurrence after such excision has always been a concern [14,15].

This review focused on discussing variations in staging, diagnostic difficulties, management strategies, and outcomes with possible recommendations.

## 2. Staging of Rectal Cancer

Before defining early rectal cancer, it is important to define the rectal lesion. According to American Society of Colon and Rectal Surgeon and European Society of Medical Oncology (ESMO) guidelines a rectal lesion is identified as lesion located within 15 cm of the anal verge in rigid sigmoidoscopy [16,17]. In Japan, the rectum is primarily divided into two sections: above and below the peritoneal reflection with the upper boundary of the rectum above the peritoneal reflection started at the lower margin of the second sacral vertebra [5].

In Western countries early-stage rectal cancer is lesions that confined to the bowel wall, with invasion limited to submucosa in T1 and muscularis propria in T2 without lymph node involvement N0 or distant metastasis M0 [14] however according to Japanese classification, early carcinomas are Tis and T1[18]. Approximately 10–15% of all T1 CRC already present with lymph node metastases at the time of diagnosis. Among these, pedunculated T1 CRC have a lower risk of lymph node involvement (3–7%) compared to sessile lesions, which carry a risk as high as 28% [19,20].

Presence of adenocarcinoma in polyp is classified as part of early CRC cancer. Haggitt's classification is a system used to classify the pedunculated polyp cancer based upon the extent of invasion by cancer cells of the stalk of polyp and is divided into five levels[21]. Table 1 and figure 1 show Haggitt classification.

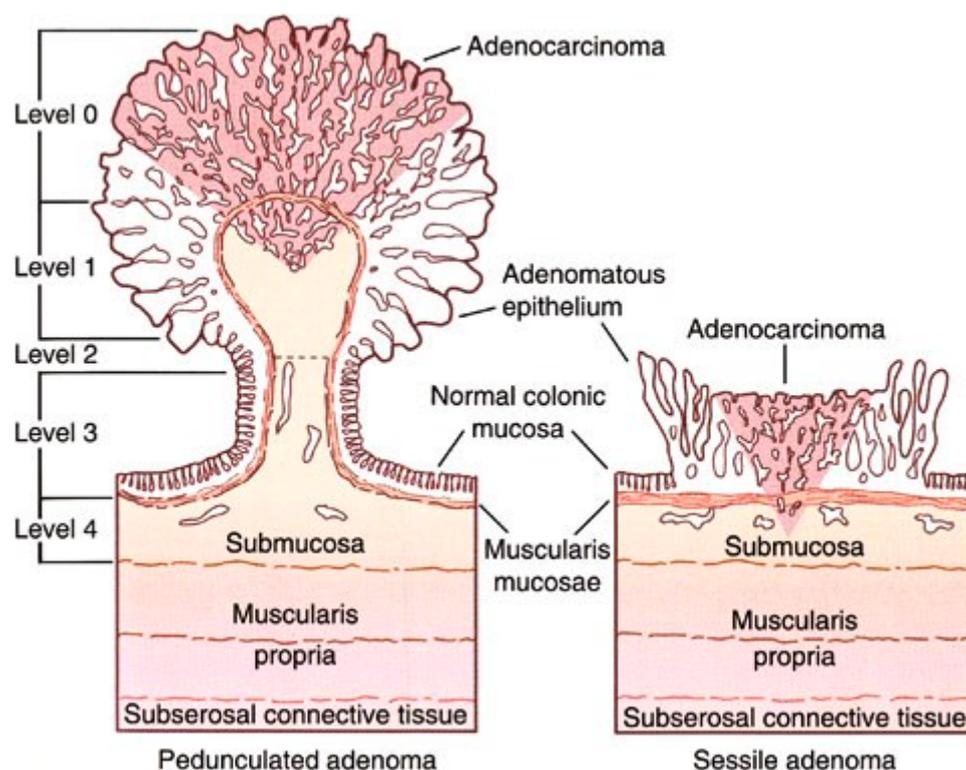

Figure 1. Haggitt classification.

Table 1. Haggitt classification.

Level	Depth of invasion
-------	-------------------

<b>Level 0</b>	Carcinoma invade the mucosae (carcinoma-in-situ or intramucosal carcinoma).
<b>Level 1</b>	Carcinoma invades through the muscularis mucosae into the submucosa but is limited to the head of the polyp.
<b>Level 2</b>	Carcinoma invades the level of the neck of the polyp (junction between the head and stalk).
<b>Level 3</b>	Carcinoma invades any part of the stalk.
<b>Level 4</b>	Carcinoma invades into the submucosa of the bowel wall below the stalk of the polyp but above the muscularis propria.

The Kikuchi classification is another classification system categorizes non-pedunculated lesions based on submucosal invasion depth, subdividing the submucosa into three distinct layers. Up to the upper third of submucosa (sm1), up to the middle third of submucosa (sm2) and up to the lower third of submucosa (sm3) [22,23]. Although it may not be the real reflection, ESMO correspondences Haggitt's levels 1-3 to sm1 and level 4 to sm1 – 3. Assessment of the level of invasion with other prognostic factors are helpful in deciding further management following local excision [16,24]



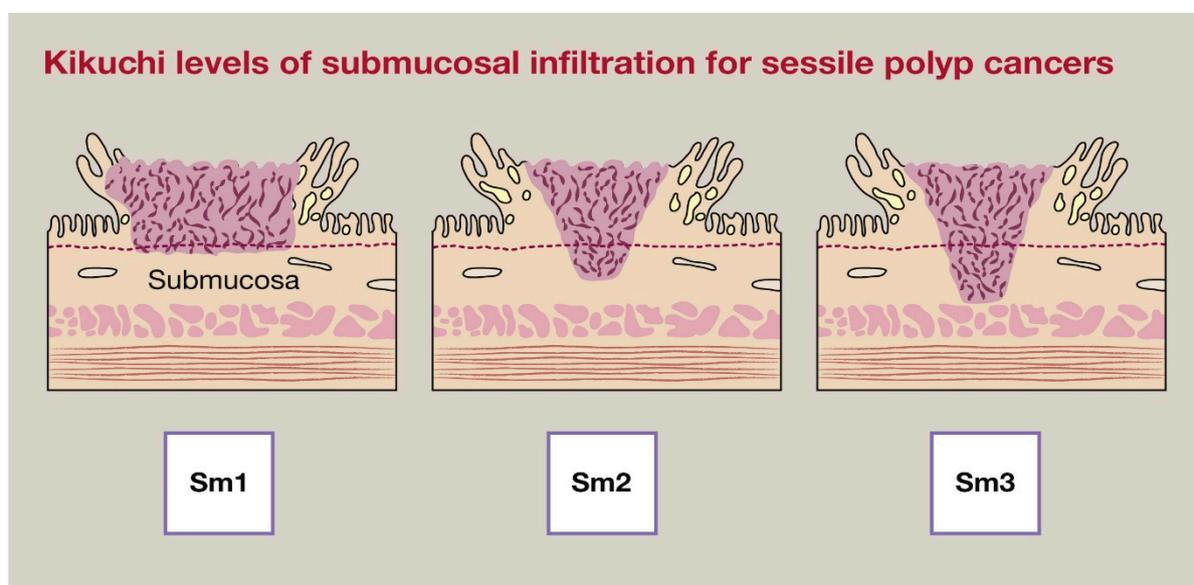

**Figure 2.** Kikuchi classification.

### 3. Oncological Predictive Factors

Lymphovascular invasion, tumor budding, depth of invasion, high tumor grade, polypoid growth pattern and location of tumor in the rectum were associated with lymph nodes involvement. [25]

Lymphovascular infiltration refers to the presence of malignant cells within submucosal lymph vessels or blood vessels. Specifically, when tumor cells invade the submucosal lymphatic vessels (L1), this has been recognized as a crucial independent predictor for the likelihood of lymph node metastases in early CRC and plays a significant role in assessing prognosis [13,19]. Notably, a positive lymphatic status is associated with a 20% risk of lymph node metastases [26].

The relationship between tumor size and lymph node involvement is debated in literature. Some studies suggest that rectal cancers in the distal third of the rectum exhibit higher susceptibility to lymph node metastasis. [27,28] but others considered it as a significant factor in lateral pelvic lymph node metastasis [29,30]. Additionally, research has shown that early-stage rectal cancers located in the lower third of the rectum have a significantly higher risk of lymph node positivity [25,30].

Haggitt's level 4 tumors are also linked to high risk of lymph node involvement whereas in cases of sessile tumor growths, the incidence of lymph node involvement varies as it ranges from 1% - 2% for Sm1 lesions, 8% for Sm2 lesions, and 23% for Sm3 lesions [4,30].

To determine further treatment after local resection of early rectal cancer, it is crucial to classify the resected specimen into either low risk or high-risk categories. A low-risk tumor is defined by grade G1 or G2 tumor budding, no lymphatic invasion, and a size under 3 cm in the rectum. In contrast, high-risk tumors include those with grade G3 or G4, lymphatic invasion, or a size exceeding 3 cm in the rectum [19,31]. This classification is significant, as the likelihood of lymph node metastasis in the low-risk group is 1% or less, compared to up to 23% in the high-risk group [20].

## 4. Diagnostic Investigations

### 4.1. Endoscopy

Endoscopists use optical assessment to determine the likelihood of achieving a curative endoscopic resection of a lesion. Factors such as size, bleeding, granularity, and the non-lifting sign, along with the Paris classification system, should be considered in the evaluation of polyps [32]. Multiple techniques have been introduced to improve the detection of T1 tumours and those with deep submucosal invasion like magnifying endoscopy, chromoendoscopy, and narrow-band imaging (NBI). However, despite advancements in endoscopic staging, studies indicate that invasive growth may still go undetected during endoscopic evaluations [33].

### 4.2. Magnetic Resonance Imaging (MRI)

Magnetic resonance imaging (MRI) is the standard imaging modalities for locoregional staging of rectal cancer. It facilitates comprehensive pelvic visualization, enabling precise assessment of the circumferential resection margin and other key prognostic indicators [34–36]. MRI has been reported to over stage T1 substage up to 54.7% of patient with T1 rectal cancer [32,37]; however, the current development in high-resolution MRI has been reported to be more efficient in distinguishing T stages. This may offer better management of early rectal cancer by helping in selecting the appropriate excision methods including organ preservation [38,39].

### 4.3. Endorectal Ultrasound Scan (EUS)

Endorectal ultrasound has been reported to be the preferred method for differentiation between early-stage rectal tumors, specifically T1 and T2 classifications hence its diagnostic precision exceeds that of MRI [34,40]. EUS yields favourable outcomes; however, its effectiveness is limited by a decrease in resolution at greater depths and challenges related to stenotic and bulky rectal tumours as well as its unavailability in some centres and it is operator dependant [36].

According to Detering et al., adding EUS to MRI in clinical staging reduces overstaging in early rectal cancer, despite this overstaging percentage can still reach 31% [37].

### 4.4. CT Scan

CT scans of the chest, abdomen, and pelvis are routinely used for CRC stag alongside MRI. CT can detect CRC liver metastases with a sensitivity of 74-84% and a specificity of 95-96% [41]. However, it is less efficient in detecting nodal disease [42] with 76% sensitivity for lymph node staging and 55% specificity in rectal cancer [43].

In cases of inconclusive CT or MRI scan findings that suggestive of potential metastases, PET scans may be indicated to provide definitive clarification and knowledge that may influence disease management [44]. However, there is not enough evidence supports the use of PET scan routinely in all patients [45].

## 5. Management Options

The gold standard management of rectal cancer is total mesorectal excision (TME) which was introduced by Bill Heald et al in 1982 to reduce local recurrence. The mesorectum is the adipose and lymphatic tissues surrounding the rectum which is excised during the TME operation by dissection through avascular plane between the parietal fascia and the visceral fascia of the mesorectum.[13,46]

TME can be performed by open, laparoscopic or robotic approach. For patients with early-stage rectal cancer, rectal resection with TME may represent overtreatment in certain cases [47]. Radical resection procedures, such as abdominoperineal resection (APR) or anterior resection (AR), are linked to considerable risks, including genitourinary dysfunction, faecal incontinence, permanent stoma, and diminished quality of life [47–49].

There is a rising interest in local resection and non-operative treatment of early RC, with some recommendations for a watch-and-wait policy for organ preservation [50]. Several trials, such as GRECCAR 2 [51], TREC [52], and some observational studies, have shown promising results for rectal preservation approach [53–55].

According to Monson et al transanal local excision is recommended for benign rectal lesions, small neuroendocrine tumors and low risk early rectal cancer smaller than 3 cm, involving less than one-third of the rectal wall circumference that are moderately and well differentiated histology, without evidence of lymphovascular and perineural involvement.[17]

If T1 tumour is incompletely excised in low-risk patients, either local surgical excision or completion ESD should be carried out. In contrast, in high-risk cases, radical oncologic resection should be carried out irrespective to initial lesion complete excision [20].

Several studies have demonstrated that local excision after neoadjuvant chemotherapy or chemoradiotherapy can considerably reduce recurrence rates and is a realistic method to preserve the rectum as an alternative to traditional radical resection [56–58]

In Endoscopic therapy patient selection is essential and should be based on tumour size and location. According to Shi et al, there is comparable 3-year survival rates between endoscopic resection and standard resection (SR) (93.4%) (93.5%) respectively and this support endoscopic resection as an effective alternative in appropriately selected cases with proper surveillance. [59].

In early rectal cancer the local resection treatment options include two types of transanal endoscopic surgery (TES); transanal endoscopic microsurgery (TEM), Transanal endoscopic operations (TEO) and transanal minimally invasive surgery (TAMIS), while the endoscopic resection includes endoscopic mucosal resection (EMR), underwater (UEMR) and endoscopic submucosal dissection (ESD) [60].

### 5.1. Endoscopic Resection

For superficial colorectal cancers the main minimally invasive methods for excision are endoscopic mucosal resection (EMR) and endoscopic submucosal dissection (ESD) with the later offers a higher rate of en-bloc resection, regardless of tumour size [61].

In Western nations, EMR is still the accepted standard of therapy for rectal lesions smaller than 2 cm in size as it works well in terms of both efficacy and safety. Nevertheless, EMR necessitates piecemeal resection for lesions larger than 2 cm, which is linked to elevated local recurrence rate and precluding histological evaluation of the resection margins. [62,63] Additionally, a recent cost-effectiveness analysis indicates that an en bloc resection strategy using ESD may be more economical than a piecemeal resection approach with EMR for rectal lesions, as it reduces the number of patients needing subsequent radical rectal surgery [64].

Endoscopic submucosal dissection (ESD) was developed originally in Japan in 1995 as a new advanced endoscopic modality for gastrointestinal mucosal lesions which offers a less invasive alternative to surgery for localized disease and was created to overcome the limitation of EMR [49,62]. A modified needle knife is used for submucosal dissection to facilitate en bloc resection of colorectal lesions and can be used for rectal lesions more than 2cm [65]. However, there are some challenges which include its technical complexity, longer procedure time, requiring specialized training and equipment. Additionally, ESD involves higher costs and increased risks of bleeding and perforation [49,59].

### 5.2. Transanal Endoscopic Surgery

Transanal endoscopic microsurgery (TEM) was initially developed by Dr. Gerhard Buess in 1983 as a method to remove benign lesions of the mid and upper rectum that were difficult to approach with traditional endoscopic techniques [65,66]. TEM platform enabled access to the proximal end of the rectum, which was limited in transanal endoscopic procedures. Despite its superiority, implementing TEM is challenging due to high acquisition costs, a long learning curve, and restricted availability in specialist centres.[67]

Transanal endoscopic operation (TEO) utilizing high-definition video and panoramic thin-film transistor screens achieve comparable visual clarity to 3D systems. Surgically, TEO is an advancement of TEM, offers comparable technical and clinical outcomes at a lower cost, according to Xavier Serra prospective randomized trial [68].

A retrospective cohort study done by Jeonghee Han et al, compared TEO and TEM for local rectal tumor resection includes 207 patients underwent local rectal tumor excision, with propensity score matching yielding 72 patients per group reported that TEO has superior outcomes, particularly for higher rectal tumors, with increased tumor distance (8.0 vs. 4.0 cm) shorter hospital stays, higher negative margin rates and higher non-fragmented specimen rates with comparable complication rates [69,70].

TAMIS has been introduced by Atallah et al as an alternative modality since 2010 due to certain technical issues with TEM. It can be performed under general or spinal anaesthesia by using transanal access platform [71] TAMIS is a feasible and less expensive alternative to TEM, as demonstrated by short series and case reports since its original description [63]

However, TAMIS has significant drawbacks as the stiff structure of laparoscopic equipment creates a significant hurdle in the limited lumen of the rectum, requirement for a second surgeon to position the camera outside the anal margin and the laparoscope's limited vision. Robot-assisted transanal surgery could be the next step forward for TAMIS, addressing the issues outlined above. Adding a robotic platform to TAMIS can improve oncologic excisions through fine motion scaling, increase dexterity with articulated instruments, make working in small spaces easier, and improve surgeon ergonomics [72].

In comparison between ESD and TES, Sagae et al. found that endoscopic submucosal dissection (ESD) and transanal endoscopic surgery (TES) are equally effective for early rectal tumors. As a result, clinical management should be guided by factors such as local expertise, equipment availability, and cost considerations. Both surgical and endoscopic transanal resection techniques offer high cure rates with minimal complications, making either approach viable depending on the resources and expertise available [60].

Nodal metastasis and local recurrence rates remain below 5% in low-risk groups after local resection. This can increase up to 30% if the tumors size exceeds 3–4 cm or it was found to be high risk on histology analysis and in such cases, completion radical surgery is strongly advocated to significantly reduce the likelihood of disease recurrence [73].

### 5.3. Chemoradiotherapy

Use of neoadjuvant chemoradiotherapy in early rectal cancer management is controversial in literature. According to NICE guidelines neoadjuvant chemoradiotherapy is not recommended for patients with T1- T2, N0, M0 [74].

A randomized controlled trial of 100 patients with cT2N0M0 low rectal cancer compared TES and TME following neoadjuvant chemoradiotherapy (nCRT). Each group included 50 patients and achieved R0 resection. After a median 9.6-year follow-up, results showed comparable local recurrence and overall survival rates between TES and TME, indicating TES as a viable alternative for selected patients [58].

In contrast, according to Li et al there was no significant impact of the neoadjuvant treatment on overall survival comparing the overall survival rate of patient with T2 early rectal cancer who underwent TEM with and without neoadjuvant therapy [75].

A systematic review showed that the use of chemoradiation following local excision of T1 lesions carries a median local failure rate including local recurrence, incomplete resection, and distant metastasis of 10% and for T2 lesions, the local failure rate can reach up to 25% (Beets et al 2017, 75

Wait and watch strategy is an option for patients with clinical complete response after CRT which demonstrate acceptable oncological outcomes. Apart from local resection no radical surgery is required, strict clinical and radiological surveillance is performed until there is evidence of local tumour regrowth. For patients who achieve a complete pathological response, have been reported to exhibit oncological outcomes equivalent to radical surgery, with the added benefits of lower rates of permanent stomas and reduced treatment-related morbidity and mortality [11,13]

The role of adjuvant chemoradiation as an alternative to radical resection after local excision in high-risk patients remains uncertain and is currently being investigated in an ongoing clinical trial [73].

### 5.4. Surveillance

The main objective of the surveillance program following colorectal cancer treatment is to enhance survival. Incidence of recurrence following resection include the liver (33%), lungs (22%),

local recurrence (15%) for the colon, up to (35%) for the rectum, and regional lymph nodes (14%). However, the occurrence of metachronous or new primary cancers is relatively low at 3% [45].

For all T stages of rectal cancer according to 2011 NICE guidelines, patients who undergone curative surgical resection for nonmetastatic colorectal cancer, should have follow-up to identify local recurrence and distant metastases 4 - 6 weeks after surgery and the follow up includes at least 2 CT scan of chest abdomen and pelvis, serum CEA every 6 months for the first 3 years and colonoscopy after 1 year of the initial surgery but the new guidelines from 2020 recommend follow up with serum carcinoembryonic antigen (CEA) and CT scan of the chest, abdomen and pelvis for the first 3 years but did not mention the time interval for that. [74]

As there are no specific surveillance guidelines for patients with early rectal cancer after the local resection, we are using our hospital policy for surveillance. For low-risk group including T1 and T2 with no lymph node involvement or distant metastasis and polyps Haggett's level 1 and 2 follow-up includes a CT scan at 9,18 and 36 months after the treatment, tumor markers six monthly for three years, and colonoscopy at 6 to 12 months after treatment and then annually.

In the high-risk group with lymphovascular involvement, positive margin or poorly differentiated carcinoma who declined further treatment, follow-up includes CT scans at 9-18 and 36 month, MRI scans four monthly for one year, and then six monthly for two years. Colonoscopy after one year of treatment and then after two years and flexibility sigmoidoscopy at 4, 8, 18, 24, 30 months.

## 6. Discussion

The oncological outcome of local resection of early rectal cancer is debatable in the current literature. Local resection techniques were used primarily for palliative purposes in selected patients with early rectal cancer, mainly elderly patients with significant co-morbidities and high anaesthetic risk. A systematic review and meta-analysis done in (2015) revealed that local resection was associated with a decreased five -year overall survival rate and increased risk of local recurrence compared to radical resection [77]. Despite this, the advantage of organ preservation techniques is linked to lower morbidity, improved anorectal function and the quality of life [78].

However, in a recent systematic review done by Fadel et al, which included 12,022 patients. It was suggested that local resection may achieve similar R0 results in comparison to standard TME while the recurrence rate and 5 years survival can be improved by adopting surveillance methods, for example tumour markers, MRI rectum, endorectal ultrasound and CTAP [79]. This study included older data which may influence the results due to the lack of current investigative techniques. The inclusion of T3-stage tumors and variability in staging across studies may have also contributed to heterogeneity.[79]

A new retrospective cohort study showed that local excision after neoadjuvant CRT appears to be equally effective as radical surgery for individuals with downstaged T1 rectal cancer, despite a higher risk of nodal metastases. On the other hand, adjuvant CT did not enhance prognosis for individuals with T1 tumors, apart from those under 50 years of age [80].

The American College of Surgeons Oncology Group Z6041 trial was phase II research of 84 patients with T2 rectal cancer who received neoadjuvant chemoradiotherapy followed by local excision. Downstaging to T0-T1 was observed in 64% of patients, with 44% achieving a full pathological response. In 72 patients with an average follow-up of 4.2 years, local recurrence was identified in 4% and distant metastasis in 6%. The 3-year disease-free survival and overall survival were 87% and 96%, respectively [81]. This study results similar to Lezoche et al which is encouraging for the use of organ preservation techniques in the near future [58]. The results showed that almost all eligible patients undergoing neoadjuvant CRT had a successful local excision (LE) with negative margins. Despite the dose reduction, the trial found substantial CRT-related toxicity, and post-LE complications were not uncommon such as diarrhoea and lymphopenia [82].

Neoadjuvant Chemotherapy, Excision, and Observation for Early Rectal Cancer (NEO) trial showed that a course of three months of induction chemotherapy with mFOLFOX6 or CAPOX may effectively downstage a large number of individuals with low-risk T1-T2 N0 early rectal cancer. This method allows for well-tolerated, organ-preserving surgical therapies with minimal influence on organ function. The one-year and two-year rates of locoregional relapse-free survival were 98% and 90% respectively, with no reports of distant recurrences or deaths. Furthermore, there was little change in quality of life and rectal function ratings [83].

In the review by Buccafusca et al, he has suggested that neoadjuvant therapy in individuals with very small or proximal T2 tumors is overtreatment, resulting in side effects and increased morbidity [45]

## 7. Conclusion

Management of early rectal cancer is a challenging process, and proper endoscopic evaluation and identification of patients who are eligible for local resection are the first steps. The growing interest toward local excision seems an attractive option that can be incorporated in several treatment strategies. However, effective treatment of the eligible patients requires a multidisciplinary approach and the cooperation of radiologists, gastroenterologists, pathologists, radiotherapists, oncologists, and surgeons. Local excision as a definitive treatment can be achieved in a large share of patients, which leads to low morbidity and good functional results. However, there is a need for more randomized controlled trials and studies specifically for early rectal cancer T1-T2 to determine the non-inferiority of the local excision compared to radical surgery.

## References

1. Zizzo, M., Dorma, M. P. F., Zanelli, M., Sanguedolce, F., Bassi, M. C., Palicelli, A., Ascani, S., & Giunta, A. (2022). Long-Term Outcomes of Surgical Resection of Pathologically Confirmed Isolated Para-Aortic Lymph Node Metastases in Colorectal Cancer: A Systematic Review. In *Cancers* (Vol. 14, Issue 3). MDPI. <https://doi.org/10.3390/cancers14030661>
2. Rawla, P., Sunkara, T., & Barsouk, A. (2019). Epidemiology of colorectal cancer: Incidence, mortality, survival, and risk factors. In *Przegląd Gastroenterologiczny* (Vol. 14, Issue 2, pp. 89–103). Termedia Publishing House Ltd. <https://doi.org/10.5114/pg.2018.81072>
3. Jung, Y., Lee, J., Cho, J., Kim, Y., Park, C., Kim, M., Kim, K., & Kim, S. (2018). Comparison of efficacy and safety between endoscopic submucosal dissection and transanal endoscopic microsurgery for the treatment of rectal tumor. *Saudi Journal of Gastroenterology*, 24(2), 115–121. [https://doi.org/10.4103/sjg.SJG\\_440\\_17](https://doi.org/10.4103/sjg.SJG_440_17)
4. Tytherleigh, M. G., Warren, B. F., & Mortensen, N. J. M. C. (2008). Management of early rectal cancer. In *British Journal of Surgery* (Vol. 95, Issue 4, pp. 409–423). <https://doi.org/10.1002/bjs.6127>
5. Galloway, D. J., Burns, H. J. G., Bear, H., Jarrett, F., Boyle, P., & George, W. D. (1984a). Colorectal cancer in young adults. *Clinical Oncology*, 10(3), 205–211. <https://doi.org/10.1007/s11938-019-00219-4>
6. Saraiva, M. R., Rosa, I., & Claro, I. (2023). Early-onset colorectal cancer: A review of current knowledge. In *World Journal of Gastroenterology* (Vol. 29, Issue 8, pp. 1289–1303). Baishideng Publishing Group Inc. <https://doi.org/10.3748/wjg.v29.i8.1289>
7. Ewongwo, A., Hamidi, M., Alattar, Z., Ayotunde, O. P., Tiwari, H. A., Elquza, E., Scott, A., Hanna, K., & Nfonsam, V. (2020). Contributing factors and short-term surgical outcomes of patients with early-onset rectal cancer. *American Journal of Surgery*, 219(4), 578–582. <https://doi.org/10.1016/j.amjsurg.2020.02.028>
8. Meyer, J. E., Cohen, S. J., Ruth, K. J., Sigurdson, E. R., & Hall, M. J. (2016). Young Age Increases Risk for Lymph Node Positivity in Early-Stage Rectal Cancer. *Journal of the National Cancer Institute*, 108(1). <https://doi.org/10.1093/jnci/djv284>
9. Wlodarczyk, J. R., & Lee, S. W. (2022). New Frontiers in Management of Early and Advanced Rectal Cancer. In *Cancers* (Vol. 14, Issue 4). MDPI. <https://doi.org/10.3390/cancers14040938>
10. Cross, A. J., Robbins, E. C., Pack, K., Stenson, I., Patel, B., Rutter, M. D., Veitch, A. M., Saunders, B. P., Duffy, S. W., & Wooldrage, K. (2021). Colorectal cancer risk following polypectomy in a multicentre, retrospective, cohort study: An evaluation of the 2020 UK post-polypectomy surveillance guidelines. In *Gut* (Vol. 70, Issue 12, pp. 2307–2320). BMJ Publishing Group. <https://doi.org/10.1136/gutjnl-2020-323411>
11. de Azevedo, J. M., Vailati, B. B., Julião, G. P. S., Fernandez, L. M., & Perez, R. O. (2019). Current Surgical Strategies in the Management of Rectal Cancer. In *Current Colorectal Cancer Reports* (Vol. 15, Issue 1, pp. 18–27). Current Medicine Group LLC 1. <https://doi.org/10.1007/s11888-019-00428-0>
12. Stornes, T., Wibe, A., Nesbakken, A., Myklebust, T. A., & Endreseth, B. H. (2016). National early rectal cancer treatment revisited. *Diseases of the Colon and Rectum*, 59(7), 623–629. <https://doi.org/10.1097/DCR.0000000000000591>

13. Rouleau-Fournier, F., & Brown, C. J. (2019). Can less be more? Organ preservation strategies in the management of rectal cancer. In *Current Oncology* (Vol. 26, pp. S16–S23). Multimed Inc. <https://doi.org/10.3747/co.26.5841>
14. Althumairi, A. A., & Gearhart, S. L. (2015). Local excision for early rectal cancer: Transanal endoscopic microsurgery and beyond. In *Journal of Gastrointestinal Oncology* (Vol. 6, Issue 3, pp. 296–306). Pioneer Bioscience Publishing. <https://doi.org/10.3978/j.issn.2078-6891.2015.022>
15. Halverson, A. L., Morris, A. M., Cleary, R. K., & Chang, G. J. (2019). For Patients with Early Rectal Cancer, Does Local Excision Have an Impact on Recurrence, Survival, and Quality of Life Relative to Radical Resection? *Annals of Surgical Oncology*, 26(8), 2497–2506. <https://doi.org/10.1245/s10434-019-07328-5>
16. Glynne-Jones, R., Wyrwicz, L., Tiret, E., Brown, G., Rödel, C., Cervantes, A., & Arnold, D. (2017). Rectal cancer: ESMO Clinical Practice Guidelines for diagnosis, treatment and follow-up. *Annals of Oncology*, 28, iv22–iv40. <https://doi.org/10.1093/annonc/mdx224>
17. Monson, J. R. T., Weiser, M. R., Buie, W. D., Chang, G. J., & Rafferty, J. F. (2013). Practice parameters for the management of rectal cancer (revised). *Diseases of the Colon and Rectum*, 56(5), 535–550. <https://doi.org/10.1097/DCR.0b013e31828cb66c>
18. Japanese Classification of Colorectal, Appendiceal, and Anal Carcinoma: the 3d English Edition [Secondary Publication]. (2019). *Journal of the Anus, Rectum and Colon*, 3(4), 175–195. <https://doi.org/10.23922/jarc.2019-018>
19. Bosch, S., Teerenstra, S., De Wilt, J. W., Cunningham, C., & Nagtegaal, I. (2013). Predicting lymph node metastasis in pT1 colorectal cancer: A systematic review of risk factors providing rationale for therapy decisions. *Endoscopy*, 45(10), 827–834. <https://doi.org/10.1055/s-0033-1344238>
20. Knoblauch, M., Kühn, F., Von Ehrlich-Treuenstätt, V., Werner, J., & Renz, B. W. (2023). Diagnostic and Therapeutic Management of Early Colorectal Cancer. In *Visceral Medicine* (Vol. 39, Issue 1, pp. 10–17). S. Karger AG. <https://doi.org/10.1159/000526633>
21. Haggitt, R. C., Glotzbach, R. E., Soffer, E. E., Wruble, L. D., & Haggitt, C. (1985). Prognostic Factors in Colorectal Carcinomas Arising in Adenomas: Implications for Lesions Removed Endoscopic Polypectomy. In *GASTROENTEROLOGY* (Vol. 89).
22. Debove, C., Svrcek, M., Dumont, S., Chafai, N., Tiret, E., Parc, Y., & Lefèvre, J. H. (2017). Is the assessment of submucosal invasion still useful in the management of early rectal cancer? A study of 91 consecutive patients. *Colorectal Disease*, 19(1), 27–37. <https://doi.org/10.1111/codi.13405>
23. Kikuchi, R., Takano, M., Takagi, K., Fujimoto, N., Nozaki, R., Fujiyoshi, T., & Uchida, -Yuzo. (n.d.). *Management of Early Invasive Colorectal Cancer Risk of Recurrence and Clinical Guidelines*.
24. Watanabe, T., Itabashi, M., Shimada, Y., Tanaka, S., Ito, Y., Ajioka, Y., Hamaguchi, T., Hyodo, I., Igarashi, M., Ishida, H., Ishiguro, M., Kanemitsu, Y., Kokudo, N., Muro, K., Ochiai, A., Oguchi, M., Ohkura, Y., Saito, Y., Sakai, Y., ... Sugihara, K. (2012). Japanese Society for Cancer of the Colon and Rectum (JSCCR) guidelines 2010 for the treatment of colorectal cancer. *International Journal of Clinical Oncology*, 17(1), 1–29. <https://doi.org/10.1007/s10147-011-0315-2>
25. Ebbelhøj, A. L., Jørgensen, L. N., Krarup, P. M., & Smith, H. G. (2021). Histopathological risk factors for lymph node metastases in T1 colorectal cancer: meta-analysis. In *British Journal of Surgery* (Vol. 108, Issue 7, pp. 769–776). Oxford University Press. <https://doi.org/10.1093/bjs/znab168>
26. Suh, J. H., Han, K. S., Kim, B. C., Hong, C. W., Sohn, D. K., Chang, H. J., Kim, M. J., Park, S. C., Park, J. W., Choi, H. S., & Oh, J. H. (2012). Predictors for lymph node metastasis in T1 colorectal cancer. *Endoscopy*, 44(6), 590–595. <https://doi.org/10.1055/s-0031-1291665>
27. Compton, C. C., Fielding, ; L Peter, Burgart, L. J., Conley, B., Cooper, H. S., Hamilton, S. R., Elizabeth, ; M, Hammond, H., Henson, D. E., Hutter, R. V. P., Nagle, R. B., Nielsen, M. L., Sargent, D. J., Taylor, C. R., Welton, M., & Willett, ; Christopher. (2000). Prognostic Factors in Colorectal Cancer-Compton et al 979. In *Arch Pathol Lab Med* (Vol. 124).
28. Compton, C. C. (2003). Colorectal carcinoma: Diagnostic, prognostic, and molecular features. In *Modern Pathology* (Vol. 16, Issue 4, pp. 376–388). <https://doi.org/10.1097/01.MP.0000062859.46942.93>

29. Wu, Z.-Y., Wan, J., Li, J.-H., Zhao, G., Yao, Y., Du, J.-L., Liu, Q.-F., Peng, L., Wang, Z.-D., Huang, Z.-M., Lin wwwwjnetcom, H.-H., & Prognostic, L. H. (2007). *Prognostic value of lateral lymph node metastasis for advanced low rectal cancer*. <http://www.wjnet.com/1007-9327/13/6048.asp>
30. Marzouk, O., & Schofield, J. (2011). Review of histopathological and molecular prognostic features in colorectal cancer. In *Cancers* (Vol. 3, Issue 2, pp. 2767–2810). <https://doi.org/10.3390/cancers3022767>
31. Beaton, C., Twine, C. P., Williams, G. L., & Radcliffe, A. G. (2013). Systematic review and meta-analysis of histopathological factors influencing the risk of lymph node metastasis in early colorectal cancer. In *Colorectal Disease* (Vol. 15, Issue 7, pp. 788–797). <https://doi.org/10.1111/codi.12129>
32. Smits, L. J. H., van Lieshout, A. S., Grüter, A. A. J., Horsthuis, K., & Tuynman, J. B. (2022). Multidisciplinary management of early rectal cancer – The role of surgical local excision in current and future clinical practice. In *Surgical Oncology* (Vol. 40). Elsevier Ltd. <https://doi.org/10.1016/j.suronc.2021.101687>
33. Barendse, R. M., Musters, G. D., De Graaf, E. J. R., Van Den Broek, F. J. C., Consten, E. C. J., Doornebosch, P. G., Hardwick, J. C., De Hingh, I. H. J. T., Hoff, C., Jansen, J. M., Van Milligen De Wit, A. W. M., Van Der Schelling, G. P., Schoon, E. J., Schwartz, M. P., Weusten, B. L. A. M., Dijkgraaf, M. G., Fockens, P., Bemelman, W. A., & Dekker, E. (2018). Randomised controlled trial of transanal endoscopic microsurgery versus endoscopic mucosal resection for large rectal adenomas (TREND Study). *Gut*, 67(5), 837–846. <https://doi.org/10.1136/gutjnl-2016-313101>
34. Burdan, F., Sudol-Szopinska, I., Staroslawska, E., Kolodziejczak, M., Klepacz, R., Mocarska, A., Caban, M., Zelazowska-Cieslinska, I., & Szumilo, J. (2015). Magnetic resonance imaging and endorectal ultrasound for diagnosis of rectal lesions. In *European Journal of Medical Research* (Vol. 20, Issue 1). BioMed Central Ltd. <https://doi.org/10.1186/s40001-014-0078-0>
35. Kennedy, E., Vella, E. T., Blair Macdonald, D., Wong, C. S., & McLeod, R. (2015). Optimisation of preoperative assessment in patients diagnosed with rectal cancer. *Clinical Oncology*, 27(4), 225–245. <https://doi.org/10.1016/j.clon.2015.01.001>
36. López-Campos, F., Martín-Martín, M., Fornell-Pérez, R., García-Pérez, J. C., Die-Trill, J., Fuentes-Mateos, R., López-Durán, S., Domínguez-Rullán, J., Ferreiro, R., Riquelme-Oliveira, A., Hervás-Morón, A., & Couñago, F. (2020). Watch and wait approach in rectal cancer: Current controversies and future directions. In *World Journal of Gastroenterology* (Vol. 26, Issue 29, pp. 4218–4239). Baishideng Publishing Group Co. <https://doi.org/10.3748/WJG.V26.I29.4218>
37. Detering, R., van Oostendorp, S. E., Meyer, V. M., van Dieren, S., Bos, A. C. R. K., Dekker, J. W. T., Reerink, O., van Waesberghe, J. H. T. M., Marijnen, C. A. M., Moons, L. M. G., Beets-Tan, R. G. H., Hompes, R., van Westreenen, H. L., Tanis, P. J., & Tuynman, J. B. (2020). MRI cT1–2 rectal cancer staging accuracy: a population-based study. *British Journal of Surgery*, 107(10), 1372–1382. <https://doi.org/10.1002/bjs.11590>
38. Balyasnikova, S., & Brown, G. (2019). The MRI assessment of SPECC (significant polyps and early colorectal cancer) lesions. *Colorectal Disease*, 21, 19–22. <https://doi.org/10.1111/codi.14526>
39. Balyasnikova, S., Read, J., Wotherspoon, A., Rasheed, S., Tekkis, P., Tait, D., Cunningham, D., & Brown, G. (n.d.). *Diagnostic accuracy of high-resolution MRI as a method to predict potentially safe endoscopic and surgical planes in patients with early rectal cancer*. <https://doi.org/10.1136/bmjgast-2017>
40. Beets-Tan, R. G. H., Lambregts, D. M. J., Maas, M., Bipat, S., Barbaro, B., Curvo-Semedo, L., Fenlon, H. M., Gollub, M. J., Gourtsoyianni, S., Halligan, S., Hoeffel, C., Kim, S. H., Laghi, A., Maier, A., Rafaelsen, S. R., Stoker, J., Taylor, S. A., Torkzad, M. R., & Blomqvist, L. (2018). Magnetic resonance imaging for clinical management of rectal cancer: Updated recommendations from the 2016 European Society of Gastrointestinal and Abdominal Radiology (ESGAR) consensus meeting. *European Radiology*, 28(4), 1465–1475. <https://doi.org/10.1007/s00330-017-5026-2>
41. Floriani, I., Torri, V., Rulli, E., Garavaglia, D., Compagnoni, A., Salvolini, L., & Giovagnoni, A. (2010). Performance of imaging modalities in diagnosis of liver metastases from colorectal cancer: A systematic review and meta-analysis. In *Journal of Magnetic Resonance Imaging* (Vol. 31, Issue 1, pp. 19–31). <https://doi.org/10.1002/jmri.22010>
42. Dighe, S., Purkayastha, S., Swift, I., Tekkis, P. P., Darzi, A., A'Hern, R., & Brown, G. (2010). Diagnostic precision of CT in local staging of colon cancers: A meta-analysis. *Clinical Radiology*, 65(9), 708–719. <https://doi.org/10.1016/j.crad.2010.01.024>

43. Mitry, E., Guiu, B., Coscunea, S., Jooste, V., Faivre, J., & Bouvier, A. M. (2010). Epidemiology, management and prognosis of colorectal cancer with lung metastases: A 30-year population-based study. *Gut*, *59*(10), 1383–1388. <https://doi.org/10.1136/gut.2010.211557>
44. Niekel, M. C., Bipat, S., & Stoker, J. (2010). Diagnostic Imaging of Colorectal Liver Metastases with CT, MR Imaging, FDG PET, and/or FDG PET/CT: A Meta-Analysis of Prospective Studies Including Patients Who Have Not Previously Undergone Treatment 1. *Radiology.Rsna.Org n Radiology*, *257*(3). <https://doi.org/10.1148/radiol.10100729/-/DC1>
45. Buccafusca, G., Proserpio, I., Tralongo, A. C., Rametta Giuliano, S., & Tralongo, P. (2019). Early colorectal cancer: diagnosis, treatment and survivorship care. In *Critical Reviews in Oncology/Hematology* (Vol. 136, pp. 20–30). Elsevier Ireland Ltd. <https://doi.org/10.1016/j.critrevonc.2019.01.023>
46. Park, K., Kim, S., Lee, H. W., Bae, S. U., Baek, S. K., & Jeong, W. K. (2021). Comparison of the quality of total mesorectal excision after robotic and laparoscopic surgery for rectal cancer: a multicenter, propensity score-matched study. *Korean Journal of Clinical Oncology*, *17*(2), 82–89. <https://doi.org/10.14216/kjco.21013>
47. Hawkins, A. T., Albutt, K., Wise, P. E., Alavi, K., Sudan, R., Kaiser, A. M., & Bordeianou, L. (2018). Abdominoperineal Resection for Rectal Cancer in the Twenty-First Century: Indications, Techniques, and Outcomes. *Journal of Gastrointestinal Surgery*, *22*(8), 1477–1487. <https://doi.org/10.1007/s11605-018-3750-9>
48. Benson, A. B., Venook, A. P., Adam, M., Chang, G., Chen, Y. J., Ciombor, K. K., Cohen, S. A., Cooper, H. S., Deming, D., Garrido-Laguna, I., Grem, J. L., Haste, P., Hecht, J. R., Hoffe, S., Hunt, S., Hussan, H., Johung, K. L., Joseph, N., Kirilcuk, N., ... Gurski, L. (2024). NCCN GUIDELINES® INSIGHTS: Rectal Cancer, Version 3.2024 Featured Updates to the NCCN Guidelines. *JNCCN Journal of the National Comprehensive Cancer Network*, *22*(6), 366–375. <https://doi.org/10.6004/jnccn.2024.0041>
49. Naughton, A. P., Ryan, É. J., Bardon, C. T., Boland, M. R., Aherne, T. M., Kelly, M. E., Whelan, M., Neary, P. C., McNamara, D., O'Riordan, J. M., & Kavanagh, D. O. (2020). Endoscopic management versus transanal surgery for early primary or early locally recurrent rectal neoplasms—a systematic review and meta-analysis. *International Journal of Colorectal Disease*, *35*(12), 2347–2359. <https://doi.org/10.1007/s00384-020-03715-7>
50. Bilkhu, A., Robinson, J. M., & Steward, M. A. (2021). Preservation of the rectum is possible in early rectal cancer with neoadjuvant radiotherapy, delay and local excision—a 12-year single-centre experience of the evolution of early rectal cancer treatment. *Colorectal Disease*, *23*(7), 1765–1776. <https://doi.org/10.1111/codi.15631>
51. Rullier, E., Vendrely, V., Asselineau, J., Rouanet, P., Tuech, J. J., Valverde, A., de Chaisemartin, C., Rivoire, M., Trilling, B., Jafari, M., Portier, G., Meunier, B., Sieleznief, I., Bertrand, M., Marchal, F., Dubois, A., Pocard, M., Rullier, A., Smith, D., ... Denost, Q. (2020). Organ preservation with chemoradiotherapy plus local excision for rectal cancer: 5-year results of the GRECCAR 2 randomised trial. *The Lancet Gastroenterology and Hepatology*, *5*(5), 465–474. [https://doi.org/10.1016/S2468-1253\(19\)30410-8](https://doi.org/10.1016/S2468-1253(19)30410-8)
52. Bach, S. P., Gilbert, A., Brock, K., Korsgen, S., Geh, I., Hill, J., Gill, T., Hainsworth, P., Tutton, M. G., Khan, J., Robinson, J., Steward, M., Cunningham, C., Levy, B., Beveridge, A., Handley, K., Kaur, M., Marchevsky, N., Magill, L., ... Umar, T. (2021). Radical surgery versus organ preservation via short-course radiotherapy followed by transanal endoscopic microsurgery for early-stage rectal cancer (TREC): a randomised, open-label feasibility study. *The Lancet Gastroenterology and Hepatology*, *6*(2), 92–105. [https://doi.org/10.1016/S2468-1253\(20\)30333-2](https://doi.org/10.1016/S2468-1253(20)30333-2)
53. Habr-Gama, A., Sabbaga, J., Gama-Rodrigues, J., Julião, G. P. S., Proscurshim, I., Aguilar, P. B., Nadalin, W., & Perez, R. O. (2013). Watch and wait approach following extended neoadjuvant chemoradiation for distal rectal cancer: Are we getting closer to anal cancer management? *Diseases of the Colon and Rectum*, *56*(10), 1109–1117. <https://doi.org/10.1097/DCR.0b013e3182a25c4e>
54. Jones, H. J. S., Hompes, R., Mortensen, N., & Cunningham, C. (2018). Modern management of T1 rectal cancer by transanal endoscopic microsurgery: a 10-year single-centre experience. *Colorectal Disease*, *20*(7), 586–592. <https://doi.org/10.1111/codi.14029>
55. Smart, C. J., Korsgen, S., Hill, J., Speake, D., Levy, B., Steward, M., Geh, J. I., Robinson, J., Sebag-Montefiore, D., & Bach, S. P. (2016). Multicentre study of short-course radiotherapy and transanal endoscopic

- microsurgery for early rectal cancer. *British Journal of Surgery*, 103(8), 1069–1075. <https://doi.org/10.1002/bjs.10171>
56. Allaix, M. E., Arezzo, A., Giraudo, G., & Morino, M. (2012). Transanal Endoscopic Microsurgery vs. Laparoscopic Total Mesorectal Excision for T2N0 Rectal Cancer. *Journal of Gastrointestinal Surgery*, 16(12), 2280–2287. <https://doi.org/10.1007/s11605-012-2046-8>
57. Xu, Z.-S., Cheng, H., Xiao, Y., Cao, J.-Q., Cheng, F., Xu, W.-J., Ying, J.-Q., Luo, J., & Xu, W. (2017). Comparison of transanal endoscopic microsurgery with or without neoadjuvant therapy and standard total mesorectal excision in the treatment of clinical T2 low rectal cancer: a meta-analysis. In *Oncotarget* (Vol. 8, Issue 70). [www.impactjournals.com/oncotarget/](http://www.impactjournals.com/oncotarget/)
58. Lezoche, E., Baldarelli, M., Lezoche, G., Paganini, A. M., Gesuita, R., & Guerrieri, M. (2012). Randomized clinical trial of endoluminal locoregional resection versus laparoscopic total mesorectal excision for T2 rectal cancer after neoadjuvant therapy. *British Journal of Surgery*, 99(9), 1211–1218. <https://doi.org/10.1002/bjs.8821>
59. Shi, K., Yang, Z., & Leng, K. (2023). Treatment for T1 colorectal cancers substratified by site and size: “horses for courses.” *Frontiers in Medicine*, 10. <https://doi.org/10.3389/fmed.2023.1230844>
60. Sagae, V. M. T., Ribeiro, I. B., de Moura, D. T. H., Brunaldi, V. O., Logiudice, F. P., Funari, M. P., Baba, E. R., Bernardo, W. M., & de Moura, E. G. H. (2020). Endoscopic submucosal dissection versus transanal endoscopic surgery for the treatment of early rectal tumor: a systematic review and meta-analysis. In *Surgical Endoscopy* (Vol. 34, Issue 3, pp. 1025–1034). Springer. <https://doi.org/10.1007/s00464-019-07271-2>
61. Pimentel-Nunes P, Libânio D, Bastiaansen BAJ, Bhandari P, Bisschops R, Bourke MJ, Esposito G, Lemmers A, Maselli R, Messmann H, Pech O, Pioche M, Vieth M, Weusten BLAM, van Hooft JE, Deprez PH, Dinis-Ribeiro M. Endoscopic submucosal dissection for superficial gastrointestinal lesions: European Society of Gastrointestinal Endoscopy (ESGE) Guideline - Update 2022. *Endoscopy*. 2022 Jun;54(6):591-622. doi: 10.1055/a-1811-7025. Epub 2022 May 6. PMID: 35523224.
62. Ferreira, J., & Akerman, P. (2015). Colorectal Endoscopic Submucosal Dissection: Past, Present, and Factors Impacting Future Dissemination. *Clinics in Colon and Rectal Surgery*, 28(3), 146–151. <https://doi.org/10.1055/s-0035-1555006>
63. Dekkers, N., Boonstra, J. J., Moons, L. M. G., Hompes, R., Bastiaansen, B. A., Tuynman, J. B., Koch, A. D., Weusten, B. L. A. M., Pronk, A., Neijenhuis, P. A., Westerterp, M., Van Den Hout, W. B., Langers, A. M. J., Van Der Kraan, J., Alkhalaf, A., Lai, J. Y. L., Ter Borg, F., Fabry, H., Halet, E., ... Hardwick, J. C. H. (2020a). Transanal minimally invasive surgery (TAMIS) versus endoscopic submucosal dissection (ESD) for resection of non-pedunculated rectal lesions (TRIASSIC study): Study protocol of a European multicenter randomised controlled trial. *BMC Gastroenterology*, 20(1). <https://doi.org/10.1186/s12876-020-01367-z>
64. Bahin, F. F., Heitman, S. J., Rasouli, K. N., Mahajan, H., McLeod, D., Lee, E. Y. T., Williams, S. J., & Bourke, M. J. (2018). Wide-field endoscopic mucosal resection versus endoscopic submucosal dissection for laterally spreading colorectal lesions: A cost-effectiveness analysis. *Gut*, 67(11), 1965–1973. <https://doi.org/10.1136/gutjnl-2017-313823>
65. McCarty, T. R., Bazarbashi, A. N., Hathorn, K. E., Thompson, C. C., & Aihara, H. (2020). Endoscopic submucosal dissection (ESD) versus transanal endoscopic microsurgery (TEM) for treatment of rectal tumors: a comparative systematic review and meta-analysis. *Surgical Endoscopy*, 34(4), 1688–1695. <https://doi.org/10.1007/s00464-019-06945-1>
66. Xue Transanal endoscopic microsurgery: exploring its indications and novel applications. A narrative review
67. Rai, V., & Mishra, N. (2016). Transanal Approach to Rectal Polyps and Cancer. In *Clinics in Colon and Rectal Surgery* (Vol. 29, Issue 1, pp. 65–70). Thieme Medical Publishers, Inc. <https://doi.org/10.1055/s-0035-1570395>
68. Serra-Aracil, X., Mora-Lopez, L., Alcantara-Moral, M., Caro-Tarrago, A., & Navarro-Soto, S. (2014). Transanal endoscopic microsurgery with 3-D (TEM) or high-definition 2-D transanal endoscopic operation (TEO) for rectal tumors. A prospective, randomized clinical trial. *International Journal of Colorectal Disease*, 29(5), 605–610. <https://doi.org/10.1007/s00384-014-1849-3>

69. D'Hondt, M., Yoshihara, E., Dedrye, L., Vindevoghel, K., Nuytens, F., & Pottel, H. (2017). Transanal endoscopic operation for benign rectal lesions and T1 carcinoma. *Journal of the Society of Laparoendoscopic Surgeons*, 21(1). <https://doi.org/10.4293/JSLS.2016.00093>
70. Han, J., Noh, G. T., Cheong, C., Cho, M. S., Hur, H., Min, B. S., Lee, K. Y., & Kim, N. K. (2017). Transanal Endoscopic Operation Versus Conventional Transanal Excision for Rectal Tumors: Case-Matched Study with Propensity Score Matching. *World Journal of Surgery*, 41(9), 2387–2394. <https://doi.org/10.1007/s00268-017-4017-4>
71. Albert, M. R., Atallah, S. B., DeBeche-Adams, T. C., Izfar, S., & Larach, S. W. (2013). Transanal minimally invasive surgery (TAMIS) for local excision of benign neoplasms and early-stage rectal cancer: Efficacy and outcomes in the first 50 patients. *Diseases of the Colon and Rectum*, 56(3), 301–307. <https://doi.org/10.1097/DCR.0b013e31827ca313>
72. Jakobsen, P. C. H., Krarup, P. M., Jensen, K. K., & Nordholm-Carstensen, A. (2023). Robot-assisted TAMIS: a systematic review of feasibility and outcomes. In *Surgical Endoscopy* (Vol. 37, Issue 5, pp. 3398–3409). Springer. <https://doi.org/10.1007/s00464-022-09853-z>
73. Beets, G. L., Figueiredo, N. F., & Beets-Tan, R. G. H. (2017). Management of Rectal Cancer Without Radical Resection. *Annual Review of Medicine*, 68, 169–182. <https://doi.org/10.1146/annurev-med-062915-021419>
74. Colorectal cancer NICE guideline. (2020). [www.nice.org.uk/guidance/ng151](http://www.nice.org.uk/guidance/ng151)
75. Li, W., Xiang, X. X., Da Wang, H., Cai, C. J., Cao, Y. H., & Liu, T. (2023). Transanal endoscopic microsurgery versus radical resection for early-stage rectal cancer: a systematic review and meta-analysis. In *International Journal of Colorectal Disease* (Vol. 38, Issue 1). Institute for Ionics. <https://doi.org/10.1007/s00384-023-04341-9>
76. Ung, L., Chua, T. C., & Engel, A. F. (2014). A systematic review of local excision combined with chemoradiotherapy for early rectal cancer. *Colorectal Disease*, 16(7), 502–515. <https://doi.org/10.1111/codi.12611>
77. Kidane, B., Chadi, S. A., Kanters, S., Colquhoun, P. H., & Ott, M. C. (2015). Local resection compared with radical resection in the treatment of T1N0M0 rectal adenocarcinoma: A systematic review and meta-analysis. *Diseases of the Colon and Rectum*, 58(1), 122–140. <https://doi.org/10.1097/DCR.0000000000000293>
78. Kulu, Y., Müller-Stich, B. P., Bruckner, T., Gehrig, T., Büchler, M. W., Bergmann, F., & Ulrich, A. (2015). Radical Surgery with Total Mesorectal Excision in Patients with T1 Rectal Cancer. *Annals of Surgical Oncology*, 22(6), 2051–2058. <https://doi.org/10.1245/s10434-014-4179-3>
79. Fadel, M. G., Ahmed, M., Shaw, A., Fehervari, M., Kontovounisios, C., & Brown, G. (2024). Oncological outcomes of local excision versus radical surgery for early rectal cancer in the context of staging and surveillance: A systematic review and meta-analysis. In *Cancer Treatment Reviews* (Vol. 128). W.B. Saunders Ltd. <https://doi.org/10.1016/j.ctrv.2024.102753>
80. Cai, Y., Jiang, L., Ju, H., Zhu, Y., & Liu, Z. (2024). Therapeutic strategies for ypT1 rectal cancer after neoadjuvant chemoradiotherapy: a retrospective cohort study. *International Journal of Colorectal Disease*, 39(1). <https://doi.org/10.1007/s00384-024-04764-y>
81. Garcia-Aguilar, J., Chow, O. S., Smith, D. D., Marcet, J. E., Cataldo, P. A., Varma, M. G., Kumar, A. S., Oommen, S., Coutsoftides, T., Hunt, S. R., Stamos, M. J., Ternent, C. A., Herzig, D. O., Fichera, A., Polite, B. N., Dietz, D. W., Patil, S., & Avila, K. (2015). Effect of adding mFOLFOX6 after neoadjuvant chemoradiation in locally advanced rectal cancer: A multicentre, phase 2 trial. *The Lancet Oncology*, 16(8), 957–966. [https://doi.org/10.1016/S1470-2045\(15\)00004-2](https://doi.org/10.1016/S1470-2045(15)00004-2)
82. Garcia-Aguilar, J., Shi, Q., Thomas, C. R., Chan, E., Cataldo, P., Marcet, J., Medich, D., Pigazzi, A., Oommen, S., & Posner, M. C. (2012). A phase II trial of neoadjuvant chemoradiation and local excision for T2N0 rectal cancer: Preliminary results of the ACOSOG Z6041 trial. *Annals of Surgical Oncology*, 19(2), 384–391. <https://doi.org/10.1245/s10434-011-1933-7>
83. Kennecke, H. F., O'callaghan, C. J., Loree, J. M., Moloo, H., Auer, R., Jonker, D. J., Raval, M., Musselman, R., Ma, ; Grace, Caycedo-Marulanda, A., Vlad, ;, Simianu, V., Patel, S., Pitre, L. D., Ramzi Helewa, ;, Vallerie, ;, Gordon, L., Neumann, K., Nimeiri, H., ... Brown, C. J. (2022). Neoadjuvant Chemotherapy, Excision, and Observation for Early Rectal Cancer: The Phase II NEO Trial (CCTG CO.28) Primary End Point Results. *J Clin Oncol*, 41, 233–242. <https://doi.org/10.1200/JCO.22>

**Disclaimer/Publisher's Note:** The statements, opinions and data contained in all publications are solely those of the individual author(s) and contributor(s) and not of MDPI and/or the editor(s). MDPI and/or the editor(s) disclaim responsibility for any injury to people or property resulting from any ideas, methods, instructions or products referred to in the content.