

Article

Not peer-reviewed version

---

# Neurite Damage in Patients with Migraine

---

[Yasushi Shibata](#)<sup>\*</sup> and Sumire Ishiyama

Posted Date: 27 December 2023

doi: 10.20944/preprints202312.2031.v1

Keywords: migraine; neurite; MRI



Preprints.org is a free multidiscipline platform providing preprint service that is dedicated to making early versions of research outputs permanently available and citable. Preprints posted at Preprints.org appear in Web of Science, Crossref, Google Scholar, Scilit, Europe PMC.

Copyright: This is an open access article distributed under the Creative Commons Attribution License which permits unrestricted use, distribution, and reproduction in any medium, provided the original work is properly cited.

## Article

# Neurite Damage in Patients with Migraine

Yasushi Shibata <sup>1\*</sup> and Sumire Ishiyama <sup>2</sup>

<sup>1</sup> Department of Neurosurgery, Headache clinic, Mito medical Center, University of Tsukuba, Mito Kyodo general hospital; yshibata@md.tsukuba.ac.jp

<sup>2</sup> Center for medical sciences, Ibaraki Prefectural University of Health Sciences; ckckck\_sumire@yahoo.co.jp

\* Correspondence: yshibata@md.tsukuba.ac.jp

**Abstract:** We examined Neurite orientation dispersion and density imaging in patients with migraine. We found that patients with medication overuse headache exhibited lower orientation dispersion than those without. Moreover, orientation dispersion at the body of the corpus callosum was statistically negatively correlated with migraine attack frequencies. These findings indicate that neurite dispersion is damaged in patients with chronic migraine. Our study results indicate the orientation preference of neurite damage in migraine.

**Keywords:** migraine; neurite; MRI

## 1. Introduction

Migraine has a high prevalence and high disability worldwide and ranked second among the diseases in terms of the years lived with disability in the Global Burden of Disease Study in 2016 [1]. The International Classification of Headache Disorders, 3rd edition, (ICHD-3) is the world's standard classification and diagnostic criteria of headache [2]. This classification and diagnostic criteria for migraine are based only on patient's history, symptoms, and clinical findings. Calcitonin gene-related peptide (CGRP) is the molecule responsible for the pathology of migraine [3]. Specific anti-CGRP monoclonal or anti-CGRP receptor antibodies have been developed and are clinically effective in preventing migraine attacks [4] [5] [6]. The small molecules of CGRP antagonists have also been used for both the prevention and acute treatment of migraine attacks in some countries [7–10]. The CGRP concentration in saliva is higher in chronic migraine (CM) patients than in episodic migraine (EM) patients [11,12]. However, the diagnostic credibility of CGRP concentration in saliva has not been investigated. Thus, to the best of our knowledge, no biomarker has been identified for diagnosing migraine.

Neuroimaging is a standard clinical examination used to diagnose neurological diseases. Magnetic resonance imaging (MRI) is noninvasive and has high spatial resolution and high contrast; thus, it is used to diagnose various brain diseases, including cerebrovascular diseases, brain tumors, traumatic hematomas, epilepsy, congenital neural diseases, hydrocephalus, intracranial infection, psychiatric diseases, and neurodegenerative diseases [13] [14] [15] [16] [17] [18].

Patients with migraine have a higher prevalence of cerebellar and brain stem infarction and white matter T2 hyperintense lesions than healthy controls according to the Cerebral Abnormalities in Migraine, Epidemiological Risk Analysis study [19,20]. They discussed that impaired adaptive cerebral hemodynamic mechanisms in the posterior circulation of migraine patients may be the cause of these ischemic lesions [20]. Another study of women with migraine showed a strong trend toward an association with lacunar stroke and no association with atherosclerotic and cardio-embolic strokes [21]. This study indicated no difference in the risk of stroke between the anterior and posterior regions. The association between migraine and cerebral infarction and white matter hyperintense lesions has been reported [22–24]. Most of these studies have a cross-sectional design; thus, the causal and temporal associations of these regions with migraine are unclear. In one longitudinal study [22], progression of white matter hyperintense lesions was not observed among migraine patients during

the 8–12 years study period. They speculated that the brain lesions in migraine patients may occur early in life.

Migraine is predominantly observed in young women [25] [26]. Migraine with aura, oral hormonal contraceptives, and tobacco smoking are risk factors for ischemic stroke in young women [21, 24, 27–29]. Although the incidence of ischemic stroke among young women is low, women with migraine with aura should be advised to stop smoking or use oral contraceptives.

Patent foramen ovale causes intracardiac right–left shunt and paradoxical embolus. Cases of cryptogenic stroke accompanied by migraine have a high prevalence (79%) among patients with patent foramen ovale who have right-to-left shunting [30]. A meta-analysis of case-control studies revealed an association between the presence of patent foramen ovale and migraine with aura but not with migraine without aura [31]. Given that cerebral ischemia lesions are related to migraine with aura, microembolization and ischemia are speculated to be the cause of cortical spreading depression [32], which is the primary cause of migraine aura [33] [34]. However, a series of studies of regional cerebral blood flow during migraine attacks showed reduced regional cerebral blood flow posteriorly spreading slowly and contiguously anteriorly and crossing borders of the supply of major cerebral arteries[35]. Human studies showed initial hyperemia followed by prolonged hypoperfusion. Therefore, cortical spreading depression is not simply caused by ischemia. Moreover, most migraine attacks are not accompanied with aura, which are then diagnosed as migraine without aura. Therefore, cortical spreading depression could not fully explain the pathology of most migraine [35].

Migraine premonitory symptoms, including general fatigue, irritability, food cravings, and yawning, were observed 2 days before the migraine attacks [36]. The activation of the hypothalamus demonstrated by functional MRI [37] is considered the pathology of these premonitory symptoms. Therefore, the hypothalamus is considered the generator of migraine attacks.

Cerebral microbleeds are indicators of cerebral vascular damage. Migraine patients showed a significantly higher prevalence of infratentorial microbleeds than healthy controls [38]. However, standard anatomical MRI reveals no abnormalities that are specific for patients with migraine.

Volume analysis, i.e., volumetry, is a popular method for analyzing brain morphological changes. Migraine patients showed decreased gray matter volume in the posterior-opercular regions, prefrontal cortex, and anterior cingulate cortex compared with healthy controls [39]. Most volume studies were cross-sectional and compared migraine patients with healthy controls. Liu et al. analyzed the longitudinal MRI volume changes in patients with migraine and reported progressive gray matter volume reductions in the dorsolateral and medial parts of the superior frontal gyrus, orbitofrontal cortex, hippocampus, precuneus, and primary and secondary somatosensory cortices during the 1-year observation period in patients with early migraine without aura [40]. In this study, changes in diffusion tensor imaging (DTI), which is a method used to measure the direction of water diffusion, were not observed during the same period [41].

Cerebral cortical thickness was investigated using MRI. Compared with healthy controls, patients with migraine showed cortical thickening at the caudal somatosensory cortex, which is responsible for the head and face [42]. Another study showed cortical thickening in the left rostral middle frontal and bilateral postcentral gyri [43]. The average thickness of the bilateral postcentral gyri was positively correlated with migraine disease duration and headache frequency. Another study indicated cortical thinning at the somatosensory cortex, right fusiform gyrus, and right temporal pole in patients with migraine, as compared with healthy controls [44]. These cortical thickness changes were investigated in relation to migraine attack frequencies. Somatosensory cortical thickness was thin and thick in low- and high-frequency episodic migraine (EM) patients, respectively, as compared with healthy controls [45]. Another study indicated reduced cortical thickness and cortical surface area in the regions subserving pain processing, and conversely, cortical thickness and surface area were increased in the migraine in regions involved in executive functions and visual motion processing [46]. These cortical thickness and surface area abnormalities were related to aura and white matter hyperintensities but not to migraine disease duration and attack frequency. In this study, the cortical surface area abnormalities were more pronounced and more widely distributed than the cortical thickness abnormalities. Cortical surface area normally increases

during late fetal development as a consequence of cortical folding, whereas cortical thickness changes throughout the life span as a consequence of development and disease. Therefore, these results might indicate a congenital condition rather than consequences of repeated migraine attacks. The discrepancies between several studies may be explained by different patient populations, analytical and statistical methods, applied thresholds, and included covariates. Neural plasticity must have significant effects, especially on cortical thickness, in the long term.

However, some abnormal findings of advanced MRI methods, including DTI and functional MRI (fMRI), have been reported [47–51]. The amount of longitudinal and perpendicular diffusions are expressed as axial diffusivity (AD) and radial diffusivity (RD), respectively, and the mean value of the three mutually perpendicular diffusivities is referred to as the mean diffusivity (MD) [41]. Fractional anisotropy (FA) is defined as the index of the directionality of diffusion. In free water, water molecules freely diffuse in every direction; hence, FA is defined as 0. If diffusion is restricted to only one direction, FA becomes 1. In the central nervous system, homogeneously directed neural fibers, including the corpus callosum and internal capsule, have high FA values; hence, these regions are good targets for DTI investigation. We previously reported significantly lower FA in the white matter of patients with migraine with aura and medication overuse headache using 1.5-Tesla MRI [47]. Planchuelo-Gómez et al. reported DTI findings in migraine patients [52]. They found considerably reduced AD in CM patients as compared with EM patients. Nonetheless, these findings are insufficient for diagnosing migraine at present. Therefore, a new biomarker for migraine diagnosis is required.

Neurite orientation dispersion and density imaging (NODDI) is an advanced imaging method that automatically divides tissues into the following three components: free water, extraneurite, and intraneurite.[53] The fraction of isovolume (Fiso), which is the fraction of free water, is a marker of inflammation [54,55] [56,57]. An extraneurite, such as the cell body, is analyzed using the DTI model. Intraneurites, including axons and dendrites, are analyzed using a stick model. Intracellular volume fraction (Ficvf) is a marker of neurite density, and orientation dispersion index (ODI) is a marker of neurite dispersion. DTI parameters, including FA and AD, depend on both brain neurite density and dispersion. FA reduction may occur due to decreased neurite density or increased neurite ODI, which can only be assessed via NODDI [53,58].

NODDI has been used to analyze various physiological and pathological conditions. In physiological situations, increased neurite ODI is associated with brain development, whereas reduced neurite density is linked with brain aging [53]. Structural alterations in neurites have been linked to numerous neurological disorders [59]. The amount of gray matter ODI is reportedly significantly lower in the temporal pole, anterior parahippocampal gyrus, and hippocampus of patients with schizophrenia than in healthy controls [60]. Brain tumors with high Ficvf in the tumor parenchyma (icvfTP) and low Ficvf in the peritumoral (icvfPT) are more likely to be high-grade gliomas, whereas lesions with low icvfTP and high icvfPT are more likely to be low-grade gliomas [61]. Decreased dendritic arborization, dendritic spine loss, and synapse loss have been observed in neuropathological studies of Alzheimer's disease and are associated with cognitive deficits. The ODI values of multiple cortical regions were significantly lower in patients with Alzheimer's disease [62]. Cortical ODI is associated with Mini-mental State Examination performance. In the injured brain in the mouse models of closed traumatic brain injury, only the NODDI-derived Ficvf was significantly lower [63]. The ODI values computed using the NODDI model are nearly identical to those obtained via electron microscopy. Ficvf is related to cognitive functioning in patients with moyamoya disease, and all NODDI parameters are significantly correlated with positron emission computed tomographic parameters and clinical severity [64]. Neurite density and network complexity decreased with increasing severity of the ischemic burden and increased interstitial fluid. ODI was higher in gadolinium-enhancing multiple sclerosis lesions than in nonenhancing lesions.[65] Some other studies have indicated that NODDI may be useful in determining seizure focus in patients with focal cortical dysplasia [66]. Decreased neurite density has been observed in temporal lobe epilepsy, mainly in the ipsilateral temporal areas [67].

However, to the best of our knowledge, no study has evaluated NODDI in patients with migraine. Therefore, we examined the DTI and NODDI in patients with migraine and compared them with those of healthy controls.

## 2. Materials and Methods

### 2.1. Study Population

Overall, 29 patients with migraine (mean age, 44.5 years, two men) and 23 healthy controls (mean age, 44.9 years, six men) were recruited (Table 1). All patients were diagnosed and treated at the Mito Medical Center, Mito Kyodo General Hospital, University of Tsukuba, Japan. The patients met ICHD-3 criteria for the diagnosis of migraine [2]. The ICHD-3 was also used to diagnose EM, CM, and medication overuse headache (MOH). Migraine was episodic in 17 patients and chronic in 12 patients, and MOH was diagnosed in four migraine patients (Tables 2 and 3). The mean ages of the EM and CM groups were 46.6 and 41.4 years, respectively, with the difference being not statistically significant. The mean ages of MOH and non-MOH patients were 37.8 and 45.6 years, respectively, with the difference being not statistically significant. The mean disease duration of all migraine patients was 21.4 years. The mean disease durations of EM and CM were 23.9 and 17.6 years, respectively, and this difference was not statistically significant. The mean disease durations of MOH and non-MOH patients were 7.5 and 23.6 years, respectively, with the difference being statistically significant (t-test,  $P < 0.01$ ). There was no history of neurological disease, severe headache, head trauma, psychiatric disorder, or any intracranial abnormalities on anatomical MRI in the healthy controls. We have obtained institutional review board approval prior to conducting this study and informed consent from the patients.

**Table 1.** The characteristics of migraine patients and healthy volunteers.

	Migraine	Healthy Volunteer	<i>p</i>
n	29	23	-
Male/Female	2/27	6/17	ns
Mean age $\pm$ SD	44.5 $\pm$ 13.5	44.9 $\pm$ 12.7	ns
Duration $\pm$ SD	21.4 $\pm$ 15.7	-	-
MOH(Yes/No)	4/25	-	-
EM/CM	17/12	-	-

**Table 2.** Characteristics of EM and CM patients.

	EM	CM	<i>p</i>
n	17	12	
Male/Female	0/17	1/11	
Mean age $\pm$ SD	46.6 $\pm$ 14.6	41.4 $\pm$ 11.0	0.3
Duration $\pm$ SD	23.9 $\pm$ 15.4	17.6 $\pm$ 15.3	0.32

**Table 3.** Characteristics of MOH and non-MOH patients.

	MOH	Non-MOH	<i>p</i>
n	4	25	
Male/Female	0/4	1/24	
Mean age $\pm$ SD	37.8 $\pm$ 7.1	45.6 $\pm$ 13.9	0.155
Duration $\pm$ SD	7.5 $\pm$ 4.6	23.6 $\pm$ 15.7	<0.01



## 2.2. Imaging Protocols

The patients and healthy controls underwent DTI and NODDI using a 3.0-Tesla MR scanner (Siemens, Erlangen, Germany) with a 32-channel head coil. All participants were instructed to close their eyes and not fall asleep. Structural imaging, including T1-weighted volume using magnetization-prepared rapid acquisition with gradient echo and T2 (fluid-attenuated inversion recovery), was performed. For T1-weighted imaging, the following parameters were used: repetition time (TR)/echo time (TE) = 2300/2.32 ms, 192 slices, and slice thickness = 0.9 mm. The following single-shot echo planar imaging parameters were used for diffusion-weighted acquisition: TR/TE = 7,500/95 ms, matrix size = 128 × 128, 50 axial slices, slice thickness = 3 mm with no gap, field of view = 230 × 230 mm, 65 axial slices, number of excitations = 1, generalized autocalibrating partially parallel acquisitions (GRAPPA) factor = 2, 30 non-collinear axes, and b values of 0, 1,000, and 2,000 s/mm<sup>2</sup>. The FA, MD, AD, RD, Fiso, ODI, and Ficvf in the whole brain were analyzed using tract-based spatial statistics (TBSS). The region of interest (ROI) was placed on the corpus callosum. All MR images were examined during the interictal phase of the migraine.

## 2.3. Statistical Analysis

Statistical analyses were performed using SPSS version 28.00 (IBM, Tokyo, Japan). Fisher's exact test and two-sample unpaired t-test were used for the comparison of the sex and age distributions between the two groups. DTI and NODDI were analyzed using the randomize program of FMRIB, Oxford, UK Software Library (software 6.0v; <http://www.fmrib.ox.ac.uk/fsl>). Significance level was set at a p-value of <0.05. The mean FA, MD, AD, RD, Ficvf, and ODI in the ROIs were calculated and analyzed using the corresponding t-test program, MATLAB (R2017a, MathWorks, Massachusetts, USA).

## 3. Results

There were no significant differences in the DTI and NODDI parameters between the migraine patients and healthy controls. Additionally, there were no significant differences in the DTI and NODDI parameters between migraine patients with and without MOH. Fiso was not significantly different between the EM and CM patients and between the MOH and migraine patients.

The Ficvf of the CM patients was slightly lower than that of the EM patients at the right temporal lobe, although this difference was not statistically significant (Figure 1). The Ficvf of the patients with MOH was lower than that of patients with migraine in the bilateral cerebrum, although this difference was not statistically significant (Figure 2). No significant correlation was observed between migraine attack frequency and Ficvf in the genu, body, and splenium of the corpus callosum (Figure 3).

The ODI in the bilateral cerebellum and brain stem was significantly lower in MOH patients than in patients with migraine (Figure 4). Migraine attack frequency and ODI in the corpus callosum at the genu, body, and splenium showed negative correlations. In particular, the body in the corpus callosum showed a statistically significant correlation (Figure 5).

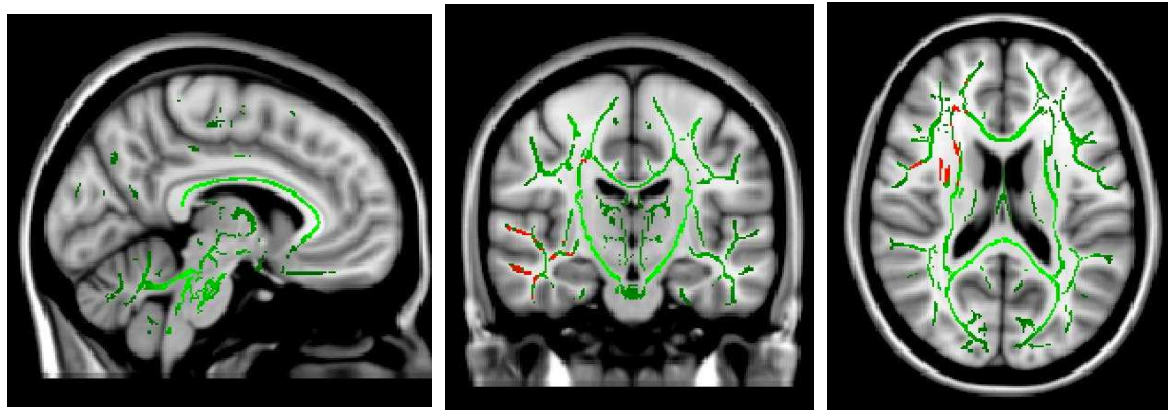

Figure 1. Ficvf (EM>CM) P=0.07.

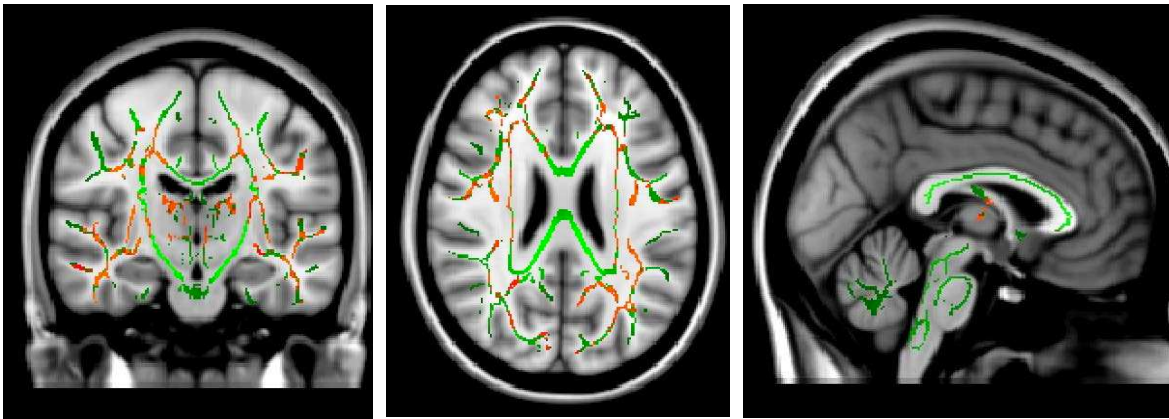

Figure 2. Ficvf (Migraine>MOH) P<0.2.

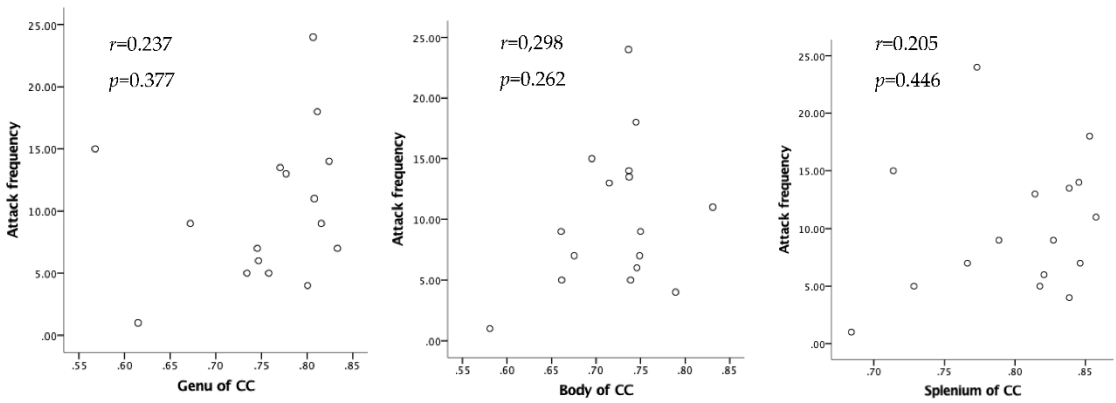

Figure 3. relation between attack frequency and Ficvf at the corpus callosum.

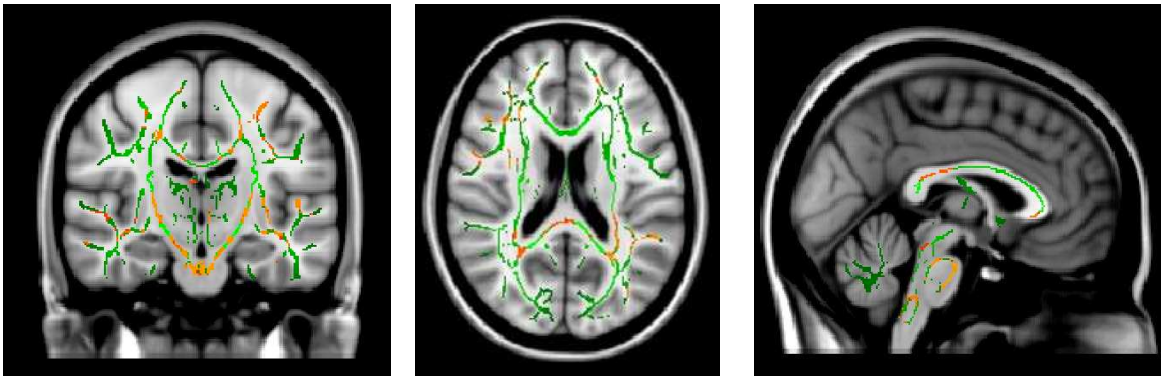

Figure 4. ODI (Migraine > MOH) p<0.05.

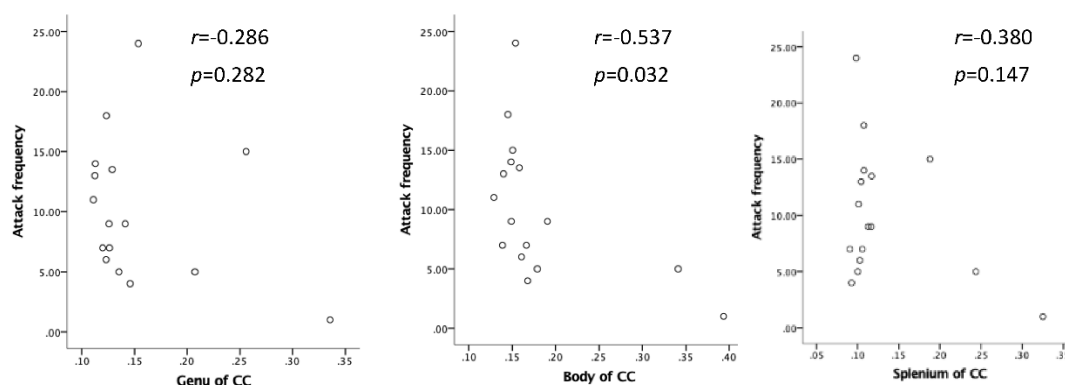

Figure 5. negative relation between attack frequency and ODI.

#### 4. Discussion

In the present study, we did not find any significant differences in the DTI and NODDI parameters between migraine patients and healthy controls. Fiso has been reported as a marker of neuroinflammation [54, 55] [56] [57]. In acute neural inflammatory diseases, including demyelinating diseases such as multiple sclerosis and neurodegenerative diseases such as Parkinson's disease, neural inflammation precedes neural degeneration. Therefore, the fraction of free water volume increases before pathological microstructural changes are detectable with DTI. Given that we could not find any significant differences in Fiso, the neural tissue in patients with migraine does not demonstrate neural inflammation, at least those that are detectable in NODDI. We did not observe the increase in free water volume in the neural tissue, which may be caused by the fact that we only examined the migraine patients during the interictal period. During the migraine cycle, some parts of the nervous tissue, including the brainstem, hypothalamus, and trigeminal nerve, may demonstrate an increase in free water content.

We found that patients with MOH exhibited lower ODI than those without MOH. Moreover, ODI at the corpus callosum was statistically negatively correlated with migraine attack frequency. These findings indicate that neurite dispersion is damaged in patients with MOH and CM.

MOH and CM showed pathological changes in DTI and fMRI using a 3.0-Tesla MRI scanner [52,68]. Schmitz et al. investigated the MRI findings of 28 adult female patients with migraine and compared them with those of age-matched female controls [69] using voxel-based morphometry for whole brain analysis. Patients with migraine showed significantly reduced FA values in the superior frontal pole, middle frontal lobe, brain stem, and cerebellum as compared with the control patients. Individuals with long disease duration as compared with those with short have reduced frontal anisotropy.

There are several methods to analyze the DTI data. The region of interest method is the most simple; the investigator can put the region of interest on the images. Only the selected area is analyzed, and the location and area are intentionally selected, so bias cannot be avoided. In the tract-specific analysis, specific tracts are selected and analyzed. Given that there are individual variations in brain morphology, the comparison between different individuals requires standardization of brain morphology. Voxel-based analysis is a whole brain analysis after standardization. Given that whole brain analysis has large data, a longer time for analysis is required. Some image transactions, including smoothing, are required. These image transactions and partial volume effects decrease the sensitivity of the differences. TBSS analysis is a new method for summarizing the whole-brain DTI data into white matter skeletons [70]. Whole brain standardization was not required because only white matter skeletons were analyzed. In the present method, only limited data are analyzed within an acceptable time window. Moreover, this technique has low noise and high sensitivity. Therefore, the TBSS analysis is the standard method for analyzing DTI [70].

Szabo et al. performed a TBSS analysis of the MRI data of the patients with migraine [71] and found reduced FA, increased MD, and increased RD in the right frontal white matter. They did not



find any associations between migraine attack frequency or disease duration and the intensity of DTI structural changes.

Yu et al. also compared DTI findings of 20 migraine patients without aura with those of 20 age-, education-, and sex-matched healthy volunteers [72]. Migraine patients without aura showed significantly lower FA, MD, and AD in multiple brain regions, specifically in the genu, body, and splenium of the corpus callosum than the healthy controls. Some of these white matter changes were significantly correlated with headache duration and frequency. Given that a difference in RD was observed, they speculated that these decreases in FA, AD, and MD may reveal axonal loss in migraine patients without aura.

Li et al. examined the DTI data of 12 migraine patients without a depressive/anxious disorder, 12 patients complicated with depressive/anxious disorder, and 12 age- and sex-matched healthy individuals [73]. The FA values from the migraine groups were significantly lower than those from the control group, and the FA values from the group complicated with a depressive/anxious disorder were significantly lower than those from the group without a depressive/anxious disorder. This study indicated common pathological changes in the neural microstructure among patients with migraine and depressive/anxious disorders.

Rocca et al. also analyzed the DTI data of seven migraine patients with aura and eight migraine patients without aura and healthy controls [74]. No difference was found for any white matter bundles between the healthy controls and migraine patients without aura. However, the migraine patients with aura had reduced FA of both optic radiations as compared with healthy controls and reduced average FA of the right optic radiation as compared with migraine patients without aura. These findings indicate that aura may cause neural damage in optic radiation.

Microstructural changes were observed within the migraine attack cycle. During the interictal phase, migraine patients without aura had shown significantly higher FA and slightly lower MD values in the bilateral thalami than healthy volunteers [75]. These abnormal values normalized during an attack. They speculated that these changes are related to plastic peri-ictal modifications in regional branching and crossing of neural fibers. Given that FA is affected by various neural tissues, these FA changes could not be explained only by the neural changes, but rather, the glial changes may contribute to these results.

A previous study has performed a voxel-based morphometry analysis of structural T1-weighted MRI over the course of the migraine cycle [76]. Interictally, migraine patients without aura had a significantly lower gray matter density within the right inferior parietal lobule, right temporal inferior gyrus, right superior temporal gyrus, and left temporal pole than healthy volunteers. Ictally, gray matter density increased with the left temporal pole, bilateral insula, and right lenticular nuclei. These rapid changes in gray matter density may not be explained by the neural changes in the axon or cell body; however, spinal change could be responsible.

Yuan et al. investigated DTI and resting-state functional connectivity at the same time in migraine patients without aura [77]. Twenty-one migraine patients without aura and 21 age-, sex-, and education-matched healthy controls were examined. The results of the TBSS analysis revealed reduced FA values in the genu and splenium of the corpus callosum in migraine patients. Functional connectivity analysis showed decreased interhemispheric functional connectivity of the anterior cingulate cortex in migraine patients without aura as compared to the healthy controls. The reduced FA values of the genu of the corpus callosum correlated with decreased interhemispheric resting state functional connectivity of the anterior corpus callosum. They discussed how reduced FA of the corpus callosum modulates interhemispheric connectivity in migraine patients without aura.

Most previous DTI studies were cross-sectional; therefore, these studies could not demonstrate the longitudinal change. Liu et al. examined these structural changes between repeated observations that were 1 year apart in a group of early-stage migraine patients without aura [40]. A gray matter volume reduction was observed in the dorsolateral and medial regions of the superior frontal gyrus, orbitofrontal cortex, hippocampus, precuneus, and primary and secondary somatosensory cortices. No significant differences in FA, AD, RD, and MD of white matter were observed in the migraine patients without aura within a year. They speculated that the gray matter volume reduction in

sensory-discriminative brain regions may occur in migraine patients in its early stage and that the white matter evolves slowly during migraine chronicity. DTI mainly reflects white matter structures; therefore, DTI may not be able to detect the early changes in the sensory cortex in patients with migraine.

Most previous DTI studies used a 3.0-Tesla MRI scanner. We have reported significant DTI changes using 1.5-Tesla MRI for patients with MOH and CM [47]. This study revealed that even 1.5-Tesla MRI could demonstrate significant imaging differences between patients with migraine and healthy controls.

In the present study, DTI revealed no abnormalities between patients with migraine and healthy controls. This discrepancy from the results of a previous study may be due to the different patient populations and the number of patients analyzed. However, NODDI demonstrated significant changes in patients with MOH and CM. Therefore, NODDI may be more sensitive than DTI for investigating neurite changes in patients with migraine.

Some fMRI studies have revealed dynamic changes in functional connectivity during a migraine attack cycle [37]. These dynamic changes seem not to be caused by neural or axonal anatomical changes. Contrarily, neurite change may occur during a migraine attack cycle, although this speculation should be examined in the future.

If all neurites are equally damaged during a migraine attack, both neurite density and dispersion should decrease. However, the Fcvc in the corpus callosum showed no statistically significant correlation with migraine attack frequency. These results indicate that a high migraine attack frequency caused considerable damage to neurite dispersion as compared with neurite density. This may be caused by neurite damage only in the cross-section with an axon. Therefore, our study results indicate the orientation preference of neurite damage during a migraine attack.

This study has several limitations. The study participants were recruited from a single institution. Consequently, the study population was small and limited to Japanese individuals. Moreover, most patients were adults with a long history of migraine disease and had been medically treated for it. In the future, we plan to perform NODDI analyses for various populations of patients with migraine. Furthermore, we did not perform imaging during migraine attacks. Finally, our cross-sectional study compared patients with migraine with healthy controls. Thus, future investigations on the dynamic and longitudinal changes in NODDI findings in patients with migraine are warranted.

## 5. Conclusions

Our study demonstrated that patients with MOH exhibited lower ODI than those without MOH. Neurite damage in patients with CM and MOH was not observed in the DTI study. Therefore, a high migraine attack frequency caused considerable damage to neurite dispersion as compared with the neurite density. This may be caused by neurite damage only in the cross-section with an axon. Therefore, our study results indicate the orientation preference of neurite damage in patients with migraine. NODDI may be useful in understanding the pathophysiology of migraine.

**Author Contributions:** Conceptualization, Y.S.; formal analysis, Y.S, S.I.; investigation, Y.S, S.I.; writing—original draft preparation, Y.S.; writing—review and editing, Y.S.; funding acquisition, Y.S. All authors have read and agreed to the published version of the manuscript.

**Funding:** This research was funded by grant number JP20K08099 from JSPS KAKENHI.

**Institutional Review Board Statement:** The study was conducted in accordance with the Declaration of Helsinki, and approved by the Institutional Review Board of Mito medical Center, University of Tsukuba, Mito Kyodo general hospital for studies involving humans.

**Informed Consent Statement:** Informed consent was obtained from all subjects involved in the study.

**Data Availability Statement:** The data are not publicly available due to privacy or ethical restrictions.

**Conflicts of Interest:** The authors declare no conflict of interest.

## References

1. Vos T, Abajobir AA, Abate KH, Abbafati C, Abbas KM, Abd-Allah F, Abdulkader RS, Abdulle AM, Abebo TA, Abera SF, et al: Global, regional, and national incidence, prevalence, and years lived with disability for 328 diseases and injuries for 195 countries, 1990–2016: a systematic analysis for the Global Burden of Disease Study 2016. *The Lancet* 2017, 390:1211-1259.
2. Headache Classification Committee of the International Headache Society (IHS) The International Classification of Headache Disorders, 3rd edition. *Cephalalgia* 2018, 38:1-211.
3. Lassen LH, Haderslev PA, Jacobsen VB, Iversen HK, Sperling B, Olesen J: Cgrp May Play A Causative Role in Migraine. *Cephalalgia* 2002, 22:54-61.
4. Tepper S, Ashina M, Reuter U, Brandes JL, Doležil D, Silberstein S, Winner P, Leonardi D, Mikol D, Lenz R: Safety and efficacy of erenumab for preventive treatment of chronic migraine: a randomised, double-blind, placebo-controlled phase 2 trial. *The Lancet Neurology* 2017, 16:425-434.
5. Silberstein S, Dodick D, Bigal M, Yeung P, Goadsby P, Blankenbiller T, Grozinski-Wolff M, Yang R, Ma Y, Aycardi E: Fremanezumab for the Preventive Treatment of Chronic Migraine. *N Engl J Med* 2017, 377:2113-2122.
6. Förderreuther S, Zhang Q, Stauffer VL, Aurora SK, Láinez MJA: Preventive effects of galcanezumab in adult patients with episodic or chronic migraine are persistent: data from the phase 3, randomized, double-blind, placebo-controlled EVOLVE-1, EVOLVE-2, and REGAIN studies. *The Journal of Headache and Pain* 2018, 19:121.
7. Croop R, Lipton RB, Kudrow D, Stock DA, Kamen L, Conway CM, Stock EG, Coric V, Goadsby PJ: Oral rimegepant for preventive treatment of migraine: a phase 2/3, randomised, double-blind, placebo-controlled trial. *The Lancet* 2021, 397:51-60.
8. Ailani J, Lipton RB, Goadsby PJ, Guo H, Miceli R, Severt L, Finnegan M, Trugman JM: Atogepant for the Preventive Treatment of Migraine. *New England Journal of Medicine* 2021, 385:695-706.
9. Dodick DW, Lipton RB, Ailani J, Halker Singh RB, Shewale AR, Zhao S, Trugman JM, Yu SY, Viswanathan HN: Ubrogapant, an Acute Treatment for Migraine, Improved Patient-Reported Functional Disability and Satisfaction in 2 Single-Attack Phase 3 Randomized Trials, ACHIEVE I and II. *Headache: The Journal of Head and Face Pain* 2020, 60:686-700.
10. Ailani J, Lipton RB, Hutchinson S, Knievel K, Lu K, Butler M, Yu SY, Finnegan M, Severt L, Trugman JM: Long-Term Safety Evaluation of Ubrogapant for the Acute Treatment of Migraine: Phase 3, Randomized, 52-Week Extension Trial. *Headache: The Journal of Head and Face Pain* 2020, 60:141-152.
11. Alpuente A, Gallardo VJ, Asskour L, Caronna E, Torres-Ferrus M, Pozo-Rosich P: Salivary CGRP can monitor the different migraine phases: CGRP (in)dependent attacks. *Cephalalgia* 2021, 42:186-196.
12. Alpuente A, Gallardo VJ, Asskour L, Caronna E, Torres-Ferrus M, Pozo-Rosich P: Salivary CGRP and Erenumab Treatment Response: Towards Precision Medicine in Migraine. *Annals of Neurology* 2022, 92:846-859.
13. Wechsler LR: Imaging Evaluation of Acute Ischemic Stroke. *Stroke* 2011, 42:S12-15.
14. Robert J. Young EAK: Brain MRI: Tumor evaluation. *Journal of Magnetic Resonance Imaging* 2006, 24:709-724.
15. Wintermark M, Sanelli PC, Anzai Y, Tsiouris AJ, Whitlow CT: Imaging Evidence and Recommendations for Traumatic Brain Injury: Advanced Neuro- and Neurovascular Imaging Techniques. *American Journal of Neuroradiology* 2015, 36:E1-E11.
16. Glenn OA, Barkovich AJ: Magnetic Resonance Imaging of the Fetal Brain and Spine: An Increasingly Important Tool in Prenatal Diagnosis, Part 1. *AJNR Am J Neuroradiol* 2006, 27:1604-1611.
17. Greitz D, Hannerz J, Rahn T, Bolander H, Ericsson A: MR imaging of cerebrospinal fluid dynamics in health and disease. *Acta Radiologica* 1994, 35:204-211.
18. Kakeda S, Korogi Y: The efficacy of a voxel-based morphometry on the analysis of imaging in schizophrenia, temporal lobe epilepsy, and Alzheimer's disease/mild cognitive impairment: a

- review. *Neuroradiology* 2010, 52:711-721.
19. Kruit MC, van Buchem MA, Hofman PAM, Bakkers JTN, Terwindt GM, Ferrari MD, Launer LJ: Migraine as a Risk Factor for Subclinical Brain Lesions. *JAMA* 2004, 291:427-434.
  20. Kruit MC, Launer LJ, Ferrari MD, van Buchem MA: Brain stem and cerebellar hyperintense lesions in migraine. *Stroke* 2006, 37:1109-1112.
  21. MacClellan LR, Giles W, Cole J, Wozniak M, Stern B, Mitchell BD, Kittner SJ: Probable Migraine With Visual Aura and Risk of Ischemic Stroke: The Stroke Prevention in Young Women Study. *Stroke* 2007, 38:2438-2445.
  22. Hamedani AG, Rose KM, Peterlin BL, Mosley TH, Coker LH, Jack CR, Knopman DS, Alonso A, Gottesman RF: Migraine and white matter hyperintensities: the ARIC MRI study. *Neurology* 2013, 81:1308-1313.
  23. Monteith T, Gardener H, Rundek T, Dong C, Yoshita M, Elkind MSV, DeCarli C, Sacco RL, Wright CB: Migraine, White Matter Hyperintensities, and Subclinical Brain Infarction in a Diverse Community: The Northern Manhattan Study. *Stroke* 2014, 45:1830-1832.
  24. Øie LR, Kurth T, Gulati S, Dodick DW: Migraine and risk of stroke. *Journal of Neurology, Neurosurgery & Psychiatry* 2020, 91:593-604.
  25. Sakai F, Igarashi H: Prevalence of migraine in Japan: a nationwide survey. *Cephalalgia* 1997, 17:15-22.
  26. Chu M, Kim D-W, Kim B-K, Kim J-M, Jang T-W, Park J, Lee K, Cho S-J: Gender-specific influence of socioeconomic status on the prevalence of migraine and tension-type headache: the results from the Korean headache survey. *The Journal of Headache and Pain* 2013, 14:82.
  27. Fazekas F, Koch M, Schmidt R, Offenbacher H, Payer F, Freidl W, Lechner H: The prevalence of cerebral damage varies with migraine type: a MRI study. *Headache* 1992, 32:287-291.
  28. Boudreau G, al. e: The complications of migraine classified under the international classification of headache disorders: a review. *Headache Care* 2006, 3:85-90.
  29. Kurth T, Winter AC, Eliassen AH, Dushkes R, Mukamal KJ, Rimm EB, Willett WC, Manson JE, Rexrode KM: Migraine and risk of cardiovascular disease in women: prospective cohort study. *BMJ* 2016, 353.
  30. West BH, Nouredin N, Mamzhi Y, Low CG, Coluzzi AC, Shih EJ, Gevorgyan Fleming R, Saver JL, Liebeskind DS, Charles A, Tobis JM: Frequency of Patent Foramen Ovale and Migraine in Patients With Cryptogenic Stroke. *Stroke* 2018, 49:1123-1128.
  31. Takagi H, Umemoto T: A meta-analysis of case-control studies of the association of migraine and patent foramen ovale. *Journal of Cardiology* 2016, 67:493-503.
  32. Pezzini A, Grassi M, Lodigiani C, Patella R, Gandolfo C, Casoni F, Musolino R, Calabro RS, Bovi P, Adami A, et al: Predictors of Migraine Subtypes in Young Adults With Ischemic Stroke: The Italian Project on Stroke in Young Adults. *Stroke* 2011, 42:17-21.
  33. Lance JW: The pathophysiology of migraine. *Ann Acad Med, Singap* 1985.
  34. Hadjikhani N, Sanchez del Rio M, Wu O, Schwartz D, Bakker D, Fischl B, Kwong KK, Cutrer FM, Rosen BR, Tootell RBH, et al: Mechanisms of migraine aura revealed by functional MRI in human visual cortex. *PNAS* 2001, 98:4687-4692.
  35. Tfelt-Hansen PC: History of migraine with aura and cortical spreading depression from 1941 and onwards. *Cephalalgia* 2009, 30:780-792.
  36. Burstein R, Nosedá R, Borsook D: Migraine: Multiple Processes, Complex Pathophysiology. *The Journal of neuroscience : the official journal of the Society for Neuroscience* 2015, 35:6619-6629.
  37. Schulte LH, Mehnert J, May A: Longitudinal Neuroimaging over 30 Days: Temporal Characteristics of Migraine. *Annals of Neurology* 2020, 87:646-651.
  38. Arkink EB, Terwindt GM, Craen AJMd, Konishi J, Grond Jvd, Buchem MAV, Ferrari MD, Kruit MC: Intracranial Microbleeds. *Stroke* 2015, 46:1987-1989.
  39. Dai Z, Zhong J, Xiao P, Zhu Y, Chen F, Pan P, Shi H: Gray matter correlates of migraine and gender effect: A meta-analysis of voxel-based morphometry studies. *Neuroscience* 2015, 299:88-96.
  40. Liu J, Lan L, Li G, Yan X, Nan J, Xiong S, Yin Q, von Deneen KM, Gong Q, Liang F, et al: Migraine-



- Related Gray Matter and White Matter Changes at a 1-Year Follow-Up Evaluation. *The Journal of Pain* 2013, 14:1703-1708.
41. Shibata Y, Goto M, Ishiyama S: Analysis of Migraine Pathophysiology by Magnetic Resonance Imaging. *OBM Neurobiology* 2022, 06:115.
  42. DaSilva AFM, Granziera C, Nouchine Hadjikhani JS: Thickening in the somatosensory cortex of patients with migraine. *Neurology* 2007, 69:1990-1995.
  43. Kim JH, Kim JB, Suh SI, Seo WK, Oh K, Koh SB: Thickening of the somatosensory cortex in migraine without aura. *Cephalalgia* 2014, 34:1125-1133.
  44. Chong CD, Dodick DW, Schlaggar BL, Schwedt TJ: Atypical age-related cortical thinning in episodic migraine. *Cephalalgia* 2014, 34:1115-1124.
  45. Maleki N, Becerra L, Brawn J, Bigal M, Burstein R, Borsook D: Concurrent functional and structural cortical alterations in migraine. *Cephalalgia* 2012, 32:607-620.
  46. Messina R, Rocca MA, Colombo B, Valsasina P, Horsfield MA, Copetti M, Falini A, Comi G, Filippi M: Cortical Abnormalities in Patients with Migraine: A Surface-based Analysis. *Radiology* 2013, 268:170-180.
  47. Shibata Y, Ishiyama S, Matsushita A: White matter diffusion abnormalities in migraine and medication overuse headache: A 1.5-Tesla tract-based spatial statistics study. *Clinical Neurology and Neurosurgery* 2018, 174:167-173.
  48. Schwedt TJ, Si B, Li J, Wu T, Chong CD: Migraine Subclassification via a Data-Driven Automated Approach Using Multimodality Factor Mixture Modeling of Brain Structure Measurements. *Headache: The Journal of Head and Face Pain* 2017, 57:1051-1064.
  49. Planchuelo-Gómez Á, García-Azorín D, Guerrero ÁL, de Luis-García R, Rodríguez M, Aja-Fernández S: Alternative Microstructural Measures to Complement Diffusion Tensor Imaging in Migraine Studies with Standard MRI Acquisition. *Brain Sciences* 2020, 10:711.
  50. Schramm S, Börner C, Reichert M, Baum T, Zimmer C, Heinen F, Bonfert MV, Sollmann N: Functional magnetic resonance imaging in migraine: A systematic review. *Cephalalgia* 2023, 43:03331024221128278.
  51. Ishiyama S, Shibata Y, Ayuzawa S, Matsushita A, Matsumura A, Ishikawa E: The Modifying of Functional Connectivity Induced by Peripheral Nerve Field Stimulation using Electroacupuncture for Migraine: A Prospective Clinical Study. *Pain Medicine* 2022, 23:1560-1569.
  52. Planchuelo-Gómez Á, García-Azorín D, Guerrero ÁL, Aja-Fernández S, Rodríguez M, de Luis-García R: White matter changes in chronic and episodic migraine: a diffusion tensor imaging study. *The Journal of Headache and Pain* 2020, 21:1.
  53. Zhang H, Schneider T, Wheeler-Kingshott CA, Alexander DC: NODDI: Practical in vivo neurite orientation dispersion and density imaging of the human brain. *NeuroImage* 2012, 61:1000-1016.
  54. Seyedmirzaei H, Nabizadeh F, Aarabi MH, Pini L: Neurite Orientation Dispersion and Density Imaging in Multiple Sclerosis: A Systematic Review. *Journal of Magnetic Resonance Imaging* 2023, 58:1011-1029.
  55. Andica C, Kamagata K, Hatano T, Saito A, Uchida W, Ogawa T, Takeshige-Amano H, Zalesky A, Wada A, Suzuki M, et al: Free-Water Imaging in White and Gray Matter in Parkinson's Disease. In *Cells*, vol. 8; 2019.
  56. Nakaya M, Sato N, Matsuda H, Maikusa N, Shigemoto Y, Sone D, Yamao T, Ogawa M, Kimura Y, Chiba E, et al: Free water derived by multi-shell diffusion MRI reflects tau/neuroinflammatory pathology in Alzheimer's disease. *Alzheimer Dementia* 2022, 8:e12356.
  57. Kraguljac NV, Guerrieri M, Strickland MJ, Zhang H: Neurite Orientation Dispersion and Density Imaging in Psychiatric Disorders: A Systematic Literature Review and a Technical Note. *Biological Psychiatry Global Open Science* 2023, 3:10-21.
  58. Timmers I, Roebroek A, Bastiani M, Jansma B, Rubio-Gozalbo E, Zhang H: Assessing Microstructural Substrates of White Matter Abnormalities: A Comparative Study Using DTI and NODDI. *PLOS ONE* 2016, 11:e0167884.
  59. Penzes P, Cahill ME, Jones KA, VanLeeuwen J-E, Woolfrey KM: Dendritic spine pathology in neuropsychiatric disorders. *Nat Neurosci* 2011, 14:285-293.

60. Nazeri A, Mulsant BH, Rajji TK, Levesque ML, Pipitone J, Stefanik L, Shahab S, Roostaei T, Wheeler AL, Chavez S, Voineskos AN: Gray Matter Neuritic Microstructure Deficits in Schizophrenia and Bipolar Disorder. *Biological Psychiatry* 2017, 82:726-736.
61. Zhao J, Li J-b, Wang J-y, Wang Y-l, Liu D-w, Li X-b, Song Y-k, Tian Y-s, Yan X, Li Z-h, et al: Quantitative analysis of neurite orientation dispersion and density imaging in grading gliomas and detecting IDH-1 gene mutation status. *NeuroImage: Clinical* 2018, 19:174-181.
62. Parker TD, Slattey CF, Zhang J, Nicholas JM, Paterson RW, Foulkes AJM, Malone IB, Thomas DL, Modat M, Cash DM, et al: Cortical microstructure in young onset Alzheimer's disease using neurite orientation dispersion and density imaging. *Hum Brain Mapp* 2018, 39:3005-3017.
63. Yu-Chien W, M. MS, Jaroslaw H, Chandana K, A. FL, W. MT: Hybrid Diffusion Imaging in Mild Traumatic Brain Injury. *J Neurotrauma* 2018, 0:null.
64. Hara S, Hori M, Ueda R, Hayashi S, Inaji M, Tanaka Y, Maehara T, Ishii K, Aoki S, Nariai T: Unraveling Specific Brain Microstructural Damage in Moyamoya Disease Using Diffusion Magnetic Resonance Imaging and Positron Emission Tomography. *Journal of Stroke and Cerebrovascular Diseases* 2019, 28:1113-1125.
65. Sacco S, Caverzasi E, Papinutto N, Cordano C, Bischof A, Gundel T, Cheng S, Asteggiano C, Kirkish G, Mallott J, et al: Neurite Orientation Dispersion and Density Imaging for Assessing Acute Inflammation and Lesion Evolution in MS. *American Journal of Neuroradiology* 2020, 41:2219-2226.
66. Winston GP: The potential role of novel diffusion imaging techniques in the understanding and treatment of epilepsy. *Quantitative Imaging in Medicine and Surgery* 2015, 5:279-287.
67. Sone D, Sato N, Ota M, Maikusa N, Kimura Y, Matsuda H: Abnormal neurite density and orientation dispersion in unilateral temporal lobe epilepsy detected by advanced diffusion imaging. *NeuroImage: Clinical* 2018, 20:772-782.
68. Schwedt TJ, Chong CD: Medication Overuse Headache: Pathophysiological Insights from Structural and Functional Brain MRI Research. *Headache: The Journal of Head and Face Pain* 2017, 57:1173-1178.
69. Schmitz N, Admiraal-Behloul F, Arkink EB, Kruit MC, Schoonman GG, Ferrari MD, Van Buchem MA: Attack Frequency and Disease Duration as Indicators for Brain Damage in Migraine. *Headache: The Journal of Head and Face Pain* 2008, 48:1044-1055.
70. Smith SM: Tract-based spatial statistics. *NeuroImage* 2006, 31:1487-1505.
71. Szabó N, Kincses ZT, Párdutz Á, Tajti J, Szok D, Tuka B, Király A, Babos M, Vörös E, Bomboi G, et al: White matter microstructural alterations in migraine: A diffusion-weighted MRI study. *PAIN* 2012, 153:651-656.
72. Yu D, Yuan K, Qin W, Zhao L, Dong M, Liu P, Yang X, Liu J, Sun J, Zhou G, et al: Axonal loss of white matter in migraine without aura: a tract-based spatial statistics study. *Cephalalgia* 2013, 33:34-42.
73. Li XL, Fang YN, Gao QC, Lin EJ, Hu SH, Ren L, Ding MH, Luo BN: A Diffusion Tensor Magnetic Resonance Imaging Study of Corpus Callosum From Adult Patients With Migraine Complicated With Depressive/Anxious Disorder. *Headache: The Journal of Head and Face Pain* 2011, 51:237-245.
74. Rocca MA, Pagani E, Colombo B, Tortorella P, Falini A, Comi G, Filippi M: Selective diffusion changes of the visual pathways in patients with migraine: a 3-T tractography study. *Cephalalgia* 2008, 28:1061-1068.
75. Coppola G, Tinelli E, Lepre C, Iacovelli E, Di Lorenzo C, Di Lorenzo G, Serrao M, Pauri F, Fiermonte G, Bianco F, Pierelli F: Dynamic changes in thalamic microstructure of migraine without aura patients: a diffusion tensor magnetic resonance imaging study. *Eur J Neurol* 2014, 21:287-e213.
76. Coppola G, Di Renzo A, Tinelli E, Iacovelli E, Lepre C, Di Lorenzo C, Di Lorenzo G, Di Lenola D, Parisi V, Serrao M, et al: Evidence for brain morphometric changes during the migraine cycle: A magnetic resonance-based morphometry study. *Cephalalgia* 2015, 35:783-791.

77. Yuan K, Qin W, Liu P, Zhao L, Yu D, Dong M, Liu J, Yang X, von Deneen KM, Liang F, Tian J: Reduced fractional anisotropy of corpus callosum modulates inter-hemispheric resting state functional connectivity in migraine patients without aura. *PLoS One* 2012, 7:e45476.

**Disclaimer/Publisher's Note:** The statements, opinions and data contained in all publications are solely those of the individual author(s) and contributor(s) and not of MDPI and/or the editor(s). MDPI and/or the editor(s) disclaim responsibility for any injury to people or property resulting from any ideas, methods, instructions or products referred to in the content.