

Article

Not peer-reviewed version

Tumor and Tumor-Like Lesions in Red Foxes (*Vulpes vulpes*) from Croatia

Šimun Naletilić, [Ivan-Conrado Šoštarić-Zuckermann](#)*, [Željko Mihaljević](#)

Posted Date: 21 December 2023

doi: 10.20944/preprints202312.1648.v1

Keywords: Red fox, *Vulpes vulpes*, tumor, tumor-like lesion, Croatia



Preprints.org is a free multidiscipline platform providing preprint service that is dedicated to making early versions of research outputs permanently available and citable. Preprints posted at Preprints.org appear in Web of Science, Crossref, Google Scholar, Scilit, Europe PMC.

Copyright: This is an open access article distributed under the Creative Commons Attribution License which permits unrestricted use, distribution, and reproduction in any medium, provided the original work is properly cited.

Article

Tumor and Tumor-Like Lesions in Red Foxes (*Vulpes vulpes*) from Croatia

Šimun Naletilić¹, Ivan-Conrado Šoštarić-Zuckermann^{2,*} and Željko Mihaljević¹

¹ Croatian Veterinary Institute, Savska Cesta 143, 10000 Zagreb, Croatia 1; naletilic@veinst.hr (S.N.); miha@veinst.hr (Z.M.)

² Faculty of Veterinary Medicine, University of Zagreb, Heinzelova 55, 10000 Zagreb, Croatia

* Correspondence: isostaric@vef.unizg.hr

Simple Summary: Red fox (*Vulpes vulpes*), a member of the *Canidae* family, is found on all continents except Antarctica. In Croatia red foxes are indigenous wild species which inhabit both the coastal and continental regions of the country. Neoplastic diseases are the leading cause of mortality in pet dogs, but wild members of the *Canidae* family can also develop tumors. Tumors in non-domestic canids are scarce, however, the true prevalence and diversity of these tumors are likely underestimated due to limited research. So far, only a limited number of tumors were observed among the red fox population, either in their natural habitat or in captivity. The lack of wide scale research on incidence of neoplasia in the population of wild carnivora species in Croatia underscores the need for further investigation to enhance our understanding of tumors in foxes. In this study, conducted on a sample of 1,890 red foxes, five tumor or tumor-like lesions were identified. These included two Meibomian gland adenomas, two collagenous hamartomas and one teratoma. This research is the first of this kind in Croatia, shedding light on the occurrence and types of tumors in the red fox population.

Abstract: The red fox, found on all continents except Antarctica, occupies diverse habitats. In Croatia it is an indigenous wild species with a population density of 0.7 animals per square kilometer. While tumors in wild animals from the *Canidae* family are scarce, the true prevalence and diversity of tumors are likely underestimated due to limited research. So far, a limited number of tumors were observed among the red fox population, either in their natural habitat or in captivity. As part of the National rabies control program, we examined 1,890 red fox carcasses over a four-year period. Our focus was on identifying abnormalities on the skin and internal organs that suggest potential neoplastic proliferation. Five red foxes, three males and two females, were found to have growths resembling potential tumors. Their age distribution spanned from 2 to 7 years. Microscopic investigation revealed two collagenous hamartomas, two Meibomian gland adenomas and one intra-abdominal teratoma within a cryptorchid testis. This retrospective study aims to provide a comprehensive description of tumor and tumor-like lesions observed in free-range red foxes from Croatia, marking the first research of its kind in Croatia.

Keywords: red fox; *Vulpes vulpes*; tumor; tumor-like lesion; Croatia

1. Introduction

The *Canidae* family comprises approximately 35 species, including the red fox (*Vulpes vulpes*), which is considered to be the most geographically widespread member of this family [1,2]. They are found on all continents except Antarctica and occupy diverse habitats, including urban areas and nature, owing to their remarkable ability to adapt to various environments and food resources [2,3]. Red foxes in Croatia are considered indigenous wild species, with a population density estimated at 0.7 animals per square kilometer [4]. They are found in a wide range of habitats, including coastal and continental areas, and are known to inhabit urban areas as well [3,4]. Due to their proximity to humans and domestic animals such as dogs, they can potentially act as reservoirs for infectious and zoonotic agents [5]. Orphanhood is the most common cause of death in young foxes, while other categories of foxes most frequently die as a result of trauma or mange [6,7]. While these mentioned factors contribute to the mortality of different age categories of foxes, it is noteworthy that neoplastic

diseases emerge as the primary cause of death in dogs [8]. Considering these factors, especially given the shared family classification of foxes and dogs, it is prudent to investigate the prevalence of tumors in the red fox population. The occurrence of neoplastic disease in wildlife has been observed to lead to substantial rates of morbidity and mortality [9]. The prevalence of cancer in captive animals has been noted to be greater in comparison to their counterparts in the wild [10]. The extended lifespan of captive animals can be attributed to improved veterinary management and care [10]. Tumors occurring in non-domestic canids are scarce and the true prevalence and diversity of tumors are likely underestimated due to limited research [1]. It is generally accepted that the spectrum of tumor types seen in domestic dogs may also be present in wild species [1]. So far, only a limited number of neoplasms has been observed among the red fox population, both in their natural habitat and in captive settings, and there is a dearth of information regarding the prevalence of these tumors within this particular wild species. The majority of the documented cases consist of isolated reports of incidentally discovered tumors, with only rare instance of their inclusion in comprehensive systematic investigations. Within 873 examined red foxes from Denmark authors found only one tumor which was apparently an insulin-producing islet cell tumor [11]. No instances of neoplasms were detected in a study conducted on a population of 530 red foxes in Germany [12]. A study conducted in Austria in 1999 identified the presence of mammary adenocarcinoma in a female red fox [12]. A publication in Italy documented a case of renal cell carcinoma in a red fox [13]. The occurrence of thyroid C-cell carcinoma with amyloid was documented in a 15-year-old red fox bred at Akita Ohmoriyama Zoo [14]. Individual case reports described occurrence of adenosquamous carcinoma [15] seminoma, teratoma [16] and a lipoma [17]. There are also reported cases of tumors in fennec fox (*Vulpes zerda*) and swift fox (*Vulpes velox*) that belong to genus *Vulpes*. The fennec fox population has a significant incidence of hepatocellular carcinoma [18]. Furthermore, individual cases of tumors in the fennec fox have been documented, such as oral melanoma and thyroid gland adenoma [19] and nephroblastoma [20]. In addition, a single case of intestinal adenocarcinoma in a swift fox was also documented [21]. There is a lack of comparable research on the population of wild carnivora species in Croatia, but there have been two retrospective studies on the incidence of canine tumors in the dog population of Croatia. In the first study, an estimation of tumor prevalence was conducted in the overall canine population. The findings revealed that most of the tumors were malignant, with the primary sites of origin being the skin and subcutaneous tissues. This was followed by tumors originating from the mammary glands and the genital region. The prevailing tumor types identified in the study were mammary tubulopapillary carcinoma, mast cell tumor, and fibrosarcoma [22]. The second study exclusively examined tumors found in indigenous Croatian dog breeds. The findings indicate that a majority of these tumors were malignant, with a higher prevalence observed in the skin, mammary glands, and hemolymphatic system [23].

Taking into consideration the aforementioned observations, the objective of this retrospective study is to provide a comprehensive description of tumor and tumor-like lesions observed in free-range red foxes from the central region of Croatia. This research, being the first of its kind conducted in Croatia and in this part of Europe, aims to enhance our understanding of tumor prevalence in wildlife and contribute valuable insights for conservation strategies.

2. Materials and Methods

A systematic examination was conducted on red fox (*Vulpes vulpes*) carcasses submitted to the Laboratory of pathology at Croatian Veterinary Institute in Zagreb over a four-year period, spanning from June 2019 to June 2023. These carcasses were obtained as part of the rabies control program mandated by the Croatian Ministry of Agriculture, Veterinary, and Food Safety Directorate. A methodical and thorough protocol was followed during the necropsy of all submitted carcasses. This protocol included a thorough examination of the skin and its formations, external genitalia, the mucous membranes and a systematic examination of the internal organs, beginning with the oral cavity and continuing through the neck, chest, abdominal cavity, and head. During the examination of deceased red fox specimens, special emphasis was placed on the detection of potential tumors. Based on the visual characteristics and growth patterns these abnormalities were classified as tumors

and tumor-like or nontumorous. All these tumor or tumor-like lesions were meticulously documented through photography and subsequently completely extracted and placed in adequate containers for fixation in a 10% neutral formalin for a period of 24 to 48 hours. A standard protocol for routine histology was followed, including dehydration, embedding in paraffin blocks, and cutting serial 4 µm thick slices. The sections were stained with hematoxylin and eosin and prepared for examination under a microscope

Additionally, the sex of each fox was noted and their age was estimated using the teeth, following a previously established protocol [23].

Using an Axio Imager.A2 microscope (Zeiss, Germany), all histology slides were examined and images were captured with a Digicyte BigEye microscope camera.

3. Results

A total of 1,890 fox carcasses were delivered between June 2019 and June 2023 as part of the Croatian Ministry of Agriculture, Veterinary and Food Safety Directorate's rabies control program. There were eleven counties from which red foxes originated: Krapina-Zagorje, Varaždin, Međimurje, Karlovac, Lika-Senj, Sisak-Moslavina, Bjelovar-Bilogora, Brod-Posavina, Požega-Slavonia, and Dubrovnik-Neretva. Following a thorough examination as outlined in the materials and methods, tumor or tumor-like lesions were found in five foxes (0.2645%; CI 0.08595-0.61628). Only five red fox carcasses out of the total number of foxes examined had growths that were classified as tumors or tumor-like (Table 1).

Table 1. Red foxes with detected tumor and tumor-like lesion; M-male; F- female.

Animals	Sex	Age	Parts of body	Necropsied	Diagnosis
Red fox (<i>Vulpes vulpes</i>)	M	2	Intraabdominal	2020	Teratoma
Red fox (<i>Vulpes vulpes</i>)	M	4	Upper eyelid	2021	Meibomian gland adenoma
Red fox (<i>Vulpes vulpes</i>)	F	4	Ventral abdomen	2022	Collagenous hamartoma
Red fox (<i>Vulpes vulpes</i>)	F	5	Lower eyelid	2023	Meibomian gland adenoma
Red fox (<i>Vulpes vulpes</i>)	M	7	Nose	2023	Collagenous hamartoma

Out of these five foxes three were males while the remaining two were females. The age distribution spanned from 2 to 7 years, with a mean age of 4.4 years, indicating a relatively young population. Within the five tumor/tumor-like lesions observed, four were located on the integumentary system, specifically in the regions encompassing the lower and upper eyelids, nose, and ventral abdomen. The fifth tumor was found within the abdominal cavity. Histological examination of the tumor/tumor-like lesions on the fox's skin revealed two of these as Meibomian gland adenomas (Figures 1 and 2), another two as collagenous hamartomas (Figures 3 and 4), while the intra-abdominal outgrowth was diagnosed as a teratoma (Figure 5) within a cryptorchid testis.

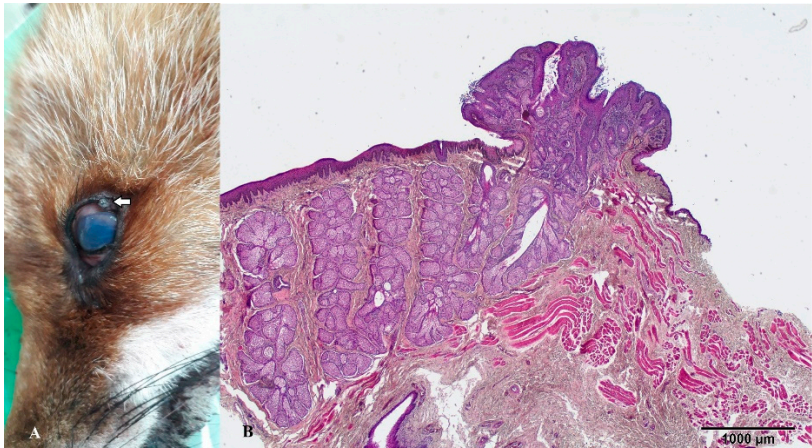

Figure 1. A) Gross appearance of the Meibomian gland adenoma on the upper eyelid. B) Microscopic appearance of the same lesion depicting a well circumscribed, benign, intradermal lobular tumor.

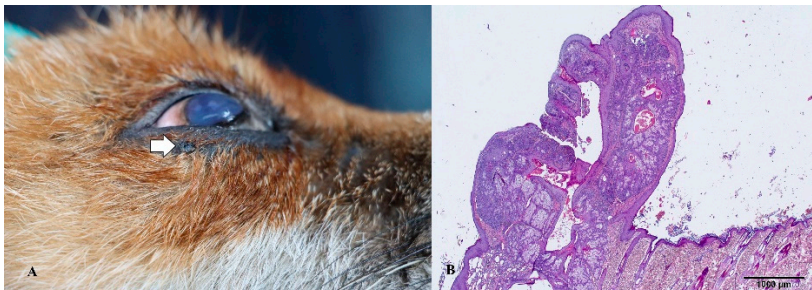

Figure 2. A) Gross appearance of the Meibomian gland adenoma on the lower eyelid (arrow). B) Microscopic appearance of the same lesion depicting a well circumscribed, benign, intradermal lobular tumor with visible ductal dilation.

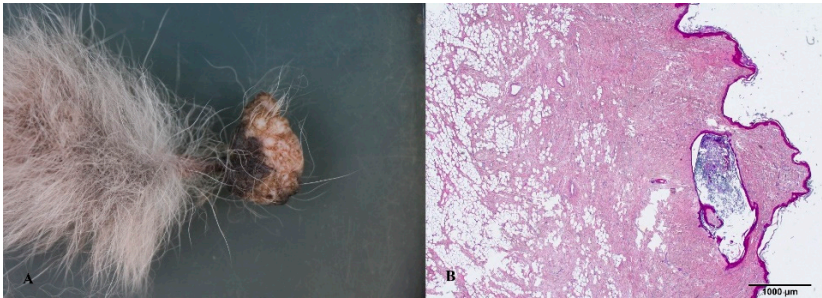

Figure 3. (A) Gross appearance of the collagenous hamartoma removed from the abdomen. (B) Microscopic appearance of the same lesion with visible bundles of cell poor collagenous tissue with one dilated hair follicle.

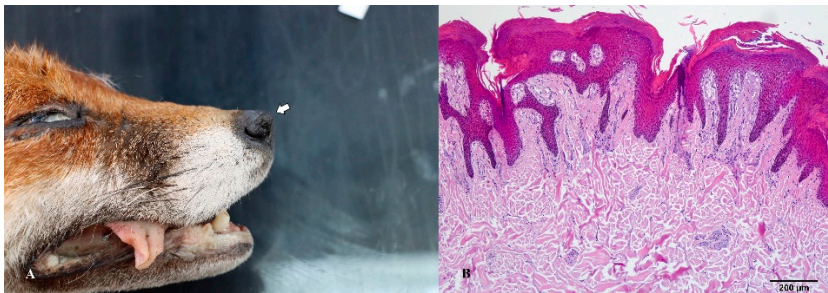

Figure 4. A) Gross appearance of the collagenous hamartoma on nose apex (arrow). B) Microscopic picture with visible bundles of collagenous tissue and epidermal hyperkeratosis.

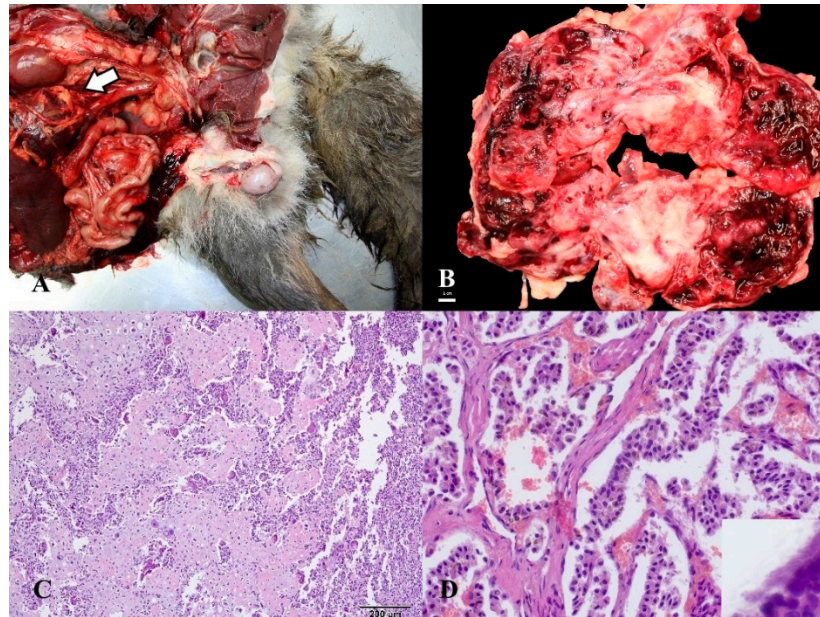

Figure 5. A) Gross position of the teratoma inside the abdomen, between spleen and kidney (arrow). B) Cross section of teratoma with a central connective tissue and a vascular part with multiple blood spaces on both sides. C) Microscopic appearance of the central part with cartilage formation, osteoid and multinuclear osteoclasts. D) Microscopic appearance of elongated, prism-shaped epithelial cells with well-developed cilia on their surface (insert photo).

The dermal structures present on the upper and lower eyelids exhibited a resemblance to a cauliflower, characterized by a polypoid morphology. On the cross section, these tumors were of grey to white color. The histological examination revealed a notable increase in the number of sebaceous glands, accompanied by a thin layer of non-proliferative cells, within a mild increase in the collagenous stroma. The presence of multifocal infiltration of inflammatory cells was also observed.

Collagenous mesenchymal structures were observed on the abdominal and nasal regions of two red fox specimens. The abdominal tumor like lesion was characterized by a circular shape, accompanied by a stalk that connected the outgrowth with the abdominal skin. The observed cross-section exhibited a white-gray color, characterized by a connective tissue framework. The nasal outgrowth exhibited a prominent growth at the apex of the nose, resembling a horn. Upon examination, the cross-sectional view revealed a white-gray color, accompanied by a connective tissue arrangement. From a histological perspective, it can be observed that both tumor-like lesions consisted of excessive amounts of dermal collagen. The arrangement of the fiber pattern had a resemblance to the organization of collagen bundles in the dermis.

A teratoma was detected in a juvenile male with undescended testicles who was shot during a legal hunting. The carcass exhibited moderate cachexia. There was a single testicle located within the scrotum (a unilateral cryptorchid). Within the abdominal cavity, there was a mass that had an irregularly circular shape and a diameter of approximately 22 cm. This formation was connected to the mesentery through adhesions. The mass encompassed 25% of the abdominal cavity. The cross-section exhibited a central compact region, which was yellow, consisting of a connective tissue structure with multiple localized areas of mineralization. There was a vascular region on both sides that contained multiple blood-filled spaces. From a histological point of view, we observed regions of cartilage formation with osteoid and multinuclear osteoclasts. Within the vascular region of the tumor, there were regions enclosed by connective tissue that frequently contained elongated, prism-shaped epithelial cells with well-developed cilia on their surface. The identification of two distinct cell types, each corresponding to one of the embryonic germ layers, led to the diagnosis of teratoma.

4. Discussion

Foxes, belong to the canid family and are the most numerous predator species found throughout Croatia [4]. According to many authors they serve as potential reservoirs for a wide range of infectious diseases and zoonotic pathogens, including the rabies virus, *Trichinella spp.*, *Echinococcus spp.*, *Leptospira* [24,25] and *Salmonella spp.* [26]. The primary cause of mortality among foxes is commonly attributed to instances of being orphaned (33%), followed by trauma (27%) and sarcoptic mange (17%) [6]. The examination of observed pathological alterations in the organ systems of foxes in Germany revealed that the gastrointestinal system is the most commonly affected, followed by the respiratory, genitourinary, cardiovascular, integumentary, nervous, and lastly, the musculoskeletal system [2]. Based on the findings of these studies, it has been observed that foxes, along with other animal species, possess the potential to acquire various diseases with diverse origins. Tumors pose a significant risk to wild animals, with certain types leading to elevated mortality rates among specific vertebrate populations [9,27]. A significant proportion of these tumors are caused by viruses [27].

To date, no research has been conducted in Croatia on this matter, thus precluding any direct comparison of findings with existing studies on tumor occurrence in wild animals that belong to family *Canidae*. However, we will proceed to compare the obtained results with established data on tumor prevalence in domestic dogs within Croatia, but also with data of reported tumors in foxes.

This study represents the initial investigation carried out in Croatia, aiming to analyze tumor and tumor-like lesions in red foxes within this specific region of Europe. In our study, it was observed that among a sample size of 1,890 foxes, just 5 individuals had the presence of a tumor or tumor-like lesion, which was comparatively elevated prevalence when compared to other regions in Europe. The salient feature of these findings is that all identified lesions were observed in red foxes living in their natural habitat, and furthermore, all tumors were classified as benign. This stands in contrast to previous studies where the majority of tumors in foxes were found to be malignant [12–15,18–21]. This number of only five animals with tumor or tumor-like lesion is relatively low when compared with the considerably high incidence of tumors in canines, where it stands as the primary cause of mortality [8,22,28]. Three individuals were identified as males, representing 60% of the animals, while two individuals were identified as females (40%). Although this is a very small sample size, this is consistent with previous studies in foxes, which have shown a higher prevalence of tumors in male animals compared to females. When considering only red foxes in the reported cases, there is a higher incidence of tumors in female red foxes. Also, these findings correspond with previous studies conducted on dogs [22,28]. In our study relatively young population (mean age 4.4 year) of foxes had tumors and tumors-like lesion, that contrasts findings in dogs, where tumors were predominantly observed in animals of middle or older age [8,22,28], but also most of reports on tumors occurrences among foxes have highlighted a higher prevalence among older individuals, particularly those held in captivity [14,15,17–21]. The majority of these established tumorous lesions (80%) were found on the skin, while the remaining one was located in the abdomen (20%). This distribution aligns with findings from studies conducted on dogs, which have consistently reported a higher prevalence of skin tumors compared to tumors in other organ systems [22,28]. However, this does not align with the documented tumors in foxes, where only a single case of a cutaneous or subcutaneous tumor was described, this being subcutaneous lipoma [17].

In our study, it was observed that all skin tumors that were identified were benign tumors or tumor-like lesions, specifically meibomian gland adenoma and collagenous hamartoma. This corresponds with the previously documented data in foxes, where so far no malignant skin tumors were detected, and the only tumor detected was previously mentioned lipoma case [17]. Interestingly this contrasts with the data in dogs, where skin tumors are predominantly malignant [22,28].

Eyelid neoplasms are the predominant periocular tumors in elderly canines, with the majority being unilateral, benign, and slow-growing. [29]. Meibomian gland adenoma arises from tarsal glands (meibomian glands) from inner aspect of eyelid, and frequently encountered benign neoplasm affecting the eyelids of canines [30]. Typically, they manifest as small, raised tumors with an irregular surface and pink, grey, or black color. [29,30] as in our cases. According to our research, solitary

masses on the lower and upper eyelids represent 40% of all detected tumor lesions, or 50% of detected skin tumor.

Collagen hamartomas are common solitary and nodular tumor-like lesions in dogs [31,32]. Lesions can manifest on various regions of the body, although they are most commonly found on the head and limbs [31]. In the specific case of a red fox, we observed the presence of lesions on the nose, while in other instances, they were located in the caudal abdomen region. The histological findings in red foxes, align with the hamartomas in dogs.

A tumor that was discovered inside the abdomen, originated from an undescended testis in a 2-year-old fox. Cryptorchidism represents the prevailing anomaly in sexual development among juvenile males [33]. It occurs most often in stallions [34] but is also a frequent clinical findings in dogs [33]. Ninety percent of tumors of the male dog genital system are testicular tumors, which are the second most common type of tumor in male dogs [35]. The most prevalent type of tumor in the testis of dogs is Leydig cell tumor, but Sertoli cell tumor and seminoma are more prevalent in cryptorchids [33,36] which is not the case in this red fox where we detected testicular teratoma. Teratomas are uncommon tumors in dogs [37] that are formed of abnormal tissue originating from at least two, and frequently all three, germinal layers [34,38]. Typically, they are composed of histologically benign well-differentiated tissue [39]. Macroscopically this type of tumor is characterized by multiple cystic formations often with the presence of hair and secretions containing mucoid or sebaceous substance, and also solid masses of yellow and white composition, consisting of fibrous, adipose, cartilaginous, and bony tissue [33] which corresponds to macroscopic appearance of teratoma in our case. On histology, we detected tissues derived from two embryonic germ layers which fulfils the criteria for diagnosis of teratoma.

Arguably, the most influential factor of this study, skewing our results, was the young age of the examined fox population, which can be seen as a crucial limiting factor. The majority of foxes observed were either young individuals or mature juveniles, which contrasts the data available for dogs, where the highest number of dogs affected by tumors are older animals. An additional aspect influencing the data is the inability to comprehensively study the entire fox population in Croatia, contrasting dogs, which are predominantly registered and supervised by their owners. The final factor that partially restricts the scope of the subject study is the potential occurrence of very small tumors either on the skin or within the internal organs which might have been overlooked.

Despite the study's limitations, it must be emphasized that a substantial sample of foxes was analyzed, offering valuable insights into tumor occurrence in this wild animal species that is difficult to study. Undoubtedly, this study represents the initial research of its kind in Croatia, necessitating a more comprehensive and methodical examination to acquire additional data that will address the deficiencies identified by this study.

5. Conclusions

This study marks the inaugural investigation of its kind in Croatia, presenting a unique modality to explore tumorous and tumor-like lesions in foxes within this specific region of Europe. It lays the groundwork for future surveillance of these lesions in foxes living in their natural habitat. The identification of a limited number of tumors is likely linked to the young age of all the animals involved, since it is widely acknowledged that tumorous lesions predominantly appear in older canines.

To improve the accuracy of the analysis, it is crucial to systematically monitor the elderly fox population over an extended period. This will contribute to a more comprehensive understanding of the prevalence and nature of these lesions in the long term.

Author Contributions: Conceptualization, Š.N., I.C.Š.Z. and Ž.M.; methodology Ž.M.; formal analysis, Š.N. and I.C.Š.Z.; investigation Š.N.; data curation, Š.N. and Ž.M.; writing—original draft preparation, Š.N.; writing—review and editing, Š.N., I.C.Š.Z., Ž.M.; supervision, I.C.Š.Z., Ž.M. All authors have read and agreed to the published version of the manuscript.

Funding: This research received no external funding.

Institutional Review Board Statement: The authors confirm that the ethical policies of the journal, as outlined in the notes on the journal's author guidelines page, have been adhered to. All animals included in the study were collected according to an ongoing rabies annual monitoring program in Croatia prescribed by the Croatian Ministry of Agriculture, Veterinary and Food Safety Directorate. No animals were sacrificed specifically for the purpose of this study. This research did not involve any animal experiments.

Informed Consent Statement: Not applicable.

Data Availability Statement: The data presented in this study are available on request from the first author.

Acknowledgments: We express our gratitude to Angela Bradarić and Mario Maršić for their technical support.

Conflicts of Interest: The authors declare no conflict of interest.

References

1. Terio, K.A.; McAloose, D.; St. Léger, J. *Pathology of Wildlife and Zoo Animals*; Academic press an imprint of Elsevier: London, UK, 2018; pp. 229-262.
2. Lempp, C.; Jungwirth, N.; Grilo, M.L.; Reckendorf, A.; Ulrich, A.; van Neer, A.; Bodewes, R.; Pfankuche, V.M.; Bauer, C.; Osterhaus, A.D.M.E.; et al. Pathological Findings in the Red Fox (*Vulpes vulpes*), Stone Marten (*Martes foina*) and Raccoon Dog (*Nyctereutes procyonoides*), with Special Emphasis on Infectious and Zoonotic Agents in Northern Germany. *PLoS One* **2017**, *12*, e0175469. doi:10.1371/journal.pone.0175469.
3. Galov, A.; Sindičić, M.; Andreanszky, T.; Čurković, S.; Deždek, D.; Slavica, A.; Hartl, G.B.; Krueger, B. High Genetic Diversity and Low Population Structure in Red Foxes (*Vulpes vulpes*) from Croatia. *Mamm. Biol.* **2014**, *79*, 77–80. doi:10.1016/j.mambio.2013.10.003.
4. Slavica, A.; Severin, K.; Čač, Ž.; Cvetnić, Ž.; Lojkić, M.; Deždek, D.; Konjević, D.; Pavlaka, M.; Bundiščak, Z. Model širenja silvatične bjesnoće na teritoriju Republike Hrvatske tijekom perioda od trideset godina. *Vet.Stanica* **2010**, *41*, 199–217.
5. Ebani, V.V.; Trebino, C.; Guardone, L.; Bertelloni, F.; Cagnoli, G.; Nardoni, S.; Sel, E.; Wilde, E.; Poli, A.; Mancianti, F. Occurrence of Bacterial and Protozoan Pathogens in Red Foxes (*Vulpes vulpes*) in Central Italy. *Animals* **2022**, *12*, 2891. doi:10.3390/ani12202891.
6. Kelly, T.R.; Sleeman, J.M. Morbidity and Mortality of Red Foxes (*Vulpes vulpes*) and Gray Foxes (*Urocyon cinereoargenteus*) Admitted to the Wildlife Center of Virginia, 1993–2001. *J. Wildl. Dis.* **2003**, *39*, 467–469. doi:10.7589/0090-3558-39.2.467.
7. Willebrand, T.; Samelius, G.; Walton, Z.; Odden, M.; Englund, J. Declining Survival Rates of Red Foxes *Vulpes vulpes* during the First Outbreak of Sarcoptic Mange in Sweden. *Wildl. Biol.* **2021**, *2022*. doi:10.1002/wlb3.01014.
8. Dias-Pereira, P. Morbidity and Mortality in Elderly Dogs – a Model for Human Aging. *BMC Vet. Res.* **2022**, *18*, 457. doi:10.1186/s12917-022-03518-8.
9. McAloose, D.; Newton, A.L. Wildlife Cancer: A Conservation Perspective. *Nat. Rev. Cancer* **2009**, *9*, 517–526. doi:10.1038/nrc2665.
10. Tidière, M.; Gaillard, J.M.; Berger, V.; Müller, D.W.H.; Bingaman Lackey, L.; Gimenez, O.; Clauss, M.; Lemaître, J.F. Comparative Analyses of Longevity and Senescence Reveal Variable Survival Benefits of Living in Zoos across Mammals. *Sci. Rep.* **2016**, *6*, 36361. doi:10.1038/srep36361.
11. Elvestad, K.; Henriques, U.V.; Kroustrup, J.P. Insulin-Producing Islet Cell Tumor in an Ectopic Pancreas of a Red Fox (*Vulpes vulpes*). *J. Wildl. Dis.* **1984**, *20*, 70–72. doi:10.7589/0090-3558-20.1.70.
12. Janovsky, M.; Steineck, T. Adenocarcinoma of the Mammary Gland in a Red Fox from Austria. *J. Wildl. Dis.* **1999**, *35*, 392–394. doi:10.7589/0090-3558-35.2.392.
13. Degli Uberti, B.; Mariani, U.; Restaino, G.; De Luca, G.; Anzalone, A.; Guida, M.; D'Alessio, N.; D'Amore, M. Caso report di un carcinoma renale in una volpe (*Vulpes vulpes*) in regione campania.; Società Italiana di Diagnostica di Laboratorio Veterinaria (SIDiLV): Perugia, 2018; p. 125.
14. Hirayama, K.; Kagawa, Y.; Nihtani, K.; Taniyama, H. Thyroid C-Cell Carcinoma with Amyloid in a Red Fox (*Vulpes vulpes schrenckii*). *Vet. Pathol.* **1999**, *36*, 342–344. doi:10.1354/vp.36-4-342.
15. Fukui, D.; Bando, G.; Ishikawa, Y.; Kadota, K. Adenosquamous Carcinoma with Cilium Formation, Mucin Production and Keratinization in the Nasal Cavity of a Red Fox (*Vulpes vulpes schrenckii*). *J. Comp. Pathol.* **2007**, *137*, 142–145. doi:10.1016/j.jcpa.2007.05.004.
16. Hayes, H.M.; Sass, B. Testis Neoplasia in Captive Wildlife Mammals: Comparative Aspects and Review. *J. Zoo Anim. Med.* **1987**, *18*, 162. doi:10.2307/20094835.
17. Jeong, D.; Yang, J.; Kong, J.; Lee, B.; Lee, J.; Park, S.; Lee, S.; Seok, S.; Hong, I.; Lee, H.; et al. A Subcutaneous Lipoma in a Male Red Fox. *J. Vet. Clin.* **2015**, *32*, 278–281. doi:10.17555/jvc.2015.06.32.3.278.
18. Monahan, C.F.; Garner, M.M.; Kiupel, M. Hepatocellular neoplasms in captive fennec foxes (*Vulpes zerda*). *J. Zoo Wildl. Med.* **2018**, *49*, 996–1001. doi:10.1638/2018-0034.1.
19. Gray, K.N.; Harwell, G.; Tsai, C.C. Multiple primary tumors in a fennec fox (*Fennecus zerda*). *J. Wildl. Dis.* **1982**, *18*, 369–371. doi:10.7589/0090-3558-18.3.369.

20. Dillberger, J.E.; Citino, S.B. A Malignant Nephroblastoma in an Aged Fox (*Fennecus zerda*). *J. Comp. Pathol.* **1987**, *97*, 101–106. doi:10.1016/0021-9975(87)90134-4.
21. Choudhary, S.; Andrews, G.A.; Carpenter, J.W. Small intestinal adenocarcinoma with carcinomatosis in a swift fox (*Vulpes velox*). *J. Zoo Wildl. Med.* **2015**, *46*, 596–600. doi:10.1638/2014-0147.1.
22. Šošćarić, I.-C.; Hohšteter, M.; Artukovi, B.; Sabo, R. Incidence and Types of Canine Tumours in Croatia. *Vet. arhiv* **2013**, *83*, 31–45.
23. Roulichová, J.; Anděra, M. Simple Method of Age Determination in Red Fox, *Vulpes vulpes*. *Folia Zool.* **2007**, *56*, 440–444.
24. Celva, R.; Crestanello, B.; Obber, F.; Dellamaria, D.; Trevisiol, K.; Bregoli, M.; Cenni, L.; Agreiter, A.; Danesi, P.; Hauffe, H.C.; et al. Assessing Red Fox (*Vulpes vulpes*) Demographics to Monitor Wildlife Diseases: A Spotlight on *Echinococcus multilocularis*. *Pathogens* **2022**, *12*, 60. doi:10.3390/pathogens12010060.
25. Bandelj, P.; Blagus, R.; Vengušt, G.; Žele Vengušt, D. Wild Carnivore Survey of *Echinococcus* Species in Slovenia. *Animals* **2022**, *12*, 2223. doi:10.3390/ani12172223.
26. Gambi, L.; Ravaoli, V.; Rossini, R.; Tranquillo, V.; Boscarino, A.; Mattei, S.; D'incau, M.; Tosi, G.; Fiorentini, L.; Donato, A.D. Prevalence of Different *Salmonella enterica* Subspecies and Serotypes in Wild Carnivores in Emilia-Romagna Region, Italy. *Animals* **2022**, *12*, 3368. doi:10.3390/ani12233368.
27. Pesavento, P.A.; Agnew, D.; Keel, M.K.; Woolard, K.D. Cancer in Wildlife: Patterns of Emergence. *Nat. Rev. Cancer* **2018**, *18*, 646–661. doi:10.1038/s41568-018-0045-0.
28. Zagradišnik, M.; Židak, H.; Huber, D.; Buhin, I.M.; Vlahović, D.; Severin, K.; Hohšteter, M. Pojavnost neoplazija u hrvatskih autohtonih pasmina pasa: retrospektivna analiza tijekom desetogodišnjeg razdoblja. *Hrvat. vet. vjesn.* **2023**, *31*, 32–40.
29. Wang, S.-L.; Dawson, C.; Wei, L.-N.; Lin, C.-T. The Investigation of Histopathology and Locations of Excised Eyelid Masses in Dogs. *Vet. Rec. Open* **2019**, *6*, e000344. doi:10.1136/vetreco-2019-000344.
30. Goldschmidt, M. H.; Goldschmidt, K. H. Epithelial and Melanocytic Tumors of the Skin. In *Tumors in Domestic Animals*, 5th ed., Meuten, D. J., John Wiley & Sons Inc.: Ames, Iowa, 2017, pp. 111.
31. Hendrick, M.J. Mesenchymal Tumors of the Skin and Soft Tissues. In *Tumors in Domestic Animals*, 5th ed., Meuten, D. J., John Wiley & Sons Inc.: Ames, Iowa, 2017, pp. 152.
32. Gross, T. L.; Ihrke, P. J.; Walder, E. J.; Affolter, V. K. *Skin Diseases of the Dog and Cat: Clinical and Histopathologic Diagnosis*, 2nd ed.; Blackwell Science Ltd.: Oxford, UK, 2005; pp 710-711.
33. Foster, R. A. Male Genital System. In *Jubb, Kennedy, and Palmer's Pathology of Domestic Animals*, 6th ed.; Maxie, M.G., Eds.; Elsevier: St. Louis, Missouri, 2016; Volume 3, pp. 465-510.
34. Dalen W. Agnew, D.W.; MacLachlan, N.J. Tumors of the Genital Systems. In *Tumors in Domestic Animals*, 5th ed., Meuten, D. J., John Wiley & Sons Inc.: Ames, Iowa, 2017, pp. 711.
35. North, S.; Banks, T.; Straw, R. Tumors of the urogenital tract. In *Small Animal Oncology, an introduction*; North, S., Banks, T., Straw, R., Eds.; Elsevier Saunders: Edinburgh, London, New York, Oxford, Philadelphia, St. Louis, Sydney, Toronto, 2009; pp. 151-172.
36. Morris, J.; Dobson, J. *Small Animal Oncology*. 1st ed.; Blackwell Science Ltd.; Oxford, UK, 2001;
37. Pêgas, G.R.A.; Monteiro, L.N.; Cassali, G.D. Extragonadal Malignant Teratoma in a Dog - Case Report. *Arq. Bras. Med. Vet. Zootec.* **2020**, *72*, 115–118. doi:10.1590/1678-4162-10434.
38. Makovicky, P.; Makarevich, A.; Makovicky, P.; Seidavi, A.; Vannucci, L.; Rimarova, K. Benign Ovarian Teratoma in the Dog with Predominantly Nervous Tissue: A Case Report. *Vet. Med.* **2022**, *67*, 99–104. doi:10.17221/55/2021-VETMED.
39. Nagashima, Y.; Hoshi, K.; Tanaka, R.; Shibazaki, A.; Fujiwara, K.; Konno, K.; Machida, N.; Yamane, Y. Ovarian and Retroperitoneal Teratomas in a Dog. *J. Vet. Med. Sci.* **2000**, *62*, 793–795. doi:10.1292/jvms.62.793.

Disclaimer/Publisher's Note: The statements, opinions and data contained in all publications are solely those of the individual author(s) and contributor(s) and not of MDPI and/or the editor(s). MDPI and/or the editor(s) disclaim responsibility for any injury to people or property resulting from any ideas, methods, instructions or products referred to in the content.