

Article

Not peer-reviewed version

Early and Late Complications after Cataract Surgery in Patients with Uveitis

[Gentian Bajraktari](#)^{*}, Tomislav Jukić, Miro Kalauz, Martin Oroz, Andrea Radolović Bertetić, [Nenad Vukojević](#)

Posted Date: 21 September 2023

doi: 10.20944/preprints202309.1409.v1

Keywords: uveitis-associated cataract; postoperative complications; phacoemulsification; uveitis; visual prognosis



Preprints.org is a free multidiscipline platform providing preprint service that is dedicated to making early versions of research outputs permanently available and citable. Preprints posted at Preprints.org appear in Web of Science, Crossref, Google Scholar, Scilit, Europe PMC.

Copyright: This is an open access article distributed under the Creative Commons Attribution License which permits unrestricted use, distribution, and reproduction in any medium, provided the original work is properly cited.

Article

Early and Late Complications after Cataract Surgery in Patients with Uveitis

Gentian Bajraktari ^{1,3,*}, Tomislav Jukić ^{1,2}, Miro Kalauz ^{1,2}, Martin Oroz ²,
Andrea Radolović Bertetić ² and Nenad Vukojević ^{1,2}

¹ University of Zagreb, School of Medicine, Department of Ophthalmology, Zagreb, Croatia

² University Hospital Center Zagreb, Department of Ophthalmology, Zagreb, Croatia

³ University Clinical Center of Kosovo, Clinic of Ophthalmology, Prishtina, Kosovo

* Correspondence: drgentian@gmail.com; Tel.: +383-44-337-659

Abstract: *Background and Objectives:* Uveitis, a prevalent eye disorder characterized by inflammatory processes, often leads to cataract formation and significant visual impairment. This study aimed to evaluate preoperative conditions and postoperative outcomes following cataract surgery in uveitis patients. *Materials and Methods:* A retrospective study was conducted at the University Hospital Center Rebro Zagreb, Croatia, involving uveitis patients who underwent cataract surgery between 2013 and 2022. Eligible patients had uveitic cataracts affecting visual acuity or posterior segment visualization in a "quiet eye" and were disease-inactive for at least three months. Patients with certain preexisting ocular conditions were excluded. Data collected included patient demographics, uveitis type, preoperative therapy, preexisting lesions, and postoperative outcomes such as visual acuity, intraocular pressure, central macular thickness, and complications. Statistical analysis was performed to identify risk factors associated with complications. *Results:* The study included 105 patients. After cataract surgery, there was a significant improvement in visual acuity at various time points, with 90% of eyes showing improvement. Intraocular pressure decreased over time. Central macular thickness increased at three months post-surgery but remained stable thereafter. Early and late complications were observed in 52.4% and 63.8% of eyes, respectively. The most common complications were posterior capsular opacification, macular edema, and epiretinal membrane. Factors associated with complications varied between early and late stages but included age, age at onset of uveitis, and uveitis type. *Conclusion:* Cataract surgery in uveitis patients presents challenges but can lead to significant visual improvement. This study highlights the importance of careful patient selection, preoperative and postoperative inflammation management, and precise surgical techniques. Although complications were common, they were manageable, and most patients experienced improved vision, emphasizing the benefits of cataract surgery in this population. However, future investigations should address the study's limitations and further refine perioperative strategies.

Keywords: uveitis-associated cataract; postoperative complications; phacoemulsification; uveitis; visual prognosis

1. Introduction

Uveitis is a prevalent eye disorder that results in structural and functional damage to the anterior and posterior segments of the eye due to inflammatory processes, leading to various complications [1,2]. Cataract formation is a common complication that often arises in patients with uveitis. It can affect approximately 50% to 78% of eyes with uveitis, and its development depends not only on the type of uveitis but also on factors such as the duration, intensity, and effectiveness of inflammation treatment [3-7]. Indeed, cataract incidence in uveitis is influenced markedly by steroid treatment factors, such as dose, duration, type, and application mode [8].

Patients with uveitis often require cataract surgery. It is suggested in the context of (1) phacoantigenic uveitis, (2) visually significant cataract in stable eyes with a good visual prognosis, (3) hindered posterior segment examination due to cataract, and (4) cataract extraction to enable visualization during posterior segment surgery [9]. Although, in eyes with uveitis cataract surgery presents several intraoperative and postoperative challenges, including issues like miotic pupil, synechiae, anterior segment bleeding, iris atrophy, excessive inflammation, high intraocular pressure

(IOP), and cystoid macular edema (CME) [10]. These factors require careful consideration and management to achieve successful outcomes and minimize complications.

Compared to healthy eyes, cataract surgery in uveitic eyes is more complex. The complexity of surgery in uveitis necessitates consideration throughout the entire perioperative period. Before cataract surgery in uveitis patients, ensuring three months of disease inactivity is necessary and carefully selecting the type, duration, and dosage of perioperative steroids is crucial for managing inflammation and reducing complications [11-15]. During the surgery itself, it is often necessary to use intravitreal steroids or perform additional procedures to address structural abnormalities, such as posterior synechiae [16,17]. Effective postoperative care in uveitic eyes is of utmost importance due to consistently higher complication rates compared to eyes without uveitis and the risk of complications arising from the potential worsening or relapsing of intraocular inflammation [18,19].

Prior studies have assessed the outcomes of cataract surgery in uveitis, generally showing good postoperative visual function. The aim of this study was to evaluate preoperative conditions and postoperative early and late outcomes after cataract surgery in patients with uveitis.

2. Materials and Methods

This retrospective study was conducted at the University Hospital Center Rebro Zagreb, Croatia. The objective was to identify all patients diagnosed with uveitis between 2013 and 2022, who later underwent cataract surgery in the affected eye.

Patients diagnosed with uveitis, who underwent cataract surgery for significant uveitic cataract affecting visual acuity or hampering posterior segment visualization in "a quiet eye," defined as having five or fewer cells per high-power field in the anterior chamber for at least 3 months, were included in the study.

All the patients with preexisting retinal pathologies such as diabetic retinopathy, hypertensive retinopathy, choroidal neovascularization, any other disease that could affect the retinal thickness or a history of previous ocular surgery or trauma were excluded from the study. Also, to minimize any potential influence on the study outcomes, we opted to exclude patients with pathologies that affected both eyes.

The data extracted from the clinical notes encompassed age, gender, age at surgery, type of uveitis, the existence of a uveitis-associated systemic disease, preexisting lesions, intraoperative and postoperative complications, as well as preoperative and postoperative best-corrected visual acuity (BCVA), intraocular pressure (IOP), central macular thickness (CMT), and macular volume (MV). The classification of uveitis diagnoses followed the International Uveitis Study Group classification of uveitis [20]. The following changes were considered as postoperative complications: glaucoma, raised IOP (over 25 mmHg that requires treatment), relapse of inflammation after surgery, posterior synechia (seclusion or oclusio pupillae), peripheral anterior synechia (PAS), a fibrinous reaction in the anterior chamber, iris bombe, anterior capsular fibrosis, IOL deposits, IOL intolerance, corneal edema, hypotony, posterior capsular opacification (PCO), epiretinal membrane (ERM), cystoid macular edema (CME), retinal detachment, optic atrophy. All complications occurring within 6 months were categorized as early complications, while complications manifesting after 6 months were classified as late complications. Ophthalmic evaluation, including BCVA, IOP, CMT, and MV was conducted at the following time points: 1-3 days before surgery, 1 month, 3 months, 6 months, and 12 months after surgery. For statistical analysis, the BCVA was recorded in Snellen form and then converted to a logarithm of the minimum angle of resolution (logMAR) notation. IOP was measured using the Goldman Applanation Tonometer following the application of tetracaine and fluorescein drops. The measurements were recorded in mmHg. CMT and MV were measured using the spectral domain - optical coherence tomography (OCT, Spectralis; Heidelberg Engineering, Heidelberg, Germany). Values were obtained from the retinal map analysis function.

To prevent the exacerbation of uveitis following surgery, all patients received topical 1% prednisolon or 0.1% dexamethason drops four times each day for 1 week, and oral prophylactic corticosteroid at a dose of 0.5 mg/kg/day for 2 weeks before the surgery, and then tapered. Patients with presumed herpetic uveitis were given oral acyclovir at a dosage of 800 mg/day for 1 month

before the surgery, even if they were in remission. No alterations were made to the immunosuppressive treatment protocols of the patients.

The phacoemulsification procedure was carried out by the same surgeon (M. K.). Iris retractors were used in patients with poorly dilated pupils if judged necessary. Continuous curvilinear capsulorhexis assisted by trypan blue was performed in patients with white cataracts. After completing the capsulorhexis, the lens nucleus was removed using phacoemulsification. The cortical material was removed using the irrigation/aspiration method, and then an intraocular lens (IOL) was implanted in the capsular bag. The incisions were sealed by corneal hydration, and a one-stitch corneal suture with 10-0 nylon was applied as needed. After finishing the surgery, as needed, a subconjunctival injection of 0.5 mL dexamethasone (1mg/mL) and 0.5 mL gentamicin (2mg/mL) was applied.

The patients were followed up after 1 day, 1 week, 1 month, 3 months, 6 months, and 12 months after surgery. All patients receiving immunosuppressants before surgery continued in their doses in post post-operative period. The postoperative medication regimen included topical 0.1% dexamethasone taken every 2 hours for 3 weeks and then tapered as needed. Prednisolone was prescribed orally at 30 mg/day for the initial 3 days, followed by 20 mg/day for 2 days, and finally 10 mg/day for 2 days. In severe cases, also subconjunctival injection of 4 mg dexamethasone was given as needed.

Statistical Analysis

All statistical analyses were performed using IBM SPSS Statistics for Windows, Version 23.0. Armonk, NY: IBM Corp. Categorical variables were expressed as percentages and continuous variables were expressed as mean ± SD. The normal distribution of the data was assessed using the Shapiro-Wilks W test. Pearson’s chi-square test was used for categoric variables to see the differences between variables, and an independent t-test, when there were 2 independent groups or ANOVA when there were more than 2 groups, was used for metric variables. To assess differences in pre and postoperative outcome levels, a paired sample t-test was employed. Logistic regression analysis was employed to identify the risk factors associated with postoperative complications. The factors of interest included age, gender, age at onset, types of uveitis, preoperative recurrences of uveitis, preoperative eye pathologies, and preoperative BCVA.

3. Results

This study comprised 105 patients (105 eyes). Five eyes of five patients were lost during the follow-up. To prevent any potential impact on the results, we excluded patients with pathologies affecting both eyes. Among these patient, 37 (35%) were male, and 68 (65%) were female. The mean age±SD was 44.33±23.70, with onset at 33.57±22.90 and surgery at 40.04±23.84 years. The anatomical diagnoses included anterior uveitis in 67 (64%) patients, intermediate uveitis in 18 (17%) patients, and panuveitis in 20 (19%) patients. Clinical diagnoses were categorized as follows: Idiopathic uveitis 46 (44%), anterior uveitis related to HLA-B27 20 (19%), juvenile idiopathic arthritis (JIA) 18 (17%), Herpes Simplex uveitis 3 (3%), Sarcoidosis 10 (10%), Behçet Disease (BD) 1 (1%), Fuchs Iridocyclitis (FI) 5 (5%), and Vogt-Koyanagi-Harada disease (VKH) 2 (2%) patients. The preoperative follow-up duration had a mean ± SD of 6.48±5.94 years, and all eyes were monitored up to 12 months postoperatively. Clinical and demographic data are presented in Table 1.

Table 1. Summary of patient demographics (N= 105 Eyes).

Characteristics	mean±SD or n (%)
Age (years)	44.33±23.70
Age at onset (years)	33.57±22.90
Age at surgery (years)	40.04±23.84

Time from onset to surgery (years)	6.48±5.94
Sex (male/female)	37/68 (35%/65%)
Anatomical classification	
Anterior	67 (64%)
Intermediate	18 (17%)
Panuveitis	20 (19%)
Diagnosis	
Idiopathic	46 (44%)
HLA-B27	20 (19%)
JIA	18 (17%)
Herpes Simplex	3 (3%)
Behçet Disease	1 (1%)
Sarcoidosis	10 (10%)
Fuchs Iridocyclitis	5 (5%)
Vogt-Koyanagi-Harada disease	2 (2%)
BCVA (preoperative)	1.15±0.62
IOP (preoperative)	15.24±4.15
CMT (preoperative)	280.99±60.61
MV (preoperative)	11.18±1.59

SD-Standard Deviation, JIA-Juvenile Idiopathic Arthritis, BCVA-Best Corrected Visual Acuity, IOP-Intraocular Pressure, CMT-Central Macular Thickness, MV-Macular Volume.

Parameter scores at each time point are presented in Table 2. The mean preoperative logMAR BCVA was 1.17±0.61. After surgery, there was a significant improvement in mean logMAR BCVA observed at various time points: one month postoperatively (0.26±0.39, $p<0.001$), three months (0.27±0.36, $p<0.001$), six months postoperatively (0.27±0.34, $p<0.001$), and 12 months postoperatively (0.23±0.31, $p<0.001$). However, it's noteworthy that BCVA did not exhibit significant changes throughout the follow-up period ($p > 0.05$ for all time points). At the end of the follow-up period, a BCVA gain was achieved in 90% of the eyes, and 49.5% of eyes reached a BCVA of 0.2 logMAR or better. A total of 4 (3.8%) eyes remained unchanged, while 3 (2.8%) eyes exhibited decreased BCVA. In subgroup analysis, focusing on etiological factors with five or more eyes, the greatest visual improvement was observed in uveitis related to FI (0.04±0.03), followed by JIA (0.11±0.10) and idiopathic uveitis (0.26±0.22), patients with HLA-B27 uveitis demonstrated the lowest visual gain (0.35±0.58) ($p=0.014$). The linear regression analysis revealed significant associations between postoperative visual prognosis at 12 months and preoperatively observed macular lesions (CME, EM, PNO atrophy) ($p = 0.040$) as well as preoperative visual acuity ($p<0.001$).

Table 2. Summary of parameters over 12 months following cataract surgery in patients with uveitis.

Parameters	Time Point					P Value			
	Preoperative (mean±SD)	Month 1 (mean±SD)	Month 3 (mean±SD)	Month 6 (mean±SD)	Month 12 (mean±SD)	P vs M1	P vs M3	P vs M6	P vs M12
BCVA	1.15±0.62	0.26±0.39	0.27±0.36	0.27±0.34	0.23±0.31	<0.001	<0.001	<0.001	<0.001
IOP	15.24±4.15	14.04±3.90	13.89±4.13	13.07±3.62	14.22±4.33	0.040	0.001	0.001	0.026
CMT	280.99±60.61	288.44±74.21	293.94±81.59	281.48±55.68	282.01±80.13	0.155	0.010	0.915	0.890
MV	11.18±1.59	11.02±1.50	11.06±1.50	10.97±1.55	10.92±1.62	0.258	0.590	0.273	0.074

BCVA-Best Corrected Visual Acuity, IOP-Intraocular Pressure, CMT-Central Macular Thickness, MV-Macular Volume. P-Preoperative, M1-Month 1, M3-Month 3, M6-Month 6, M12-Month 12. Values are presented as mean±standard deviation. $p < 0.05$ was considered statistically significant. Factors with statistical significance are shown in bold.

The mean±SD intraocular pressure (IOP) before the operation was 15.24±4.15. However, 12 months after surgery, it decreased to 14.22±4.33 ($p = 0.026$). While there was a significant reduction in IOP at one month, three months, six months, and 12 months after surgery, IOP did not show significant changes over the entire follow-up period ($p > 0.05$ for all time points). The lowest IOP after 12 months was observed in patients with panuveitis, with a mean of 13.70±3.82.

Three months after surgery, central macular thickness (CMT) exhibited a significant increase compared to the preoperative measurements ($p = 0.010$). However, at the six-month mark, no significant change in macular thickness was observed ($p = 0.890$). Changes in the mean values in different parameters over 12 months are presented in Figure 1.

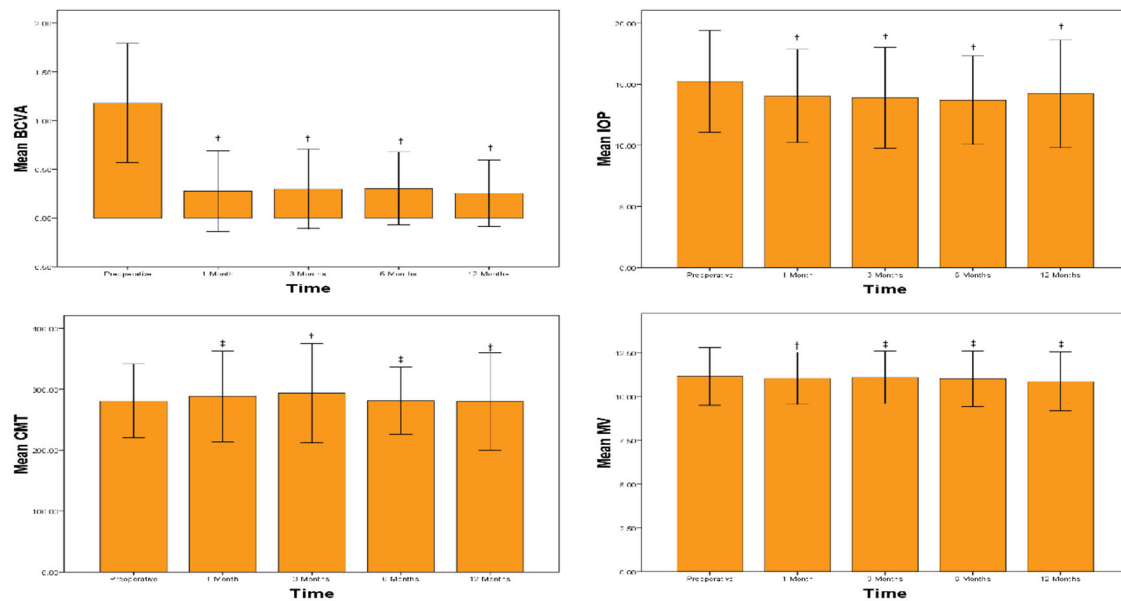

Figure 1. Changes in the mean values in different parameters over 12 months following cataract surgery in patients with uveitis. BCVA-Best Corrected Visual Acuity, IOP-Intraocular Pressure, CMT-Central Macular Thickness, MV-Macular Volume. + - Statistically Significant Compared to Preoperative Values ($p<0.05$). † - No Statistically Significant Difference Compared to Preoperative Values ($p>0.05$).

In the early postoperative period, complications were observed in 55 eyes (52.4%). The most commonly encountered issue was posterior capsular opacification (PCO), affecting 35 eyes (33.3%). Among them, 24 eyes (22.8%) required Nd: YAG capsulotomy. Macular edema was observed in 18 eyes (17.1%), with one recurrence noted in 6 eyes (5.7%) and two recurrences in 2 eyes (1.9%). Late postoperative complications were observed in 67 eyes (63.8%) after cataract extraction. PCO remained the most frequent complication, occurring in 32 eyes (30.5%), necessitating Nd: YAG capsulotomy in all cases. This was followed by one recurrence in 20 eyes (19%), macular edema in 16 eyes (15.2%), ERM in 10 eyes (9.5%), IOL deposits in 9 eyes (8.6%), secondary glaucoma in 8 eyes (7.6%), keratopathy in 7 eyes (6.7%), vasculitis in 6 eyes (5.7%), two recurrences in 4 eyes (3.8%), and three recurrences in 2 eyes (1.9%). Newly developed macular edema was observed in 5 patients (4.7%) during early postoperative complications and in 3 patients (2.8%) during late postoperative complications. All cases were treated with a combination of oral corticosteroids and acetazolamide. Uveitis recurrence occurred in 8 eyes (7.6%) during early postoperative complications and in 26 eyes (24.7%) during late postoperative complications. The treatment for postoperative recurrences included intensive topical corticosteroids and oral prednisolone. ERM was noted in a total of 10 eyes (9.5%) in the late postoperative period, with 5 eyes (4.7%) where it was not evident before surgery. Pars plana vitrectomy for ERM removal was necessary in 2 eyes (1.9%). Additionally, five eyes (4.7%) with secondary glaucoma required surgery during follow-up to manage uncontrolled increases in intraocular pressure (IOP) (Table 3).

Table 3. Postoperative complications in different etiologies of uveitis following cataract surgery.

		Idiopathic n=46	HLA- B27 n=20	JIA n=18	n=10 Sarcoidosis	Fuchs iridocyclitis n=5	Otherst n=10
Recurrences x 1 n (%)	Early complications	3(6.5%)	0	0	2(20%)	0	1(10%)
	Late complications	13(28%)	2(10%)	0	1(10%)	1(20%)	3(30%)
Recurrences x 2 n (%)	Early complications	1(2.1%)	0	1(5.6%)	0	0	0
	Late complications	1(2.1%)	0	1(5.6%)	0	0	2(20%)
Recurrences x 3 n (%)	Early complications	0	0	0	0	0	0
	Late complications	0	0	2(11.1%)	0	0	0
PCO n (%)	Early complications	19(41.3%)	0	7(38.9%)	3(30%)	4(80%)	2(20%)
	Late complications	12(26%)	8(40%)	7(38.9%)	3(30%)	0	2(20%)
Macular edema n (%)	Early complications	9(19.5%)	2(10%)	2(11.1%)	5(50%)	0	0
	Late complications	8(17.3%)	0	0	5(50%)	0	3(30%)
IOL deposits n (%)	Early complications	0	0	0	0	0	0
	Late complications	6(13%)	0	2(11.1%)	0	0	1(10%)
Secondary glaucoma n (%)	Early complications	0	0	0	0	0	0
	Late complications	2(4.3%)	0	4(22.2%)	2(20%)	0	0
Keratopathy n (%)	Early complications	0	0	0	0	0	0
	Late complications	1(2.1%)	0	2(11.1%)	2(20%)	0	2(20%)
Vasculitis n (%)	Early complications	0	0	0	0	0	0
	Late complications	2(4.3%)	0	0	2(20%)	0	2(20%)
ERM n (%)	Early complications	0	0	0	0	0	0

	Late complications	19(41.3%)	0	0	0	0	2(20%)
--	--------------------	-----------	---	---	---	---	--------

PCO-Posterior Capsular Opacification, IOL-Intraocular Lens, ERM-Epiretinal Membrane, JIA-Juvenile Idiopathic Arthritis. †Others include: herpes simplex, Behçet disease, and Vogt-Kayanagi-Harada disease uveitis.

In a univariate logistic regression analysis, we examined various factors as potential predictors of both early and late complications following cataract surgery (Table 4). The factors of interest included age, gender, age at onset, types of uveitis, recurrences of uveitis preoperatively, preoperative eye pathologies, and preoperative BCVA. Our study findings indicated that certain factors were independently associated with the occurrence of complications. For early complications, significant factors included patient age, age at uveitis onset, and the specific type of uveitis. It was observed that gender, recurrences of uveitis preoperatively, preoperative pathologies, and preoperative BCVA were not significantly associated with the occurrence of early complications after cataract surgery. In the context of late complications, the type of uveitis and the preoperative BCVA emerged as significant predictors. In contrast, age, gender, age at onset, recurrences of uveitis preoperatively, and preoperative pathologies were not found to be independently associated with the occurrence of late complications following cataract surgery. These findings provide valuable insights into the factors that play a role in predicting early and late complications in uveitis patients undergoing cataract surgery.

Table 4. Factors associated with early and late complications following cataract surgery in patients with uveitis.

	Early complications		Late complications	
	OR(95% CI)	p value	OR(95% CI)	p value
Age	1.03(1.01-1.04)	0.001	1.01(0.99-1.08)	0.229
Gender	1.10(0.49-2.45)	0.800	0.62(0.27-1.43)	0.269
Age at onset	1.03(1.01-1.05)	<0.001	1.00(0.99-1.02)	0.363
Types of uveitis	1.79(1.08-2.99)	0.023	1.90(1.15-3.15)	0.012
Recurrences of uveitis preoperatively	0.85(0.58-1.26)	0.435	1.08(0.73-1.59)	0.684
Preoperative pathologies	1.26(0.57-2.75)	0.558	0.66(0.29-1.48)	0.315
Preoperative BCVA	1.15(0.61-2.16)	0.659	0.44(0.22-0.89)	0.023

OR-Odds Ratio, CI-Confident Interval, BCVA-Best Corrected Visual Acuity. $p < 0.05$ was considered statistically significant. Factors with statistical significance are shown in bold.

4. Discussion

Cataract development represents a significant factor contributing to visual impairment in patients with uveitis of diverse origins [21]. Achieving a successful surgical intervention is crucial for effective visual restoration and minimizing postoperative complications. Historically, cataract surgery in eyes affected by intraocular inflammation was viewed as a procedure associated with elevated risk or was even considered contraindicated due to the increased incidence of postoperative complications [22]. Consequently, phacoemulsification and IOL implantation are the prevailing methods for performing cataract surgery in uveitis patients.

The mean age of participants in our study was 44.33 ± 23.70 years, with the most common etiology being idiopathic uveitis, followed by HLA-B27 and JIA uveitis. It is noteworthy that our study's mean age aligns with findings from previous research, although there are variations in etiological patterns among studies. For instance, Yoeruek et al. reported a mean age of 49.8 years in their study, with the predominant types of uveitis being herpes zoster iridocyclitis and sarcoidosis (8). Estafanous et al. found a mean \pm SD age of 50 ± 13 years, and the leading types of uveitis were idiopathic uveitis, sarcoidosis, and pars planitis [23]. Ram et al. reported a mean \pm SD age of 42.3 ± 13.98 years, and the most frequent types of uveitis included presumed tuberculosis, VKH disease, Behcet's disease, and sarcoidosis [24]. In a similar vein, Chang-Pin et al. reported findings consistent with our study, with a mean age of 44.6 ± 18.4 and idiopathic uveitis being the predominant etiology [25]. These variations in etiological patterns highlight the diversity in uveitis populations across different studies.

Achieving successful surgery and implementing appropriate perioperative management can lead to improved vision outcomes and facilitate a more accurate assessment of the posterior segment. In our study, over a 12-month follow-up period, visual acuity exhibited a notable improvement, transitioning from 1.15 ± 0.62 to 0.23 ± 0.31 . Overall, our patients experienced significant enhancements in visual acuity, with 90% of eyes demonstrating improvement post-surgery, and approximately 50% achieving a logMAR of 0.2 or better. A total of 4 eyes remained unchanged, while 3 eyes experienced a decline in best-corrected visual acuity (BCVA). Comparatively, Kawaguchi et al. and Harada et al. reported visual improvements in 95% and 90% of eyes, respectively. In their studies, postoperative visual acuity was equal to or better than 0.3 logMAR in 87% and 82% of eyes, respectively [26,27]. Our linear regression analysis revealed that preoperatively observed macular lesions were significant risk factors associated with a poor visual prognosis ($p = 0.040$). Additionally, preoperative visual acuity ($p < 0.001$) was identified as another significant predictor of visual outcomes. Predicting the visual outcome in the eyes of patients with uveitis and a completely opacified lens can be challenging since a detailed preoperative assessment of the posterior pole is often limited. However, our study revealed that cataract extraction led to a rapid and favorable visual recovery in these patients, except for those presenting with macular lesions [28].

The mean intraocular pressure (IOP) before surgery in our study was 1.15, and at the end of the follow-up period, it decreased to 14.22. This observation aligns with the findings of Rachel et al., and Deng et al., who reported a decrease in IOP from 14.9 to 13.5 and 14.32 to 13.54 respectively [28,29]. These consistent results suggest that IOP reduction can be achieved after cataract surgery in patients with uveitis.

Our study revealed that central macular thickness (CMT) did not exhibit significant changes at the end of the follow-up period. However, at the three-month mark post-operation, CMT was found to be significantly thicker compared to preoperative values ($p = 0.010$). These findings are consistent with the research conducted by Deng et al., who also investigated CMT 12 months after cataract surgery and similarly reported no significant change in macular thickness before and after surgery [29].

While the majority of patients experienced substantial visual improvement, it's important to note that postoperative complications were relatively common. Various studies have reported different rates of complications following cataract surgery. In our study, we have documented both early and late complications post-surgery. Early complications included PCO at 33.3%, and macular edema at 17.1%, with 5.7% experiencing one recurrence and 1.9% encountering two recurrences. In the case of late complications, we observed PCO at 30.5%, one recurrence at 19%, macular edema at 15.2%, ERM at 9.5%, IOL deposits at 8.6%, secondary glaucoma at 7.6%, keratopathy at 6.7%, vasculitis at 5.7%, two recurrences at 3.8%, and three recurrences at 1.9%. In comparison, other studies have reported different profiles of complications. For example, Yoeruek et al. found that the most frequent complications were postoperative uveitis recurrence (8.3%), macular edema (4.4%), PCO (38.3%), and ERM (17.2%) [8]. Estafanous et al. reported a recurrence of uveitis in 41%, macular edema in 15%, ERM in 15%, and PCO in 62% of patients in a retrospective study [23]. Meanwhile, Suresh et al. observed a prevalence of postoperative uveitis (36%) but a lower prevalence of macular edema (2%) during an average follow-up of 24.1 months [30]. The prevalence of these complications appears to

be higher in studies involving extracapsular cataract extraction when compared to our study, where phacoemulsification was the surgical approach. For instance, Krishna et al. reported postoperative uveitis, macular edema, and PCO occurring in 53%, 56%, and 58% of patients, respectively, with a mean follow-up period of 81.4 months after extracapsular cataract extraction and posterior chamber intraocular lens implantation [31]. In a study by Okhravi et al., they found rates of 34%, 20%, and 32% for postoperative uveitis, macular edema, and PCO, respectively, over a shorter follow-up period (mean of 10.2 months) after extracapsular cataract extraction [5]. In comparison to our study, it is reasonable to assume that phacoemulsification has contributed to a reduction in the rate of postoperative complications. This can be explained by the fact that the smaller incision and reduced uveal trauma associated with phacoemulsification are known to decrease early postoperative inflammation and induce less damage to the blood-queous barrier, both of which are factors linked to the development of macular edema.

Identifying patients who may be at a heightened risk for an increased rate of postoperative complications is crucial for both preoperative counseling and postoperative care. In our study, we discovered that age, age at onset of uveitis, and the specific type of uveitis were factors likely to be associated with an elevated rate of early complications following cataract surgery. Interestingly, gender, preoperative recurrences of uveitis, preoperative ocular pathologies, and preoperative BCVA were not found to be predictive of early complications. For late complications, our analysis indicated that the type of uveitis and preoperative BCVA were factors linked to a higher rate of developing complications. In contrast, age, gender, age at onset of uveitis, preoperative recurrences of uveitis, and preoperative ocular pathologies were not identified as predictors for the increased rate of late complications after cataract surgery.

The results obtained from our study offer valuable insights that can enhance the process of patient selection and serve as a valuable tool for educating individuals with uveitis about the potential for mitigating postoperative complications following cataract surgery.

While our study has yielded valuable insights, it is crucial to acknowledge its inherent limitations. Retrospective studies, by their nature, do not allow for the complete elimination of potential bias; nevertheless, they remain instrumental in generating significant findings. The patients included in our study represented the uveitis epidemiology specific to Croatia. Notably, certain characteristics of uveitis in this population, such as the age distribution of patients and the relatively lower prevalence of posterior uveitis cases, may have exerted an influence on our results, introducing potential bias. These considerations warrant future investigation and mitigation. Nonetheless, our study has brought to light noteworthy outcomes about phacoemulsification in patients with uveitis. These findings hold promise in guiding patient counseling and facilitating the development of perioperative management strategies.

5. Conclusions

While performing phacoemulsification in eyes afflicted by uveitis poses a formidable challenge due to inflammation and significant structural changes, it remains a viable option for enhancing the visual prognosis of a majority of patients. This study reinforces the safety and effectiveness of phacoemulsification in uveitic eyes, underscoring the importance of meticulous patient selection, diligent preoperative and postoperative management of ocular inflammation, and precise surgical technique. Despite the anticipated postoperative complications, the incidence of visual acuity loss remains minimal. The overwhelming majority of patients grappling with uveitis complicated by cataracts experience significant visual improvement and sustain good vision.

Author Contributions: Conceptualization, G.B. and N.V.; methodology, G.B., M.O. and A.R.B.C formal analysis, M.K., T.J. and N.V.; investigation, G.B., M.O. and A.R.B.; resources, G.B. and N.V.; Vwriting—original draft preparation, M.K. and T.J.; writing—review and editing, T.J., M.K. and N.V.; supervision, N.V. and T.J. All authors have read and agreed to the published version of the manuscript.

Funding: This research received no external funding

Institutional Review Board Statement: The study was conducted according to the guidelines of the Declaration of Helsinki and approved by Ethics Committee of the Clinical Hospital Centre Zagreb (02/013 AG 8.1-23/216-6).

Informed Consent Statement: Patient consent was waived due to retrospective data analysis.

Data Availability Statement: The data that support the findings of this study are available from the corresponding author, G.B., upon reasonable request.

Conflicts of Interest: The authors declare no conflict of interest.

References

1. Yalçındağ FN, Özdal PC, Özyazgan Y, Batioğlu F, Tugal-Tutkun I, Group BS. Demographic and clinical characteristics of uveitis in Turkey: the first national registry report. *Ocul Immunol Inflamm.* 2016;26(1):17–26.
2. Foster CS, Kothari S, Anesi SD, Vitale AT, Chu D, Metzinger JL, Cerón O. The Ocular Immunology and Uveitis Foundation preferred practice patterns of uveitis management. *Surv Ophthalmol.* 2016;61(1):1-17.
3. Foster CS, Fong LP, Singh P. Cataract surgery and intraocular lens implantation in patients with uveitis. *Ophthalmology.* 1989;96:281–288.
4. Gozzi F, Belloni L, Aldigeri R, Gentile P, Mastrofilippo V, De Simone L, Bolletta E, Alessandrello F, Bonacini M, Croci S, Zerbini A, Cavallini GM, Salvarani C, Cimino L. Aqueous Humor Analysis in Overlapping Clinical Diagnosis of Cytomegalovirus and Rubella Virus Anterior Uveitis. *Medicina (Kaunas).* 2022;58(8):1054.
5. Okhravi N, Lightman S, Towler HMA. Assessment of visual outcome after cataract surgery in patients with uveitis. *Ophthalmology.* 1999;106:710–722.
6. Tomkins-Netzer O, Talat L, Bar A, Lula A, Taylor SR, Joshi L, Lightman S. Long-term clinical outcome and causes of vision loss in patients with uveitis. *Ophthalmology.* 2014;2387-92.
7. Mehta S, Linton MM, Kempen JH. Outcomes of cataract surgery in patients with uveitis: a systematic review and meta-analysis. *Am J Ophthalmol.* 2014;158(4):676-692.
8. Yoeruek E, Deuter C, Gieselmann S, Saygili O, Spitzer MS, Tatar O, Bartz-Schmidt KU, Szurman P. Long-term visual acuity and its predictors after cataract surgery in patients with uveitis. *Eur J Ophthalmol.* 2010;20(4):694-701.
9. Foster CS, Rashid S. Management of coincident cataract and uveitis. *Curr Opin Ophthalmol.* 2003;14:1–6.
10. Ozates S, Berker N, Cakar Ozdal P, Ozdamar Erol Y. Phacoemulsification in patients with uveitis: long-term outcomes. *BMC Ophthalmol.* 2020;20(1):109.
11. Iannetti L, Scarinci F, Alisi L, Armentano M, Sampalmieri L, La Cava M, Gharbiya M. Correlation between Morphological Characteristics of Macular Edema and Visual Acuity in Young Patients with Idiopathic Intermediate Uveitis. *Medicina (Kaunas).* 2023;59(3):529.
12. Berker N, Soykan E, Elgin U, Ozkan SS. Phacoemulsification cataract extraction and intraocular lens implantation in patients with Behçet's disease. *Ophthalmic Surg Lasers Imaging.* 2004;35(3):215-8
13. Bélair ML, Kim SJ, Thorne JE, Dunn JP, Kedhar SR, Brown DM, Jabs DA. Incidence of cystoid macular edema after cataract surgery in patients with and without uveitis using optical coherence tomography. *Am J Ophthalmol.* 2009;148(1):128-35.
14. Meacock WR, Spalton DJ, Bender L, Antcliff R, Heatley C, Stanford MR, Graham EM. Steroid prophylaxis in eyes with uveitis undergoing phacoemulsification. *Br J Ophthalmol.* 2004;88(9):1122-4.
15. Alkawas AA, Hamdy AM, Shahien EA. Intraoperative intravitreal injection of triamcinolone acetonide for cataract extraction in patients with uveitis. *Ocul Immunol Inflamm.* 2010;18:402–407.
16. Moshirfar M, Somani AN, Motlagh MN, Ronquillo YC. Management of cataract in the setting of uveitis: a review of the current literature. *Curr Opin Ophthalmol.* 2020;31:3–9.
17. Chu CJ, Johnston RL, Buscombe C, Sallam AB, Mohamed Q, Yang YC; United Kingdom Pseudophakic Macular Edema Study Group. Risk Factors and Incidence of Macular Edema after Cataract Surgery: A Database Study of 81984 Eyes. *Ophthalmology.* 2016 Feb;123(2):316-323.
18. Chee SP, Ti SE, Sivakumar M, Tan DT. Postoperative inflammation: extracapsular cataract extraction versus phacoemulsification. *J Cataract Refract Surg.* 1999; 25: 1280-5.
19. Dick HB, Schwenn O, Krummenauer F, Krist R, Pfeiffer N. Inflammation after sclerocorneal versus clear corneal tunnel phacoemulsification. *Ophthalmology.* 2000; 107: 241-7.
20. Bloch-Michel E, Nussenblatt RB. International Uveitis Study Group recommendations for the evaluation of intraocular inflammatory disease. *Am J Ophthalmol.* 1987;103:234–5.

21. Jancevski M, Foster CS. Cataracts and uveitis. *Curr Opin Ophthalmol*. 2010;21(1):10-4.
22. Elgohary MA, McCluskey PJ, Towler HM, Okhravi N, Singh RP, Obikpo R, Lightman SS. Outcome of phacoemulsification in patients with uveitis. *Br J Ophthalmol*. 2007;91(7):916-21.
23. Estafanous MF, Lowder CY, Meisler DM, Chauhan R. Phacoemulsification cataract extraction and posterior chamber lens implantation in patients with uveitis. *Am J Ophthalmol*. 2001;131(5):620-5.
24. Ram J, Gupta A, Kumar S, Kaushik S, Gupta N, Severia S. Phacoemulsification with intraocular lens implantation in patients with uveitis. *J Cataract Refract Surg*. 2010;36(8):1283-8.
25. Lin CP, Yeh PT, Chen PF, Yang CM, Hu FR. Cataract extraction surgery in patients with uveitis in Taiwan: risk factors and outcomes. *J Formos Med Assoc*. 2014;113(6):377-84.
26. Kawaguchi T, Mochizuki M, Miyata K, Miyata N. Phacoemulsification cataract extraction and intraocular lens implantation in patients with uveitis. *J Cataract Refract Surg*. 2007;33:305.
27. Harada T, Takeuchi T, Kuno H, Fukami H, Majima Y. Results of cataract surgery in patients with uveitis. *J Fr Ophtalmol*. 1996;19:170.
28. Deng J, Sun WT, Ai H, Wang LP. Combination of cataract surgery with intravitreal injection of dexamethasone intravitreal implant (Ozurdex) for uveitis-induced cataract. *Int J Ophthalmol*. 2023;16(3):361-366.
29. Scott RA, Nau SA, Patnaik JL, Le CB, Kolfenbach JR, Palestine AG, Reddy AK. Cataract Surgery Outcomes in Patients with Non-ocular Autoimmune Disease. *Ophthalmol Ther*. 2023. doi: 10.1007/s40123-023-00786-x. Epub ahead of print.
30. Suresh PS, Jones NP. Phacoemulsification with intraocular lens implantation in patients with uveitis. *Eye (Lond)*. 2001;15(Pt 5):621-8.
31. Krishna R, Meisler DM, Lowder CY, Estafanous M, Foster RE. Long-term follow-up of extracapsular cataract extraction and posterior chamber intraocular lens implantation in patients with uveitis. *Ophthalmology*. 1998; 105:1765-9.

Disclaimer/Publisher's Note: The statements, opinions and data contained in all publications are solely those of the individual author(s) and contributor(s) and not of MDPI and/or the editor(s). MDPI and/or the editor(s) disclaim responsibility for any injury to people or property resulting from any ideas, methods, instructions or products referred to in the content.