

Article

Not peer-reviewed version

Airway Space Changes in Dentofacial Deformity After Two-Jaw Orthognathic Surgery in Class II and Class III Skeletal Conditions

[Victor Ravelo](#) , Gabriela Olate , Alejandro Unibazo , Marcio De Moraes , [Sergio Olate](#) *

Posted Date: 10 July 2023

doi: 10.20944/preprints202307.0593.v1

Keywords: orthognathic surgery; airway; OSAS



Preprints.org is a free multidiscipline platform providing preprint service that is dedicated to making early versions of research outputs permanently available and citable. Preprints posted at Preprints.org appear in Web of Science, Crossref, Google Scholar, Scilit, Europe PMC.

Copyright: This is an open access article distributed under the Creative Commons Attribution License which permits unrestricted use, distribution, and reproduction in any medium, provided the original work is properly cited.

Article

Airway Space Changes in Dentofacial Deformity After Two-Jaw Orthognathic Surgery in Class II and Class III Skeletal Conditions

Víctor Ravelo ¹, Gabriela Olate ², Alejandro Unibazo ³, Marcio de Moraes ⁴ and Sergio Olate ^{2,3,5*}

¹ Grupo de Investigación de Pregrado en Odontología (GIPO), Universidad Autónoma de Chile, Temuco 4810101, Chile

² Center for Morphological and Surgical Studies (CEMyQ), Universidad de La Frontera, Temuco, Chile

³ Department of Oral and Maxillofacial Surgery, AGP Hospital, Lautaro 4860133, Chile

⁴ Division of Oral and Maxillofacial Surgery, Piracicaba Dental School, State University of Campinas, Piracicaba 13414-903, SP, Brazil

⁵ Division of Oral, Facial and Maxillofacial Surgery, Universidad de La Frontera, Temuco, Chile

* Correspondence: sergio.olate@ufrontera.cl; Tel.: +56954187768

Abstract: Orthognathic surgery is used to modify anomalies in maxillomandibular position; this process can significantly affect the anatomy of the airway and cause functional changes. This study aims to define the impact of mandibular maxillary movement on the airway of subjects with dentofacial deformity. A retrospective study was conducted on subjects with Angle class II (CII group) and Angle class III (CIII group) dentofacial deformities. The subjects were treated by bimaxillary surgery; for all of them, planning was performed with software and 3D printing. Cone beam computed tomography (CBCT) was obtained 21 days before surgery and 6 months after surgery and was used for planning and follow-up with the same conditions and equipment. Was used the superimposition technique to obtain the maximum and minimum airway areas, and total airway volume. The data were analyzed with the Shapiro-Wilk test and Student's t-test, while Spearman's test was used to correlate the variables, considering a value of $p < 0.05$. Seventy-six subjects aged 18 to 55 years (32.38 ± 10.91) were included: 46 subjects were in CII group, treated with a maxillo-mandibular advancement, and 30 subjects were in the CIII group, treated with a maxillary advancement and a mandibular setback. In CII group, a maxillary advancement of +2.45 mm (± 0.88) and a mandibular advancement of +4.25 mm (± 1.25) were observed, with a significant increase in all the airway records. In the CIII group, a maxillary advancement of +3.42 mm (± 1.25) and a mandibular setback of -3.62 mm (± 1.18) was noted, with no significant changes in the variables measured for the airway ($p > 0.05$). It may be concluded that maxillo mandibular advancement is an effective procedure to augment the airway area and volume in the CII group. On the other hand, in subjects with mandibular prognathism and Angle class III operated with the maxillary advancement and mandibular setback lower than 4 mm it is possible to not reduce the areas and volume in the airway.

Keywords: airway; orthognathic surgery; OSAS

1. Introduction

The maxillo-mandibular structures are modified by the development and growth in three dimensions and can be related to anatomical changes such as the volume and shape of the airway [1]. Changes in the middle and lower third of the face with clockwise or counterclockwise rotation of the mandible are related to the position of the hyoid bone, the morphology of the facial thirds and the pharyngeal spaces [2,3].

Craniofacial deformity and obesity are important etiological factors for developing obstructive sleep apnea syndrome (OSAS) [4–6]. OSAS can be treated by different techniques and orthognathic surgery is one of them. The surgery to modify the position of the maxillary and mandibular bones is related to anatomical changes in the functional morphology and significant changes in airway volume, as observed in maxillo-mandibular advancement (MMA) [7]. It has been suggested that changes due to MMA improve anatomical conditions, sleep quality and oxygen saturation [8].

One of the aims of orthognathic surgery is to achieve a suitable orofacial functional and facial harmony. The current trend in orthognathic surgery is the forward movement of the facial structures [9], as a chance to create positive changes in esthetics and the pharyngeal spaces [10]. Bimaxillary advancement is common in subjects with a class II dentofacial deformity; however, in subjects with a class III dentofacial deformity, it is still common to observe mandibular setback surgeries in conjunction with maxillary advancement. Thus, the impact on the airway could be negative in subjects with class III deformities who undergo mandibular setback surgeries.

This study aims to analyze the airway morphology after orthognathic surgery in subjects with a class II or class III dentofacial deformity and the impact on the airway space.

2. Materials and Methods

A retrospective study was conducted to evaluate the airway condition after orthognathic surgery in patients with retrognathism or prognathism. Subjects over 18 years of age of both sexes with an Angle type II or III and who underwent maxillary and mandibular orthognathic surgery were included. Subjects with previous orthognathic surgery, medical records with facial trauma, congenital syndrome or malformations, and subjects with facial asymmetry with a chin deviation greater than 5 mm from the facial midline were excluded. The patients included in this research provided written informed consent. The Declaration of Helsinki was respected in this research.

Orthognathic surgery

The surgical planning was done with the digital workflow and the surgery was performed using a 3D-printed surgical splint. All the osteotomies were done with a piezoelectric system (Satelec, Action, France). The Le Fort I type osteotomy (LFI) was used as regular with intraoral approach and fixation with four 2.0 osteosynthesis plates and monocortical screw (Enterprises, Artfix Implants, Pinhais, PR, Brazil) [11]. The bilateral sagittal split ramus osteotomy (BSSRO) was performed with intraoral approach and the use one or two 2.0 miniplates with monocortical screws (Enterprises, Artfix Implants, Pinhais, PR, Brazil).

In all the patients was used the mandible first approach; the surgical movements were selected based on the individual requirement according to dental occlusion, cephalometry and facial analysis considering the aesthetic requirements of each patient. A bimaxillary advancement was designed for the patients with Angle class II; for those with Angle class III, a maxillary advancement and mandibular setback was designed.

Image analysis

The image was captured with the NewTom 3D VGi EVO CBCT device (Verona, Italy), the field of view 24 X 19 cm, and exposure parameters 110 kV, 8 mA, 15 sec. A trained expert technician who specializes in imaging took the image. The patient was placed in a still, vertical position, with the lips at rest and without forcing a muscle position. Once the image was obtained, the New Tom NNT software was used (Imola, Italy). The preoperative imaging studies were done within 21 before the surgery, and the postoperative checkups were done between 5 and 6 months after the surgery (Figures 1 and 2).

Airway analysis

An algorithm was created in the specific software to establish the total airway volume, minimum, and maximum area.

The landmarks used in this research were:

- Anterior: posterior nasal spine in the sagittal plane and choanae in the axial plane.
- Posterior: posterior wall of the pharynx.
- Superior: highest point of the nasopharynx.
- Inferior: under hyoid bone, at the level of the lower edge of the C4 vertebral body.

Superimposition analysis of maxillo-mandibular movement

For the overlap process, Nasion (N) – Sella (S) – Porion (Po) and the zygomaticomaxillary suture (Z) were used as fixed points. These points were overlapped on a preoperative and postoperative

CBCT, and the movement of the anterior nasal spine (ANS), Point A, Point B, Chin (Me), and hyoid bone (H) was assessed (Figures 1 and 2).

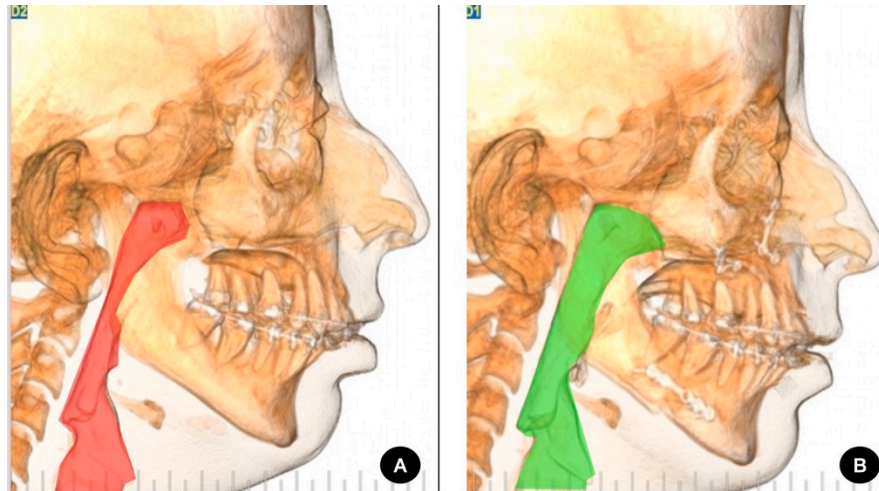

Figure 1. Group II, Angle class II facial deformity in the a) preoperative image and b) postoperative image.

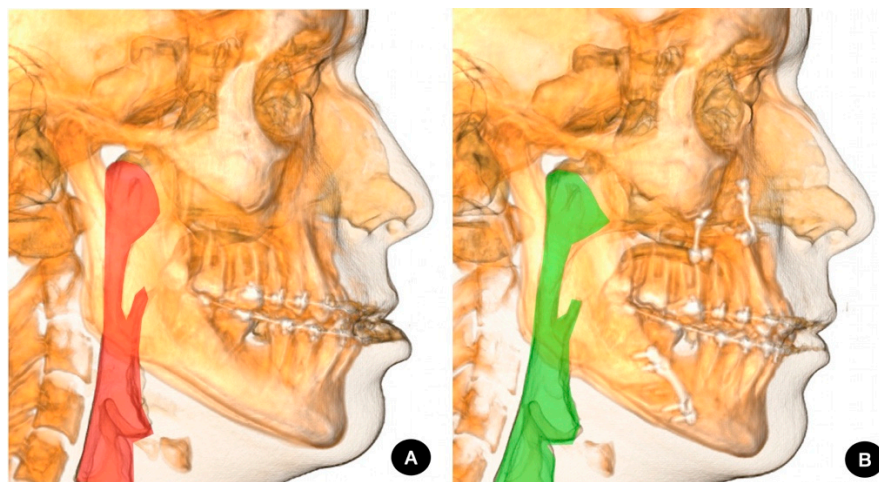

Figure 2. Group III, Angle class III facial deformity in the a) preoperative image and b) postoperative image.

Statistical analysis

Measurements were taken in 20 studies by the same observer at a two-week interval. An intraclass index of 0.81 for continuous variables was obtained. The data analysis was performed with Graph Prism v. 9.5.1. The clinical parameters are presented as mean (X) and standard deviation (SD). The Shapiro-Wilk test was used for the analysis of normal distribution. To evaluate and compare the continuous variables of the overlap, a Student's t-test was used. Spearman's test was used for the correlation between the variables, considering a value of $p < 0.05$ as a significant difference.

3. Results

Seventy-six subjects were included with an age between 18 and 55 years (32.38 ± 10.91). Twenty-six were male (34.2%), and 50 female (65.8%). Forty-six subjects received a maxillo-mandibular advancement, and 30 had a maxillary advancement and mandibular setback.

In the case of CII group (Table 1), after the MMA, significant changes were observed in the increase in minimum airway area ($p < 0.0001$), maximum airway area ($p < 0.006$), and total volume ($p < 0.0001$). The minimum airway area increased by $28.14 \text{ mm}^2 (\pm 26.22)$, the maximum by 80.62 mm^2

(± 23.66), and the total volume by 8.4 cm^3 (± 5.11) (Table 1). In the case of the CIII group (Table 2), after the maxillary advancement and mandibular setback, differences of 1.37 mm^2 (± 1.59) were noted in the minimum airway area, 18.32 mm^2 (± 3.37) in the maximum area, and 2.04 cm^3 (± 1.88) in the total volume; the changes in this group were not significant in any airway measurement.

Table 1. Minimum and maximum airway area and total airway volume in relation to the preoperative and postoperative skeletal position in subjects with Angle class II facial deformity. The average maxillary advancement was $+2.45 \text{ mm}$ (± 0.88), and the average mandibular advancement was $+4.25 \text{ mm}$ (± 1.25).

	Minimum area (mm^2)			Maximum area (mm^2)			Total volume (cm^3)		
	X	SD	P value	X	SD	P value	X	SD	P value
Pre Op	125.6	119.29	0.0001*	474.72	142.05	0.006*	24.79	6.69	0.0001*
Post Op	153.74	92.92		555.34	118.35		33.19	11.80	
Difference	(+) 28.14	± 26.22		(+) 80.62	± 23.66		(+) 8.4	± 5.11	

Note: X: average of measurements; SD: standard deviation. (*) indicates a statistically significant difference. Surgical movement includes bimaxillary advancement.

Table 2. Minimum and maximum airway area and total airway volume in relation to the preoperative and postoperative skeletal position in subjects with Angle class III facial deformity. The average maxillary advancement was $+3.42 \text{ mm}$ (± 1.25), and the average mandibular setback was -3.62 mm (± 1.18).

	Minimum area (mm^2)			Maximum area (mm^2)			Total volume (cm^3)		
	X	SD	P value	X	SD	P value	X	SD	P value
Pre Op	142.67	66.55	0.91	561.13	93.69	0.2	32.67	8.73	0.11
Post Op	144.04	84.09		585.45	157.06		34.71	16.16	
Difference	(+) 1.37	± 1.59		(+) 18.32	± 3.37		(+) 2.04	± 1.88	

Note: Pre Op: preoperative; Post Op: postoperative ; X: average of measurements; SD: standard deviation. (*) indicates a statistically significant difference. Surgical movement includes maxillary advancement and mandibular setback.

Regarding surgical movement (Table 3), in the CII group a maxillary advancement of $+2.45 \text{ mm}$ (± 0.88) and a mandibular advancement of $+4.25 \text{ mm}$ (± 1.25) were observed. In the CIII group, a maxillary advancement of $+3.42 \text{ mm}$ (± 1.25) and a mandibular setback of -3.62 mm (± 1.18) was observed. The surgical movement performed in both the groups was significant ($p < 0.001$) for each group and each maxillary movement.

Table 3. Minimum and maximum airway space and superposition by preoperative and postoperative image of bimaxillary movement in subjects with Angle class II and III facial deformity.

SUPERPOSITION T1 - T2					
	CII Group (mm)		CIII Group (mm)		P value
	X	SD	X	SD	
Maxillary movement	(+) 2,45	0,88	(+) 3,42	1,25	0.3
Mandibular movement	(+) 4,25	1,25	(-) 3,62	1,18	0.1

Minimum area	(+) 28,14	26,22	(+) 1,37	1,59	0.0001*
Maximum area	(+) 80,62	23,66	(+) 18,32	3,37	0.0001*
Total volume	(+) 8,4	5,11	(+) 2,04	1,88	0.0001*

Note: T1: preoperative; T2: postoperative; CII: Angle class II facial deformity; CIII: Angle class III facial deformity; Positive (+): advancement movement; Negative(-):setback movement ;X: average of measurements; SD: standard deviation. (*) indicates a statistically significant difference.

It is interesting to note that the maxillary advancement of the CII group was almost 1 mm less than the same surgical movement in the subjects in the CIII group and that this difference was not statistically significant ($p < 0.1$); in the case of the mandible, the difference between CII group and CIII group was almost 8 mm, and this difference was significant. On other hand, the measurement in the group III was in augmentation in the postoperative analysis with no statistical differences.

4. Discussion

The method used in this research has been used in the past; the CBCT images from the diagnosis and follow up were used by superimposition with surface-based methods in the voxel and reference points [12] to perform comparison. This makes it easier to understand the clinical results and the stability of surgical movement [13]. In our study, we used the superimposition method with the base of the skull as a reference to evaluate the displacement of maxilla and mandible, which allows to confirm the real movement obtained after surgery.

Maxillo-mandibular advancement surgery in subjects with type II dentofacial deformity can produce augmentation in anatomical conditions in the oropharyngeal space when comparing to subjects with a type III dentofacial deformity treated with maxillary advancement and mandibular setback [14]. Several authors [15,16] indicated that the morphological changes in the airway of subjects with type III dentofacial deformity were negative after immediate postoperative evaluation of mandibular setback. However, after 6 months, there were no significant long-term changes, being stable. For that reason, our research include the 6-month follow-up in the CII and CII groups. On other hand, although retrognathic subjects with MMA, there is also a slight tendency for the airway to be reduced after 6 months, this change does not generate complications or reductions that lead to a collapse of the airways [17].

The MMA in subjects with mandibular retrognathia show a significant increases in airway volume, generating important benefits in the treatment of the OSAS, regardless of sex or ethnic group [18–20]. Our results is in agree with several MMA studies, where subjects with type II dentofacial deformity show significant changes in maximum and minimum airway areas and total airway volume. We also observed a slight increase in airway volume in type CIII dentofacial deformity subjects who underwent a maxillary advancement and mandibular setback with no statistical differences. This point is interesting because the bimaxillary movement with maxillary advancement greater than 3 mm could justify the increased airway and prevent the mandibular setback from having a significant impact.

Khaghaninejad et al. [21] evaluated the changes in the pharyngeal airway in 48 subjects with type III dentofacial deformity, comparing groups who received only mandibular setback surgery (G1), combined maxillary advancement and mandibular setback surgery (G2), and maxillary advancement surgery (G3). It was noted that the G1 procedures generated the greatest reduction in volume, followed by G2 and G3. On the other hand, An et al. [15] performed a 6-year follow-up of mandibular prognathism subjects who underwent orthognathic surgery, noting that a maxillary advancement between 1.90 ± 1.31 mm and a mandibular setback of 8.14 ± 4.62 mm produced a slight reduction in oropharyngeal volume 6 months postoperatively, but in the follow up until 6 years, there were no significant changes.

Our work showed that, in retrognathic subjects with MMA movements of 2.45 ± 0.88 mm in the maxilla and 4.25 ± 1.25 mm in the mandible, significant changes are achieved in the increased

maximum, minimum, and total airway volume. However, in prognathic subjects who underwent maxillary advancements of 3.42 ± 1.25 mm and mandibular setbacks of 3.62 ± 1.18 , a slight increase in airway volume with no statistical differences. The use of maxillary advancements greater than 3mm in CIII type dentofacial deformity included some objectives as facial balance, stable dental occlusion, reduction of the mandibular setback requirements and to obtain an stable airway.

The airway volume obtained in the CIII group could be associated with a compensatory trend of the maxillary advancement and the lower movement in mandibular setback, decreasing the chance of collapse of the soft tissue in the airway. Yang et al. [22], using computed tomography and polysomnography as diagnostic methods, demonstrated that when performing bimaxillary orthognathic surgery with a mandibular setback greater than or equal to 9 mm on 12 subjects without OSAS, the pharyngeal, oropharyngeal and hypopharyngeal volumes were significantly reduced. Four of the twelve subjects developed a mild OSAS 6 months after the surgery. Mandibular setback movements lower than 4 mm could not be related to a significant reduction in airway volume in our sample.

The airway can be influenced by the anatomical condition of the subjects as weight, position of tongue, presence of tonsils, hyoid bone anatomy and others variables [23] and the air flow can be related to stress, the abuse of alcohol, sleep habits and other human conducts [24] so it is difficult to define the sleep disorders based on the anatomical airway morphology and the change included in our research; however, our results show that using bimaxillary orthognathic surgery can be an augmentation of the airway in retrognathic subjects and no change in the case of prognathic subjects treated by maxillary advancement and mandibular setback.

5. Conclusions

At the 6-month follow-up, we can conclude that maxillo mandibular advancement is an effective treatment to augmentation of the airway area and volume retrognathic subjects. On the other hand, in subjects with mandibular prognathism and Angle class III operated with a maxillary advancement and mandibular setback lower than 4 mm is possible to not reduce the area and volume in the airway.

Author Contributions: Conceptualization, V.R. and S.O.; methodology, V.R., G.O., A.U. and S.O.; software, V.R., G.O., M.M.; validation, A.U., M.M., S.O.; formal analysis, V.R.; investigation, V.R., A.U., G.O., M.M. and S.O.; data curation, V.R.; writing—review & editing, V.R., G.O., M.M., A.U. and S.O. All authors have read and agreed to the published version of the manuscript.

Funding: This research received no external funding.

Institutional Review Board Statement: The study was conducted in accordance with the Declaration of Helsinki, and approved by the Institutional Review Board (ACERF, protocol 05.2022.004).

Informed Consent Statement: Informed consent was obtained from all subjects involved in the study.

Data Availability Statement: The data are available upon request from the corresponding author.

Conflicts of Interest: The authors declare no conflict of interest.

References

1. Ravelo, V.; Olate, G.; Moya, M.P.; Brito, L.; Garay, I.; Olate, S. 3-D airway analysis related to facial morphology. *Int. J. Morphol.* **2020**, *38*, 423-26.
1. Cheng, J.H.; Hsiao, S.Y.; Chen, C.M.; Hsu, K.J. Relationship between hyoid bone and pharyngeal airway in different skeletal patterns. *J. Dent. Sci.* **2020**, *15*(3), 286-93.
2. Ravelo, V.; Haidar, Z.S.; Huentequeo-Molina, C.; Martinez, F.; Olate, S. Posición esquelética aplicada a la estética y rejuvenecimiento del tercio inferior facial y cervical. *Lat. Am. J. Oral Maxillofac. Surg.* **2021**, *1*:7-13a.
3. Isono, S. Obstructive sleep apnea of obese adults: pathophysiology and perioperative airway management. *Anesthesiology*, **2009**, *110*(4), 908-21.
4. Neelapu, B.C.; Kharbanda, O.P.; Sardana, H.K.; Balachandran, R.; Sardana, V.; Kapoor, P.; Gupta, A.; Vasamsetti, S. Craniofacial and upper airway morphology in adult obstructive sleep apnea patients: A systematic review and meta-analysis of cephalometric studies. *Sleep Med. Rev.* **2017**, *31*:79-90.

5. Huang, L.; Gao, X. The interaction of obesity and craniofacial deformity in obstructive sleep apnea. *Dentomaxillofac. Radiol.* **2021**, *50*(4), 20200425.
6. Rosário, H.D.; Oliveira, G.M.S.; Freires, I.A.; de Souza Matos, F.; Paranhos, L.R. Efficiency of bimaxillary advancement surgery in increasing the volume of the upper airways: a systematic review of observational studies and meta-analysis. *Eur. Arch. Otorhinolaryngol.* **2017**, *274*(1), 35-44.
7. Rojo-Sanchis, C.; Almerich-Silla, J.M.; Paredes-Gallardo, V.; Montiel-Company, J.M.; Bellot-Arcís, C. Impact of bimaxillary advancement surgery on the upper airway and on obstructive sleep apnea syndrome: a Meta-Analysis. *Sci. Rep.* **2018**, *8*(1), 5756.
8. Ravelo, V.; Olate, G.; Huentiqueo-molina, C.; Haidar, Z.; Vázquez, B.; Parra, M.; Olate, S. Facial morphology in orthognathic surgery. Is there a facial advace trend?. *Int. J. Morphol.* **2021**, *39*(4), 1116-22.
9. He, J.; Wang, Y.; Hu, H.; Liao, Q.; Zhang, W.; Xiang, X.; Fan, X. Impact on the upper airway space of different types of orthognathic surgery for the correction of skeletal class III malocclusion: A systematic review and meta-analysis. *Int. J. Surg.* **2017**, *38*, 31-40.
10. Olate, S.; Pozzer, L.; Unibazo, A.; Huentiqueo-Molina, C.; Martinez, F.; de Moraes, M. LeFort I segmented osteotomy experience with piezosurgery in orthognathic surgery. *Int. J. Clin. Exp. Med.* **2014**, *7*(8), 2092-5.
11. Ghoneima, A.; Cho, H.; Farouk, K.; Kula, K. Accuracy and reliability of landmark-based, surface-based and voxel-based 3D cone-beam computed tomography superimposition methods. *Orthod. Craniofac. Res.* **2017**, *20*(4), 227-36.
12. Yatabe, M.; Prieto, J.C.; Styner, M.; Zhu, H.; Ruellas, A.C.; Paniagua, B.; Budin, F.; Benavides, E.; Shoukri, B.; Michoud, L.; Ribera, N.; Cevidanes, L. 3D superimposition of craniofacial imaging-The utility of multicentre collaborations. *Orthod. Craniofac. Res.* **2019**, *22*, 213-20.
13. Bin, L.R.; Filho, L.I.; Yamashita, A.L.; de Souza Pinto, G.N.; Mendes, R.A.; Ramos, A.L.; Dos Santos Previdelli, I.T.; Iwaki, L.C.V. How does bimaxillary orthognathic surgery change dimensions of maxillary sinuses and pharyngeal airway space?. *Angle Orthod.* **2020**, *90*(5), 715-22.
14. An, J.H.; Park, S.B.; Choi, Y.K.; Lee, S.H.; Kim, K.B.; Kim, Y.I. Cone-beam computed tomography evaluation of pharyngeal airway space changes after bimaxillary orthognathic surgery in patients with class iii skeletal deformities: A 6-year follow-up study. *J. Oral Maxillofac. Surg.* **2019**, *77*(12), 2534-44.
15. Kang, Y.; Lee, S.; Gong, Y.; Kim, S.H.; Moon, C.H. Three-dimensional morphologic evaluation of the changes in the pharyngeal airway and hyoid bone after bimaxillary surgery in patients with skeletal class III malocclusion with facial asymmetry: A preliminary study. *Am. J. Orthod. Dentofacial Orthop.* **2022**, *162*, 42-50.
16. Araújo, P.M.; Osterne, R.L.V.; de Souza Carvalho, A.C.G.; Azevedo, N.O.; Gondim, R.F.; Gonçalves Filho, R.T.; Sant'Ana, E.; Nogueira, R.L.M. Pharyngeal airway space changes after maxillomandibular advancement: a five-year retrospective study. *Int. J. Oral Maxillofac. Surg.* **2019**, *48*(6), 732-38.
17. Holty, J.E.; Guilleminault, C. Maxillomandibular advancement for the treatment of obstructive sleep apnea: a systematic review and meta-analysis. *Sleep Med. Rev.* **2010**, *14*(5), 287-97.
18. Louro, R.S.; Calasans-Maia, J.A.; Mattos, C.T.; Masterson, D.; Calasans-Maia, M.D.; Maia, L.C. Three-dimensional changes to the upper airway after maxillomandibular advancement with counterclockwise rotation: a systematic review and meta-analysis. *Int. J. Oral Maxillofac. Surg.* **2018**, *47*(5), 622-29.
19. Rocha, T.L.; Lima, L.; Pinzan, A.; Sant'ana, E.; Nogueira, R.L.M.; Bronfman, C.N.; Janson, G. Three-dimensional pharyngeal airway space changes after bimaxillary advancement. *Dental Press. J. Orthod.* **2021**, *26*(5), e2119364.
20. Khaghaninejad, M.S.; Khojastehpour, L.; Danesteh, H.; Changizi, M.; Ahrari, F. Changes in the pharyngeal airway after different orthognathic procedures for correction of class III dysplasia. *Maxillofac. Plast. Reconstr. Surg.* **2022**, *44*(1), 23.
21. Yang, H.J.; Jung, Y.E.; Kwon, I.J.; Lee, J.Y.; Hwang, S.J. Airway changes and prevalence of obstructive sleep apnoea after bimaxillary orthognathic surgery with large mandibular setback. *Int. J. Oral Maxillofac. Surg.* **2020**, *49*(3), 342-49.
22. Sahoo, N.K.; Agarwal, S.S.; Datana, S.; Bhandari, S.K. Effect of mandibular advancement surgery on tongue length and height and its correlation with upper airway dimensions. *J. Maxillofac. Oral Surg.* **2020**, *19*(4), 624-29.
23. Peppard, P.E.; Austin, D.; Brown, R.L. Association of alcohol consumption and sleep disordered breathing in men and women. *J. Clin. Sleep. Med.* **2007**, *3*(3), 265-70.

Disclaimer/Publisher's Note: The statements, opinions and data contained in all publications are solely those of the individual author(s) and contributor(s) and not of MDPI and/or the editor(s). MDPI and/or the editor(s) disclaim responsibility for any injury to people or property resulting from any ideas, methods, instructions or products referred to in the content.