

Review

Not peer-reviewed version

Alopecias: Practical Tips For The Management Of Biopsies And Main Diagnostic Clues For The General Pathologist And Dermatopathologist

[Fernando Pinedo Moraleda](#)^{*}, Belen Tristan Martin, Giulia Greta Dradi

Posted Date: 10 July 2023

doi: 10.20944/preprints202307.0554.v1

Keywords: alopecia; cicatricial alopecia; follicular cycle; follicle histopathology; hair; hair loss; noncicatricial alopecia; nonscarring alopecia; scarring alopecia



Preprints.org is a free multidiscipline platform providing preprint service that is dedicated to making early versions of research outputs permanently available and citable. Preprints posted at Preprints.org appear in Web of Science, Crossref, Google Scholar, Scilit, Europe PMC.

Copyright: This is an open access article distributed under the Creative Commons Attribution License which permits unrestricted use, distribution, and reproduction in any medium, provided the original work is properly cited.

Review

Alopecias: Practical Tips For The Management Of Biopsies And Main Diagnostic Clues For The General Pathologist And Dermatopathologist

Fernando Pinedo Moraleda ^{1,*}, Belen Tristan Martin ² and Giulia Greta Dradi ³

¹ Department of Pathology, Hospital Universitario Fundación Alcorcón (Alcorcón), Spain; fernandojavier.pinedo@salud.madrid.org.

² Department of Pathology, Hospital Nuestra Señora de Sonsoles (Ávila), Spain; btm1992@hotmail.com.

³ Department of Dermatology, Hospital Universitario Fundación Alcorcón (Alcorcón), Spain; giuliad95@gmail.com.

* Correspondence: fernandojavier.pinedo@salud.madrid.org

Abstract: Accurately diagnosing specific variants of alopecia remains challenging for pathologists, potentially delaying appropriate therapeutic decisions by dermatologists. Issues such as limited knowledge on optimal biopsy types and processing methods add complexity. Understanding the normal histology of hair follicles and their changes throughout the follicular cycle further complicates microscopic evaluation. This paper aims to summarize these characteristics and highlight essential diagnostic clues for pathologists to confidently suggest a diagnosis, therefore playing a key role in alopecia diagnosis. Ongoing education, collaboration with dermatologists, and staying updated on advancements is crucial for accurate diagnosis and effective management of different types of alopecia.

Keywords: alopecia; cicatricial alopecia; follicular cycle; follicle histopathology; hair; hair loss; noncicatricial alopecia; nonscarring alopecia; scarring alopecia.

Hair loss poses a significant health concern for individuals affected by it. Not only does it impact their appearance, but it also indicates underlying health issues, such as a heightened risk of coronary artery disease, hypertension[1], prostate cancer[2], and more recently, a poorer prognosis for COVID patients [3,4]. Consequently, hair biopsy presents a challenge for pathologists, both general and dermatopathologists. The primary purpose of this article is to provide a comprehensive overview of key aspects concerning hair follicle histology, the follicular cycle, and offer practical guidance on managing hair biopsies. Additionally, the article aims to equip pathologists with essential parameters for diagnosing the most common alopecias, enabling them to approach these biopsies with more confidence.

1. Hair Types

Hair can be classified into three types [5,6]: lanugo, vellus, and terminal hair. Lanugo hair is a fine and soft hair that covers the fetus during development and typically disappears after birth. Vellus hair is short, measuring less than 1 cm in length, and its hair bulb is found in the upper dermis. The diameter of vellus hair shafts is less than 0.03 mm, with an internal root sheath that is either equal to or larger than the shaft diameter, and it lacks a medulla. Terminal hair, on the other hand, is long, measuring greater than 1 cm in length, and its hair bulb is located in the subcutaneous tissue. Terminal hair shafts have a diameter greater than 0.06 mm and are thicker than the internal root sheath. They possess both a cortex and a medulla. Intermediate hair, with a diameter ranging from 0.03 to 0.06 mm, is considered part of the terminal hair group.

From a functional perspective [5], terminal hair can be further categorized into androgen-dependent areas (scalp, beard, chest, axillae, and pubic region) and androgen-independent areas (eyebrows and eyelashes). Vellus hair, on the other hand, is not influenced by androgens and is independent of its effects.

2. Hair Follicle Histology (Figure 1) [5,7–10]

The hair follicle consists of two main components: the upper segment, also known as the permanent or fixed segment, and the low segment, referred to as the transitory or mobile segment. The superior segment can be further divided into two parts: the infundibulum and the isthmus. The infundibulum extends from the opening in the epidermis to the point where it passes through the sebaceous duct. The isthmus begins at the insertion point of the arrector pili muscle and widens into a region called the *bulge*, which houses the hair follicle's stem cells. The low segment of the hair follicle is divided into two sections: the trunk (*stem*) and the bulb. The trunk (stem) extends from the insertion of the arrector pili muscle to the end of the cornified part of the bulb. Beyond this point, every cell in the bulb becomes completely keratinized, lacking a nucleus (known as Adamson's fringe A). The bulb, located below this region, stretches from the end of the cornified part to the base of the hair follicle.

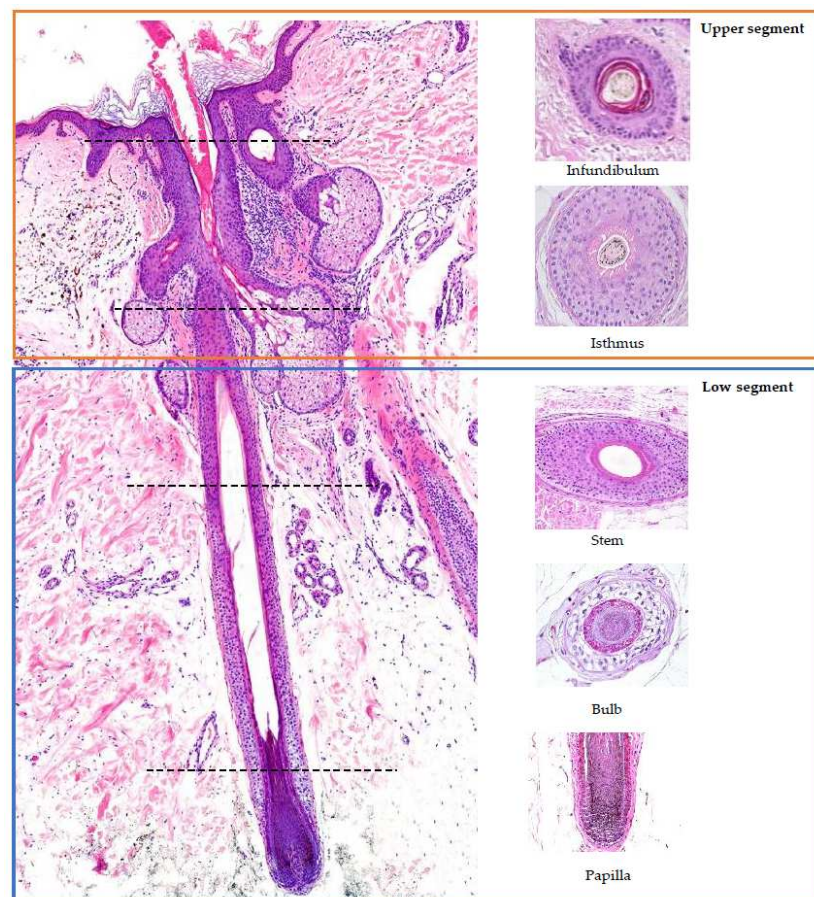

Figure 1. Histology of hair follicle: Vertical and horizontal sections.

When examining the hair follicle in horizontal sections, which is crucial in the diagnosis of alopecia, several key structures can be observed. The bulb of the follicle contains the dermal papilla, which is responsible for providing blood supply and nutrients to the hair follicle through a central capillary. Additionally, the bulb consists of progenitor cells, dendritic melanocytes, the three layers of the internal hair sheath (Henle's layer, Huxley's layer, and the cuticle), the external root sheath (initially composed of one layer), and the vitreous membrane (basement membrane). At higher levels of the follicle, a hair shaft becomes visible, consisting of three layers: the cuticle, cortex, and medulla. The layers of the internal hair sheath merge into a single, fully keratinized layer, while the external root sheath increases in layers. In the upper layers of the trunk, the internal hair sheath undergoes desquamation (shedding), and the external root sheath becomes keratinized. At the level of the

infundibulum, the hair follicle exhibits a degree of keratinization similar to that of the epidermis, characterized by a distinguishable granular layer and stratum corneum.

3. Hair Cycle (Figure 2) [5,8,9,11]

The only part of the hair follicle involved in the hair growth cycle is the lower segment. On the scalp, approximately 85 to 100% of hairs are typically found in the anagen phase, which lasts between 2 to 7 years. Hair follicles found in this phase correspond to the previously described histological features. When the hair follicle enters the catagen phase (which accounts for about 1% of hairs on the scalp, lasting around 2 to 3 weeks) it is characterized by apoptosis of matrix cells, followed by thinning of the inferior segment. The vitreous membrane and the lower portion of the hair shaft thicken, while the hair becomes surrounded solely by the external root sheath, creating a "club hair" appearance. After the resting phase of the hair (telogen) is completed (which represents 0 to 15% of hairs on the scalp and lasts approximately 100 days), a new hair starts to replace the old one, initiating a new anagen phase.

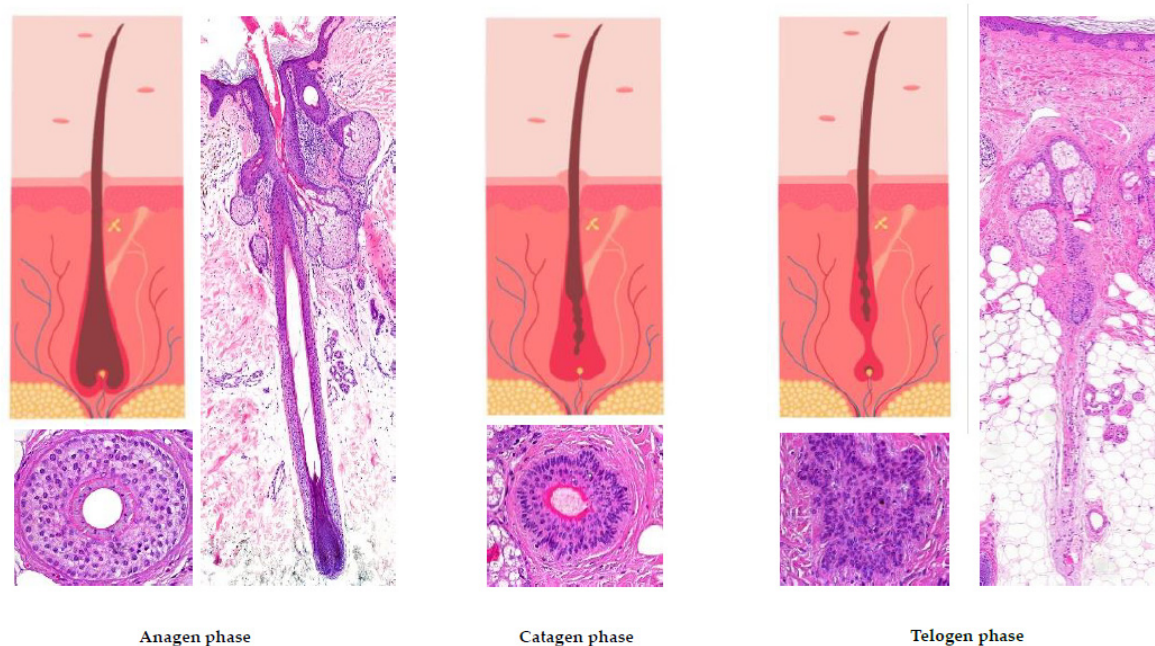

Figure 2. The hair growth cycle.

4. Adequate Hair Biopsy

Effective collaboration between dermatologists and pathologists is crucial in the assessment of skin biopsies, including those related to hair disorders. For a pathologist to accurately evaluate the biopsy, a detailed medical history and physical examination findings must be made available. This ensures a comprehensive diagnosis of the patient's condition. Additionally, determining the appropriate biopsy site is essential for an accurate diagnosis. In cases of scarring alopecia, the biopsy should be taken from the active border of hair loss where inflammatory processes are present. If the biopsy is taken from the central part of the alopecia, it may only reveal cicatricial tissue replacing the hair shafts, making it difficult to determine the underlying cause. In non-scarring alopecia, it is important to identify and biopsy the active zone of the lesion. For patchy alopecia, biopsies from the border are preferable, while in cases of diffuse hair loss, it is advisable to biopsy an area with a positive hair pull test [6,12]. For optimal evaluation by the pathologist, the ideal biopsy consists of two punch biopsies, each measuring 0.4 cm and taken obliquely, along the path of the hair follicle. These biopsies should extend into the subcutaneous tissue to enable a proper assessment of the hair bulb in terminal hairs. Smaller biopsies often do not provide sufficient material for an accurate

diagnosis, while larger excision biopsies do not yield additional information and can be more challenging to process.

The availability of two 0.4 cm cylinders enables differential processing of the biopsy samples, allowing for both vertical (longitudinal) sections and horizontal (transverse)-sections (figure 3) [13–15]. Vertical sections are particularly useful for evaluating the epidermis and the dermoepidermal junction, which is important in conditions such as alopecia in the context of lupus erythematosus. This also facilitates the inclusion of a section for direct immunofluorescence study in cicatricial alopecia [16]. However, this technique may result in a lower number of observable hair follicles. Horizontal sectioning, introduced by Headington in 1984 [17], allows for the evaluation of a greater number of hair follicles and enables the assessment of changes at different levels of the hair follicle [18]. At the infundibular level, follicular units can be observed. These units consist of 3 to 5 terminal hairs, 1 or 2 vellus hairs, the sebaceous gland, and the arrector pili muscle. Follicular units serve as the basis for the hair transplant technique known as follicular unit extraction (FUE). In the deep reticular dermis, terminal hairs are scarce, and only isolated vellus hair bulbs are visible. In the subcutaneous tissue, anagen-phase terminal hair bulbs can be observed, as well as the characteristic follicular stela, typical of hairs in the telogen phase.

Several histochemical techniques can be employed in the evaluation of alopecia specimens, and some of them are particularly noteworthy [19]. Periodic acid-Schiff (PAS) and Grocott stains are used to assess alopecia in the context of fungal infections. These stains help visualize the presence of fungal elements within the hair follicles and surrounding tissues. Giemsa stain is utilized to enhance the visualization of premature desquamation (shedding) of the internal root sheath. This can be helpful in identifying specific patterns or abnormalities related to the hair follicle structure. Stains used for evaluating elastic fibers [20] (orcin and van Gieson) are valuable in identifying characteristic patterns of scarring (cradle cap scar in lichen planopilaris, cylinder-like in central centrifugal cicatricial alopecia, etc.). For some authors [21], polarized light microscopy can be a useful tool in differentiating scars in cicatricial alopecia (which exhibit polarization) from the fibrous trails observed in androgenetic alopecia (which do not exhibit polarization). Other histochemical techniques made popular in the last years which are worth mentioning include the use of CD3 [22,23] to identify T lymphocytes in long-standing alopecia areata, CD123 [24,25] to detect aggregates of plasmacytoid dendritic cells in cases of lupus erythematosus and the antitreponemal antibody staining in cases of alopecia associated with syphilis infection.

Upon receiving the two biopsies, it is essential to ensure that both extend to the subcutaneous tissue. If one biopsy is superficial, the deeper one will be selected for horizontal sectioning. This selected specimen should be subjected to two cuts [18]: one just beneath the epidermis, approximately at the infundibulum, and the other at the junction between the deep reticular dermis and the subcutaneous tissue, resulting into three smaller specimens. The superior one should be marked with ink at the apical pole. As for the two inferior discs, they should be marked at the caudal pole and inserted into the cassette facing down (Figure 3). This approach allows for the progressive sectioning of the superior discs from deep to superficial and as for the third specimen from the reticular dermis to the subcutaneous tissue. This method facilitates the evaluation of all structures at distinct levels, ensuring a comprehensive examination of the biopsy specimen. At least three serial sectioning are advisable both for the vertical and horizontal cuts.

Lastly, when only one cylinder is available, a technique named HoVert [26] has been proposed, which involves vertical sectioning for the superior disc and horizontal sectioning for the two inferior discs when only one cylinder is available. The aim is to enhance examination of the dermoepidermal junction. However, based on our experience, this technique does not offer any advantages and can potentially result in wastage of the sample if processing is not performed correctly. This is due to the fact that the 4 mm punch biopsy available in Europe is smaller to the ones available in the United States [27]. Overall, it is crucial for the processing of the biopsy material to lie in the hands of expert technicians [28].

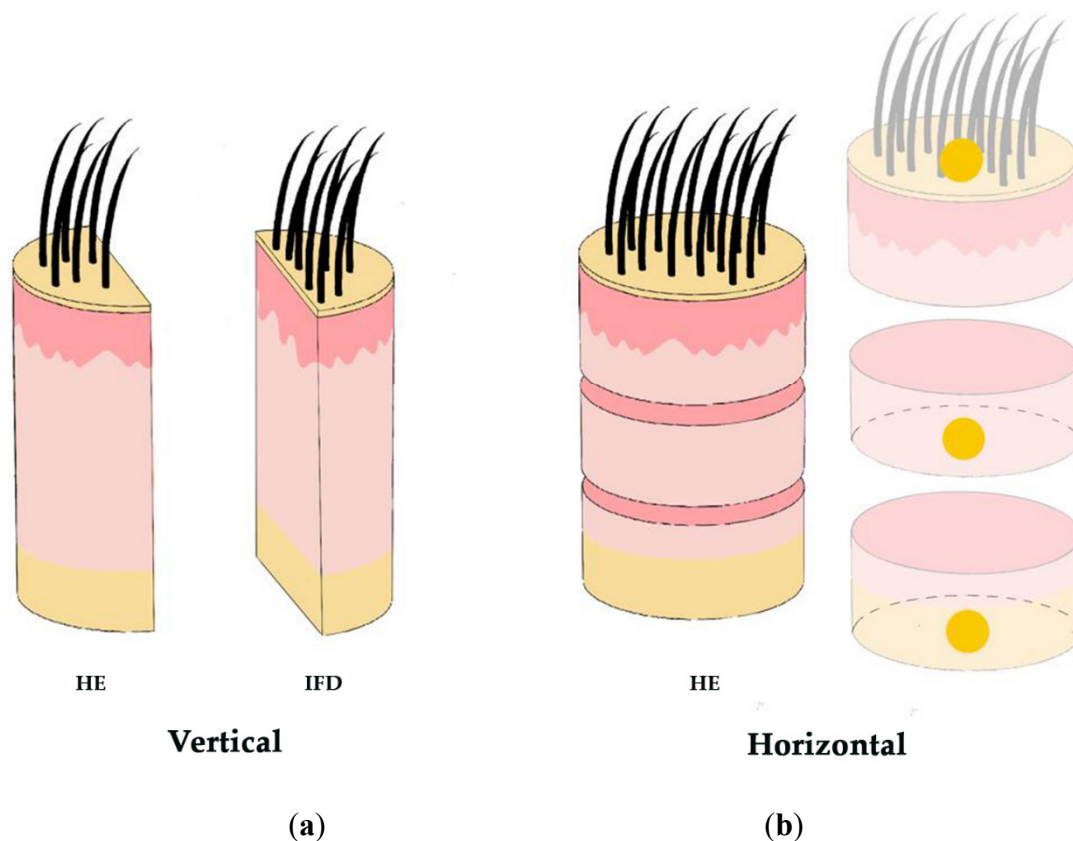

Figure 3. Biopsy processing technique. (a): Vertical sections: Assessment of the epidermis and the dermoepidermal junction and inclusion for IFD study; (b): Horizontal sections: Greater number of hair follicles and evaluation of changes at different levels. The superior disc is marked at the apical pole and the two inferior discs at the caudal pole.

5. Alopecia Classification

The classical distinction between nonscarring and scarring alopecia remains relevant in current practice. However, it is crucial to acknowledge that certain non-cicatricial alopecias can exhibit a biphasic nature and progress to scarring alopecia over time. This article aims to review the key findings of the most prevalent alopecias, enabling accurate diagnosis. While comprehensive monographs covering all types of alopecia are available, we strongly encourage our readers to explore these resources for a more in-depth understanding.

5.1. Nonscarring Alopecia [29]

Nonscarring alopecia encompasses various types, wherein the hair follicles can typically resume normal activity once the inflammatory process subsides [6]. The most frequent types include androgenetic alopecia, telogen effluvium, alopecia areata, trichotillomania, and traction alopecia.

A Androgenetic alopecia [30–32]

It occurs due to a combination of hormonal and genetical factors. In genetically predisposed individuals, an increased activity of the 5-alpha-reductase enzyme in the hair follicles causes them to miniaturize and shrink over time. This occurs especially on the temples, crown, and frontal regions, eventually resulting in bald patches or a receding hairline. Hair follicles in the occipital area are less affected, making it a suitable donor site for hair transplants.

1. Clinical Presentation:

- Male pattern hair loss: characterized by bitemporal hairline recession, followed by the loss of hair in the frontotemporal and vertex regions.

- Female pattern hair loss: typically manifests as diffuse hair loss, primarily affecting the central part of the scalp.
2. Histological Features (Figure 4):
- Increase in the vellus index: miniaturization of terminal hair.
 - Increase in the telogen index.
 - Sebaceous gland pseudohyperplasia.
 - Perifollicular lymphocytic infiltrate (70%).
 - Absence of concentric fibrosis.
 - Polarized light: negative birrefringence of follicular streamers/stelae.

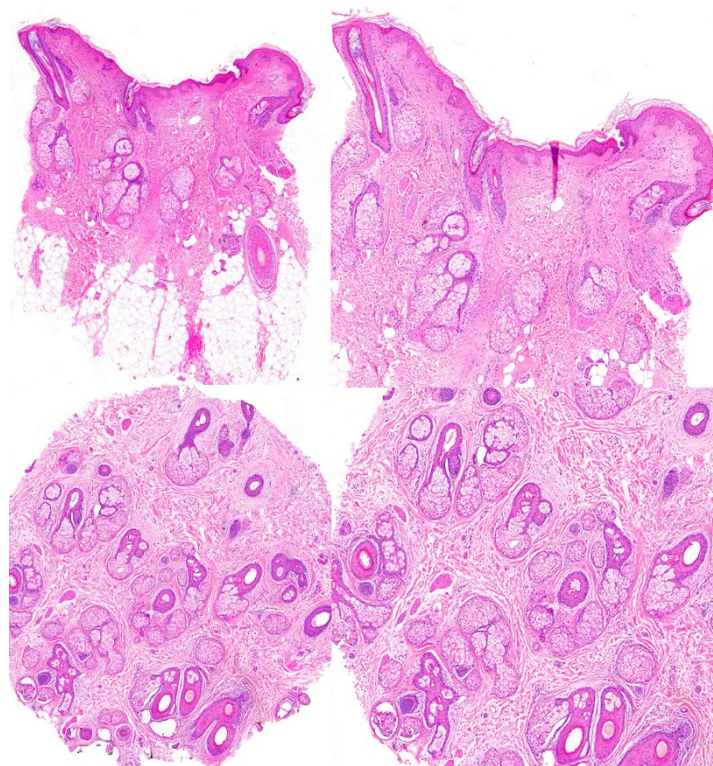

(a) top left; (b) top right; (c) bottom left; (d) bottom right

Figure 4. Androgenetic alopecia. (a) and (b): Vertical sections: Miniaturization of terminal hair follicles and pseudohypertrophy of sebaceous glands (HEx20; HE40). (c) and (d): Miniaturization of terminal hair and increase in telogen index with absence of perifollicular fibrosis (HEx20; HE40).

B Telogen effluvium [33,34]

Telogen effluvium is a form of diffuse alopecia characterized by a sudden transition of a significant number of hair follicles from the anagen (growth) phase to the telogen (resting) phase. This condition can be triggered by various factors, including psychological stress, medications, infections, and other systemic diseases. Telogen effluvium is the most common type of hair loss associated with systemic conditions. It is advisable to perform the biopsy in the initial phases, since the hair follicles undergo a restart of the follicular cycle, and biopsies may not reveal any abnormalities.

1. Clinical Presentation:
- Diffuse alopecia.
 - Acute or chronic (if the diffuse hair loss has been going on for more than 6 months).

- Can be associated to androgenetic alopecia, especially in males, for this reason it is advisable to perform a biopsy from the occipital area.
2. Histological Findings (Figure 5):
 - Increase in the telogen index (>25% in initial phases).
 - Absence of inflammatory infiltrate.
 - Normal terminal and vellus hairs with an increase in follicular streamers in horizontal sections.
 - Differential diagnosis between chronic telogen effluvium and female pattern hair loss: in the first one, the telogen/anagen ratio is 8:1; in the latter it does not exceed 4:1.

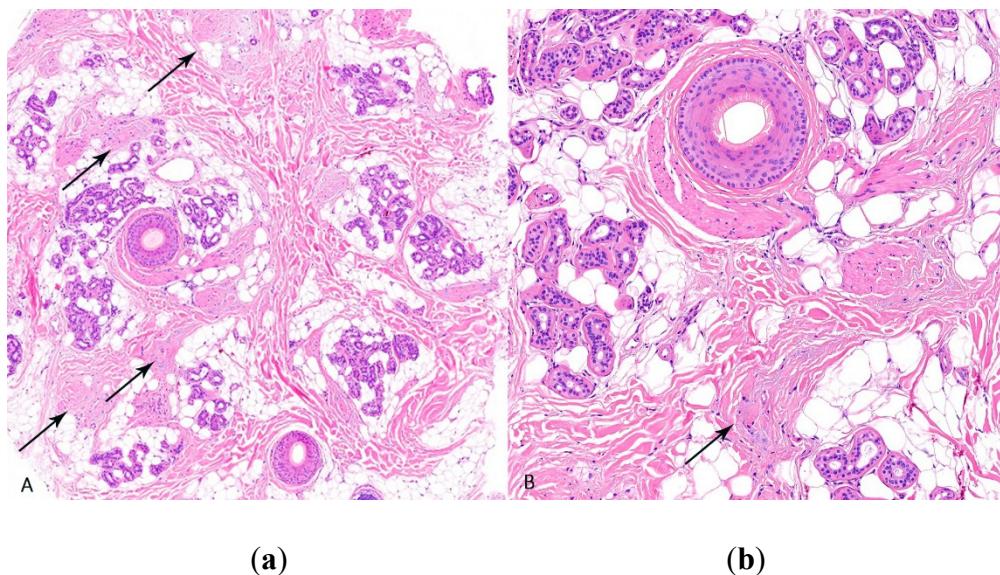

Figure 5. Telogen effluvium. (a) and (b): Horizontal sections. Increase in the telogen index with an increase in follicular streamers (arrow) and absence of perifollicular inflammation (HEx20; HEx100).

C Alopecia areata [35–37]

Alopecia areata is an organ-specific autoimmune disease that affects approximately 1% of the general population, with a higher prevalence among children and young adults. This condition is genetically influenced and is characterized by an immune-mediated response, primarily involving T lymphocytes (CD4+), targeting the keratinocytes of the hair follicles.

1. Clinical Presentation:
 - Alopecia areata typically presents as patchy hair loss, characterized by one or more circumscribed plaques on the scalp or other hair-bearing areas. The affected areas of the scalp usually exhibit underlying normal skin, without any signs of inflammation or scarring.
 - One notable feature in alopecia areata is the presence of "exclamation mark" hairs. These are short, broken hairs that taper at the base and are commonly found at the borders of the bald patches.
 - Can involve the whole scalp (total alopecia areata) or entire body (universal alopecia areata).
2. Histological Features (Figure 6):

- Peribulbar inflammatory infiltrate: during the active phase of alopecia areata, a characteristic peribulbar inflammatory infiltrate is seen around the anagen (growth) hair follicles ("swarm of bees").
- Apoptosis of matrix cells within the hair follicle can be observed.
- Presence of lymphocytes, eosinophils, and melanin in follicular streamers (inactive phase). Utility of CD3 staining.
- Increase in vellus index.
- Increase in telogen index.

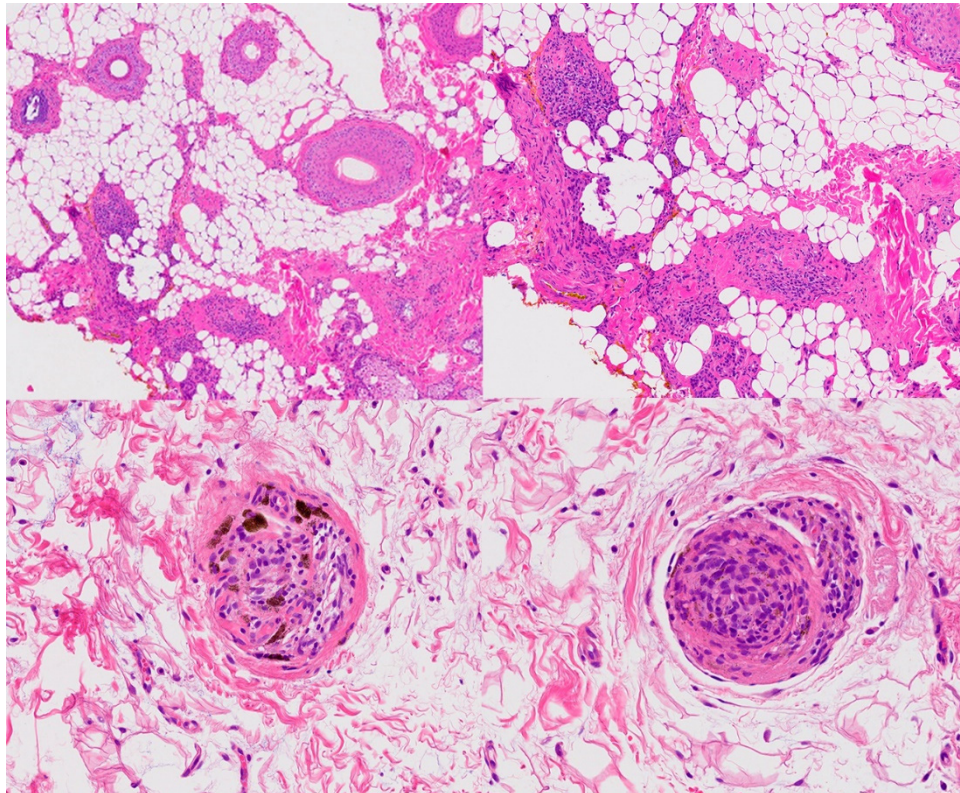

(a) top left; (b) top right; (c) bottom left; (d) bottom right

Figure 6. Alopecia areata. Horizontal sections. (a) Increase in vellus and telogen index (HEx20) (b) Peribulbar lymphoid infiltrate during anagen phase (HEx100). (c) and (d): Lymphocytes and melanin in follicular streamers (HEx200).

D Trichotillomania [38–40]

1. Clinical Presentation:

- Trichotillomania is characterized by a compulsive tendency, whether conscious or unconscious, to pull and twist one's own hair.
- Atypical patches of alopecia, these patches are typically irregular in shape and may appear as areas of partial or complete hair loss.
- Presence of different hair lengths within the affected areas, the remaining hairs may appear frayed or have a jagged, uneven appearance.

2. Histological Findings (FIGURE 7):

- Alternation of damaged and intact hair follicles.

- Increased number of catagen hair follicles (>75%).
- Bulbar epithelium distortion, hemorrhage, and pigmentary incontinence.
- Trichomalacia (distortion of the hair shaft).

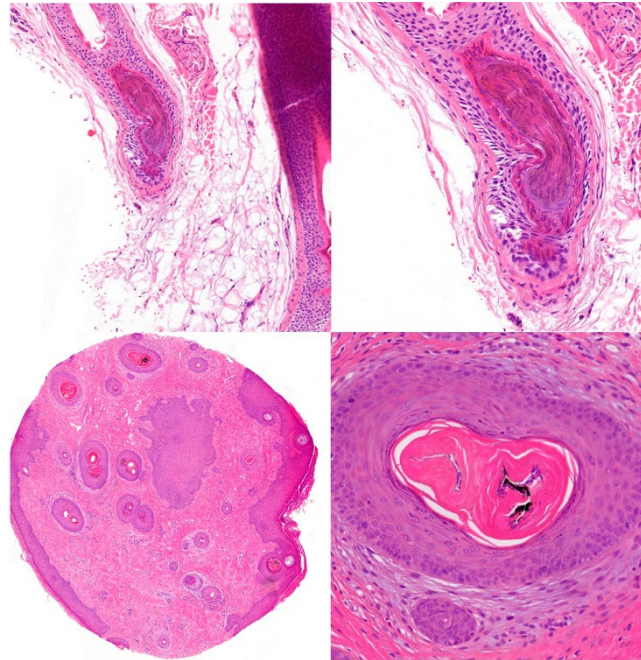

(a) top left; (b) top right; (c) bottom left; (d) bottom right

Figure 7. Trichotillomania. (a) and (b): Vertical sections. Distortion of the bulbar epithelium and trichomalacia (distortion of the hair shaft) (HEX40; HEX100). (c) and (d): Horizontal sections. Trichomalacia, pigmentary incontinence and absence of inflammation (HEX20; HEX100).

E Traction alopecia [41,42]

1. Clinical Findings:

- Form of alopecia caused by the excessive use of inappropriate hair styling.
- Hair loss occurs in areas that experience the most traction, especially the temples (frequently seen in African race).
- With time it may transform into a cicatricial alopecia (known as follicular degeneration syndrome).

2. Histological Features:

- Similar to trichotillomania.

NOTE: Difficulty in distinguishing this from other types of alopecia such as alopecia areata and telogen effluvium [43].

5.2. Scarring Alopecias [29]

Scarring alopecias can be classified into two categories: primary and secondary. In primary scarring alopecias, the hair follicle itself is the target of the inflammatory process, leading to its destruction. In contrast, secondary scarring alopecias occur when the hair follicle is damaged within the context of other diseases or conditions, examples include infections such as tinea capitis (scalp ringworm) or neoplasia such as basal cell carcinoma.

The classification of scarring alopecias remains a topic of ongoing debate. In 2001, the North American Hair Research Society (NAHRS) proposed a classification system for primary cicatricial

alopecias, based on the predominant inflammatory cell observed in biopsies of active lesions. According to this classification, primary cicatricial alopecias are categorized into four types: 1) lymphocytic, 2) neutrophilic, 3) mixed, and 4) non-specific [44]. This article aims to summarize the findings of the most prevalent alopecias, providing valuable insights for their diagnosis.

5.3. Primary Scarring Alopecias [45,46]

A series of histological findings is common to all forms of primary scarring alopecia, such as the destruction of the hair follicle, replacement of fibrous tracts, loss of sebaceous glands and dilation of eccrine ducts [47,48], signs that a pathologist should look to find in these types of biopsies.

5.4. Associated to Lymphocytic Infiltrate [49]

Primary scarring alopecias associated with lymphocytic infiltrate include lupus erythematosus, lichen planopilaris (including frontal fibrosing alopecia, Graham-Little syndrome, and classic lichen planopilaris), pseudopelade of Brocq, central centrifugal cicatricial alopecia, alopecia mucinosa, and keratosis follicularis spinulosa decalvans. These conditions involve an immune-mediated inflammatory response predominantly involving lymphocytes, leading to scarring and irreversible hair loss. Folliculitis decalvans and dissecting cellulitis of the scalp (*perifolliculitis capitis abscedens et suffodiens*) are considered primary neutrophilic scarring alopecias. Mixed primary cicatricial alopecias encompass conditions such as acne keloidalis nuchae, necrotic acne (folliculitis), and erosive pustular dermatosis of the scalp.

A **Lupus erythematosus (chronic cutaneous)** [15,50]

1. Clinical Presentation:

- Affects approximately 50% of patients.
- Middle-aged women, presenting as papules or erythematodesquamative plaques with associated pigmentary disorders, including hypo- and hyperpigmentation.
- Follicular obliteration may occur.

2. Histological Features (Figure 8):

- Hyperkeratosis involving predominantly the infundibulum of the hair follicle.
- Vacuolar interface dermatitis, primarily affecting the follicular epithelium and the dermoepidermal junction.
- Presence of isolated Civatte's bodies [51].
- Superficial and deep perivascular and periadnexal lymphocytic infiltrate.
- Pigmentary incontinence.
- Increased dermal mucin.
- Immunofluorescence (IFD) testing reveals positive lupus band, characterized by granular deposits of IgG, IgM, and/or C3 at the dermoepidermal junction and follicular epithelium.
- Orcein staining reveals elastic fiber destruction throughout the entire dermis (advanced stages).

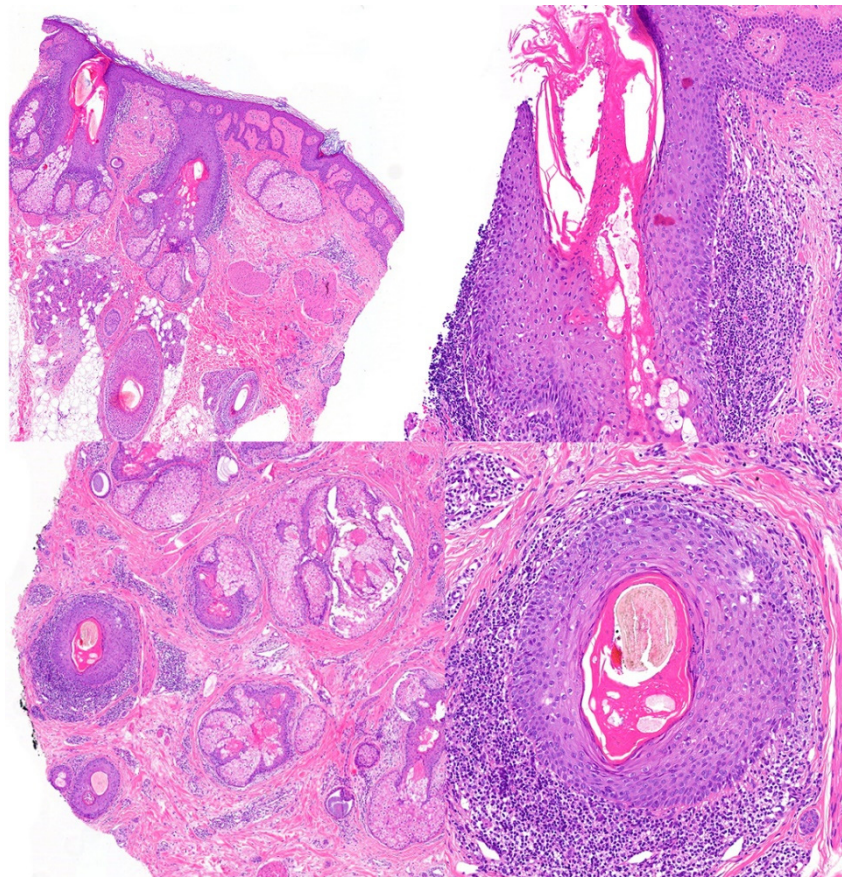

(a) top left; (b) top right; (c) bottom left; (d) bottom right

Figure 8. Alopecia in lupus erythematosus. Vertical sections. (a): Infundibular hyperkeratosis (HEx20); (b): Vacuolar interface dermatitis in the follicular epithelium (HEx100). Horizontal sections. (c) and (d): Similar findings without perifollicular fibrosis and absence of necrotic keratinocytes (HEx20; HEx100).

B Lichen planopilaris (LPP)

Term used to describe the manifestation of lichen planus that specifically affects the hair follicles. As mentioned earlier, it encompasses classic LPP, frontal fibrosing alopecia, and Graham Little syndrome, which share similar histological characteristics and are often challenging to differentiate. However, some authors argue that frontal fibrosing alopecia should be regarded as a distinct primary cicatricial alopecia due to its distinct clinical presentation, even though it shares histological features with classical LPP.[52,53]

B.1. Classic LPP [15,50]

1. Clinical Presentation:

- Atrophic plaques with perifollicular hyperkeratosis and erythema affecting middle-aged women more frequently than in men.

2. Histological Features (Figure 9):

- Hypergranulosis and infundibular hyperkeratosis.
- Lichenoid interface dermatitis observed in the follicular epithelium, specifically the infundibulum and isthmus, as well as at the dermoepidermal junction.
- Lymphocytic infiltration of the follicular epithelium.

- Presence of abundant Civatte's bodies (necrotic keratinocytes) within the follicular epithelium, detectable through positive cytokeratin staining [51].
- Concentric perifollicular fibrosis (advanced stages) with retraction clefts.
- Orcein staining reveals a cradle cap scar centered around the follicle.
- Immunofluorescence (IFD) testing is positive for IgM deposits in the follicular epithelium.
- IFD: the abundant Civatte bodies are frequently positive for IgM.

NOTE: a lymphocytic perifollicular infiltrate can also be found in other types of alopecia (for example in androgenetic alopecia in up to 70% of cases).

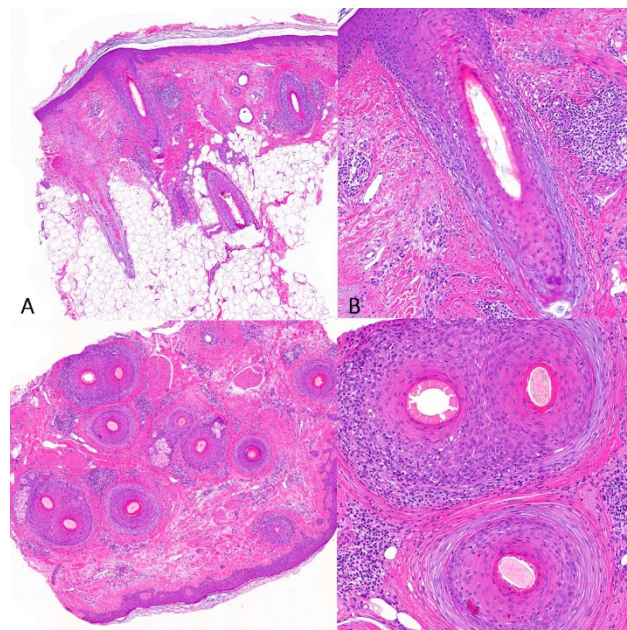

(a) top left; (b) top right; (c) bottom left; (d) bottom right

Figure 9. Lichen planopilaris. Vertical sections. (a) and (b): Interface dermatitis, lichenoid type, observed in the follicular epithelium with lymphocyte permeation (HEx20; HEx100). Horizontal sections. (c) and (d): Concentric perifollicular fibrosis, lymphocytic infiltrate and necrotic keratinocytes (HEx20; HEx100).

B.2. Frontal fibrosing alopecia (FFA) [54–58]

1. Clinical Presentation:

- Post-menopausal women but may be also seen in men and premenopausal women.
- Regression of the frontotemporal hairline and eyebrow loss.
- Facial papules and in other body areas.

2. Histological Features:

- Similar to classic LPP.
- Facial [59–61] and extrafacial [62,63] papules, these signs are present around vellous hair.
- “Follicular triad”: simultaneous involvement of terminal hair follicles, intermediate follicles, and vellus follicles at various stages of the hair follicle cycle, a key finding during the initial phases of the disease. [64].

- Adipose infiltration of the arrector pili muscle and displacement of the eccrine glands [65].

B.3. Graham Little syndrome [66,67]

1. Clinical Presentation:

- Cicatricial alopecia of the scalp.
- Presence of keratotic follicular papules on the trunk and extremities.
- Reversible loss of pubic and/or axillary hair.

2. Histological Features:

- Similar to that of LPP and FFA.

B.4. Fibrosing alopecia in a pattern distribution (FAPD) [68]

1. Clinical Presentation:

- Described by Zinkernagel and Trüeb in the year 2000 [69], considered as an exaggerated inflammatory response to hair follicles affected by androgenetic alopecia.
- It exhibits characteristics of both androgenetic alopecia and LPP.
- Primarily affects the androgen-dependent areas of the scalp while sparing areas that are androgen-independent, such as the occipital region.
- Perifollicular hyperkeratosis, loss of follicular ostium, and variation in hair shaft diameter are seen. [70]

2. Histological Features (Figure 10):

- Increase in vellus index: hair follicle miniaturization.
- Lymphocytic perifollicular infiltrate (isthmus and infundibulum) with lamellar concentric perifollicular fibrosis [70].

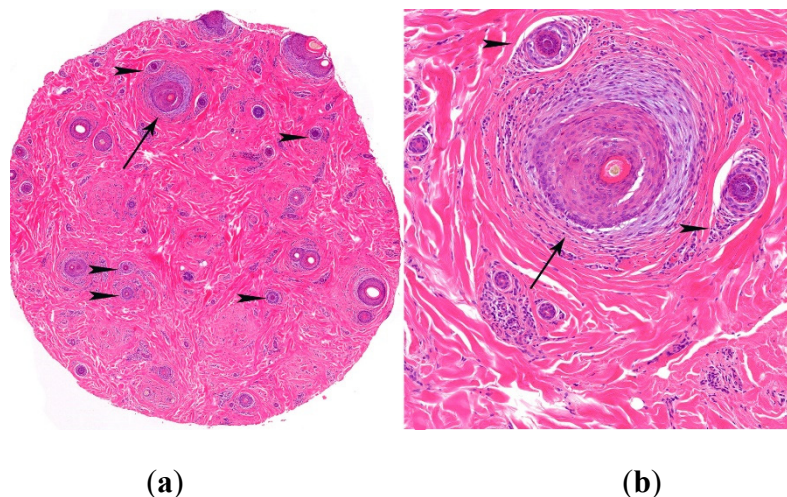

Figure 10. Fibrosing alopecia in a pattern distribution (androgenic). (a) and (b): Horizontal sections. Increase in vellus index (hair miniaturization) (top of arrow) and lymphocytic infiltrate and concentric perifollicular fibrosis (arrow) (HEx20; HEx100).

C Pseudopelade of Brocq [50]

Pseudopelade of Brocq, described by Brocq in 1885 [71], remains a topic of debate as to whether it represents a distinct entity or signifies the non-inflammatory end stage of other primary cicatricial

alopecias. For certain authors the diagnosis of this entity relies on excluding other primary cicatricial alopecias, such as LPP or cutaneous lupus [51].

1. Clinical Features:

- Middle aged women with small alopecic plaques with normal underlying skin. These plaques have irregular borders and are devoid of keratotic papules or perifollicular erythema.
- Primarily affects the vertex and parietal areas of the scalp.

2. Histological Features (Figure 11):

- No definitive histological criteria have been described. No interface dermatitis is seen.
- Concentric fibroplasia centered around the hair follicles.
- Loss of sebaceous glands with preservation of the arrector pili muscle.
- Granuloma formation around the naked hair follicles.
- Orcein staining reveals thickened elastic fibers in the adventitial and reticular dermis (differential diagnosis with LPP and lupus erythematosus) [20,74].
- IFD is negative.

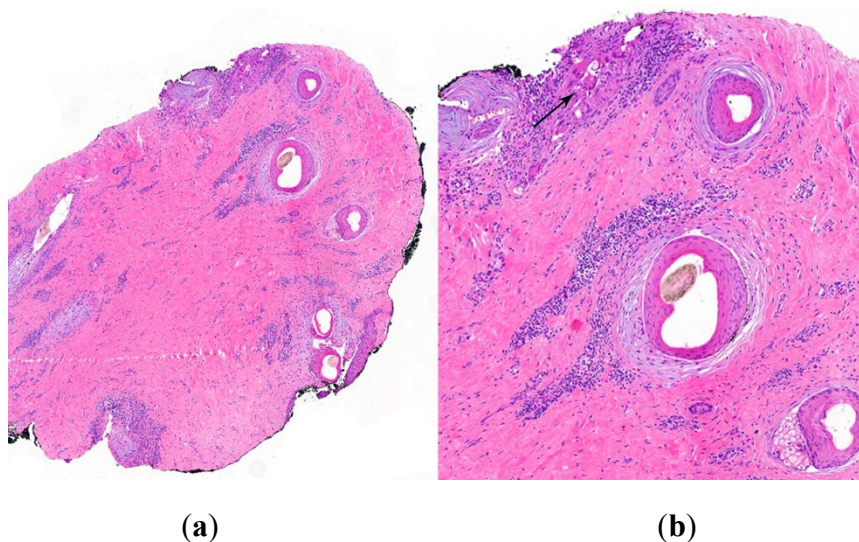

Figure 11. Pseudopelade of Brocq. (a) and (b): Horizontal sections. Loss of sebaceous glands with concentric fibroplasia and chronic inflammation around the hair follicles. B. Foreign body reaction (arrow) around naked hair shafts (HEX40).

D Central centrifugal cicatricial alopecia (CCCA) [50,75]

Descriptive term used to characterize scarring alopecias that originate in the vertex area and gradually progress in a centrifugal pattern, as described in the North American Hair Research Society (NAHRS) classification. This category encompasses various conditions, including follicular degeneration syndrome, pseudopelade in African Americans, and central elliptic pseudopelade in Caucasians [51]. Clinically, CCCA is distinct from pseudopelade of Brocq, but histologically, they share similarities.

1. Clinical Presentation: See definition. More commonly seen in Black race individuals.

2. Histological Features (Figure 12):

- For some authors, very similar to LPP. [22,76]
- Perifollicular lymphocytic infiltrate around the superior portion of the hair follicle.

- Lamellar fibroplasia with sebaceous gland loss.
- Atrophy of the follicular wall.
- Duplication of hair shafts.
- Premature desquamation of the internal root sheath (Giemsa staining).
- Orcein staining: similar to pseudopelade of Brocq.

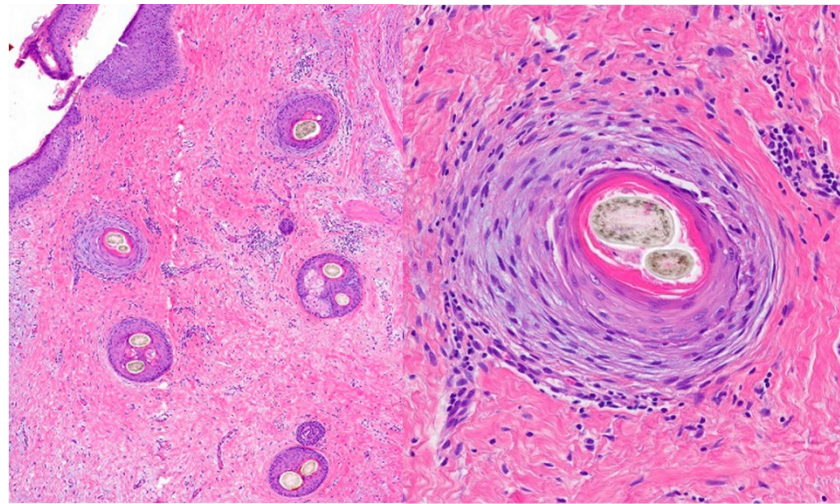

(a)

(b)

Figure 12. Central centrifugal cicatricial alopecia. Horizontal sections. (a): Concentric fibroplasia accompanied by sebaceous gland destruction (HEx20). (b): Eccentric atrophy of the follicular wall with hair shaft duplication (HEx100).

E Alopecia mucinosa [77–79]

Inflammatory process of the pilosebaceous follicle characterized by mucin deposition in the follicular epithelium. There is an idiopathic primary form, which is considered a premalignant condition or an indolent form of mycosis fungoides. This form is typically observed in children and young adults. Additionally, there are secondary forms associated with cutaneous T-cell lymphoma, which are more common in older patients (approximately 30% of cases). In the primary form, the condition is usually self-limited but may result in permanent hair loss due to complete destruction of the follicle.

1. Clinical Presentation:

- Predominant involvement of the head and neck in the form of grouped papules with a follicular distribution, erythematous patches, and/or fluctuating plaques, especially in the primary forms found in children and young adults [51].
- Numerous lesions on the trunk and extremities can be seen in secondary forms and older patients.

2. Histological Features (Figure 13):

- Follicular mucinosis: Mucin deposition initially affects the external root sheath and the infundibulum of the hair follicle [51]. In later stages, the entire hair follicle and sebaceous glands may be involved.
- Lymphocytic infiltrate: There is a presence of lymphocytic infiltrate both peri and intrafollicularly.
- Cytological atypia and monoclonal rearrangement in idiopathic and secondary forms.

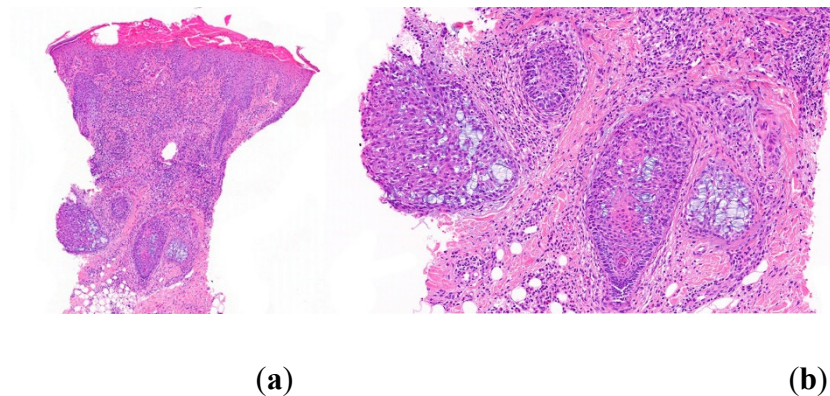

Figure 13. Alopecia mucinosa. Vertical sections. (a): Intense lymphocytic infiltrate observed both perifollicularly and intrafollicularly (HEX20); (b): Follicular mucinosis characterized by mucin deposition and reticular degeneration affecting the entire follicle (HEX100).

F **Keratosis follicularis spinulosa decalvans (KFSD) [80]**

X-linked genodermatosis characterized by widespread cicatricial alopecia, which affects various areas such as the scalp, eyebrows, eyelashes, and axillae. In addition to alopecia, individuals with KFSD may experience other associated symptoms such as photophobia and keratoderma.

1. Clinical Presentation:

- Alopecic patches with follicular papules with hyperkeratosis and pustules.

2. Histological Features [51] :

- Abnormal keratinization with hypergranulosis and compact hyperkeratosis affecting the infundibulum, followed by spongiosis and neutrophilic infiltrate.
- In later stages a chronic lymphocytic inflammation and fibrosis with a perifollicular distribution is observed
- In the final stages, destruction of the hair follicle with fibrosis and tricogranulomas can be observed.

5.5. *Lichenoid Folliculitis*

Lichenoid folliculitis is a term coined by Sperling in 2017 [45] used to encompass a group of cutaneous diseases characterized by fibrosis and chronic perifollicular inflammation. These conditions are characterized by the presence of keratotic papules, atrophy, scarring alopecia, and lichenoid changes upon histological examination. The diseases within the lichenoid folliculitis group can be divided into two main subgroups based on clinical characteristics. The first subgroup is keratosis pilaris atrophicans, which includes conditions such as keratosis pilaris atrophicans faciei/ulerythema ophryogenes, atrophoderma vermiculatum, and keratosis follicularis spinulosa decalvans. The second subgroup is the LPP subgroup, which includes classical LPP, FFA, Graham Little syndrome, and FAPD. These subgroups share histological similarities and demonstrate significant clinical overlap.

5.6. *Associated to Neutrophilic Inflammation*

Group of alopecias characterized by acneiform dilation of the hair follicle and a neutrophilic inflammatory infiltrate. It primarily affects the follicular epithelium and the surrounding dermis, progressing to a mixed inflammatory infiltrate with fibrosis over time. Another similar condition in this category is dissecting cellulitis of the scalp, but we will focus specifically on folliculitis decalvans in this article, as the histological findings are comparable in both conditions.

A Folliculitis decalvans [81,82]

Suppurative destructive folliculitis.

1. Clinical Features:

- Typically presents as alopecic patches with follicular pustules predominantly seen along the active borders.
- More frequently around the crown, but it can also involve other regions such as the beard, axilla, pubic area, arms, and legs.
- Tufting is frequent, where multiple hairs emerge from a single hair follicle.

2. Histological Features (Figure 14):

- Infundibular dilation with peri- and intrafollicular neutrophilic infiltrate in early stages.
- Polymorphous infiltrate in advanced stages (lymphocytes, plasma cells, histiocytes and multinucleated giant cells).
- Follicular loss and scarring.
- Naked hair shafts.
- Negative fungal stains (PAS, Grocott).
- Involvement of the interfollicular dermis.

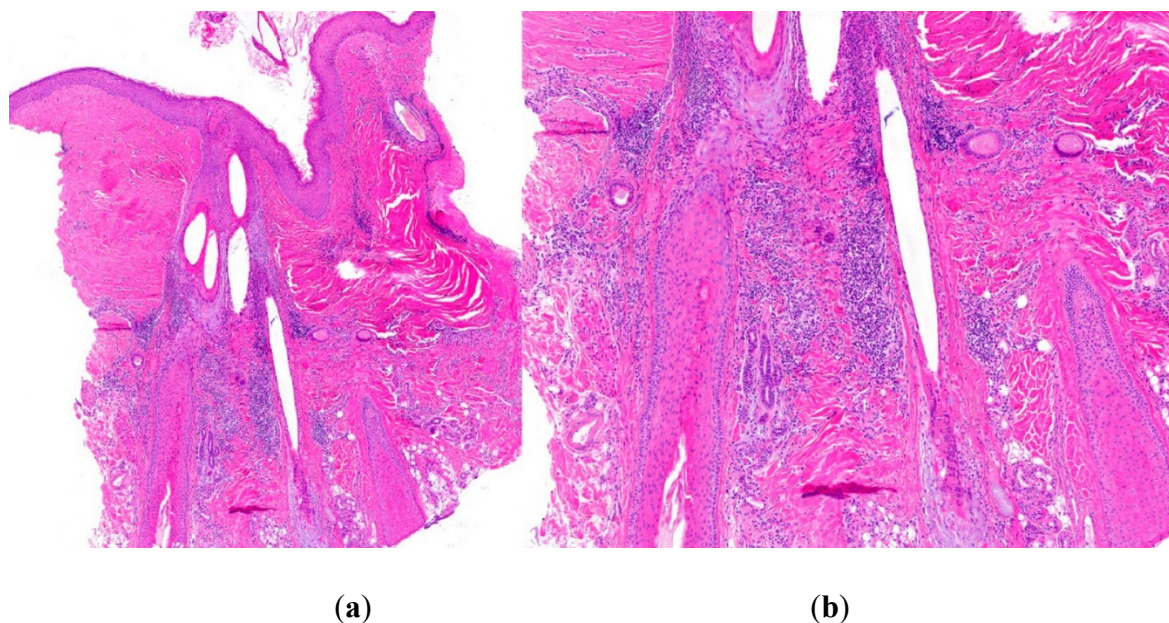

Figure 14. Folliculitis decalvans. (a) and (b): Vertical sections. Infundibular dilation accompanied by a polymorphous inflammatory infiltrate, both within and surrounding the hair follicle, characterized by polymorphonuclear leukocytes and multinucleated giant cells. (HE \times 20; HE \times 100).

5.7. Mixed Primary Cicatricial Alopecias

Includes acne keloidalis nuchae, erosive pustular dermatosis and acne necrotica.

5.8. Secondary Scarring Alopecia [83]

Secondary scarring alopecia refers to a group of alopecias that occur as a consequence of other processes, where the involvement of the hair follicle is incidental rather than the primary focus. There are various conditions that can fall into this category, including genodermatoses, physical or chemical

trauma, inflammatory dermatoses, drug-induced alopecia, and neoplasms. In this discussion, we will focus specifically on tinea capitis.

A Tinea capitis [84]

Fungal infection of the scalp that is predominantly seen in children. It is highly contagious and can spread rapidly, leading to epidemics in certain settings. The infection is commonly caused by two types of fungi: *Trichophyton tonsurans* (endothrix) and *Microsporum canis* (ectothrix).

1. Clinical Features:

- Common features include scaling, erythema (redness), and hair loss in the affected areas of the scalp.
- Hair may appear brittle and broken, and there may be evidence of inflammation and crusting.

2. Histological Features (figure 15):

- Endothrix: fungi are found inside the hair shaft.
- Ectothrix: fungi are seen around the hair shaft.
- Polymorphous inflammatory infiltrate.
- Damage of the follicular epithelium.
- Positive fungal stains (PAS, Grocott).

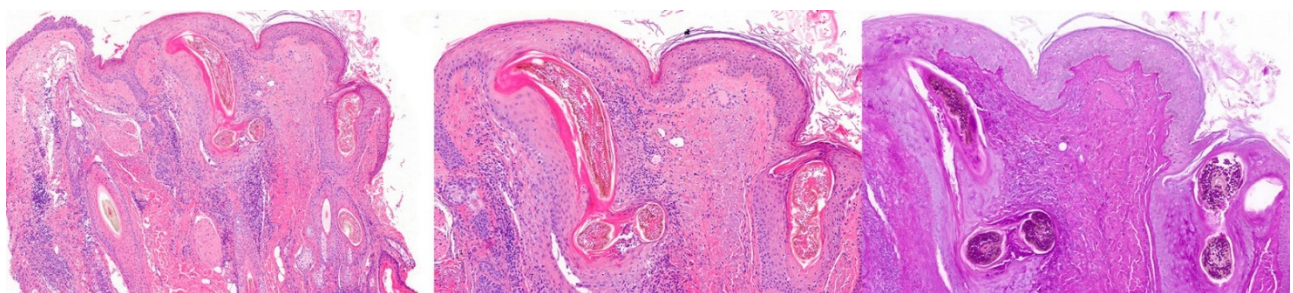

(a) (b)
(c)

Figure 15. Tinea capitis endothrix type. Vertical sections. (a) and (b): Intra and perifollicular inflammation with destruction of the epithelium (HEx20; HEx100); (c): Visualization of fungi within the hair shaft (PASx100).

5.9. Multifactorial Alopecias

Multifactorial alopecias refer to a group of conditions where the underlying causes of hair loss are a combination of multiple factors. These types of alopecias account for more than 10% of all cases of hair loss and involve a complex interplay of various factors contributing to the overall condition [85].

6. Algorithms

Different algorithms have been developed to aid in the interpretation of histological findings in the context of various clinical presentations. These algorithms provide a systematic approach to diagnosing and classifying different types of alopecia based on histopathological features. We refer our readers to the relevant literature [22,50,86,87].

7. Conclusions

Despite the lack of interest in alopecia biopsies by some pathologists, this area of dermatopathology is not more complex than any other. The objective of this article has been to briefly

review fundamental notions about the histopathology of the hair follicle and hair cycle, as well as sample management, and provide key diagnostic clinical and histopathological guidelines to confidently approach the study of alopecia biopsies.

References

1. Triantafyllidi, H.; Grafakos, A.; Ikonomidis, I.; Pavlidis, G.; Trivilou, P.; Schoinas, A.; Lekakis, J. Severity of Alopecia Predicts Coronary Changes and Arterial Stiffness in Untreated Hypertensive Men. *J Clin Hypertens (Greenwich)* **2017**, *19*, 51–57, doi:10.1111/jch.12871.
2. He, H.; Xie, B.; Xie, L. Male Pattern Baldness and Incidence of Prostate Cancer: A Systematic Review and Meta-Analysis. *Medicine (Baltimore)* **2018**, *97*, e11379, doi:10.1097/MD.00000000000011379.
3. Goren, A.; Vaño-Galván, S.; Wambier, C.G.; McCoy, J.; Gomez-Zubiaur, A.; Moreno-Arrones, O.M.; Shapiro, J.; Sinclair, R.D.; Gold, M.H.; Kovacevic, M.; et al. A Preliminary Observation: Male Pattern Hair Loss among Hospitalized COVID-19 Patients in Spain - A Potential Clue to the Role of Androgens in COVID-19 Severity. *J Cosmet Dermatol* **2020**, *19*, 1545–1547, doi:10.1111/jocd.13443.
4. Nguyen, B.; Tosti, A. Alopecia in Patients with COVID-19: A Systematic Review and Meta-Analysis. *JAAD Int* **2022**, *7*, 67–77, doi:10.1016/j.jdin.2022.02.006.
5. Buffoli, B.; Rinaldi, F.; Labanca, M.; Sorbellini, E.; Trink, A.; Guanziroli, E.; Rezzani, R.; Rodella, L.F. The Human Hair: From Anatomy to Physiology. *Int J Dermatol* **2014**, *53*, 331–341, doi:10.1111/ijd.12362.
6. Bernárdez, C.; Molina-Ruiz, A.M.; Requena, L. Histopatología de las alopecias. Parte I: alopecias no cicatriciales. *Actas Dermo-Sifiliográficas* **2015**, *106*, 158–167, doi:10.1016/j.ad.2014.07.006.
7. Koch, S.L.; Tridico, S.R.; Bernard, B.A.; Shriver, M.D.; Jablonski, N.G. The Biology of Human Hair: A Multidisciplinary Review. *Am J Hum Biol* **2020**, *32*, e23316, doi:10.1002/ajhb.23316.
8. Park, A.M.; Khan, S.; Rawnsley, J. Hair Biology: Growth and Pigmentation. *Facial Plast Surg Clin North Am* **2018**, *26*, 415–424, doi:10.1016/j.fsc.2018.06.003.
9. Moreno, C.; Requena, C.; Requena, L. Embriología, Histología y Fisiología Del Folículo Piloso. In *Neoplasias anexas cutáneas*; Aula Médica Ed.: Madrid, 2004; pp. 185–201.
10. Restrepo, R.; Calonje, E. E. Diseases of the Hair. In *McKee's Pathology of the Skin with Clinical Correlations*; Elsevier: London, 2012; Vol. 22, pp. 967–1050.
11. Ackerman, AB. An Algorithmic Method Based on Pattern Analysis. In *Histologic diagnosis of inflammatory skin diseases*; Ardor Scribendi: New York, USA, 2005.
12. Hordinsky, M. Scarring Alopecia: Diagnosis and New Treatment Options. *Dermatol Clin* **2021**, *39*, 383–388, doi:10.1016/j.det.2021.05.001.
13. Elston, D.M.; McCollough, M.L.; Angeloni, V.L. Vertical and Transverse Sections of Alopecia Biopsy Specimens: Combining the Two to Maximize Diagnostic Yield. *Journal of the American Academy of Dermatology* **1995**, *32*, 454–457, doi:10.1016/0190-9622(95)90068-3.
14. Elston, D.M.; Ferringer, T.; Dalton, S.; Fillman, E.; Tyler, W. A Comparison of Vertical versus Transverse Sections in the Evaluation of Alopecia Biopsy Specimens. *J Am Acad Dermatol* **2005**, *53*, 267–272, doi:10.1016/j.jaad.2005.03.007.
15. Stefanato, C.M. Histopathology of Alopecia: A Clinicopathological Approach to Diagnosis. *Histopathology* **2010**, *56*, 24–38, doi:10.1111/j.1365-2559.2009.03439.x.
16. Trachsler, S.; Trueb, R.M. Value of Direct Immunofluorescence for Differential Diagnosis of Cicatricial Alopecia. *Dermatology* **2005**, *211*, 98–102, doi:10.1159/000086436.
17. Headington, J.T. Transverse Microscopic Anatomy of the Human Scalp. A Basis for a Morphometric Approach to Disorders of the Hair Follicle. *Arch Dermatol* **1984**, *120*, 449–456.
18. Frishberg, D.P.; Sperling, L.C.; Guthrie, V.M. Transverse Scalp Sections: A Proposed Method for Laboratory Processing. *J Am Acad Dermatol* **1996**, *35*, 220–222, doi:10.1016/s0190-9622(96)90328-x.
19. LaSenna, C.; Miteva, M. Special Stains and Immunohistochemical Stains in Hair Pathology. *Am J Dermatopathol* **2016**, *38*, 327–337, doi:10.1097/DAD.0000000000000418.
20. Fung, M.A.; Sharon, V.R.; Ratnarathorn, M.; Konia, T.H.; Barr, K.L.; Mirmirani, P. Elastin Staining Patterns in Primary Cicatricial Alopecia. *J Am Acad Dermatol* **2013**, *69*, 776–782, doi:10.1016/j.jaad.2013.07.018.
21. Miteva, M.; Tosti, A. Polarized Microscopy as a Helpful Tool to Distinguish Chronic Nonscarring Alopecia from Scarring Alopecia. *Arch Dermatol* **2012**, *148*, 91–94, doi:10.1001/archdermatol.2011.344.
22. Kolivras, A.; Thompson, C. Primary Scalp Alopecia: New Histopathological Tools, New Concepts and a Practical Guide to Diagnosis. *J Cutan Pathol* **2017**, *44*, 53–69, doi:10.1111/cup.12822.
23. Kamyab, K.; Rezvani, M.; Seirafi, H.; Mortazavi, S.; Teymourpour, A.; Abtahi, S.; Nasimi, M. Distinguishing Immunohistochemical Features of Alopecia Areata from Androgenic Alopecia. *J Cosmet Dermatol* **2019**, *18*, 422–426, doi:10.1111/jocd.12677.
24. Fening, K.; Parekh, V.; McKay, K. CD123 Immunohistochemistry for Plasmacytoid Dendritic Cells Is Useful in the Diagnosis of Scarring Alopecia. *J Cutan Pathol* **2016**, *43*, 643–648, doi:10.1111/cup.12725.

25. Krishnamurthy, S.; Tirumalae, R.; Inchara, Y.K. Plasmacytoid Dendritic Cell Marker (CD123) Expression in Scarring and Non-Scarring Alopecia. *J Cutan Aesthet Surg* **2022**, *15*, 179–182, doi:10.4103/JCAS.JCAS_126_19.
26. Nguyen, J.V.; Hudacek, K.; Whitten, J.A.; Rubin, A.I.; Seykora, J.T. The HoVert Technique: A Novel Method for the Sectioning of Alopecia Biopsies. *J Cutan Pathol* **2011**, *38*, 401–406, doi:10.1111/j.1600-0560.2010.01669.x.
27. Wain, E.M.; Stefanato, C.M. Four Millimetres: A Variable Measurement? *Br J Dermatol* **2007**, *156*, 404, doi:10.1111/j.1365-2133.2006.07663.x.
28. Adams, L.; Amphlett, A.; Gardette, E.; Deroide, F.; Jones, J. The Modified HoVert (MHoVert) Method Improves Diagnostic Certainty Compared to the St John's Protocol for Alopecia Biopsy Specimens: A Retrospective Single Center Study. *J Cutan Pathol* **2023**, doi:10.1111/cup.14447.
29. Sellheyer, K.; Bergfeld, W.F. Histopathologic Evaluation of Alopecias. *Am J Dermatopathol* **2006**, *28*, 236–259, doi:10.1097/00000372-200606000-00051.
30. Price, V.H. Androgenetic Alopecia in Women. *J Investig Dermatol Symp Proc* **2003**, *8*, 24–27, doi:10.1046/j.1523-1747.2003.12168.x.
31. Sehgal, V.N.; Aggarwal, A.K.; Srivastava, G.; Rajput, P. Male Pattern Androgenetic Alopecia. *Skinmed* **2006**, *5*, 128–135, doi:10.1111/j.1540-9740.2006.05338.x.
32. Piraccini, B.M.; Alessandrini, A. Androgenetic Alopecia. *G Ital Dermatol Venereol* **2014**, *149*, 15–24.
33. Rebora, A. Telogen Effluvium: A Comprehensive Review. *Clin Cosmet Investig Dermatol* **2019**, *12*, 583–590, doi:10.2147/CCID.S200471.
34. Werner, B.; Mulinari-Brenner, F. Clinical and Histological Challenge in the Differential Diagnosis of Diffuse Alopecia: Female Androgenetic Alopecia, Telogen Effluvium and Alopecia Areata - Part I. *An Bras Dermatol* **2012**, *87*, 742–747, doi:10.1590/s0365-05962012000500012.
35. Zhou, C.; Li, X.; Wang, C.; Zhang, J. Alopecia Areata: An Update on Etiopathogenesis, Diagnosis, and Management. *Clin Rev Allergy Immunol* **2021**, *61*, 403–423, doi:10.1007/s12016-021-08883-0.
36. Pratt, C.H.; King, L.E.; Messenger, A.G.; Christiano, A.M.; Sundberg, J.P. Alopecia Areata. *Nat Rev Dis Primers* **2017**, *3*, 17011, doi:10.1038/nrdp.2017.11.
37. Simakou, T.; Butcher, J.P.; Reid, S.; Henriquez, F.L. Alopecia Areata: A Multifactorial Autoimmune Condition. *J Autoimmun* **2019**, *98*, 74–85, doi:10.1016/j.jaut.2018.12.001.
38. Hautmann, G.; Hercogova, J.; Lotti, T. Trichotillomania. *J Am Acad Dermatol* **2002**, *46*, 807–821; quiz 822–826, doi:10.1067/mjd.2002.122749.
39. Thakur, B.K.; Verma, S.; Raphael, V.; Khonglah, Y. Extensive Tonsure Pattern Trichotillomania-Trichoscopy and Histopathology Aid to the Diagnosis. *Int J Trichology* **2013**, *5*, 196–198, doi:10.4103/0974-7753.130400.
40. Muller, S.A. Trichotillomania: A Histopathologic Study in Sixty-Six Patients. *J Am Acad Dermatol* **1990**, *23*, 56–62, doi:10.1016/0190-9622(90)70186-1.
41. Donovan, J.C.; Mirmirani, P. Transversely Sectioned Biopsies in the Diagnosis of End-Stage Traction Alopecia. *Dermatol Online J* **2013**, *19*, 11.
42. Ngwanya, R.M.; Adeola, H.A.; Beach, R.A.; Gantsho, N.; Walker, C.L.; Pillay, K.; Prokopetz, R.; Gumedze, F.; Khumalo, N.P. Reliability of Histopathology for the Early Recognition of Fibrosis in Traction Alopecia: Correlation with Clinical Severity. *Dermatopathology (Basel)* **2019**, *6*, 170–181, doi:10.1159/000500509.
43. Samrao, A.; Mirmirani, P. Postpartum Telogen Effluvium Unmasking Traction Alopecia. *Skin Appendage Disord* **2022**, *8*, 328–332, doi:10.1159/000521705.
44. Olsen, E.A.; Bergfeld, W.F.; Cotsarelis, G.; Price, V.H.; Shapiro, J.; Sinclair, R.; Solomon, A.; Sperling, L.; Stenn, K.; Whiting, D.A.; et al. Summary of North American Hair Research Society (NAHRS)-Sponsored Workshop on Cicatricial Alopecia, Duke University Medical Center, February 10 and 11, 2001. *J Am Acad Dermatol* **2003**, *48*, 103–110, doi:10.1067/mjd.2003.68.
45. Uchiyama, M. Primary Cicatricial Alopecia: Recent Advances in Evaluation and Diagnosis Based on Trichoscopic and Histopathological Observation, Including Overlapping and Specific Features. *J Dermatol* **2022**, *49*, 37–54, doi:10.1111/1346-8138.16252.
46. Somani, N.; Bergfeld, W.F. Cicatricial Alopecia: Classification and Histopathology. *Dermatol Ther* **2008**, *21*, 221–237, doi:10.1111/j.1529-8019.2008.00203.x.
47. Tan, T.; Guitart, J.; Gerami, P.; Yazdan, P. Eccrine Duct Dilation as a Marker of Cicatricial Alopecia. *Am J Dermatopathol* **2017**, *39*, 668–671, doi:10.1097/DAD.0000000000000747.
48. Tan, T.L.; Doytcheva, K.; Guitart, J.; Gerami, P.; Yazdan, P. Dilation of Multiple Eccrine Ducts as a Highly Specific Marker for Cicatricial Alopecia. *Am J Dermatopathol* **2019**, *41*, 871–878, doi:10.1097/DAD.0000000000001396.
49. Bolduc, C.; Sperling, L.C.; Shapiro, J. Primary Cicatricial Alopecia: Lymphocytic Primary Cicatricial Alopecias, Including Chronic Cutaneous Lupus Erythematosus, Lichen Planopilaris, Frontal Fibrosing Alopecia, and Graham-Little Syndrome. *J Am Acad Dermatol* **2016**, *75*, 1081–1099, doi:10.1016/j.jaad.2014.09.058.

50. Sperling, L.C.; Cowper, S.E. The Histopathology of Primary Cicatricial Alopecia. *Semin Cutan Med Surg* **2006**, *25*, 41–50, doi:10.1016/j.sder.2006.01.006.
51. Bernárdez, C.; Molina-Ruiz, A.M.; Requena, L. Histopatología de las alopecias. Parte II: alopecias cicatriciales. *Actas Dermo-Sifiliográficas* **2015**, *106*, 260–270, doi:10.1016/j.ad.2014.06.016.
52. Vañó-Galván, S.; Saceda-Corralo, D.; Moreno-Arrones, Ó.M.; Camacho-Martinez, F.M. Updated Diagnostic Criteria for Frontal Fibrosing Alopecia. *J Am Acad Dermatol* **2018**, *78*, e21–e22, doi:10.1016/j.jaad.2017.08.062.
53. Poblet, E.; Jiménez, F.; Pascual, A.; Piqué, E. Frontal Fibrosing Alopecia versus Lichen Planopilaris: A Clinicopathological Study. *Int J Dermatol* **2006**, *45*, 375–380, doi:10.1111/j.1365-4632.2006.02507.x.
54. Esteban-Lucía, L.; Molina-Ruiz, A.M.; Requena, L. Update on Frontal Fibrosing Alopecia. *Actas Dermosifiliogr* **2017**, *108*, 293–304, doi:10.1016/j.ad.2016.11.012.
55. Porriño-Bustamante, M.L.; Fernández-Pugnaire, M.A.; Arias-Santiago, S. Frontal Fibrosing Alopecia: A Review. *J Clin Med* **2021**, *10*, 1805, doi:10.3390/jcm10091805.
56. Chew, A.-L.; Bashir, S.J.; Wain, E.M.; Fenton, D.A.; Stefanato, C.M. Expanding the Spectrum of Frontal Fibrosing Alopecia: A Unifying Concept. *J Am Acad Dermatol* **2010**, *63*, 653–660, doi:10.1016/j.jaad.2009.09.020.
57. Porriño-Bustamante, M.L.; Montero-Vílchez, T.; Pinedo-Moraleda, F.J.; Fernández-Flores, Á.; Fernández-Pugnaire, M.A.; Arias-Santiago, S. Frontal Fibrosing Alopecia and Sunscreen Use: A Cross-Sectional Study of Actinic Damage. *Acta Derm Venereol* **2022**, *102*, adv00757, doi:10.2340/actadv.v102.306.
58. Porriño-Bustamante, M.L.; Pinedo-Moraleda, F.J.; Fernández-Flores, Á.; Montero-Vílchez, T.; Fernández-Pugnaire, M.A.; Arias-Santiago, S. Frontal Fibrosing Alopecia: A Histopathological Comparison of the Frontal Hairline with Normal-Appearing Scalp. *J Clin Med* **2022**, *11*, 4121, doi:10.3390/jcm11144121.
59. Donati, A.; Molina, L.; Doche, I.; Valente, N.S.; Romiti, R. Facial Papules in Frontal Fibrosing Alopecia: Evidence of Vellus Follicle Involvement. *Arch Dermatol* **2011**, *147*, 1424–1427, doi:10.1001/archdermatol.2011.321.
60. López-Pestaña, A.; Tuneu, A.; Lobo, C.; Ormaechea, N.; Zubizarreta, J.; Vildosola, S.; Del Alcazar, E. Facial Lesions in Frontal Fibrosing Alopecia (FFA): Clinicopathological Features in a Series of 12 Cases. *J Am Acad Dermatol* **2015**, *73*, 987.e1–6, doi:10.1016/j.jaad.2015.08.020.
61. Rakhshan, A.; Momenpour, N.; Dadkhahfar, S.; Gheisari, M. Histopathological and Immunohistochemical Features of Facial Papules in Frontal Fibrosing Alopecia. *Clin Exp Dermatol* **2021**, *46*, 1248–1254, doi:10.1111/ced.14670.
62. Fernandez-Flores, A.; Manjón, J.A. Histopathology of Keratotic Papules of the Limbs in Frontal Fibrosing Alopecia. *J Cutan Pathol* **2016**, *43*, 468–471, doi:10.1111/cup.12691.
63. Miteva, M. Frontal Fibrosing Alopecia Involving the Limbs Shows Inflammatory Pattern on Histology: A Review of 13 Cases. *Am J Dermatopathol* **2020**, *42*, 226–229, doi:10.1097/DAD.0000000000001500.
64. Miteva, M.; Tosti, A. The Follicular Triad: A Pathological Clue to the Diagnosis of Early Frontal Fibrosing Alopecia. *British Journal of Dermatology* **2012**, *166*, 440–442, doi:10.1111/j.1365-2133.2011.10533.x.
65. Miteva, M.; Castillo, D.; Sabiq, S. Adipose Infiltration of the Dermis, Involving the Arrector Pili Muscle, and Dermal Displacement of Eccrine Sweat Coils: New Histologic Observations in Frontal Fibrosing Alopecia. *Am J Dermatopathol* **2019**, *41*, 492–497, doi:10.1097/DAD.0000000000001349.
66. Srivastava, M.; Mikkilineni, R.; Konstadt, J. Lassueur-Graham-Little-Piccardi Syndrome. *Dermatol Online J* **2007**, *13*, 12.
67. László, F.G. Graham-Little-Piccardi-Lasseur Syndrome: Case Report and Review of the Syndrome in Men. *Int J Dermatol* **2014**, *53*, 1019–1022, doi:10.1111/j.1365-4632.2012.05672.x.
68. Jerjen, R.; Pinczewski, J.; Sinclair, R.; Bhojru, B. Clinicopathological Characteristics and Treatment Outcomes of Fibrosing Alopecia in a Pattern Distribution: A Retrospective Cohort Study. *J Eur Acad Dermatol Venereol* **2021**, *35*, 2440–2447, doi:10.1111/jdv.17604.
69. Zinkernagel, M.S.; Trüeb, R.M. Fibrosing Alopecia in a Pattern Distribution: Patterned Lichen Planopilaris or Androgenetic Alopecia with a Lichenoid Tissue Reaction Pattern? *Arch Dermatol* **2000**, *136*, 205–211, doi:10.1001/archderm.136.2.205.
70. Griggs, J.; Trüeb, R.M.; Gavazzoni Dias, M.F.R.; Hordinsky, M.; Tosti, A. Fibrosing Alopecia in a Pattern Distribution. *J Am Acad Dermatol* **2021**, *85*, 1557–1564, doi:10.1016/j.jaad.2019.12.056.
71. Brocq, L. Alopecia. *J Cutan Vener Dis* **1885**, *3*, 49–50.
72. Silvers, D.N.; Katz, B.E.; Young, A.W. Pseudopelade of Brocq Is Lichen Planopilaris: Report of Four Cases That Support This Nosology. *Cutis* **1993**, *51*, 99–105.
73. Amato, L.; Mei, S.; Massi, D.; Gallerani, I.; Fabbri, P. Cicatricial Alopecia: a Dermatopathologic and Immunopathologic Study of 33 Patients (Pseudopelade of Brocq Is Not a Specific Clinico-Pathologic Entity). *Int J Dermatol* **2002**, *41*, 8–15, doi:10.1046/j.1365-4362.2002.01331.x.
74. Baeza-Hernández, G.; Jaquero-Valero, M.I.; Rubio-Aguilera, R.F.; Araya-Umaña, L.C.; Horcajada-Reales, C.; Moreno-Torres, A. Elastic Stain in Pseudopelade of Brocq: A Helpful Histopathological Diagnostic Clue. *Dermatol Pract Concept* **2023**, *13*, e2023088, doi:10.5826/dpc.1302a88.

75. Roche, F.C.; Fischer, A.S.; Williams, D.; Ogunleye, T.; Seykora, J.T.; Taylor, S.C. Central Centrifugal Cicatricial Alopecia: Histologic Progression Correlates with Advancing Age. *J Am Acad Dermatol* **2022**, *86*, 178–179, doi:10.1016/j.jaad.2021.01.028.
76. Sun, C.W.; Motaparthy, K.; Hsu, S. Central Centrifugal Cicatricial Alopecia and Lichen Planopilaris Can Look Identical on Histopathology. *Skinmed* **2020**, *18*, 365–366.
77. Hooper, K.K.; Smoller, B.R.; Brown, J.A. Idiopathic Follicular Mucinosis or Mycosis Fungoides? Classification and Diagnostic Challenges. *Cutis* **2015**, *95*, E9–E14.
78. Khalil, J.; Kurban, M.; Abbas, O. Follicular Mucinosis: A Review. *Int J Dermatol* **2021**, *60*, 159–165, doi:10.1111/ijd.15165.
79. Vignon-Pennamen, M.-D.; Groupe d'histopathologie cutanée de la Société française de dermatologie [Follicular mucinosis]. *Ann Dermatol Venerol* **2011**, *138*, 707–709, doi:10.1016/j.annder.2011.02.001.
80. Bellet, J.S.; Kaplan, A.L.; Selim, M.A.; Olsen, E.A. Keratosis Follicularis Spinulosa Decalvans in a Family. *J Am Acad Dermatol* **2008**, *58*, 499–502, doi:10.1016/j.jaad.2007.03.028.
81. Uchiyama, M.; Harada, K.; Tobita, R.; Irisawa, R.; Tsuboi, R. Histopathologic and Dermoscopic Features of 42 Cases of Folliculitis Decalvans: A Case Series. *J Am Acad Dermatol* **2021**, *85*, 1185–1193, doi:10.1016/j.jaad.2020.03.092.
82. Rossi, A.; Garelli, V.; Muscianese, M.; Pranteda, G.; Caro, G.; D'Arino, A.; Fortuna, M.C. Clinical and Trichoscopic Correlation of Primary Neutrophilic Scarring Alopecia: Folliculitis Decalvans and Dissecting Cellulitis. *G Ital Dermatol Venereol* **2020**, *155*, 506–508, doi:10.23736/S0392-0488.18.06027-3.
83. Nanda, S.; De Bedout, V.; Miteva, M. Alopecia as a Systemic Disease. *Clin Dermatol* **2019**, *37*, 618–628, doi:10.1016/j.clindermatol.2019.07.026.
84. Elmas, Ö.F.; Durdu, M. Histopathology in the Diagnosis of Tinea Capitis: When to Do, How to Interpret? *Mycopathologia* **2023**, doi:10.1007/s11046-023-00711-7.
85. Wohltmann, W.E.; Sperling, L. Histopathologic Diagnosis of Multifactorial Alopecia. *J Cutan Pathol* **2016**, *43*, 483–491, doi:10.1111/cup.12698.
86. Eudy, G.; Solomon, A.R. The Histopathology of Noncicatricial Alopecia. *Semin Cutan Med Surg* **2006**, *25*, 35–40, doi:10.1016/j.sder.2006.01.005.
87. Kanti, V.; Röwert-Huber, J.; Vogt, A.; Blume-Peytavi, U. Cicatricial Alopecia. *J Dtsch Dermatol Ges* **2018**, *16*, 435–461, doi:10.1111/ddg.13498.

Disclaimer/Publisher's Note: The statements, opinions and data contained in all publications are solely those of the individual author(s) and contributor(s) and not of MDPI and/or the editor(s). MDPI and/or the editor(s) disclaim responsibility for any injury to people or property resulting from any ideas, methods, instructions or products referred to in the content.