

Review

Vertebrate Animal Models of RP59: Current Status and Future Prospects

Steven J. Fliesler^{1,2*}, Sriganesh Ramachandra Rao^{1,2}, Mai N. Nguyen³, Mahmoud Tawfik KhalafAllah³ and Steven J. Pittler³

¹ Departments of Ophthalmology and Biochemistry and Neuroscience Graduate Program, Jacobs School of Medicine, State University of New York- University at Buffalo, Buffalo, NY, United States

² Research Service, VA Western NY Healthcare System, Buffalo, NY, United States

³Department of Optometry and Vision Science, Vision Science Research Center, School of Optometry, University of Alabama at Birmingham, Birmingham, AL, United States

* Correspondence: fliesler@buffalo.edu; Tel.: (+1) 716-862-6538)

Abstract: Retinitis pigmentosa-59 (RP59) is a rare, recessive form of RP, caused by mutations in the gene encoding DHDDS (dehydrodolichyl diphosphate synthase). DHDDS forms a heterotetrameric complex with Nogo-B Receptor (NgBR; gene *NUS1*) to form a *cis*-prenyltransferase (CPT) enzyme complex, which is required for synthesis of dolichol, which in turn is required for protein *N*-glycosylation as well as other glycosylation reactions in eukaryotic cells. Herein, we review the published phenotypic characteristics of RP59 models extant, with an emphasis on their ocular phenotypes, based primarily upon knock-in of known RP59-associated DHDDS mutations as well as cell type- and tissue-specific knockout of *DHDDS* alleles in mice. We also briefly review findings in RP59 patients with retinal disease and other patients with *DHDDS* mutations causing epilepsy and other neurologic disease. We discuss these findings in the context of addressing “knowledge gaps” in our current understanding of the underlying pathobiology mechanism of RP59, as well as their potential utility for developing therapeutic interventions to block the onset, or to dampen the severity or progression, of RP59.

Keywords: *cis*-prenyltransferase; DHDDS; dolichol; Nogo-B receptor; retinal degeneration; RP59

1. Introduction

Retinitis pigmentosa (RP), rather than being a single disease entity, is a family of distinct hereditary retinal degenerative diseases that share some phenotypic features, including progressive and irreversible loss of peripheral vision, due to initial dysfunction and death of rod photoreceptors, followed eventually by cone photoreceptor dysfunction and death, ultimately resulting in complete blindness [1]. In 2011, a previously unknown, rare, recessive, non-syndromic form of RP was recognized, where the molecular defect involved mutations in the gene encoding the protein, DHDDS (dehydrodolichyl diphosphate synthase; OMIM# 608172) [2, 3]. This form of RP was named “RP59” (OMIM#613861) and exhibits most of the canonical features associated with RP.

While the frequency of RP59 is rare in the general population, it has been estimated RP59 accounts for nearly one-third of RP cases involving Ashkenazi Jewish patients. The most common *DHDDS* alleles (associated with visual deficits) reported to date are homozygous K42E (*i.e.*, replacement of Lys with Glu at position 42 of the polypeptide chain) and compound heterozygous K42E/T206A (replacement of Thr with Ala at position 206); additional alleles (*e.g.*, K42E/R98W and W64X/C148EfsX11 that exhibits ocular and systemic features) also have been reported [2-10]. DHDDS is the catalytic component of the *cis*-prenyltransferase (CPT) enzyme complex, that also includes Nogo-B receptor (NgBR; OMIM# 610463) as a partner subunit; this heterotetrameric enzyme complex is required for synthesis of the long-chain isoprenoid lipid-soluble molecule, dolichol (Dol), and its phosphorylated derivatives, *e.g.*, dolichyl phosphate (Dol-P) [11-14]. The only established

biological function of these isoprenoids is to serve as the obligate glycan carriers for protein *N*-glycosylation and *O*- and *C*-mannosylation as well as glycosylphosphatidylinositol (GPI) “anchor” synthesis [15-19].

The dolichol-dependent (“lipid-linked”) oligosaccharide pathway is present and active in the vertebrate retina [20-22]. Blocking Dol-P-dependent glycosylation with pharmacological agents, *e.g.*, tunicamycin, has been shown to result in disruption of photoreceptor outer segment (OS) morphogenesis and retinal degeneration [23-27]. Because of these facts, as well as findings obtained with a *Dhdds* knock-down zebrafish model (see below), RP59 has been classified as a “congenital disorder of glycosylation” (or CDG) [28-31]. However, the reported cases of RP59 have not presented evidence that DHDDS activity has been compromised by the mutations so far associated with that disease, nor have they directly demonstrated that RP59 entails defective glycosylation. Hence, it seems unwarranted (or at least premature) to classify RP59 as a CDG. Also, several recent reports have described *DHDDS* variants with a limited range of non-ocular pathological features, including progressive myoclonic epileptic seizures, tremor, hypertonias, myoclonic status epilepticus, and congenital malformations [32-41]. One of these reports identified a patient with a specific deletion of amino acid K42 without ocular abnormalities [35].

Curiously, despite the fact that every cell type and tissue in the body carries out dolichol-dependent glycosylation reactions and, in fact, require such capability for cellular viability and to achieve and maintain cellular differentiation, RP59 has been classified as “non-syndromic”, *i.e.*, pathology is primarily manifested in the eye/retina, rather than involving other bodily organs and tissues [4, 42]. The reason for this is unknown: for example, there are no known retina-specific functions of DHDDS or dolichols. Here, we briefly summarize the progress made to date in generating and characterizing animal models of RP59, and new insights derived therefrom regarding the possible pathobiological mechanism underlying RP59.

2. Zebrafish model of RP59

Zebrafish offer a tractable experimental vertebrate animal, readily obtained and maintained in a laboratory setting, for modeling a variety of human diseases, including retinal degenerative diseases [43, 44]. A zebrafish *Dhdds* transient knockdown model of RP59 was generated, using morpholino oligonucleotides injected at the one-cell embryo stage [45]. By postnatal (PN) day four, *Dhdds* knockdown fish failed to respond to the offset of light (unlike uninjected or sham-injected zebrafish) and exhibited dramatically shortened or missing photoreceptor outer segments (OS) compared to wildtype age-matched controls. Using fluorescently-tagged peanut agglutinin (PNA), which selectively binds to a disaccharide that is present in the extracellular matrix surrounding cone photoreceptors (called the “cone matrix sheath”, or CMS) [46, 47], the retinas of *Dhdds* knockdown fish exhibit little or no PNA binding, whereas control fish retinas’ CMS were robustly labeled. While the observed decrease in PNA binding has been interpreted as lack of glycosylation, it may be alternatively due to early loss of cone photoreceptors.

Based on these results, the authors concluded that suppression of functional DHDDS compromises the viability of cone photoreceptors and the formation and maintenance of the cone OS. They further posited that these findings “support the hypothesis that insufficient DHDDS function leads to retinal degeneration.” It should be noted that, unlike human or rodent retinas, the photoreceptor population in the zebrafish retina is cone-dominant (*ca.* 50-60%), as opposed to rod-dominant, and PNA does not bind to the extracellular matrix that surrounds the rod OS. Unfortunately, this putative RP59 animal model, to date, has not been more expansively characterized, and it is yet unclear how relevant this zebrafish model is to RP59.

3. Mouse models of RP59

The mouse is the most commonly used vertebrate animal model in experimental biology, including in studies relevant to eye and vision research [48, 49]. The mouse retina

is a “duplex” retina (*i.e.*, possesses both rod and cone photoreceptors), but the rods heavily dominate the photoreceptor population (*ca.* 97%), while the cones are far less numerous. Also, unlike the human or nonhuman primate retina, the mouse retina lacks a cone-rich macula or fovea. Nonetheless, the fundamental cell biology and physiological processes that are extant in the mouse and human retina are quite comparable. Further, DHDDS is largely conserved in mammals; specifically, murine and human DHDDS exhibit 92.4% sequence identity with a 100% query coverage ($E=0.0$) (using BLASTP algorithm) [13, 50, 51]. Hence, there have been efforts to generate murine models of RP59, using both knock-in and knock-out genetic manipulation of the *Dhdds* gene:

3.1. K42E *Dhdds* knock-in mouse

Using CRISPR-Cas9 gene-editing technology, a viable mouse model of RP59 has been generated (on a C57BL/6J background), and the ocular phenotype of mice either heterozygous (*Dhdds*^{K42E/+}) or homozygous (*Dhdds*^{K42E/K42E}) for this mutation has been reported [52]. The morphological organization of the retina of *Dhdds* mutants and age-matched wildtype (WT) controls was evaluated *in vivo*, using spectral domain-optical coherence tomography (SD-OCT), a non-invasive and quantitative analytical method. Surprisingly, no obvious structural abnormalities were observed as a function of *Dhdds* mutation, at least up to PN 12 months. Quantification of the total thickness of the neural retina as well as the thickness of the outer nuclear layer (ONL), the latter being specifically relevant to the health and persistence of photoreceptors, was performed to assess retinal structure. No overt differences in these quantifiable parameters were observed, comparing mutant and age-matched wild type (WT) mice. Hence, unlike human RP59, this mouse model did not appear to exhibit obvious retinal degeneration, even up to one year of age.

Retinal frozen sections were probed with antibodies against glial fibrillary acidic protein (GFAP; a biomarker of astrocytes and glia) and opsin (the visual pigment apoprotein; a biomarker for rod photoreceptors, especially the OS) (Fig. 1).

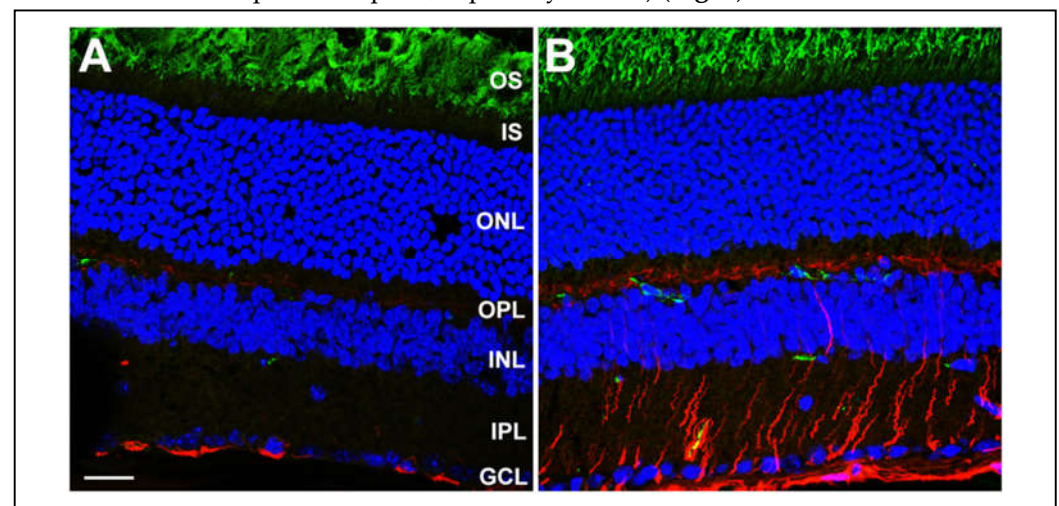

Figure 1. Immunofluorescence confocal microscopy images of (A) WT control and (B) *Dhdds*^{K42E/K42E} mouse retinas (age: PN 2 months). Binding of antibodies against GFAP (red) and rod opsin (green) is shown, with DAPI (blue) counterstain. Abbreviations: OS, outer segment layer; IS, inner segment layer; ONL, outer nuclear layer; OPL, outer plexiform layer; INL, inner nuclear layer; IPL, inner plexiform layer; GCL, ganglion cell layer. Scale bar (both panels): 20 μ m. (Reproduced (open access) from Ramachandra Rao S et al., *Cells*. 2020 Apr 7; 9(4):896 [51].).

Despite the seemingly normal appearance of the retina, anti-GFAP immunoreactivity was markedly elevated in *Dhdds*^{K42E/K42E} mice, relative to controls, and the radial labeling pattern reaching from the internal limiting membrane (ILM, the vitreoretinal interface) to the ONL was indicative of gliotic reactivity. However, opsin immunolocalization was comparable in mutant and control retinas, and there was no evidence of mislocalization

of opsin (*i.e.*, opsin was almost exclusively localized to the rod OS, rather than being partially distributed along the plasma membrane of the rod inner segment or down the axonal process or to the synaptic ending, as is commonly observed when rods undergo degeneration). Also, Concanavalin-A (Con-A) lectin cytochemistry, with and without PNGase-F treatment, was performed to assess protein glycosylation status of *Dhdds*^{K42E/K42E} and WT mice (**Fig. 2**). [PNGase-F treatment was done to simulate the scenario of a glycosylation defect, and to demonstrate that the lectin cytochemistry approach could detect such a defect, if present, in the mutant retinas.] Con-A labeling and PNGase-F sensitivity were comparable in mutant and control retinas. Hence, there was no evidence of globally compromised protein *N*-glycosylation in homozygous K42E *Dhdds* mutant retinas.

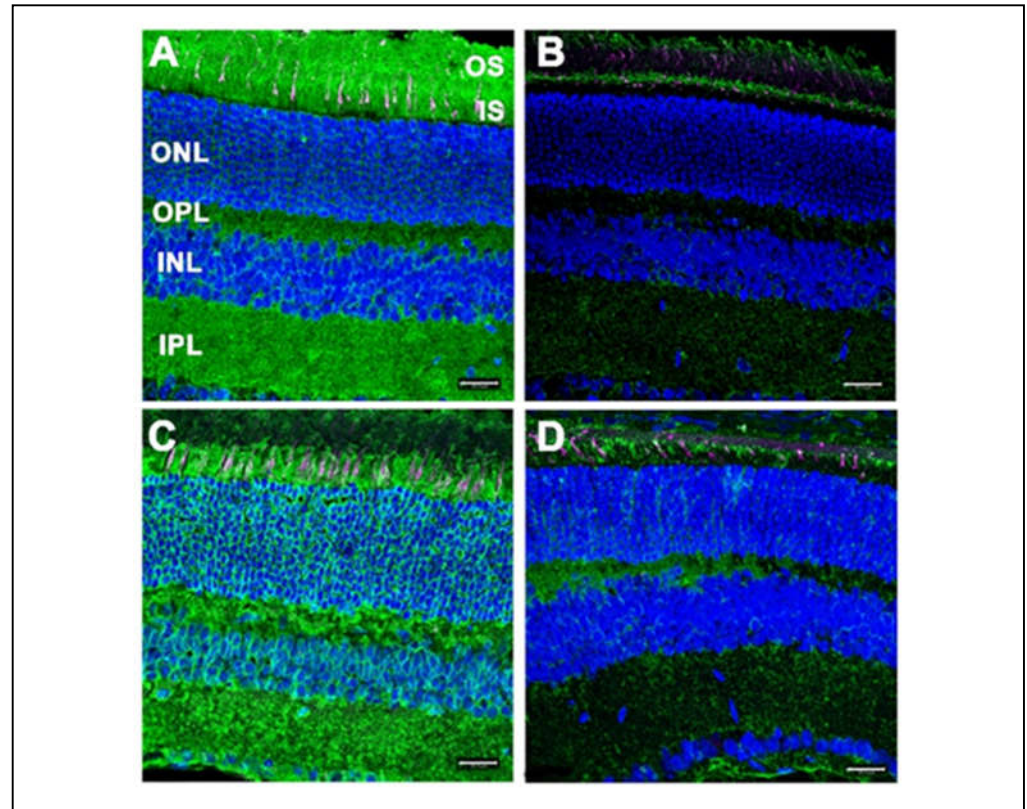

Figure 2. Binding of fluor-labeled Con-A (green) to retinas from (A,B) WT control and (C,D) *Dhdds*^{K42E/K42E} mice, with (B,D) or without (A,C) pretreatment with PNGase-F (age: PN 6 months). Binding of fluor-labeled peanut agglutinin (PNA; magenta) also shown; DAPI (blue) counterstain. Abbreviations: See legend, Fig. 1. Scale bar (all panels): 20 μ m. (Reproduced (open access) from Ramachandra Rao S et al., *Cells*. 2020 Apr 7; 9(4):896 [51].).

That initial report did not include any electrophysiological (electroretinography, ERG) analysis. However, subsequently, it has been discovered that this knock-in mouse model of RP59 exhibits initially subtle and then progressively more marked ERG defects. Starting at about PN 1 month of age, there are progressive reductions in the dark-adapted (scotopic; rod-driven) and light-adapted (photopic; cone-driven) ERG b-wave amplitudes, while the a-wave amplitudes exhibit no significant reductions [53] *i.e.*, a “negative b-wave.” Those findings suggest there is defective transmission of visual information from rod and cone photoreceptors to their respective bipolar cell populations. Also, a more recent study has further evaluated the presence of structural abnormalities in the retinal pigment epithelium (RPE) and in the inner retina of the homozygous K42E *Dhdds* mutant mouse at PN 18 months, compared to age-matched C57BL/6J (WT) mice [54]. Grossly, retinal histology was comparable in both the mutant and WT mice. However, ectopic rod photoreceptor nuclei were found intermittently in the OPL of mutant retinas, and second-order neuronal processes were reduced, especially in the periphery. Pyknotic nuclei also were observed in the outer and inner nuclear layers (ONL, INL), and TUNEL-positive

cells (consistent with apoptotic cell death) were far more numerous in retinas of the mutant than in WT mice. Ultrastructural features of the OPL and INL were mostly comparable in both mutant and WT retinas, however, some photoreceptor cell bodies and their synaptic terminals displayed darkened cellular material (consistent with impending cell death). In addition, the RPE basal infoldings adjacent to Bruch's membrane often were disorganized and, on occasion, moderately to severely degenerated RPE cells were observed in K42E mutant mice. Hence, despite the grossly normal appearance of the mutant retina, these results suggest that defective signal transmission between photoreceptors and inner retinal neurons, as well as RPE dysfunction and compromised viability may be significant contributors to the etiology of RP59.

In a preliminary study (L. Surmacz and E. Swiezewska, unpublished results), it was found that this global K42E *Dhdds* knock-in mouse is still competent to synthesize dolichols; however, the isoprenylog isoforms in retina, liver, and brain have shorter than normal chain lengths: Dol-17 predominates (Dol-17 >> Dol-18 >> Dol-19), whereas in controls the dominant species are Dol-18 and Dol-19. In fact, the total amount of dolichol in tissues from homozygous K42E mutant mice is *greater than* (rather than less than) normal. This finding of a shift to shorter chain length dolichol species in all tested tissues, is consistent with what has been reported for human RP59 patient serum/urinary dolichol profile, where the Dol-18/Dol-19 ratio from DHDDS^{K42E/K42E} and DHDDS^{T206A/K42E} patients is *ca.* 3, while for unaffected controls the ratio is *ca.* 1, and for heterozygotes it is *ca.* 1.5 [7]. In fact, the dolichol isoform profile now is recognized as a useful companion diagnostic tool for a range of CDGs [27]. However, dolichol chain length and content analysis has not been performed on tissue biopsies of RP59 patients. The role of shortened dolichol chain length and/or increased dolichol content in RP59-associated retinal degeneration remains to be investigated.

3.2. Rod-specific *Dhdds* knockout mouse

Using Cre-lox technology, mice that express Cre recombinase under the control of the rod opsin promoter (Rho-iCre75; [55]) were mated with *Dhdds*^{flx/flx} mice, harboring *loxP* sites flanking *Dhdds* exon 3, (both on a C57BL/6J background) to generate mice that had *Dhdds* ablated selectively in rod photoreceptor cells, starting at PN day 7 [56]. This approach more closely models the degenerative effects of RP59-associated severe mutations with expected *null* DHDDS activity (*e.g.*, W64X) [6, 13, 14, 56]. At PN 4 weeks of age (allowing sufficient time for complete maturation of the retina), the structure of retinas of *Dhdds* knockout mice was comparable to that of age-matched control mice (the latter being *Dhdds*^{flx/flx} iCre⁻ mice, rather than WT), as determined by SD-OCT (Fig. 3) as well as correlative histological analysis; yet, there were subtle, but measurable, ERG deficits in the mutant retinas (predominantly in scotopic a-wave amplitudes), compared to age-matched controls.

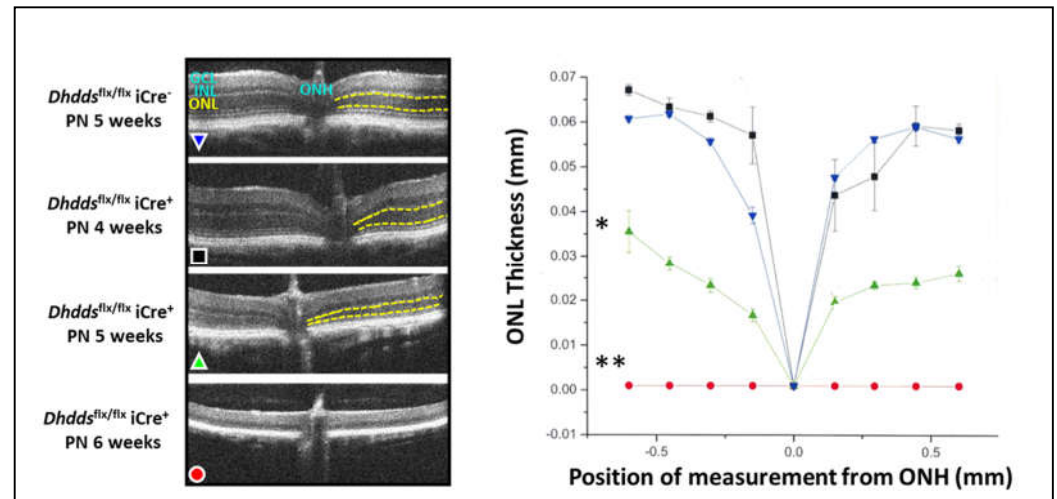

Figure 3. (Left panel) SD-OCT images of retinas from rod-specific *Dhdds* knockout ($Dhdds^{flx/flx} iCre^{+}$) mice, compared to age-matched controls ($Dhdds^{flx/flx} iCre^{-}$), between PN 4 and 6 weeks (color key included in panel). The ONL is demarcated by yellow dotted lines. (Right panel) Corresponding graph of ONL thickness measurements (in mm; N = 4 per genotype/age). Abbreviations as in legend, Fig. 1; ONH, optic nerve head. (Reproduced, with permission, from Ramachandra Rao S et al., *iScience*. 2020 Jun 26; 23(6):101198 [55].)

By PN 5 weeks of age, however, about 50% of the photoreceptors had died and dropped out, rod OS lengths were dramatically reduced, and the ERG deficits (scotopic and photopic) were comparably profound. By PN 6 weeks of age, there were few if any remnant photoreceptor cells and ERG responses were nearly extinguished. Importantly, at PN 4 weeks (*i.e.*, prior to any obvious histological defects in the retina were manifest), the total dolichol content of the neural retina was decreased by *ca.* 50% in mutant mice, compared to age-matched controls. Also at this time point, the ONL in mutant mouse retinas was devoid of *Dhdds* mRNA, as detected by *in situ* hybridization, whereas mRNA content of the INL in both mutant and control retinas was comparable (serving as an internal control), thus validating the cell type-specificity and efficiency of the *Dhdds* ablation. In addition, at PN 5 weeks, the rod-specific *Dhdds* knockout retina exhibited marked gliotic reactivity, as evidenced by dramatically elevated GFAP levels, measured by Western blot analysis as well as immunofluorescence confocal microscopy. There also were signs of a localized neuroinflammatory process and phagoptosis, as Iba-positive cells (consistent with activated microglia) were observed to invade the outer retina, some of which were seen to engulf TUNEL-positive (dying/dead) photoreceptor nuclei, and the levels of ICAM (an inflammatory cytokine) increased by >5-fold in mutant retinas, relative to age-matched controls. In addition, as observed in the $Dhdds^{K42E/K42E}$ mouse model, lectin cytochemical analysis revealed the lack of any obvious protein N-glycosylation defect in the retina of this rod-specific *Dhdds* knockout model. Also, Western blot analysis of mutant *vs.* control retinas showed no glycosylation defect either in rod opsin (the most prominent glycoprotein in the vertebrate retina [57]) or in LAMP2 (a glycoprotein biomarker for lysosomal membranes [58]).

In summary, selective ablation of *Dhdds* in rod photoreceptors results in a rapid, severe, and irreversible retinal degeneration, primarily involving the outer retina (photoreceptor layer). This would be expected to result in prevention of dolichol synthesis in rod photoreceptors and, in turn, a marked loss of dolichol content of the neural retina. Notably, this scenario is quite different from what occurs in the homozygous $Dhdds^{K42E/K42E}$ mutant retina (see above).

3.3. RPE-specific *Dhdds* knockout mouse

Using the same general strategy as employed to generate the rod-specific *Dhdds* knockout model, homozygous floxed *Dhdds* mice were mated with a Cre recombinase mouse line under the control of the VMD2 (vitelliform macular degeneration 2) promoter (both lines on a C57BL/6J background), to ablate *Dhdds* selectively in RPE cells [59]. Although the primary defect was localized to the RPE, there were concomitant morphological abnormalities evident in the neural retina as well, including a progressive retinal degeneration, cell loss, and thinning, apparent initially at about PN 1 month. By PN 3 months, pathological features were evident in the RPE and photoreceptor cells, although non-uniformly, across the retina. RPE cells were observed ectopically in the photoreceptor layer, there was patchy loss of photoreceptor cells, and the external limiting membrane (ELM) descended toward and abutted the RPE. Consistent with this marked retinal degeneration, progressively worsening scotopic and photopic ERG deficits were observed at PN 1, 2, and 3 months. Unexpectedly, however, electrophysiological defects also were observed (although substantially less severe) in heterozygous *Dhdds* mutants. [most often, recessive diseases, by definition, do not manifest in heterozygotes.] This observation suggests the possibility of a functional change in the CPT enzyme complex that occurs prior to any obvious retinal structural changes and suggests that 50% CPT activity may be insufficient to fulfill its biological function in the RPE. Also, this finding predicts that carriers of *Dhdds* mutations also may develop visual dysfunction, depending on the nature of the mutation and other factors, such as genetic background and environment.

Given the multiple essential functions that the RPE plays in supporting the physiological health of the neural retina [60], it is not surprising that a primary molecular defect such as *Dhdds* ablation in the RPE would eventually result in compromising the health of the underlying neural retina. These results suggest that RPE dysfunction likely contributes significantly to the observed *DHDDS* mutation-initiated pathology in RP59, and that the underlying disease mechanism may transcend simple disruption of glycosylation.

3.4. *Nogo-B* receptor mutants as RP59 models

Homozygous *NgBR* knockout in mice results in early embryonic (E6.5 or earlier) lethality, while heterozygotes are viable and do not exhibit a pathological phenotype [61]. Humans harboring a R290H *NgBR* mutation exhibit profound musculoskeletal and neurological pathology, as well as macular lesions and other visual system defects [61]; however, this disease is distinct from RP59. Also, fibroblasts from patients harboring the R290H *NgBR* mutation have been shown to have defective protein glycosylation [61]. To date, there have been no reports of *NgBR* mouse mutants as RP59 models.

3.5. Emerging new mouse models of RP59.

Another *DHDDS* mutation identified in RP59 patients is T206A [4, 5]. This has only been reported thus far as a compound heterozygous mutation with K42E in patients. A recent preliminary report [62] has described the generation and initial characterization of new RP59 mouse models, consisting of targeted knock-in of T206A/T206A (homozygous), T206A/+ (heterozygous), and compound heterozygous T206A/K42E *Dhdds* mutations. ONL thickness and total neural retinal thickness measurements were comparable to WT control values for all of these *Dhdds* mouse mutant lines (by SD-OCT). INL thickness in all homozygous mutants, however were markedly reduced. ERG a-wave amplitudes (scotopic and photopic) were comparable to WT values, but the ERG b-/a- wave amplitude ratios at saturating flash intensities (scotopic and photopic) were significantly lower than WT values for T206A/T206A and T206A/K42E *Dhdds* mutants (*i.e.*, a “negative b-wave” phenotype). Additionally, the photopic b-/a- wave ratio difference was greater for T206A/K42E than for T206A/T206A mutants. T206A/+ mutant amplitude ratio values were comparable to WT control values. These results are consistent with (and extend) those obtained with homozygous K42E/K42E *Dhdds* mutant mice (K42E INL measurements have not been reported) and implicate defective photoreceptor-to-bipolar cell

synaptic transmission in these RP59 mouse models. They also suggest that the K42E mutation is more strongly pathological than is the T206A mutation. To date, a knock-in R98W *Dhdds* mutant mouse RP59 model has not been reported.

3.6. Retinal degeneration in a *Drosophila Dhdds* knockdown model

Although not a vertebrate, it should be noted that a *Drosophila* model of RP59 has been generated and characterized [63]. *Drosophila* offers a tractable model system readily amenable to genetic manipulation, and it contains a genetic ortholog (*CG10778*) to the *DHDDS* gene. Targeted RNAi-mediated knockdown of this gene was embryonic lethal. However, targeted expression of *CG10778*-RNAi using the *glass multiple reporter* (GMR)-Gal4 driver (GMR-DHDDS-RNAi) in the eye disc and pupal retina at the larval stage caused an unusual retinal degeneration phenotype. Photoreceptors R2 and R5 exhibited a nearly normal rhabdomere structure (the invertebrate counterpart to the “outer segment” of vertebrate photoreceptors), yet exhibited cytopathological features in the nuclear region, whereas other photoreceptors exhibited retinal degeneration in all regions. Also, rhodopsin levels were dramatically reduced in mutant *vs.* wildtype flies, while there was massive amplification (accumulation) of endoplasmic reticulum (ER) membranes in the photoreceptors. These results indicate that the *CG10778* gene product is essential for the normal development of the *Drosophila* retina. By extension, despite the known, considerable differences in retinal architecture between flies and humans, the results suggest that DHDDS may be essential for the normal development of the vertebrate retina.

4. Discussion

The ocular phenotype of the *Dhdds* knock-in mouse models of RP59 generated to date is less robust than what has been observed in human RP59 patients. To date, ~167 patients with *DHDDS* mutations have been examined clinically. As shown in **Table 1**, considering the 38 patients where best corrected visual acuity (BCVA) was determined, a range of 20/20 to 20/400 was reported, indicating significant visual capacity remaining in all patients examined. While the degeneration is clearly more aggressive in patients, there are many common features in murine and human DHDDS-mediated disease. Both K42E/K42E and T206A/K42E affected patients and corresponding mouse knock-in models have phenotypes confined to the retina. Both show a shift to shorter chain dolichol species, an overall increase in total dolichol content, and no direct evidence for defective glycosylation. Both have retinal degeneration, but it is confined more to the inner retina in the mouse. Considering the similarities, the knock-in mice make excellent models of the human disease and should yield significant insight into the pathophysiological disease mechanism.

Table 1. DHDDS mutations and disease phenotype.

Reference	Hariri 2018	Kimchi [4]	Biswas [5]
Mutation	DHDDS (p.K42E)	DHDDS (p.K42E, p.T206A and p.R98W)	DHDDS (p.K42E and p.T206A)
N (n)	4 (4)	30, 28 with K42E (22)	4 (4)
Ancestry	NR	AJ	AJ
Family History	NR	NR	Negative FH
Medical/Ocular History	Mean age at diagnosis was 20 y/o (r, 17-22)	Major loss of vision during the third and fourth decades	Night blindness started at age 17 y/o in one patient
BCVA	Four patients: 20/20 OU; (20/30 OD, 20/40 OS); (20/40 OD, 20/50 OS); (20/60 OD, 20/100 OS)	NR	At age 22 y/o, 20/25 OU; at age 32 y/o, 20/40; at age 33 y/o, 20/50; at age 40 y/o, 20/70
Lens, Fundus, FAF	Lens, NR; Fundus, NR; FAF, reduced AF of different grades, abnormal autofluorescence in the macula, complete disc hyper-autofluorescence in two patients	Lens, NR; Fundus, atrophy and bone spicule pigmentation which increased in density and involved the macula with age; FAF, perifoveal ring of hyper autofluorescence	Lens, PSC; Fundus, ONH pallor, attenuated retinal blood vessels, pigmentary RPE changes with white spots in the periphery; FAF, NR
Visual Field	NR	NR	Progressive constriction over time to <20° diameter by age 31 y/o
ERG	NR	Scotopic ERG was non-detectable at first testing; Cone flicker ERG became non-detectable by 28 y/o	Scotopic and photopic ERG, severely reduced responses with similar reduction of a and b waves' amplitudes
OCT	NR	Loss/disruption of the ellipsoid zone, ONL, and RPE; small foveal islands of PRs which ultimately disappeared with age	NR
Others	NR	Color vision, tritanopia in two patients; EOG Arden ratio*** was reduced (r, 100-144%)	Chorioretinal biopsy, intact RPE with significant degeneration of all other retinal layers including GCL and PRs (inner and outer segments, and nuclei); Audiogram, bilateral normal hearing function

Reference	Lam [8]	Venturini [9]
Mutation	DHDDS (p.K42E)	DHDDS (p.K42E)
N (n)	3 (3)	6** (5)
Ancestry	AJ	Three of Jewish ancestry, two of mixed ethnicities
Family History	NR	Positive FH
Medical/Ocular History	Night blindness and peripheral vision defects by 15 y/o in two siblings	Night blindness started at 27.8 y/o (r, 21–32)
BCVA	At diagnosis, from 20/20 to 20/25; in mid-thirties, from 20/40 to 20/400; one patient was LP OU by 30 y/o	Five patients: 20/20 OU; 20/25 OU; 20/30 OU; (20/50 OD, 20/30 OS); (20/100 OD, 20/30 OS)
Lens, Fundus, FAF	Lens, NR; Fundus, pigmentary retinal degeneration; FAF, NR	Lens, PSC in all (one case was pseudophakic OU); Fundus, peripheral bone spicule pigmentation in all, granular macula in 2 patients; FAF, NR
Visual Field (VF)	Constricted to < 10° at age 36 y/o in two siblings	VF loss onset at a mean age of 28.6 y/o; in fourth decade, most VF areas were below 50% of normal
ERG	Non-detectable in two siblings	Mean amplitude for Scotopic ERG was 21.9 mv (r, 2.6–47) and 19.6 mv (r, 1.4–44.1) for OD and OS respectively; for photopic ERG was 2.1 mv (r, 0.21–5.9) and 2.01 mv (r, 0.25–5.64) for OD and OS respectively
OCT	NR	NR
Others	Plasma transferrin isoelectric focusing gel, all patterns were normal; protein glycosylation was normal	Dark adaptation, threshold in two patients was 0.5 and 1.5 log units above normal

Reference	Zuchner [2]	Zelinger [3]
Mutation	DHDDS (p.K42E)	DHDDS (p.K42E)
N (n)	3 (3)	21 (18, one family with longitudinal data)
Ancestry	AJ	AJ
Family History	NR	NR
Medical/Ocular History	Lytic bone disease in two siblings; retinitis pigmentosa diagnosis in teenage years	NR
BCVA	NR	Ranked from LP to 20/20 (only four eyes with 20/20); 20/200 or worse in two siblings from the family with longitudinal data by age 30-31 y/o
Lens, Fundus, FAF	Lens, NR; Fundus, pigmentary retinal degeneration; FAF, NR	Lens, NR; Fundus, waxy ONH; attenuated retinal blood vessels; bone spicule-like pigmentation; FAF, preserved RPE islands corresponding to regions of preserved PRs
Visual Field (VF)	NR	Reduced peripheral function; small central islands of vision remaining later in life
ERG	Impaired rod and cone responses	Non-detectable in most patients; borderline rod ERG amplitude in one father's recording from the family with longitudinal data
OCT	NR	Preserved PRs' layer in the fovea which declined in thickness away from the fovea; occasional CME; in the family with longitudinal data, PRs were not detectable around the fovea in two siblings, while one sibling had a locus of PRs nasal to the ONH
Others	Neurologic examination, bone X-ray survey and density scan, brain MRI, echocardiogram, lipid profile, thyroid function studies, serum IGF-binding protein 1 and 2, serum clotting factors, and antithrombin III were normal	Dark Adaptation, progressively diminished until only cone-mediated function was detectable; DHDDS staining, prominent in the basal aspect of RPE cells, IS of the cones, ellipsoid and myoid regions of the rods, weak signal in other retinal layers

§Abbreviations: AJ, Ashkenazi Jewish ethnicity; EOG, electrooculogram; ERG, electroretinogram; FAF, fundus autofluorescence; FH, family history; LP, light perception; NR, not reported; OD, right eye; OS, left eye; OU, both eyes; y/o, years old. All other abbreviations as defined in the text.

As the T206A mutation is only found heterozygously with the K42E mutation in patients, the phenotype contributed by the T206A allele could not be determined. The characterization of the homozygous T206A animal model shows that the phenotype is the same as observed in the homozygous K42E mouse, but is slower to degenerate and not as robust. This finding suggests that the patients that are heterozygous for each allele may have a greater window of intervention and may be more easily treated.

In the knock-in mice, the retinal degeneration that is observed is mostly confined to the inner retina. Electrophysiological (ERG) deficits (notably, a “negative b-wave”, *i.e.*, essentially normal a-wave amplitude, but reduced b-wave amplitude) are evident, as is marked gliotic reactivity. Also, there is no evidence that these mutations prevent the formation of dolichol, *per se*, and there is no evidence to suggest that these mutations result in defective protein glycosylation. The two cell type-targeted *Dhdds* knockout mouse models (RPE specific and rod photoreceptor specific) generated to date represent a “worst case scenario” of what severe variants of DHDDS-associated disease might look like (albeit that global *DHDDS* knockout would be lethal) [6, 56, 59]. Yet, there was no evidence of compromised protein glycosylation in those models, either [52, 56]. Taken together, these findings bring into question the validity of categorizing RP59 as a CDG.

Other than its role in protein glycosylation and GPI anchor synthesis, there are no established alternative biological functions of dolichol. Furthermore, other than the pathway that utilizes DHDDS (the CPT enzyme complex), there is no alternative biochemical pathway catalyzing the *cis*-condensation of isopentenyl pyrophosphate and farnesyl pyrophosphate, to ultimately synthesize dolichol. Since the K42E mutation doesn't prevent dolichol synthesis, but rather skews the overall population of dolichol isoforms to shorter than normal chain lengths, there is no *a priori* reason to presume this would perturb protein glycosylation. In yeast, it has been shown that dolichol chain length is dependent on energy and carbon source supply [64]. However, there are no published studies using mammalian cells, tissues, or organisms that provide a direct link between dolichol chain length and protein glycosylation efficiency, or that demonstrate an optimal chain length for supporting protein glycosylation. In fact, the lack of a frank glycosylation defect in the K42E mouse model, with altered dolichol chain length profile, strongly suggests that shorter dolichols are sufficient for normal oligosaccharide synthesis. In the case of the rod-specific *Dhdds* knockout, it is conceivable that there was a persistent remnant pool of dolichol species that was sufficient to support protein glycosylation prior to the onset of retinal degeneration. Recall that the opsin promoter (driving Cre recombinase) in that model would not have been active until PN day 7 in the rods, and the lectin binding and correlative Western blot analyses were performed about three weeks later.

It remains unclear why RP59 is "non-syndromic", given the ubiquitous requirement for dolichol throughout the body. We, and another group [35], have speculated (without the encumbrance of data) that there may be one or more retina-specific binding partners that interact with DHDDS (other than NgBR) and whose interactions might be perturbed by *DHDDS* mutations. The recent report of a microdeletion that specifically removed codon 42 leading to brain neurologic disease, but not retinal disease, emphasizes the importance of the protein structure in the net effect of a *DHDDS* mutation. *DHDDS* mutations that cause seizures and other neurological brain deficits [32-41] have been reported as dominant gain-of-effect mutations. We hypothesize that these mutations are also due to true gain-of-function, involving unidentified brain protein(s) that abnormally interact with the mutant DHDDS protein. In a similar manner, the retina-specific *DHDDS* mutations are proposed to be due to a less common recessive gain-of-function that requires either no normal allele to compete or greater levels of expression of the mutant that are provided through two mutant alleles. The mutations leading to early mortality that have more global effects on systemic function may be due to actual effects on glycosylation. The validation of this hypothesis awaits determination of the underlying mechanism of the observed electrophysiological and other cellular hallmarks of the disease, which we expect will be provided through continued analysis of the current and emerging animal models of RP59.

There remains the possibility that there are different isoforms of the DHDDS gene/protein, which could be cell type- or tissue-specific. According to the UNIPROT database (<https://www.uniprot.org/uniprotkb?query=DHDDS>) and the UCSC genome browser (<https://genome.ucsc.edu/>), there may be four alternatively transcribed *DHDDS* isoforms. However, their differential expression or functions have yet to be demonstrated or defined in any tissue or organism.

One must consider the potential limitations of the currently available data and the utility of the genetically modified RP59 mouse models extant. First, these animal models have been generated only relatively recently and have yet to be fully characterized. However, the existence of multiple preliminary reports (*e.g.*, conference abstracts) suggest that there will be a considerable amount of new information forthcoming in the near future. Second, while to date, none of these RP59 mouse models have exhibited overt protein glycosylation defects, one cannot rule out possible selective glycosylation defects on specific proteins (for example, see [65]). Third, as indicated above, the mouse retina has distinct anatomical differences from the human retina (*e.g.*, lack of a macula or fovea), which may influence gene expression and gene network interactions. Some of those issues may be further evaluated by using a spatial transcriptomics approach [66, 67]. Fourth, all

knock-out models based upon the use of allegedly cell type-specific Cre recombinase-expressing mouse lines are only as valid as the rigor by which the lack of “leakiness” of Cre expression has been demonstrated [68, 69]. Fifth, such knock-out models are not strictly analogous to the human disease, since there are no live RP59 patients harboring *DHDDS* mutations. As mentioned above, they represent a “worst-case scenario” that illustrates the essential nature of functional *DHDDS*. Finally, to date, none of the mouse models have shed light on the reason why RP59 is non-syndromic. Despite these limitations, and with the realization this area of research is still in its infancy, these vertebrate animal models of RP59 have provided some foundational insights into the disease. Also, they offer novel models for testing new therapeutic interventions to reduce the severity, delay the onset of, or even prevent RP59.

Supplementary Materials: Figure S1: title; Table S1: title; Video S1: title.

Author Contributions: Conceptualization, S.J.F. and S.J.P.; writing—original draft preparation, S.J.F.; writing—review and editing, S.J.F., S.J.P., M.N.N., M.T.K. and S.R.R.; visualization, S.J.F., S.R.R. and S.J.P.; funding acquisition, S.J.F. and S.J.P. All authors have read and agreed to the published version of the manuscript.

Funding: This research described herein by the authors was supported by U.S. Department of Health and Human Services (National Institutes of Health (NIH)/National Eye Institute (NEI)) grant R01 EY029341 to S.J.P. and S.J.F., and NIH/NEI core grant P30 EY003039 to S.J.P.; a Fight for Sight Summer Student Fellowship to S.R.R.; a Career-Starter Research Grant from the Knights Templar Eye Foundation to S.R.R.; NIH/NEI F31 EY032764 fellowship (M.N.N.); as well as support from the UAB Vision Science Research Center (S.J.P., M.N.N., M.T.K.), and facilities and resources provided by the VA Western NY Healthcare System (S.J.F., S.R.R.). S.J.F. is the recipient of a BLR&D Research Career Scientist Award (I K6 BX005787) from the Department of Veterans Affairs. The opinions expressed herein are not those of the Department of Veterans Affairs nor of any other U.S. Government agency.

Acknowledgments: We gratefully acknowledge our colleagues, former trainees and technicians who contributed to the previously published work and unpublished (forthcoming) work emanating from our labs that are relevant to the subject addressed in this review article.

Conflicts of Interest: The authors declare no conflict of interest.

Abbreviations: **AJ**, Ashkenazi Jewish; **BCVA**, best corrected visual acuity; **CDG**, congenital disorder(s) of glycosylation; **CME**, cystoid macular edema; **CPT**, *cis*-prenyltransferase; **DHDDS**, dehydrolipichyl diphosphate synthase; **D-18**, dolichol-18 containing 18 isoprene units; **D19**, dolichol-19 containing 19 isoprene units; **EOG**, electrooculography (or electrooculogram); **ERG**, electroretinography (or electroretinogram); **FAF**, fundus autofluorescence; **GCL**, ganglion cell layer; **IUGR**, intrauterine growth restriction; **LP**, light perception; **mv**, microvolt; **N**, total number of patients with *DHDDS* mutations in the study; **n**, number of patients with available clinical data; **NgBR**, Nogo-B receptor; **NR**, not reported; **OD**, right eye; **OS**, left eye; **OU**, both eyes; **ONH**, optic nerve head; **ONL**, outer nuclear layer; **PN**, postnatal; **PRs**, photoreceptors; **PSC**, posterior subcapsular cataract; **r**, range; **RP**, retinitis pigmentosa; **RPE**, retinal pigment epithelium; **SD-OCT**, spectral domain optical coherence tomography; **SNHL**, sensory neural hearing loss; **WT**, wildtype; **y/o**, years old

References

- Hartong, D. T., E. L. Berson, and T. P. Dryja. "Retinitis Pigmentosa." *Lancet* 368, no. 9549 (2006): 1795-809.
- Zuchner, S., J. Dallman, R. Wen, G. Beecham, A. Naj, A. Farooq, M. A. Kohli, P. L. Whitehead, W. Hulme, I. Konidari, Y. J. Edwards, G. Cai, I. Peter, D. Seo, J. D. Buxbaum, J. L. Haines, S. Blanton, J. Young, E. Alfonso, J. M. Vance, B. L. Lam, and M. A. Pericak-Vance. "Whole-Exome Sequencing Links a Variant in Dhdds to Retinitis Pigmentosa." *Am J Hum Genet* 88, no. 2 (2011): 201-6.
- Zelinger, L., E. Banin, A. Obolensky, L. Mizrahi-Meissonnier, A. Beryozkin, D. Bandah-Rozenfeld, S. Frenkel, T. Ben-Yosef, S. Merin, S. B. Schwartz, A. V. Cideciyan, S. G. Jacobson, and D. Sharon. "A Missense Mutation in Dhdds, Encoding Dehydrodolichyl Diphosphate Synthase, Is Associated with Autosomal-Recessive Retinitis Pigmentosa in Ashkenazi Jews." *Am J Hum Genet* 88, no. 2 (2011): 207-15.
- Kimchi, A., S. Khateb, R. Wen, Z. Guan, A. Obolensky, A. Beryozkin, S. Kurtzman, A. Blumenfeld, E. Pras, S. G. Jacobson, T. Ben-Yosef, H. Newman, D. Sharon, and E. Banin. "Nonsyndromic Retinitis Pigmentosa in the Ashkenazi Jewish Population: Genetic and Clinical Aspects." *Ophthalmology* 125, no. 5 (2018): 725-34.
- Biswas, P., J. L. Duncan, B. Maranhao, I. Kozak, K. Branham, L. Gabriel, J. H. Lin, G. Barteselli, M. Navani, J. Suk, M. Parke, C. Schlechter, R. G. Weleber, J. R. Heckenlively, G. Dagnelie, P. Lee, S. A. Riazuddin, and R. Ayyagari. "Genetic Analysis of 10 Pedigrees with Inherited Retinal Degeneration by Exome Sequencing and Phenotype-Genotype Association." *Physiol Genomics* 49, no. 4 (2017): 216-29.
- Sabry, S., S. Vuillaumier-Barrot, E. Mintet, M. Fasseu, V. Valayannopoulos, D. Heron, N. Dorison, C. Mignot, N. Seta, I. Chantret, T. Dupre, and S. E. Moore. "A Case of Fatal Type I Congenital Disorders of Glycosylation (Cdgl I) Associated with Low Dehydrodolichol Diphosphate Synthase (Dhdds) Activity." *Orphanet J Rare Dis* 11, no. 1 (2016): 84.
- Wen, R., B. L. Lam, and Z. Guan. "Aberrant Dolichol Chain Lengths as Biomarkers for Retinitis Pigmentosa Caused by Impaired Dolichol Biosynthesis." *J Lipid Res* 54, no. 12 (2013): 3516-22.
- Lam, B. L., S. L. Zuchner, J. Dallman, R. Wen, E. C. Alfonso, J. M. Vance, and M. A. Pericak-Vance. "Mutation K42e in Dehydrodolichol Diphosphate Synthase (Dhdds) Causes Recessive Retinitis Pigmentosa." *Adv Exp Med Biol* 801 (2014): 165-70.
- Venturini, G., H. Koskineemi-Kuendig, S. Harper, E. L. Berson, and C. Rivolta. "Two Specific Mutations Are Prevalent Causes of Recessive Retinitis Pigmentosa in North American Patients of Jewish Ancestry." *Genet Med* 17, no. 4 (2015): 285-90.
- Hariri, A. H., W. Gui, G. A. Datoo O'Keefe, M. S. Ip, S. R. Sadda, and M. B. Gorin. "Ultra-Widefield Fundus Autofluorescence Imaging of Patients with Retinitis Pigmentosa: A Standardized Grading System in Different Genotypes." *Ophthalmol Retina* 2, no. 7 (2018): 735-45.
- Brasher, M. I., L. Surmacz, B. Leong, J. Pitcher, E. Swiezewska, E. Pichersky, and T. A. Akhtar. "A Two-Component Enzyme Complex Is Required for Dolichol Biosynthesis in Tomato." *Plant J* 82, no. 6 (2015): 903-14.
- Sato, M., K. Sato, S. Nishikawa, A. Hirata, J. Kato, and A. Nakano. "The Yeast Rer2 Gene, Identified by Endoplasmic Reticulum Protein Localization Mutations, Encodes Cis-Prenyltransferase, a Key Enzyme in Dolichol Synthesis." *Mol Cell Biol* 19, no. 1 (1999): 471-83.
- Bar-El, M. L., P. Vankova, A. Yeheskel, L. Simhaev, H. Engel, P. Man, Y. Haitin, and M. Giladi. "Structural Basis of Heterotetrameric Assembly and Disease Mutations in the Human Cis-Prenyltransferase Complex." *Nat Commun* 11, no. 1 (2020): 5273.
- Edani, B. H., K. A. Grabinska, R. Zhang, E. J. Park, B. Siciliano, L. Surmacz, Y. Ha, and W. C. Sessa. "Structural Elucidation of the Cis-Prenyltransferase Ngbr/Dhdds Complex Reveals Insights in Regulation of Protein Glycosylation." *Proc Natl Acad Sci U S A* 117, no. 34 (2020): 20794-802.
- Orlean, P. "Enzymes That Recognize Dolichols Participate in Three Glycosylation Pathways and Are Required for Protein Secretion." *Biochem Cell Biol* 70, no. 6 (1992): 438-47.
- Doucey, M. A., D. Hess, R. Cacan, and J. Hofsteenge. "Protein C-Mannosylation Is Enzyme-Catalysed and Uses Dolichyl-Phosphate-Mannose as a Precursor." *Mol Biol Cell* 9, no. 2 (1998): 291-300.
- Takeda, J., and T. Kinoshita. "Gpi-Anchor Biosynthesis." *Trends Biochem Sci* 20, no. 9 (1995): 367-71.
- Kornfeld, R., and S. Kornfeld. "Assembly of Asparagine-Linked Oligosaccharides." *Annu Rev Biochem* 54 (1985): 631-64.
- Walti, M. "Regulation of Dolichol-Linked Glycosylation." *Glycoconj J* 30, no. 1 (2013): 51-6.
- Kean, E. L. "Studies on the Activation by Dolichol-P-Mannose of the Biosynthesis of Glcnac-P-P-Dolichol and the Topography of the Glcnac-Transferases Concerned with the Synthesis of Glcnac-P-P-Dolichol and (Glcna)2-P-P-Dolichol: A Review." *Biochem Cell Biol* 70, no. 6 (1992): 413-21.
- Kean, E. L. "The Dolichol Pathway in the Retina and Its Involvement in the Glycosylation of Rhodopsin." *Biochim Biophys Acta* 1473, no. 2-3 (1999): 272-85.
- Plantner, J. J., and E. L. Kean. "The Dolichol Pathway in the Retina: Oligosaccharide-Lipid Biosynthesis." *Exp Eye Res* 46, no. 5 (1988): 785-800.
- Fliesler, S. J., L. M. Rapp, and J. G. Hollyfield. "Photoreceptor-Specific Degeneration Caused by Tunicamycin." *Nature* 311, no. 5986 (1984): 575-7.
- Anderson, D. H., D. S. Williams, J. Neitz, R. N. Fariss, and S. J. Fliesler. "Tunicamycin-Induced Degeneration in Cone Photoreceptors." *Vis Neurosci* 1, no. 2 (1988): 153-8.
- Fliesler, S. J., M. E. Rayborn, and J. G. Hollyfield. "Membrane Morphogenesis in Retinal Rod Outer Segments: Inhibition by Tunicamycin." *J Cell Biol* 100, no. 2 (1985): 574-87.

26. Fliesler, S. J., and S. F. Basinger. "Tunicamycin Blocks the Incorporation of Opsin into Retinal Rod Outer Segment Membranes." *Proc Natl Acad Sci U S A* 82, no. 4 (1985): 1116-20.
27. Zdravilova, L., L. Kuchar, N. Ondruskova, T. Honzik, and H. Hansikova. "A New Role for Dolichol Isoform Profile in the Diagnostics of Cdg Disorders." *Clin Chim Acta* 507 (2020): 88-93.
28. Cantagrel, V., and D. J. Lefeber. "From Glycosylation Disorders to Dolichol Biosynthesis Defects: A New Class of Metabolic Diseases." *J Inherit Metab Dis* 34, no. 4 (2011): 859-67.
29. Scott, K., T. Gadomski, T. Kozicz, and E. Morava. "Congenital Disorders of Glycosylation: New Defects and Still Counting." *J Inherit Metab Dis* 37, no. 4 (2014): 609-17.
30. Cylwik, B., M. Naklicki, L. Chrostek, and E. Gruszewska. "Congenital Disorders of Glycosylation. Part I. Defects of Protein N-Glycosylation." *Acta Biochim Pol* 60, no. 2 (2013): 151-61.
31. Sparks, S. E., and D. M. Krasnewich. "Congenital Disorders of N-Linked Glycosylation and Multiple Pathway Overview." In *Genereviews(R)*, edited by M. P. Adam, H. H. Ardinger, R. A. Pagon, S. E. Wallace, L. J. H. Bean, K. W. Gripp, G. M. Mirzaa and A. Amemiya. Seattle (WA), 1993.
32. Jiao, X., Y. Xue, S. Yang, P. Gong, Y. Niu, Q. Wang, H. Yang, H. Xiong, Y. Zhang, and Z. Yang. "Phenotype of Heterozygous Variants of Dehydrodolichol Diphosphate Synthase." *Dev Med Child Neurol* 64, no. 1 (2022): 125-34.
33. Kim, S., M. J. Kim, H. Son, S. Hwang, M. K. Kang, K. Chu, S. K. Lee, and J. Moon. "Adult-Onset Rapidly Worsening Progressive Myoclonic Epilepsy Caused by a Novel Variant in Dhdds." *Ann Clin Transl Neurol* 8, no. 12 (2021): 2319-26.
34. Canafoglia, L., S. Franceschetti, A. Gambardella, P. Striano, A. T. Giallardo, P. Tinuper, C. Di Bonaventura, R. Michelucci, E. Ferlazzo, T. Granata, A. Magaouda, L. Licchetta, A. Filla, A. La Neve, P. Riguzzi, T. A. Cantisani, M. Fanella, B. Castellotti, C. Gellera, M. Bahlo, F. Zara, C. Courage, A. E. Lehesjoki, K. L. Oliver, and S. F. Berkovic. "Progressive Myoclonus Epilepsies: Diagnostic Yield with Next-Generation Sequencing in Previously Unsolved Cases." *Neurol Genet* 7, no. 6 (2021): e641.
35. Galosi, S., B. H. Edani, S. Martinelli, H. Hansikova, E. A. Eklund, C. Caputi, L. Masuelli, N. Corsten-Janssen, M. Srou, R. Oegema, D. G. M. Bosch, C. A. Ellis, L. Amlie-Wolf, A. Accogli, I. Atallah, L. Averdunk, K. W. Baranano, R. Bei, I. Bagnasco, A. Brusco, S. Demarest, A. S. Alaix, C. Di Bonaventura, F. Distelmaier, F. Elmslie, Z. Gan-Or, J. M. Good, K. Gripp, E. J. Kamsteeg, E. Macnamara, C. Marcelis, N. Mercier, J. Peeden, S. Pizzi, L. Pannone, M. Shinawi, C. Toro, N. E. Verbeek, S. Venkateswaran, P. G. Wheeler, L. Zdravilova, R. Zhang, G. Zorzi, R. Guerrini, W. C. Sessa, D. Lefeber, M. Tartaglia, F. F. Hamdan, K. A. Grabinska, and V. Leuzzi. "De Novo Dhdds Variants Cause a Neurodevelopmental and Neurodegenerative Disorder with Myoclonus." *Brain* (2021).
36. Wood, K., T. Montgomery, and A. M. Devlin. "Dhdds Related Epilepsy--Report of Familial Cases and Review of the Literature." *Seizure* 91 (2021): 189-91.
37. Togashi, N., A. Fujita, M. Shibuya, S. Uneoka, T. Miyabayashi, R. Sato, Y. Okubo, W. Endo, T. Inui, K. Jin, N. Matsumoto, and K. Haginoya. "Fifteen-Year Follow-up of a Patient with a Dhdds Variant with Non-Progressive Early Onset Myoclonic Tremor and Rare Generalized Epilepsy." *Brain Dev* 42, no. 9 (2020): 696-99.
38. Piccolo, G., E. Amadori, M. S. Vari, F. Marchese, A. Riva, V. Ghirotto, M. Iacomino, V. Salpietro, F. Zara, and P. Striano. "Complex Neurological Phenotype Associated with a De Novo Dhdds Mutation in a Boy with Intellectual Disability, Refractory Epilepsy, and Movement Disorder." *J Pediatr Genet* 10, no. 3 (2021): 236-38.
39. Kim, J., I. Kim, and S. B. Koh. "A Novel Variant of Dehydrodolichol Diphosphate Synthase (Dhdds) Mutation with Adult-Onset Progressive Myoclonus Ataxia." *Parkinsonism Relat Disord* 87 (2021): 135-36.
40. Courage, C., K. L. Oliver, E. J. Park, J. M. Cameron, K. A. Grabinska, M. Muona, L. Canafoglia, A. Gambardella, E. Said, Z. Afawi, B. Baykan, C. Brandt, C. di Bonaventura, H. B. Chew, C. Criscuolo, L. M. Dibbens, B. Castellotti, P. Riguzzi, A. Labate, A. Filla, A. T. Giallardo, G. Berecki, C. B. Jackson, T. Joensuu, J. A. Damiano, S. Kivity, A. Korczyn, A. Palotie, P. Striano, D. Uccellini, L. Giuliano, E. Andermann, I. E. Scheffer, R. Michelucci, M. Bahlo, S. Franceschetti, W. C. Sessa, S. F. Berkovic, and A. E. Lehesjoki. "Progressive Myoclonus Epilepsies-Residual Unsolved Cases Have Marked Genetic Heterogeneity Including Dolichol-Dependent Protein Glycosylation Pathway Genes." *Am J Hum Genet* 108, no. 4 (2021): 722-38.
41. Hamdan, F. F., C. T. Myers, P. Cossette, P. Lemay, D. Spiegelman, A. D. Laporte, C. Nassif, O. Diallo, J. Monlong, M. Cadieux-Dion, S. Dobrzaniecka, C. Meloche, K. Retterer, M. T. Cho, J. A. Rosenfeld, W. Bi, C. Massicotte, M. Miguët, L. Brunga, B. M. Regan, K. Mo, C. Tam, A. Schneider, G. Hollingsworth, Study Deciphering Developmental Disorders, D. R. FitzPatrick, A. Donaldson, N. Canham, E. Blair, B. Kerr, A. E. Fry, R. H. Thomas, J. Shelagh, J. A. Hurst, H. Brittain, M. Blyth, R. R. Lebel, E. H. Gerkes, L. Davis-Kepken, Q. Stein, W. K. Chung, S. J. Dorison, P. J. Benke, E. Fassi, N. Corsten-Janssen, E. J. Kamsteeg, F. T. Mau-Them, A. L. Bruel, A. Verloes, K. Ounap, M. H. Wojcik, D. V. F. Albert, S. Venkateswaran, T. Ware, D. Jones, Y. C. Liu, S. S. Mohammad, P. Bizargity, C. A. Bacino, V. Leuzzi, S. Martinelli, B. Dallapiccola, M. Tartaglia, L. Blumkin, K. J. Wierenga, G. Purcarin, J. J. O'Byrne, S. Stockler, A. Lehman, B. Keren, M. C. Nougues, C. Mignot, S. Auvin, C. Nava, S. M. Hiatt, M. Bebin, Y. Shao, F. Scaglia, S. R. Lalani, R. E. Frye, I. T. Jarjour, S. Jacques, R. M. Boucher, E. Riou, M. Srou, L. Carmant, A. Lortie, P. Major, P. Diadori, F. Dubeau, G. D'Anjou, G. Bourque, S. F. Berkovic, L. G. Sadleir, P. M. Campeau, Z. Kibar, R. G. Lafreniere, S. L. Girard, S. Mercimek-Mahmutoglu, C. Boelman, G. A. Rouleau, I. E. Scheffer, H. C. Mefford, D. M. Andrade, E. Rossignol, B. A. Minassian, and J. L. Michaud. "High Rate of Recurrent De Novo Mutations in Developmental and Epileptic Encephalopathies." *Am J Hum Genet* 101, no. 5 (2017): 664-85.
42. Verbakel, S. K., R. A. C. van Huet, C. J. F. Boon, A. I. den Hollander, R. W. J. Collin, C. C. W. Klaver, C. B. Hoyng, R. Roepman, and B. J. Klevering. "Non-Syndromic Retinitis Pigmentosa." *Prog Retin Eye Res* 66 (2018): 157-86.
43. Noel, N. C. L., I. M. MacDonald, and W. T. Allison. "Zebrafish Models of Photoreceptor Dysfunction and Degeneration." *Biomolecules* 11, no. 1 (2021).

44. Angueyra, J. M., and K. S. Kindt. "Leveraging Zebrafish to Study Retinal Degenerations." *Front Cell Dev Biol* 6 (2018): 110.
45. Wen, R., J. E. Dallman, Y. Li, S. L. Zuchner, J. M. Vance, M. A. Pericak-Vance, and B. L. Lam. "Knock-Down Dhdds Expression Induces Photoreceptor Degeneration in Zebrafish." *Adv Exp Med Biol* 801 (2014): 543-50.
46. Johnson, L. V., G. S. Hageman, and J. C. Blanks. "Interphotoreceptor Matrix Domains Ensheath Vertebrate Cone Photoreceptor Cells." *Invest Ophthalmol Vis Sci* 27, no. 2 (1986): 129-35.
47. Johnson, L. V., and G. S. Hageman. "Structural and Compositional Analyses of Isolated Cone Matrix Sheaths." *Invest Ophthalmol Vis Sci* 32, no. 7 (1991): 1951-7.
48. Collin, G. B., N. Gogna, B. Chang, N. Damkham, J. Pinkney, L. F. Hyde, L. Stone, J. K. Naggert, P. M. Nishina, and M. P. Krebs. "Mouse Models of Inherited Retinal Degeneration with Photoreceptor Cell Loss." *Cells* 9, no. 4 (2020).
49. Budzynski, E., Y. Lee, K. Sakamoto, J. K. Naggert, and P. M. Nishina. "From Vivarium to Bedside: Lessons Learned from Animal Models." *Ophthalmic Genet* 27, no. 4 (2006): 123-37.
50. Altschul, S. F., T. L. Madden, A. A. Schaffer, J. Zhang, Z. Zhang, W. Miller, and D. J. Lipman. "Gapped Blast and Psi-Blast: A New Generation of Protein Database Search Programs." *Nucleic Acids Res* 25, no. 17 (1997): 3389-402.
51. Altschul, S. F., J. C. Wootton, E. M. Gertz, R. Agarwala, A. Morgulis, A. A. Schaffer, and Y. K. Yu. "Protein Database Searches Using Compositionally Adjusted Substitution Matrices." *FEBS J* 272, no. 20 (2005): 5101-9.
52. Ramachandra Rao, S., S. J. Fliesler, P. Kotla, M. N. Nguyen, and S. J. Pittler. "Lack of Overt Retinal Degeneration in a K42e Dhdds Knock-in Mouse Model of Rp59." *Cells* 9, no. 4 (2020).
53. Chakraborty, D., I. Ignatova, M. N. Nguyen, P. I. Cobb, S. Ramachandra Rao, U. Bocchero, S. J. Fliesler, J. Pahlberg, and S. J. Pittler. "A K42e Knockin Mouse Model of Rp59 Exhibits a Negative Erg and Defective Postsynaptic Signal Transmission." *IOVS* 62, no. 8 (ARVO issue) (2021).
54. Pittler, S. J., S. Ramachandra Rao, S. J. Fliesler, S. J. Messinger, and D. M. Sherry. "Ultrastructural Changes in the Rpe and Outer Retina in a Mouse Knock-in Model of Rp59." *IOVS* 63, no. 8 (ARVO issue) (2022).
55. Li, S., D. Chen, Y. Sauve, J. McCandless, Y. J. Chen, and C. K. Chen. "Rhodopsin-Icre Transgenic Mouse Line for Cre-Mediated Rod-Specific Gene Targeting." *Genesis* 41, no. 2 (2005): 73-80.
56. Ramachandra Rao, S., L. A. Skelton, F. Wu, A. Onysk, G. Spolnik, W. Danikiewicz, M. C. Butler, D. A. Stacks, L. Surmacz, X. Mu, E. Swiezewska, S. J. Pittler, and S. J. Fliesler. "Retinal Degeneration Caused by Rod-Specific Dhdds Ablation Occurs without Concomitant Inhibition of Protein N-Glycosylation." *iScience* 23, no. 6 (2020): 101198.
57. Murray, A. R., S. J. Fliesler, and M. R. Al-Ubaidi. "Rhodopsin: The Functional Significance of Asn-Linked Glycosylation and Other Post-Translational Modifications." *Ophthalmic Genet* 30, no. 3 (2009): 109-20.
58. Winchester, B. G. "Lysosomal Membrane Proteins." *Eur J Paediatr Neurol* 5 Suppl A (2001): 11-9.
59. DeRamus, M. L., S. J. Davis, S. R. Rao, C. Nyankerh, D. Stacks, T. W. Kraft, S. J. Fliesler, and S. J. Pittler. "Selective Ablation of Dehydrodolichyl Diphosphate Synthase in Murine Retinal Pigment Epithelium (Rpe) Causes Rpe Atrophy and Retinal Degeneration." *Cells* 9, no. 3 (2020).
60. Strauss, O. "The Retinal Pigment Epithelium in Visual Function." *Physiol Rev* 85, no. 3 (2005): 845-81.
61. Park, E. J., K. A. Grabinska, Z. Guan, V. Stranecky, H. Hartmannova, K. Hodanova, V. Baresova, J. Sovova, L. Jozsef, N. Ondruskova, H. Hansikova, T. Honzik, J. Zeman, H. Hulkova, R. Wen, S. Kmoch, and W. C. Sessa. "Mutation of Nogo-B Receptor, a Subunit of Cis-Prenyltransferase, Causes a Congenital Disorder of Glycosylation." *Cell Metab* 20, no. 3 (2014): 448-57.
62. Nguyen, M. N., D. Chakraborty, P. I. Cobb, S. J. Fliesler, and S. J. Pittler. "Generation and Characterization of Novel Dhdds Knock-in Mutation Mouse Models of Rp59." *IOVS* 62, no. 8 (ARVO issue) (2021).
63. Brandwine, T., R. Ifrah, T. Bialistoky, R. Zaguri, E. Rhodes-Mordov, L. Mizrahi-Meissonnier, D. Sharon, V. L. Katanaev, O. Gerlitz, and B. Minke. "Knockdown of Dehydrodolichyl Diphosphate Synthase in the Drosophila Retina Leads to a Unique Pattern of Retinal Degeneration." *Front Mol Neurosci* 14 (2021): 693967.
64. Skoneczny, M., B. Kludkiewicz, E. Swiezewska, and A. Szkopinska. "Activity of Pichia Pastoris Alternative Cis-Prenyltransferase Is Correlated with Proliferation of Peroxisomes." *Cell Biol Int* 30, no. 2 (2006): 122-6.
65. Medina-Cano, D., E. Ucuncu, L. S. Nguyen, M. Nicouveau, J. Lipecka, J. C. Bizot, C. Thiel, F. Foulquier, N. Lefort, C. Faivre-Sarrailh, L. Colleaux, I. C. Guerrero, and V. Cantagrel. "High N-Glycan Multiplicity Is Critical for Neuronal Adhesion and Sensitizes the Developing Cerebellum to N-Glycosylation Defect." *Elife* 7 (2018).
66. Moffitt, J. R., E. Lundberg, and H. Heyn. "The Emerging Landscape of Spatial Profiling Technologies." *Nat Rev Genet* (2022).
67. Williams, C. G., H. J. Lee, T. Asatsuma, R. Vento-Tormo, and A. Haque. "An Introduction to Spatial Transcriptomics for Biomedical Research." *Genome Med* 14, no. 1 (2022): 68.
68. Madisen, L., T. A. Zwingman, S. M. Sunken, S. W. Oh, H. A. Zariwala, H. Gu, L. L. Ng, R. D. Palmiter, M. J. Hawrylycz, A. R. Jones, E. S. Lein, and H. Zeng. "A Robust and High-Throughput Cre Reporting and Characterization System for the Whole Mouse Brain." *Nat Neurosci* 13, no. 1 (2010): 133-40.
69. Luo, L., M. C. Ambroziewicz, F. Benseler, C. Chen, E. Dumontier, S. Falkner, E. Furlanis, A. M. Gomez, N. Hoshina, W. H. Huang, M. A. Hutchison, Y. Itoh-Maruo, L. A. Lavery, W. Li, T. Maruo, J. Motohashi, E. L. Pai, K. A. Pelkey, A. Pereira, T. Philips, J. L. Sinclair, J. A. Stogsdill, L. Traunmuller, J. Wang, J. Wortel, W. You, N. Abumaria, K. T. Beier, N. Brose, H. A. Burgess, C. L. Cepko, J. F. Cloutier, C. Eroglu, S. Goebels, P. S. Kaeser, J. N. Kay, W. Lu, L. Luo, K. Mandai, C. J. McBain, K. A. Nave, M. A. M. Prado, V. F. Prado, J. Rothstein, J. L. R. Rubenstein, G. Saher, K. Sakimura, J. R. Sanes, P. Scheiffele, Y. Takai, H. Umemori, M. Verhage, M. Yuzaki, H. Y. Zoghbi, H. Kawabe, and A. M. Craig. "Optimizing Nervous System-Specific Gene

Targeting with Cre Driver Lines: Prevalence of Germline Recombination and Influencing Factors." *Neuron* 106, no. 1 (2020): 37-65 e5.