

Communication

Injection of Platelet Rich Plasma in the Olfactory Cleft for COVID-19 Patients with Persistent Olfactory Dysfunction: Description of the Technique

Jérôme R Lechien, MD, PhD, MS¹⁻⁵ and Sven Saussez, MD, PhD^{1,2,5}

1. Department of Otolaryngology-Head & Neck Surgery, EpiCURA Hospital, Baudour, Belgium.
2. Department of Human Anatomy and Experimental Oncology, Faculty of Medicine, UMONS Research Institute for Health Sciences and Technology, University of Mons (UMons), Mons, Belgium.
3. Department of Otolaryngology, Elsan Hospital, Paris, France.
4. Department of Otorhinolaryngology and Head and Neck Surgery, Foch Hospital, School of Medicine, UFR Simone Veil, Université Versailles Saint-Quentin-en-Yvelines (Paris Saclay University), Paris, France.
5. Department of Otolaryngology - Head & Neck Surgery, CHU Saint-Pierre, Brussels, Belgium.

Abstract: Objective: To describe technique of platelet rich plasma injection into the olfactory cleft in patients with long-term COVID-19 olfactory dysfunction. **Methods:** The technique starts with the blood extraction and the isolation of PRP through a 10-min centrifugation (4,200 rpm). The supernatant was injected in nasal regions with a 27-G needle after a local anesthesia with Xylocain 10% spray. The injection was performed through a 0° rigid optic. Precisely, several points of 0.2–0.5 mL were performed in the nasal septum in regard of the head of the middle turbine, and in the head of the middle turbine in both sides. Clinical, psychophysical and pain outcomes were evaluated pre- to post-injection. **Results:** A 22-year-old female with 24-month post-COVID-19 anosmia was recruited for the injection of PRP. The olfactory cleft endoscopic scale score was 0 and the threshold, discrimination and identification scores were 1, 8 and 0, respectively. The Olfactory Disorder Questionnaire score was 51. The patient benefited from the injection of 2.2 mL of PRP in nasal regions, which was done without complication. The procedure pain level was 2/10, while the local anesthesia with xylocaine 10% was judged as the most annoyance step with a score of 3/10. At 2-month post-injection, the TDI scores reached 16, 16, and 16 (48), while the Olfactory Disorder Questionnaire was 73. The patient described its recovery as very rapid, lasting 3–4 days, and occurring 3-week post-injection. **Conclusion:** The injection of PRP into the olfactory cleft is a safe and easiness new approach that may improve the recovery of smell sense.

Keywords: olfactory; smell; olfaction; anosmia; odor; rhinology; head neck surgery; otolaryngology; platelet rich plasma; recovery

1. Introduction

Olfactory Dysfunction (OD) affects 1 to 20% of the general population of Western country [1]. The most prevalent causes of OD are sinonasal disorders, post-viral olfactory dysfunction, neurological diseases and post-traumatic lesions of the olfactory nerve [1]. Since the onset of the coronavirus disease 2019 (COVID-19) pandemic, the prevalence of OD has substantially increased, affecting 30 to 86% of patients [2–4]. Depending on the time point of the disease, the OD may include anosmia, hyposmia, phantosmia or parosmia [5]. To date, there is no treatment of persistent OD. The patients with loss of smell sense or parosmia are advised to adhere to standardized olfactory protocols to increase the recovery probability [6,7].

In this paper, we described the injection of platelet rich plasma into the olfactory cleft as an interesting new approach to improve the recovery of smell sense.

2. Materials and Methods

2.1. Indications

The following conditions are considered as potential indications: persistent (> 6 months) post-viral anosmia or hyposmia; severe parosmia; recent (<2 years) post-traumatic or idiopathic hyposmia or anosmia or neurological disease related anosmia or hyposmia.

2.2. Exclusion criteria

Patients with acute or chronic sinonasal infection, long-time anosmia or hyposmia (> 2 years), history of nasal cancer or aggressive tumor (e.g. inverted papilloma), or OD-related to nasal polyposis. The realization of a nasofibroscope prior the indication of injection is important to exclude above-mentioned conditions and to explore the olfactory cleft anatomy. The olfactory cleft endoscopy scale has to be scored at 0 [8]. This scale is a validated scale reporting the findings of discharge, polyps, oedema, scarring or crusting on a scale of 0, 1 or 2 on each side, giving a total score ranging from 0 to 20.

2.3. Clinical and olfactory outcomes

The French version of the olfactory disorder questionnaire (Fr-ODQ) [9] was completed by patients before and 2-month post-procedure, while otolaryngologist assessed the patient olfaction with threshold, discrimination and identification test [10]. Patient was invited to rate local anesthesia and procedure annoyance and pain with a 10-point visual analog scale ranging from 0 (no pain/annoyance) to 10 (important pain/annoyance). The physician assessed the potential difficulties during the procedure, the occurrence of post-procedure bleeding or post-nasal drip sensation.

2.4. Procedure

The procedure is described in Figures 1 (A-F) and 2 (A-E). The first step consists of the blood extraction (20 mL; Figure 1 A) into a tube with sodium citrate anticoagulant (B), and the isolation of PRP through a 10-min centrifugation at 4,200 rpm (C). The supernatant was drawn up into a 10 mL syringes and the otolaryngologist transferred the PRP into a 1 mL syringe (D). A 27-G needle was used for the injection (10 cm; E). The local anesthesia was performed with Xylocain 10% spray 2 minutes after the injection of xylometazoline chlorhydrate drops into the nasal fossae (F). The injection was performed through a 0° rigid optic to guide the needle direction (Figure 2, A, B). Note that to have a better access of the anatomical region, we may bend the needle (30°; A). Several points of 0.2 – 0.5 mL are performed in the middle turbinate (C) and in the nasal septum in regard of the head of the middle turbine, and in the anterior part of the region (D, E). In case of anatomical deviation, the injection is performed closest to the olfactory cleft (D, E). The procedure is similarly performed in the contralateral side. Patient was observed for 15 minutes post-procedure for potential adverse effects and was discharged.

3. Results

A 22-year-old female with 24-month post-COVID-19 anosmia was recruited for the injection of PRP. The patient medical history was unremarkable. She benefited from 2 doses of vaccine. There was no abnormality in the nasofibrosopic examination and the olfactory cleft endoscopic scale score was 0. The threshold, discrimination and identification scores were 1, 8 and 0, respectively. The Olfactory Disorder Questionnaire score was 51, with parosmia, life quality statement and sincerity statement scores of 10, 32, and 9, respectively. The patient benefited from the procedure, which was done without complication. A total of 2.2 mL of PRP was injected in both nasal regions (1.2 mL right, 1.0 mL left). According to the visual analog scale, patient reported pain levels of 2/10 and 1/10 for the blood extraction and the injection, respectively. The local anesthesia with xylocaine 10% was judged as the most annoyance step with a score of 3/10. At 2-month post-

injection, the TDI scores reached 16, 16, and 16 (48), while the Olfactory Disorder Questionnaire was 73 (parosmia: 11; life quality statement: 47; and sincerity statement: 15). Throughout the 2-month post-injection, patient adhered to an olfactory training protocol [6]. The patient described its recovery as very rapid, lasting 3-4 days, and occurring 3-week post-injection. The informal consent was signed by patient for this publication.

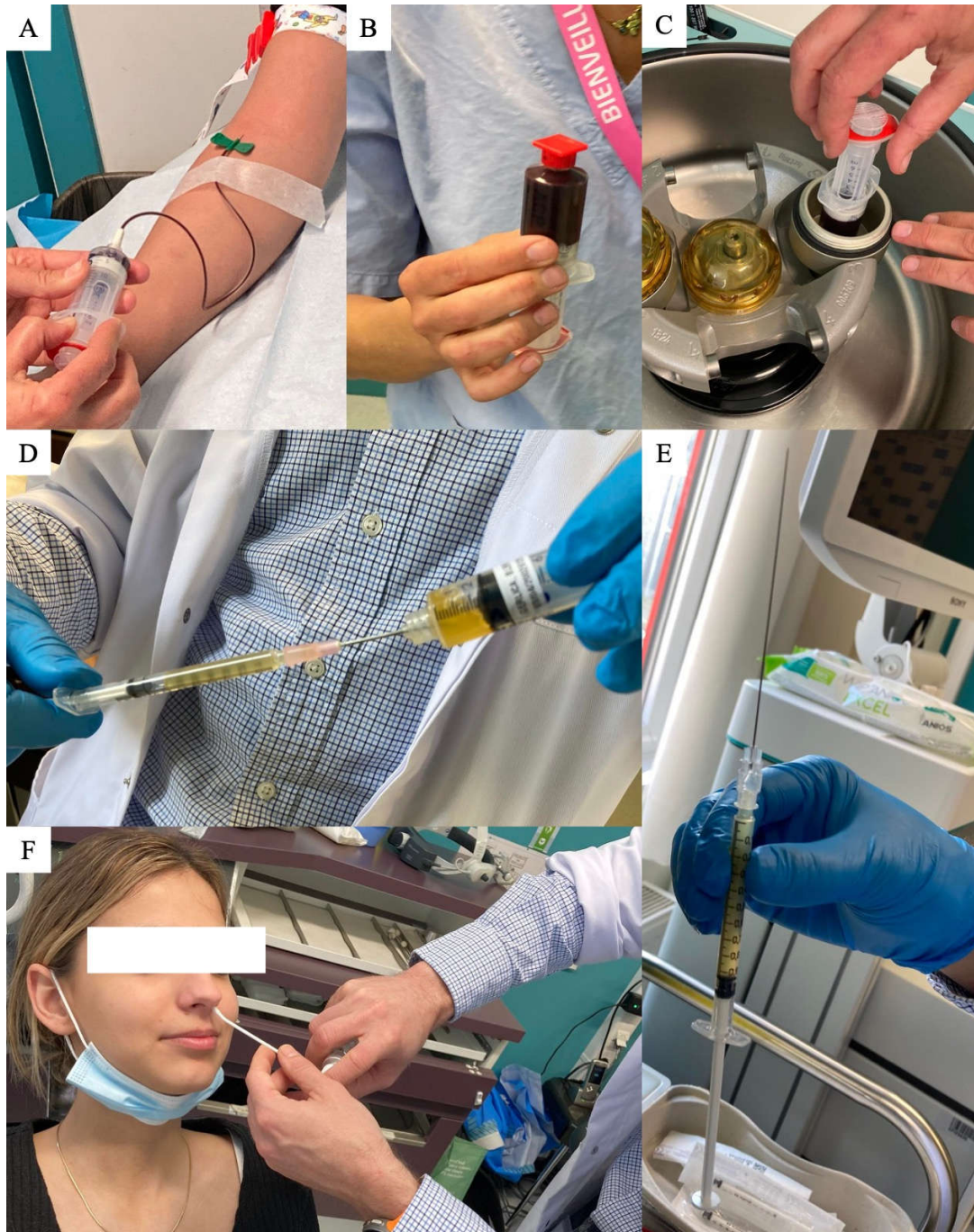

Figure 1. Preparation of the PRP and patient. The following steps of the procedure are described: A-B: blood extraction into a tube with sodium citrate anticoagulant; C: centrifugation at 4,200 rpm; D: transfer of the PRP into a 1 mL syringe; E: preparation of the 27-G needle for the injection; F: local anesthesia with Xylocain 10% spray 2 minutes after the injection of xylometazoline chlorhydrate drops into the nasal fossae.

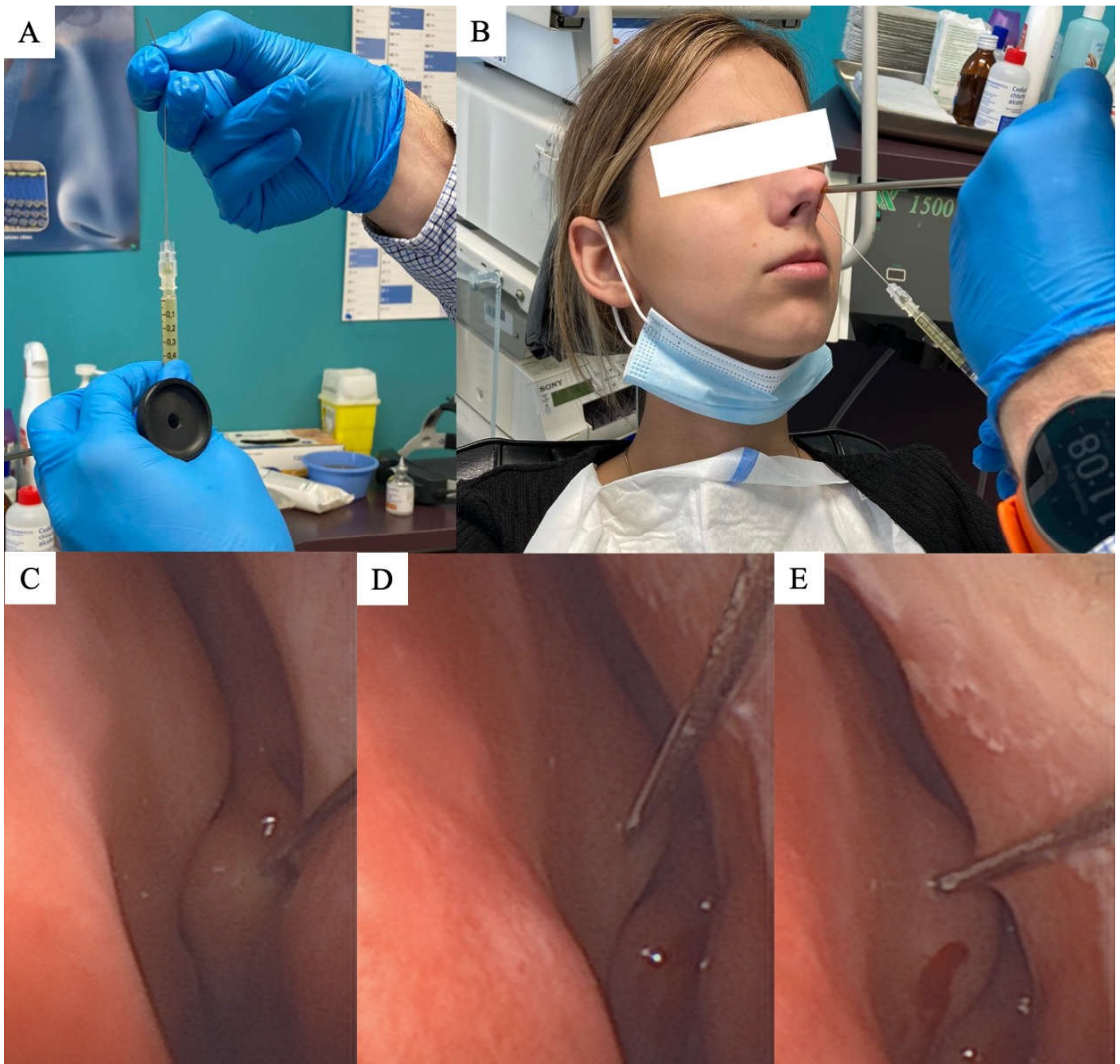

Figure 2. Procedure. The following steps of the procedure are described: A, B: the injection of the PRP through a bended needle with a 0° rigid optic; C-E: injection of PRP into several points of 0.2–0.5 mL in the middle turbinate (C) and in the nasal septum in regard of the head of the middle turbinate, and in the anterior part of the region (D, E).

4. Discussion

The platelet rich plasma is an old technique used in orthopedic, dermatology, plastic surgery or rehabilitation to regenerate the injured tissues. In otolaryngology, PRP was used in the management of vocal fold scars [11], tympanic membrane perforation [12], or neck fistula [13], with encouraging results. The first use in olfaction was made in a preliminary case-series by Carol Yan in 2019 [13], while another study is in process in Brussels (not yet published) [15]. In this paper, we provide our step-by-step approach to inject PRP into the nasal septum and the middle turbinate; i.e close of the olfactory clefts. The main advantages of this approach is the safety and the easiness of the technique. Because PRP is an autologous biological product derived from the patient blood, there is no

reject, risk of disease transmission or adverse effect. However, the injection has to be performed in the minute following the end of the centrifugation because there is a risk to coagulate the supernatant. From an anesthesiologic standpoint, the use of xylocaine 10% spray in place of nasal imbibed packing is sufficient and provides adequate pain outcome during the procedure.

Our patient recovered subjectively smell sense 3 weeks after the injection, which matches with the current knowledge about the physiological effect of PRP. Indeed, from a physiological standpoint, the PRP pockets in the mucosa will progressively release anti-inflammatory and pro-regenerative factors of the platelets leading to the upregulation of some factors by the cells of nasal and olfactory tissues, including growth and transforming factors, vascular endothelial growth molecules, epidermal growth factor, and insulin-like growth factor [16]. Interestingly, some studies supported that PRP may promote axon regeneration and neuroregeneration [17]. The use of PRP in COVID-19 OD is particularly interesting because it has been suggested that the persistence of the virus in the olfactory region and the associated inflammation of the neuroepithelium may account for prolonged or relapsing symptoms of COVID-19, including loss of smell [18]. In that way, the potential anti-inflammatory effect of PRP may reduce the chronic inflammation and cell-related injuries, promoting the regeneration of the olfactory tissues. Because the OD related to COVID-19 is more severe than many other viral OD [19], future studies are needed to explore the effectiveness of PRP injection in olfactory cleft of large cohort of patients with OD and to better understand the mechanisms of the PRP in this population.

5. Conclusions

The injection of platelet rich plasma into the olfactory cleft and middle turbinate of patients with COVID-19 related OD may be a promising safe and easiness approach to improve the olfactory recovery process. Future large cohort randomized controlled studies are needed to confirm the effectiveness of this approach.

6. Patents

Author Contributions: Supervision and writing: J.R.L. and S.S.

Informed Consent Statement: The informal consent was signed by patient for this publication.

Data Availability Statement: N.A.

Conflicts of Interest: The authors declare no conflict of interest.

References

- Desiato VM, Levy DA, Byun YJ, Nguyen SA, Soler ZM, Schlosser RJ. The Prevalence of Olfactory Dysfunction in the General Population: A Systematic Review and Meta-analysis. *Am J Rhinol Allergy*. 2020; 1945892420946254.
- Liu N, Yang D, Zhang T, Sun J, Fu J, Li H. Systematic review and meta-analysis of olfactory and gustatory dysfunction in COVID-19. *Int J Infect Dis*. 2022; 117:155-161. doi: 10.1016/j.ijid.2022.02.004.
- Boscolo-Rizzo P, Tirelli G, Meloni P, Hopkins C, Madeddu G, De Vito A, Gardenal N, Valentinotti R, Tofanelli M, Borsetto D, Lechien JR, Polesel J, De Riu G, Vaira LA. Coronavirus disease 2019 (COVID-19)-related smell and taste impairment with widespread diffusion of severe acute respiratory syndrome-coronavirus-2 (SARS-CoV-2) Omicron variant. *Int Forum Allergy Rhinol*. 2022. doi: 10.1002/alr.22995.
- Lechien JR, Chiesa-Estomba CM, Beckers E, Mustin V, Ducarme M, Journe F, Marchant A, Jouffe L, Barillari MR, Cammaroto G, Ciciu MP, Hans S, Saussez S. Prevalence and 6-month recovery of olfactory dysfunction: a multicentre study of 1363 COVID-19 patients. *J Intern Med*. 2021; 290(2):451-461. doi: 10.1111/joim.13209.
- Vaira LA, Gessa C, Deiana G, Salzano G, Maglito F, Lechien JR, Saussez S, Piombino P, Biglio A, Biglioli F, Boscolo-Rizzo P, Hopkins C, Parma V, De Riu G. The Effects of Persistent Olfactory and Gustatory Dysfunctions on Quality of Life in Long-COVID-19 Patients. *Life (Basel)*. 2022; 12(2):141. doi: 10.3390/life12020141.

6. Hummel T, Rissom K, Reden J, Hähner A, Weidenbecher M, Hüttenbrink KB. Effects of olfactory training in patients with olfactory loss. *Laryngoscope*. 2009; 119(3):496-9. doi: 10.1002/lary.20101.
7. Altundag A, Yilmaz E, Kesimli MC. Modified Olfactory Training Is an Effective Treatment Method for COVID-19 Induced Parosmia. *Laryngoscope*. 2022; 132(7):1433-1438. doi: 10.1002/lary.30101.
8. Soler ZM, Hyer JM, Karnezis TT, Schlosser RJ. The Olfactory Cleft Endoscopy Scale correlates with olfactory metrics in patients with chronic rhinosinusitis. *Int Forum Allergy Rhinol*. 2016; 6(3):293-8. doi: 10.1002/alr.21655.
9. Lechien JR, Vaira LA, Le Bon SD, Geerts R, Boscolo-Rizzo P, Saussez S. Validity and Reliability of A French Version of the Olfactory Disorders Questionnaire. Submitted to J Otolaryngol Head Neck Surg, 2022.
10. Oleszkiewicz A, Schriever VA, Croy I, et al. Updated Sniffin' Sticks normative data based on an extended sample of 9139 subjects. *Eur Arch Otorhinolaryngol*. 2019;276:719-728. doi: 10.1007/s00405-018-5248-1.
11. Suresh A, Balouch B, Martha VV, Sataloff RT. Laryngeal Applications of Platelet Rich Plasma and Platelet Poor Plasma: A Systematic Review. *J Voice*. 2021: S0892-1997(21)00232-0. doi: 10.1016/j.jvoice.2021.07.007.
12. Huang J, Teh BM, Zhou C, Shi Y, Shen Y. Tympanic membrane regeneration using platelet-rich fibrin: a systematic review and meta-analysis. *Eur Arch Otorhinolaryngol*. 2022; 279(2):557-565. doi: 10.1007/s00405-021-06915-1.
13. Eryilmaz A, Demirci B, Gunel C, Kacar Doger F, Yukselen O, Kurt Omurlu I, Basal Y, Agdas F, Basak S. Can tissue adhesives and platelet-rich plasma prevent pharyngocutaneous fistula formation? *Auris Nasus Larynx*. 2016 Feb;43(1):62-7. doi: 10.1016/j.anl.2015.06.012.
14. Yan CH, Mundy DC, Patel ZM. The use of platelet-rich plasma in treatment of olfactory dysfunction: A pilot study. *Laryngoscope Investig Otolaryngol*. 2020; 5(2):187-193. doi: 10.1002/lio2.357.
15. Steffens Y, Lebon SD, Prunier L, Rodríguez A, Lechien JR, Saussez S, Horoi M. Effectiveness and safety of PRP on persistent olfactory dysfunction related to COVID-19: towards a new therapeutic hope. DOI:10.1101/2022.02.14.22270109
16. Wang C, Fan H, Li Y, Yun Z, Zhang Z, Zhu Q. Effectiveness of platelet-rich plasma injections for the treatment of acute Achilles tendon rupture: A systematic review and meta-analysis. *Medicine (Baltimore)*. 2021; 100(41):e27526. doi: 10.1097/MD.00000000000027526.
17. Sariguney Y, Yavuzer R, Elmas C, Yenicesu I, Bolay H, Atabay K. Effect of platelet-rich plasma on peripheral nerve regeneration. *J Reconstr Microsurg*. 2008;24(3):159-167.
18. de Melo GD, Lazarini F, Levallois S, Hautefort C, Michel V, Larrous F, Verillaud B, Aparicio C, Wagner S, Gheusi G, Kergoat L, Kornobis E, Donati F, Cokelaer T, Hervochon R, Madec Y, Roze E, Salmon D, Bourhy H, Lecuit M, Lledo PM. COVID-19-related anosmia is associated with viral persistence and inflammation in human olfactory epithelium and brain infection in hamsters. *Sci Transl Med*. 2021; 13(596):eabf8396. doi: 10.1126/scitranslmed.abf8396.
19. Haehner A, Marquardt B, Kardashi R, de With K, Rößler S, Landis BN, Welge-Luessen A, Hummel T. SARS-CoV-2 Leads to Significantly More Severe Olfactory Loss than Other Seasonal Cold Viruses. *Life (Basel)*. 2022; 12(3):461. doi: 10.3390/life12030461.