

Case Report

Neuroendocrine carcinoma at the sphenoid sinus misdiagnosed as an olfactory neuroblastoma and resected using a high-flow bypass

Kosuke Takabayashi¹, Takafumi Shindo², Tomoki Kikuchi³, Katsumi Takizawa²

¹ Department of Otorhinolaryngology, Japanese Red Cross Asahikawa Hospital, Hokkaido, Japan

² Department of Neurosurgery, Japanese Red Cross Asahikawa Hospital, Hokkaido, Japan

³ Department of pathology, Japanese Red Cross Asahikawa Hospital, Hokkaido, Japan

* Correspondence: Takafumi Shindo; Tel.: +81-166-22-8111

Department of Neurosurgery, Japanese Red Cross Asahikawa Hospital

1-1-1 Akebono, Asahikawa, Hokkaido 070-8530, Japan

Tel: +81-166-22-8111

Fax: +81-166-24-4648

E-mail: t.shindo.2331@gmail.com

Abstract: In the diagnosis of olfactory neuroblastoma (ONB), the presence of S-100–positive sustentacular cells surrounding the tumor is important; however, these are also present in normal nasal sinus epithelium. Although ONB often has a different final diagnosis, complete resection of the tumor has a good prognosis and minimally affects the patient's treatment plan. When the tumor extends around the internal carotid artery (ICA), complete resection is difficult due to the high risk of vascular injury; revascularization using a high-flow bypass can avoid this complication. In the present case, the tumor was located in the left sphenoid sinus and extended around the ICA. Preoperative biopsy tissue was positive for neuroendocrine markers and slightly positive for S-100 protein, leading to a diagnosis of ectopic ONB. High-flow bypass revascularization with trapping of the ICA allowed complete tumor resection. The postoperative histopathological diagnosis was neuroendocrine carcinoma, showing no S-100 protein–positive cells. There was no sign of recurrence two and a half years after surgery without additional treatment. This case demonstrates that the presence of S-100 protein–positive cells in ONB may be misleading. Although misdiagnosis of ectopic ONB should be anticipated, a complete resection of the tumor is an effective treatment strategy.

Keywords: skull base, high-flow bypass, sustentacular cell, endoscopic sinus surgery, internal carotid artery

1. Introduction

Cases with a preoperative diagnosis of olfactory neuroblastoma (ONB) should consider the possibility of a different postoperative diagnosis [1,2]. Misdiagnosis has a negative effect on patient prognosis, and immunohistological staining is essential for accurate diagnosis [1–3].

Malignant tumors extending around the internal carotid artery (ICA) are difficult to resect completely because of the the risk of ICA injury. A high-flow bypass allows for complete removal of malignant tumors that extend around the ICA [4–6].

We report the case of a patient who was diagnosed preoperatively with ectopic ONB of the left sphenoid sinus extending around the ICA; however, the postoperative diagnosis was neuroendocrine carcinoma (NEC). Complete removal of the tumor was performed using a high-flow bypass to resect the ICA concomitantly with the tumor. Complete resection of the tumor with a high-flow bypass is a treatment strategy worth considering

given the low diagnostic accuracy of skull base malignancies. In particular, we describe in detail how both the pathologists and clinicians misdiagnosed the tumor as ONB on the preoperative biopsy. We would like to emphasize that there is a risk of misdiagnosis in situations where the diagnosis is clinically convincing, even if atypical by immunohistological staining.

2. Case report

A 60-year-old man without any symptoms presented to the otorhinolaryngology department with a suspected neoplastic lesion in the left sphenoid sinus, detected on magnetic resonance imaging performed during a physical examination. Imaging modalities showed that the tumor extended from the left sphenoid sinus to the area surrounding the ICA, with associated bone destruction, raising a suspicion of malignancy (Figures 1 and 2). Neither regional lymph node nor distant metastases were observed. An otorhinolaryngologist performed a transnasal biopsy of the tumor under general anesthesia to determine the course of treatment. Immunohistochemical staining was positive for cluster of differentiation (CD) 56, synaptophysin, and chromogranin A. In contrast, cytokeratin AE1/AE3 staining was negative (Figure 3). Notably, there were few S-100 protein-positive cells, which are suggestive of the sustentacular cells typical of ONB. Because the diagnosis was difficult, the pathologists referred the specimens to a more specialized laboratory for additional testing. Further immunohistochemical tests were negative for both Nirenberg and Kim homeobox (NKX) 2.2 and CD99; therefore, the patient was diagnosed with olfactory neuroblastoma with Hymas pathological grade I and Kadish stage C.

A multidisciplinary team of otolaryngologists and neurosurgeons performed a complete resection of the tumor using a simultaneous combined transcranial and transnasal approach that utilized a high-flow radial artery bypass between the M2 segment of the left middle cerebral artery (MCA) and the left cervical external carotid artery with an additional superficial temporal artery-MCA bypass. The margin of tumor resection was determined by a rapid intraoperative diagnosis to confirm the tumor extent. The ICA was trapped under blood flow preservation bypasses, enabling complete resection of the tumor along with the ICA (Figure 4). The ocular artery and cranial nerves III–VI were preserved. The skull base was reconstructed using two layers of the temporalis muscle and a vascular pedicle nasoseptal flap. Magnetic resonance angiography was performed immediately after the surgery, indicating adequate blood flow through the bypasses (Figure 5). The postoperative immunohistochemistry results were positive, similar to the biopsy immunoprofile (Figure 6). In addition, there were no S-100 protein-positive sustentacular cells around the tumor cells. Differentiating between high-grade ONB and neuroendocrine tumors is sometimes difficult; the tumor was eventually diagnosed as NEC, based on the absence of sustentacular cells (Figure 6D).

Postoperatively, the patient had mild muscle weakness in the right hemisphere, transient expressive aphasia, and oculomotor nerve palsy, possibly due to surgery. A month after surgery, a lumboperitoneal shunt was added for postoperative hydrocephalus. Two months after surgery, the expressive aphasia improved, and the patient recovered to a modified Rankin scale (mRS) score of 4. Unexpectedly, the patient developed a traumatic acute subdural hematoma. Although an emergency craniotomy was performed to remove the hematoma, the mRS worsened to 5, and the patient became symptomatically fixed.

Chemoradiation was planned for the postoperative period; however, considering the patient's general condition, a decision was made not to apply additional treatment. No evidence of tumor recurrence on computed tomography was observed two and a half years after surgery (Figure 7).³

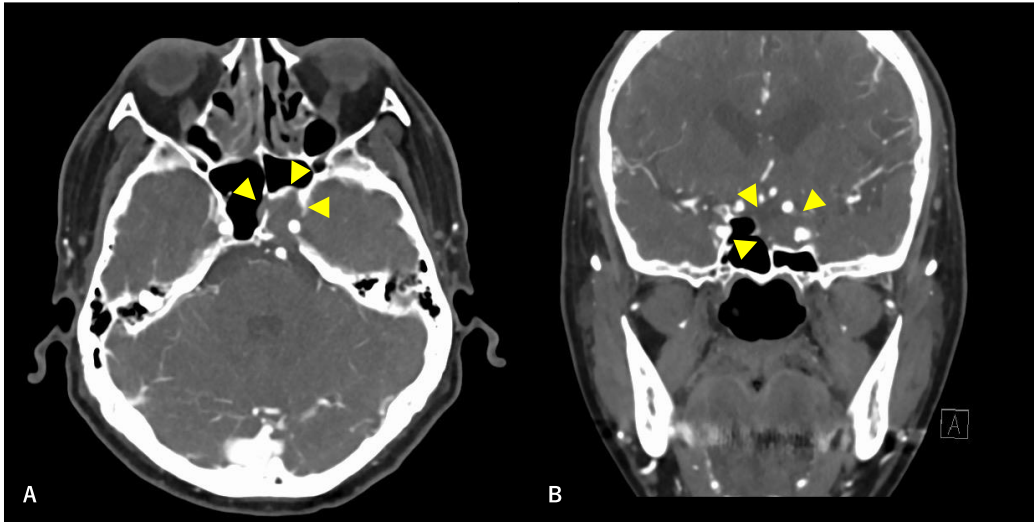

Figure 1. reoperative contrast-enhanced computed tomography (CT) findings. Axial section (A) and coronal (B) images are shown. An isodense area with surrounding bone destruction is observed in the left sphenoid sinus, and no surrounding bone is observed around the internal carotid artery (ICA). Arrowheads indicate tumors.

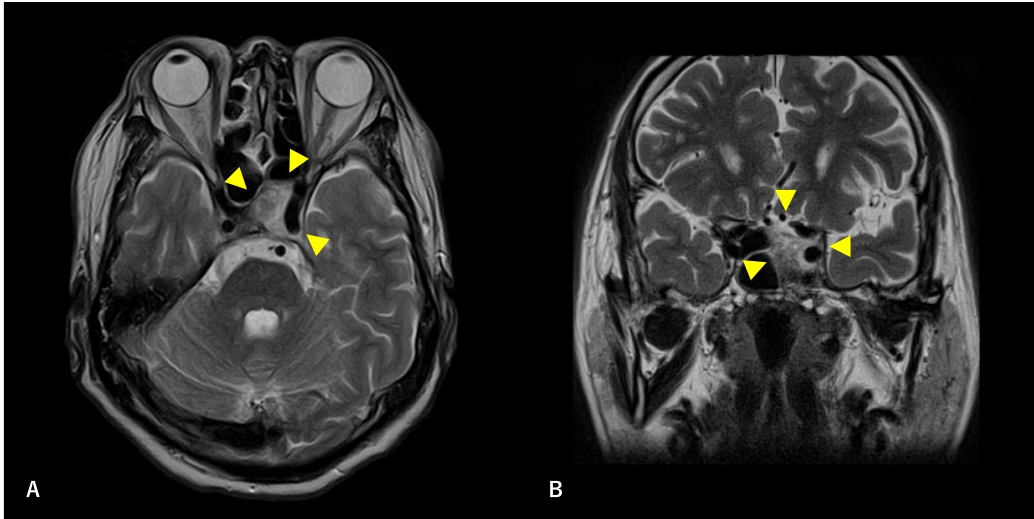

Figure 2. Preoperative T2-weighted magnetic resonance image (MRI) findings. Axial section (A) and coronal (B) images are shown. A high-intensity mass is observed in the left sphenoid sinus. The ICA is surrounded by a mass. Arrowheads indicate tumors.

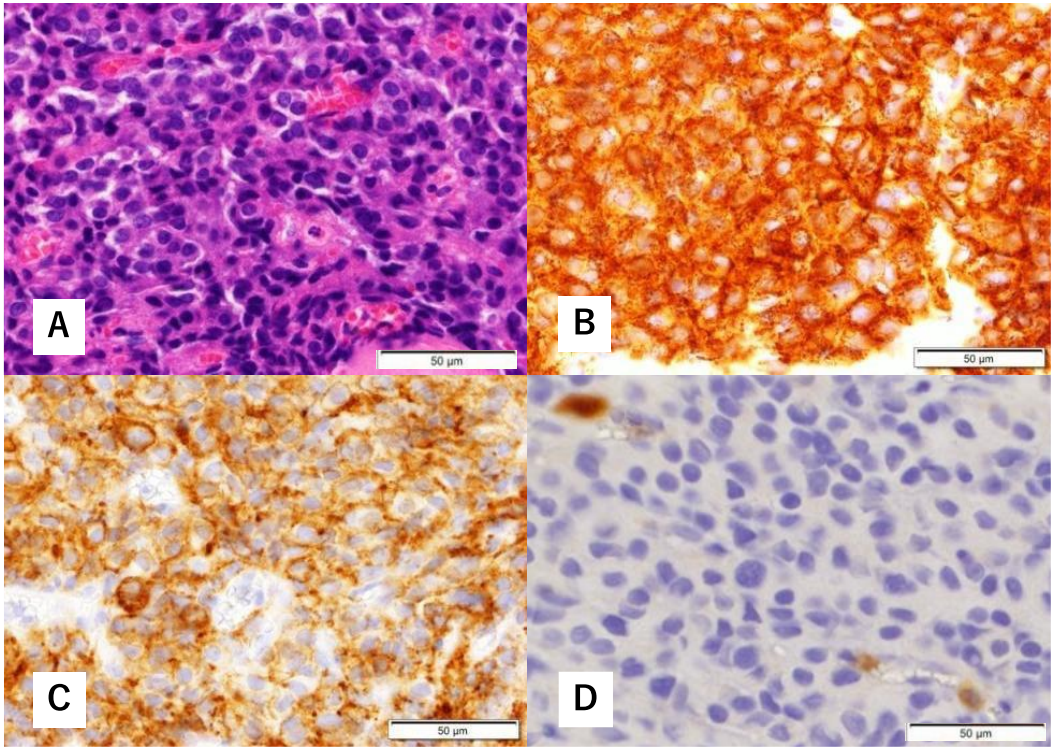

Figure 3. Histopathological findings of biopsy specimens. Hematoxylin-eosin (H&E) staining shows focal proliferation of atypical cells with a high nucleocytoplasmic (N/C) ratio (A). Immunohistochemical staining is positive for synaptophysin (B) and cluster of differentiation (CD) 56 (C). There are a few S-100 protein-positive cells (D).

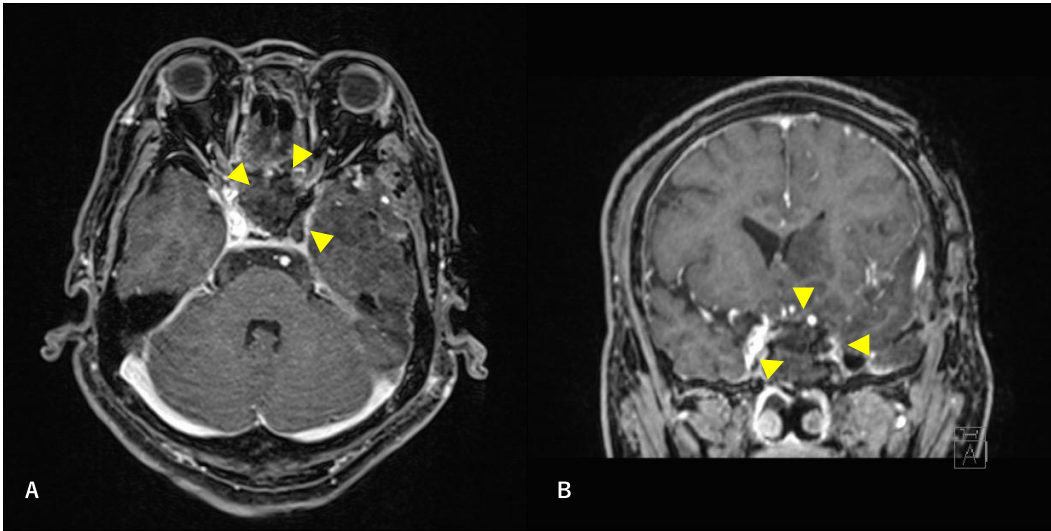

Figure 4. Postoperative T1-weighted contrast-enhanced MRI findings. Axial section (A) and coronal (B) images are shown. The tumor is confirmed to be resected along with the ICA. Arrowheads indicate the site of tumor removal.

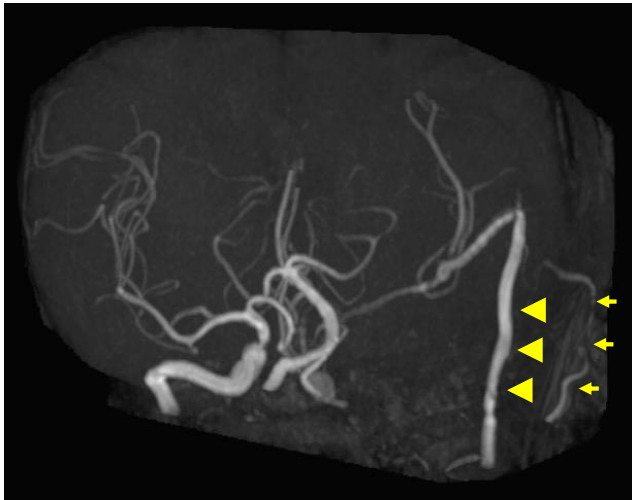

Figure 5. Postoperative magnetic resonance angiography (MRA) findings. MRA shows a high-flow radial artery bypass between the M2 segment of the left middle cerebral artery (MCA) and the left cervical external carotid artery, with an additional superficial temporal artery (STA)-MCA bypass. Peripheral cerebral blood flow is maintained by the bypasses. The left internal carotid artery is trapped, and no blood flow is observed. Arrowheads indicate the high-flow bypass, and arrows indicate the STA-MCA bypass.

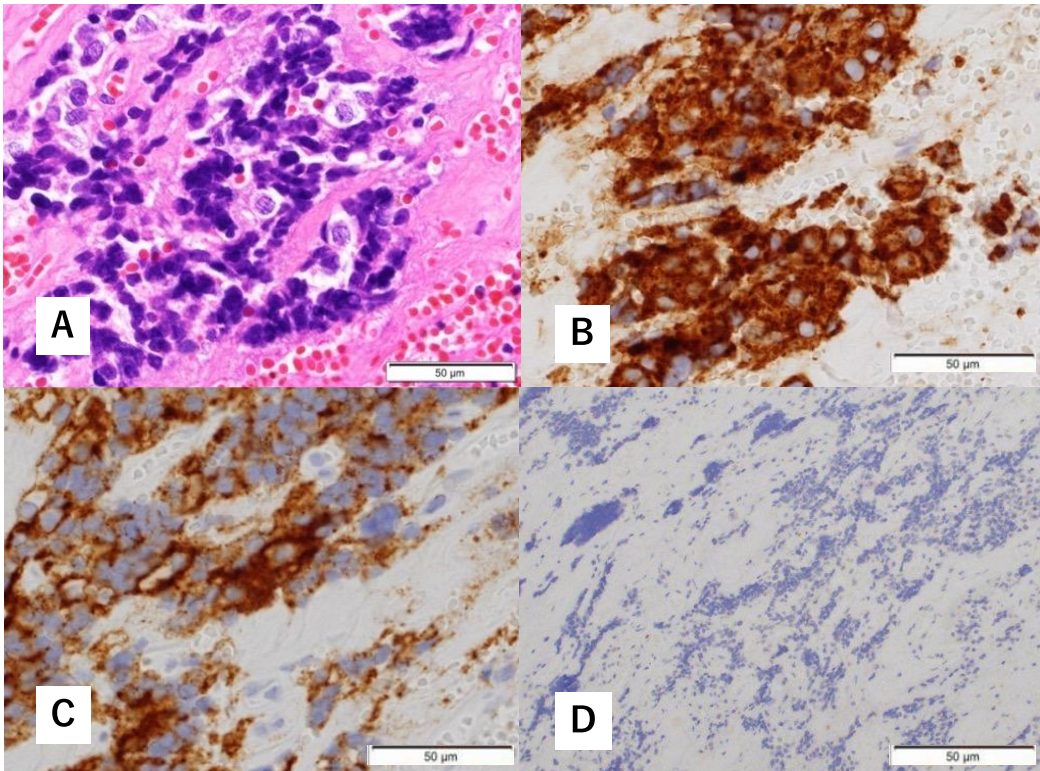

Figure 6. Histopathological findings of excised specimens. H&E staining shows a predominantly crushed artifact (A). Immunohistological staining is positive for synaptophysin (B) and CD56 (C). No S-100 protein-positive cells are observed (D).

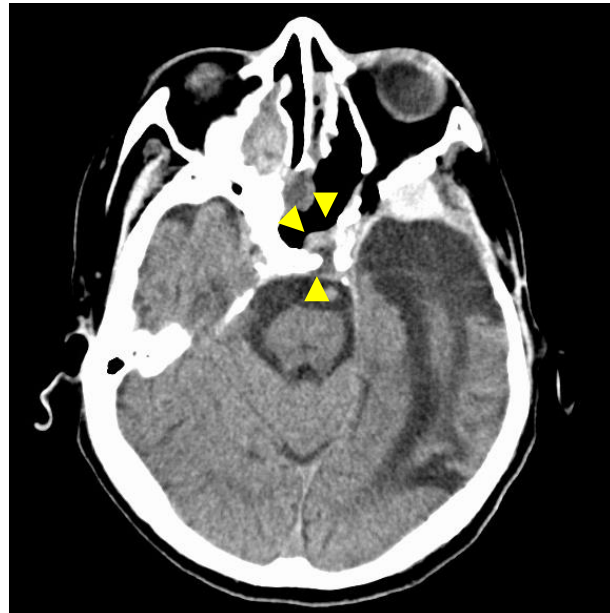

Figure 7. CT findings two and half years after surgery. The isodense area at the tumor resection site shows no tendency to increase, and there is no evidence of recurrence on CT imaging. Arrowheads indicate the site of tumor removal. The isodensity in the left ethmoid sinus is due to chronic sinusitis.

3. Discussion

The clinical issues in this case were twofold. First, it should be noted that skull base malignancies are often diagnosed differently preoperatively and postoperatively. Second, although radical resection of a malignancy extending around the ICA is difficult, it can be achieved by utilizing a high-flow bypass to preserve the blood flow.

A diagnosis of ONB based on preoperative biopsy often changes postoperatively [1,2], especially in the case of ectopic ONB, which can easily be misdiagnosed as another tumor type [3]. Immunohistochemistry is important for accurate diagnosis; however, it can be difficult to make a diagnosis in cases in which neuroendocrine markers are positive and only a few S-100 protein-positive cells are present, as in this case. In this case, the S-100 protein-positive cells were determined to be sustentacular cells, and the diagnosis of ONB was made because other differential diseases were ruled out using additional immunohistochemical tests. Postoperative pathology showed no S-100 protein-positive cells in the resected specimen, suggesting that the S-100 protein-positive cells observed in the biopsied tissue may have been from residual normal tissue. It should be noted that S-100 protein-positive cells are also present in normal tissues (e.g., Langerhans and dendritic cells).

It is difficult to achieve complete resection of skull base tumors in cases that have invasion into or extension around the ICA, because vascular injuries are often life threatening, but complete surgical resection is preferable in cases in which the tumor is malignant. Revascularization with a high-flow bypass allows trapping of the ICA and complete resection of the tumor [4,7]. High-flow bypass has the advantage of maximal prevention of postoperative ischemic changes by the sufficient blood supply compared to the other flow-preservation bypasses [5,8]. In this case, the preoperative diagnosis of ONB, for which the most effective treatment would be a surgical removal that would require trapping of the ICA in conjunction with complete tumor resection, led to the choice of revascularization and tumor resection using a high-flow bypass. Postoperative pathology tests revealed NEC; nevertheless, no tumor recurrence was observed because the surgical treatment involved radical resection, which can be effective regardless of the pathology. In addition, local ischemic changes were observed immediately after the surgery, but did not worsen

and tended to improve over time with sufficient blood supply. The mRS score would have further recovered over time if not for the acute subdural hematoma event.

In this patient's case, it is important to note that the misdiagnosis was due to not only the preoperative pathology but also to the clinical evaluation. Ectopic ONB occurs in various locations in the nasal sinuses [3,9,10], which is consistent with the presence of ONB in the sphenoid sinus; thus, both the pathologists and clinicians were convinced that the tumor was ONB. Ectopic ONB requires a critical assessment, since it often has a different definitive diagnosis. However, even if the final pathological diagnosis differs, a good clinical outcome can be expected if complete tumor resection is performed. Although advances in adjuvant therapy have limited the indications for complete tumor resection requiring a high-flow bypass [5], complete tumor removal should be considered as a treatment strategy in situations in which the pathology is difficult to diagnose.

4. Conclusion

A complete tumor resection utilizing a high-flow bypass was performed for a NEC that was misdiagnosed preoperatively as an ONB. In cases in which malignant tumors extend around the ICA, complete resection of the tumor should be considered as a treatment strategy in situations when the preoperative pathology is not definitive.

Author Contribution

Kosuke Takabayashi: K. T. drafted the manuscript and contributed substantially to the conception and design of the research and interpretation of the data.

Takefumi Shindo: T. S. made a substantial contribution to the conception of the study and interpretation of data and was responsible for the preparation of the manuscript in the field of neurosurgery.

Tomoki Kikuchi: T. K. made a substantial contribution to the conception of the study and was responsible for the preparation of the manuscript in the pathological field.

Katsumi Takizawa: K. T. supervised the project, was responsible for data collection, and made a substantial contribution to the conception and design of the study and interpretation of the data.

Each of the authors made substantial contributions to the conception and design of the case report and interpretation of the data. All authors revised the manuscript, approved its publication, and agreed to be accountable for all aspects of the work in ensuring that questions related to the accuracy or integrity of any part of the work are investigated appropriately and resolved. Each author participated in this study for an appropriate portion of the content.

Funding

This research received no external funding.

Institutional Review Board Statement

This study was conducted according to the guidelines of the Declaration of Helsinki and approved by the Ethics Committee of the Japanese Red Cross Asahikawa Hospital (approval number: 202161-3, date of approval: 31/3/ 2022).

Informed Consent Statement

Informed consent was obtained from all subjects involved in the study.

Data Availability Statement

The data presented in this study are available on request from the corresponding author.

Acknowledgments

We are grateful to Dr. Meiho Nakayama and Dr. Yohei Maeda for motivating us to engage with this report.

Conflict of Interest

The authors declare no conflict of interest.

References

1. Cohen, Z.R.; Marmor, E.; Fuller, G.N.; DeMonte, F. Misdiagnosis of olfactory neuroblastoma. *Neurosurg. Focus.* 2002, 12, e3. <https://doi.org/10.3171/foc.2002.12.5.4>.
2. Mahooti, S.; Wakely, P.E., Jr. Cytopathologic features of olfactory neuroblastoma. *Cancer.* 2006, 108, 86–92. <https://doi.org/10.1002/cncr.21718>.
3. Zahedi, F.D.; Gendeh, B.S.; Husain, S.; Kumar, R.; Kew, T.Y. Ectopic esthesioneuroblastoma of the sphenoclivus: A rare entity. *Indian J. Otolaryngol. Head Neck Surg.* 2017, 69, 125–129. <https://doi.org/10.1007/s12070-016-0978-0>.
4. Yang, T.; Tariq, F.; Chabot, J.; Madhok, R.; Sekhar, L.N. Cerebral revascularization for difficult skull base tumors: A contemporary series of 18 patients. *World Neurosurg.* 2014, 82, 660–671. <https://doi.org/10.1016/j.wneu.2013.02.028>.
5. Esposito, G.; Sebök, M.; Amin-Hanjani, S.; Regli, L. Cerebral bypass surgery: Level of evidence and grade of recommendation. *Acta Neurochir. Suppl.* 2018, 129, 73–77. https://doi.org/10.1007/978-3-319-73739-3_10.
6. Mura, J.; Rojas-Zalazar, D.; de Oliveira, E. Revascularization for complex skull base tumors. *Skull Base.* 2005, 15, 63–70. <https://doi.org/10.1055/s-2005-868163>.
7. Liu, J.K.; Couldwell, W.T. Interpositional carotid artery bypass strategies in the surgical management of aneurysms and tumors of the skull base. *Neurosurg. Focus.* 2003, 14, e2. <https://doi.org/10.3171/foc.2003.14.3.3>.
8. Mizunari, T.; Murai, Y.; Kim, K.; Kobayashi, S.; Kamiyama, H.; Teramoto, A. Posttraumatic carotid-cavernous fistulae treated by internal carotid artery trapping and high-flow bypass using a radial artery graft—two case reports. *Neurol Med Chir (Tokyo).* 2011, 51, 113–116. <https://doi.org/10.2176/nmc.51.113>.
9. Wormald, R.; Lennon, P.; O'Dwyer, T.P. Ectopic olfactory neuroblastoma: Report of four cases and a review of the literature. *Eur. Arch. Otorhinolaryngol.* 2011, 268, 555–560. <https://doi.org/10.1007/s00405-010-1423-8>.
10. Zhong, W.; Wang, C.; Ye, W.; Wu, D. Primary olfactory neuroblastoma of the nasopharynx: A case report. *Ear Nose Throat J.* 2021, 145561321989436. <https://doi.org/10.1177/0145561321989436>.