

Article

Deletion in the Bardet-Biedl Syndrome Gene *TTC8* Results in a Syndromic Retinal Degeneration in Dogs

Suvi Mäkeläinen¹, Minas Hellsand², Anna Darlene van der Heiden¹, Elina Andersson³, Elina Thorsson³, Bodil Ström Holst⁴, Jens Häggström⁴, Ingrid Ljungvall⁴, Cathryn Mellersh⁵, Finn Hallböök², Göran Andersson¹, Björn Ekesten⁴ and Tomas F. Bergström^{1,*}

¹ Department of Animal Breeding and Genetics, Swedish University of Agricultural Sciences (SLU), Uppsala, Sweden

² Department of Neuroscience, Uppsala University, Uppsala, Sweden

³ Section of Pathology, Department of Biomedical Sciences and Veterinary Public Health, Faculty of Veterinary Medicine and Animal Science, Swedish University of Agricultural Sciences (SLU), Uppsala, Sweden

⁴ Department of Clinical Sciences, Swedish University of Agricultural Sciences, Uppsala, Sweden

⁵ Canine Genetics Research Group, Kennel Club Genetics Centre, Animal Health Trust, Lanwades Park, Kentford, Newmarket, Suffolk, United Kingdom

* Correspondence: tomas.bergstrom@slu.se; Tel.: +46-70-628-1660 (T.F.B.)

Received: date; Accepted: date; Published: date

Abstract: In golden retriever dogs, a 1 bp deletion in the canine *TTC8* gene has been shown to cause progressive retinal atrophy (PRA), the canine equivalent of retinitis pigmentosa. In humans, *TTC8* is also implicated in Bardet-Biedl syndrome (BBS). To investigate if the affected dogs only exhibit a non-syndromic PRA or develop a syndromic ciliopathy similar to human BBS, we recruited ten affected dogs to the study. The progression of PRA for two of the dogs was followed for two years, and a rigorous clinical characterization allowed a careful comparison with primary and secondary characteristics of human BBS. In addition to PRA, the dogs showed a spectrum of clinical and morphological signs similar to primary and secondary characteristics of human BBS patients, such as obesity, renal anomalies, sperm defects, and anosmia. We used Oxford Nanopore long-read cDNA sequencing to characterize retinal full-length *TTC8* transcripts in affected and non-affected dogs, the results of which suggest that three isoforms are transcribed in the retina, and the 1 bp deletion is a loss-of-function mutation, resulting in a canine form of Bardet-Biedl syndrome with heterogeneous clinical signs.

Keywords: Bardet-Biedl syndrome (BBS), retinal degeneration, primary cilia, ciliopathy, dog, BBS8, *TTC8*, progressive retinal atrophy (PRA), retinitis pigmentosa.

1. Introduction

Inherited retinal degenerations (IRDs) are a diverse group of retinopathies leading to visual impairment and blindness in humans and other species. Most of the IRDs, such as retinitis pigmentosa (RP) in humans (OMIM # 268000) and the canine equivalent, termed progressive retinal atrophy (PRA), are non-syndromic and only affect vision. Syndromic IRDs are less common and besides visual impairment, other organs are also affected. In golden retriever (GR) dogs with PRA, a 1 bp deletion in exon 7 of the Tetratricopeptide repeat domain 8 (*TTC8*) gene was identified in 2014 (CanFam3.1 Chr8:60,090,185delA, rs852355138, OMIA 001984-9615, here denoted as *TTC8*^{delA}) [1]. This form of PRA is generally referred to as GR-PRA2. The deletion was predicted to cause a frameshift of the open reading frame leading to a premature stop codon in exon 8, 15 codons downstream of the deletion. If translated, the truncated protein would lack most of the tetratricopeptide repeat motifs. In humans, mutations in the *TTC8* gene cause Bardet-Biedl syndrome

(BBS; OMIM # 615985), a clinically and genetically heterogeneous autosomal recessive ciliopathy and the second most common human syndromic IRD after Usher syndrome [2, 3].

BBS was first described by Georges Bardet and Artur Biedl in the early 1920s [4, 5]. The symptoms are highly variable, even between patients from the same family, and are divided into primary and secondary characteristics [6, 7]. The primary symptoms include retinal degeneration, obesity, polydactyly, kidney abnormalities, learning disabilities or cognitive impairment, hypogonadism in males, and genital abnormalities in females. The secondary features include speech delay, developmental delay, behavioral abnormalities, eye abnormalities, brachydactyly/syndactyly, ataxia/poor coordination/imbalance, short stature, mild hypertonia, diabetes mellitus, orodental abnormalities, cardiovascular anomalies, situs inversus, hepatic involvement, craniofacial dysmorphism, Hirschsprung disease, and anosmia [2, 7, 8]. For clinical diagnosis of BBS, it has been suggested that four of the primary characteristics or alternatively three primary and two secondary characteristics should be observed [8].

With 24 genes associated with BBS (OMIM # 209900) to date [9], the syndrome shows large non-allelic heterogeneity [10-13]. The most common cause of the disorder in humans are mutations in the *BBS1* and *BBS10* genes, each accounting for approximately 20% of the human cases [14-16]. *TTC8* mutations account for approximately 2% of the cases, being amongst the less frequent causes for BBS [17]. In 2003, Ansley et al. discovered that the *TTC8* gene is associated with BBS and identified the syndrome as a basal body dysfunction of the ciliated cells [2]. The *TTC8* gene, also referred to as *BBS8*, is one of the eight *BBS* genes (*BBS1*, *BBS2*, *BBS4*, *BBS5*, *BBS7*, *TTC8*, *BBS9*, and *BBIP1*), encoding proteins that assemble into a stable octameric protein complex termed the BBSome [18, 19]. The BBSome forms a membrane coat that sorts membrane receptors to the primary cilium and its dysfunction leads to the failure of cell-specific signal transduction affecting multiple cell-types and organs [20].

In addition to pleiotropic disorder, there are also reports of non-syndromic retinal degeneration caused by mutations in the *BBS* genes; *BBS1*, *BBS2*, *ARL6/BBS3*, and *TTC8* [21-24], disrupting the normal function of photoreceptor cilia. At the time of the discovery of the canine *TTC8* deletion in 2014, there were indications that dogs homozygous for the deletion might exhibit clinical signs other than retinal degeneration. However, only ophthalmic examinations of the affected dogs were performed and other BBS-associated characteristics could not be clinically investigated. In addition, it was not possible to analyze tissues from affected individuals. Here we describe a detailed examination of two golden retrievers, homozygous for the *TTC8* variant (*TTC8^{delA}*) that were followed from the time of the PRA-diagnosis until they were euthanized and a full necropsy was performed. This allowed for a rigorous clinical characterization of this canine form of a *TTC8*-mediated disease, and to investigate the effect of the canine *TTC8* mutation on the transcriptional and protein level in the canine retina.

2. Materials and Methods

2.1 Animals and samples

A golden retriever sib-pair, a male (GR01) and a female (GR02), was followed from the time of their PRA-diagnosis until euthanasia, after which a necropsy was conducted, and tissue samples were collected. The male dog was 6 years and 1 month old, and the female was 3 months older at the time of euthanasia. Both dogs tested homozygous for the *TTC8^{delA}* allele. Tissue samples were also collected from five unaffected dogs (RW01, BE02, LR02, GS01, and GSP01). Interviews were conducted with owners of the sib-pair as well as the owners of eight additional affected golden retrievers, all tested homozygous for the *TTC8^{delA}* allele (Table S1). For a comprehensive list of animals and samples used in the study, see Table S2. All samples were obtained with informed consent from the dog owners. Ethical approval was granted by the regional animal ethics committee (Uppsala ethics committee on animal experiments / Uppsala djurförsöksetiska nämnd; Dnr C12/15, Dnr 5.8.18-15533/2018, and Dnr 5.8.18-04682/2020).

2.2 Ophthalmic examination, confocal scanning ophthalmoscopy (cSLO), optical coherence tomography (OCT) and electroretinography (ERG)

Ophthalmic examination of GR01, and GR02, as well as an unaffected beagle (BE01) and an unaffected Labrador retriever (LR01) included reflex testing, testing of vision with falling cotton balls under dim and daylight conditions and, tonometry (Tonovet, Icare Finland Oy, Vantaa, Finland), as well as indirect ophthalmoscopy (Heine 500, Heine Optotechnik GmbH, Herrsching, Germany) and slit-lamp biomicroscopy (Kowa SL-17, Kowa Company Ltd., Tokyo, Japan) after dilation of pupils with tropicamide (Mydracyl 0.5%, Alcon Nordic AS, København, Denmark).

cSLO- and OCT-imaging (Spectralis HRT+OCT, Heidelberg Engineering, Germany) were performed after dilation of pupils with tropicamide and under light sedation with 5 µg/kg medetomidine (Sedator, Dechra Veterinary Products AB, Upplands Väsby, Sweden) and 50 µg/kg butorphanol (Dolorex, Intervet AB, Stockholm, Sweden). The cornea was kept moist using artificial tears throughout the procedure. Total retinal thickness in GR02 was measured as previously described [25], and compared to data from an unaffected 5-year-old female Labrador retriever (LR01) and a 7-year-old female beagle (BE01).

We recorded a bilateral, full-field ERG in GR02 under general anaesthesia and compared to data from the unaffected LR01. Sedation with intramuscular acepromazine 0.03 mg/kg (Plegicil vet., Pharmaxim Sweden AB, Helsingborg, Sweden) was followed by induction with propofol 10 mg/kg, intravenously (Propovet, Orion Pharma Animal Health AB, Danderyd, Sweden). After intubation, inhalation anaesthesia was maintained with isoflurane (Isoflo vet., Orion Pharma Animal Health AB). Corneal electrodes (ERG-JET, Cephalon A/S, Aalborg, Denmark) were used with isotonic eye drops (Comfort Shield, i.com medical GmbH, Munich, Germany) as a coupling agent. Gold-plated, cutaneous electrodes served as ground and reference electrodes (Grass, Natus Neurology Inc. Middleton, WI, USA) at the vertex and approximately 3 cm caudal to the lateral canthi, respectively. Light stimulation, calibration of lights, and processing of signals were performed as previously described [26] and the ECVO protocol for canine clinical ERGs was followed [27].

2.3 Clinical andrological examination and semen analysis

Semen from the affected male (GR01, age 6 years and 1 month), was collected using digital manipulation and with a bitch in estrus present. The sperm concentration was measured using a Bürker chamber. Sperm morphology was evaluated using standard procedures in wet preparations of semen fixed in buffered formalin and in air-dried smears stained with carbolfuchsin–eosin. Due to a very low sperm concentration and volume, only 50 spermatozoa were examined in the wet preparation, under a phase-contrast microscope at 1000X magnification. All abnormalities on any given spermatozoon were counted and the overall frequencies were classified according to a system developed by Bane (1961) [28]. For a more detailed examination of the sperm heads, 100 spermatozoa were evaluated in a smear under a light microscope at 1000X magnification. Presence of spermatogenic cells was recorded in smears stained in accordance with standard well-established methodology. The head morphologies were classified as pear-shaped, narrow at the base, abnormal contour, undeveloped, loose and abnormal, narrow, and variable size.

2.4 Echocardiography and electrocardiographic (ECG) examinations

For the echocardiographic examinations of the sib-pair (GR01 and GR02; at an age of 6 years and 1 month), the dogs were placed in right and then left lateral recumbency on an ultrasound examination table. The echocardiographic evaluation was conducted by use of an ultrasonographic unit (EPIQ 7G, Philips Ultrasound, Bothell, WA) equipped with a 5-1 matrix transducer and ECG monitoring. The heart was examined and subjectively assessed in standard right- and left-sided views [29]. Blood flow over heart valves was interrogated using color mode Doppler echocardiography and measured using spectral Doppler echocardiography. Left ventricular dimensions were measured using M-mode echocardiography in the right parasternal short axis view at the level of the papillary muscles. The left atrial diameter was measured in the right parasternal short axis view at the level of

the aortic valve. Left ventricular dimensions were compared to published weight-based normal reference ranges [30] and left atrial diameter was indexed to the aortic diameter as previously described [31].

2.5 Histopathological Examinations

Tissue samples from the affected siblings GR01 and GR02 (**Table S3**), as well as a retinal sample from an unaffected 3-year old Rottweiler (RW01), were fixed in 10% neutral buffered formalin for >24 hours, paraffin wax embedded, sectioned at 4 μ m and stained with hematoxylin and eosin (HE). In addition, kidney sections were also stained with periodic acid-Schiff (PAS). All sections were evaluated using light microscopy.

2.6 Total RNA extraction

The retinal tissue sample from the affected female GR02 was collected directly in TRIzol Reagent (Invitrogen, Thermo Fisher Scientific, Carlsbad, CA) for immediate RNA extraction. Retinal samples from three unaffected dogs, a beagle (BE02), a Labrador retriever (LR02), and a German shepherd (GS01), were preserved in RNAlater (SigmaAldrich, Saint Louis, MO) directly after euthanasia. The samples were then washed with 1X PBS and between 50 to 100 mg of tissue was used for extraction. The samples from GR02, BE02, and GS01 were then homogenized in TRIzol Reagent with Precellys homogenizer (Bertin Instruments, Montigny-le-Bretonneux, France) and total RNA was extracted following the manufacturer's instructions (Pub. No. MAN0001271, Rev. B.0.). Total RNA from LR02 was extracted with RNeasy mini kit (Qiagen, Hilden, Germany) according to the manufacturer's instructions. RNA concentration was measured using Qubit RNA BR Assay kit (Life Technologies, Thermo Fisher Scientific). RNA integrity and quality were inspected with Agilent TapeStation 4150 with an Agilent RNA ScreenTape (Agilent Technologies, Santa Clara, CA). PolyA-selection was carried out utilizing Dynabeads mRNA Purification Kit (Invitrogen), applying the manufacturer-provided protocol.

2.7 Long-read cDNA sequencing with Oxford Nanopore sequencing technology (ONT)

Oxford Nanopore long-read cDNA sequencing libraries for the polyA-selected RNA of the canine retina from the affected GR02 as well as unaffected BE02 and GS01 were prepared using the Direct cDNA Sequencing kit (SQK-DCS109) following the manufacturer's instructions (Protocol version DCS_9090_v109_revC_04Feb2019; updated May 02, 2019). The input material for each library was 100 ng of polyA-selected RNA. The prepared libraries were sequenced on a MinION sequencer using R9.4.1 flow-cells and MinKNOW (v.19.06.7) software. The resulting raw fast5 files were basecalled using Guppy version 3.1.5+781ed57 with the --trim_strategy dna flag. The quality control for each run was performed using an R markdown script developed by ONT (Nanopore_SumStatQC_Tutorial.Rmd). To characterize the retinal *TTC8* transcripts, quality passed reads (quality score >7) were mapped to the canine reference genome sequence CanFam3.1 using MiniMap2 (v.2.16) with -ax splice parameter (Li, 2018). A reference-guided assembly of the transcriptome was produced using StringTie2 (v.2.1.1) with default settings for long-reads (-L) [32], with Ensembl annotation build 100 (CanFam3.1). The assembled transcripts were compared to the raw sequence data using The Integrative Genomics Viewer (IGV) [33, 34]. Transcripts with less than 20X coverage were discarded. To quantify the expression levels, quality passed reads (quality score >7) were mapped to the canine reference transcriptome consisting of protein coding gene sequences and non-coding RNA sequences from Ensembl build 100 (CanFam3.1) using Minimap2 (v2.16) with the settings -ax map-ont -N 100 [35]. The transcript counts were produced using Salmon (v.1.1.0) in aligned based mode and --libType A for automatic detection of library type [36]. The results for each transcript expressed as transcripts per million (TPM) were summarized to produce gene level TPM values. We then analyzed the expression levels of genes considered to be expressed in a cell-specific manner (retinal marker genes) [37-57]. The complete list of marker genes and their respective references can be found in **Table S4**.

2.8 Quantitative RT-qPCR

cDNA was synthesized using RNA prepared from retinal samples of the affected female (GR02) and three unaffected dogs (BE02, LR02, and GS01) using RT² First Strand kit (Qiagen) with random hexamers provided in the kit. cDNA concentration was measured using Qubit ssDNA Assay kit (Life Technologies). To amplify the target and the reference genes, custom primers were designed using the software Primer3 [58, 59] (**Table S5**). The cDNA fragments encoding regions of interest were amplified using RT² SYBR Green ROX qPCR Mastermix (Qiagen) on a StepOnePlus Real-Time PCR system (Applied Biosystems, Thermo Fisher Scientific), according to the manufacturer's instructions. Target gene expression was normalized to expression of *GAPDH* as well as *ACTB* reference genes, and shown relative to a control sample (BE02) ($\Delta\Delta\text{CT}$ method). The results were confirmed in two independent experiments.

2.9 Fluorescence histochemistry

Retina from the affected female (GR02) and an unaffected 10-year-old male German spaniel (GSP01) were analyzed by means of fluorescence histochemistry. The lens and anterior segment were removed and the vitreous punctured before the eye cups were fixed in 4% PFA in 1x PBS for 15 min on ice, washed in 1x PBS for 10 min on ice, and cryoprotected in 30% sucrose in 1x PBS at 4°C until saturated. The eye cups were embedded in Neg-50TM frozen section medium (Thermo Scientific) and 10 μm sections were collected on Superfrost Plus slides (J1800AMNZ, Menzel-Gläser, Thermo Fisher Scientific). Sections were re-hydrated in 1x PBS for 10 min, incubated in blocking solution (1% donkey serum, 0.02% thimerosal, and 0.1% Triton X-100 in 1x PBS) for 30 min at room temperature, and incubated in blocking solution containing Alexa FluorTM 488-conjugated PNA (1:400, L21409, Invitrogen) and a rhodopsin primary antibody (1:5000, NBP2-25160, Novus Biologicals) overnight at 4°C. The sections were then washed in 1x PBS, 3 x 5 min, incubated in Alexa 568 secondary antibody (1:2000, A10037, Invitrogen, Thermo Fisher Scientific) for at least 2 hours at room temperature, washed in 1x PBS, 3 x 5 min, and the slides mounted using ProLongTM Gold Antifade Mountant with DAPI (P36931, Molecular Probes, Thermo Fisher Scientific). Images were captured using a Zeiss Imager.Z2 microscope equipped with an AxioCam 512 mono camera.

3. Results

3.1 Description of primary and secondary Bardet Biedl syndrome characteristics

To investigate if the dogs exhibit other BBS-related problems, we interviewed the owners of ten affected dogs. Two of the dogs were also part of the 2014 study [1], and we based the interviews on the questionnaire developed by Downs et al. (2014). Among the ten affected dogs, four were reported to exhibit a minimum of four characteristics matching human primary BBS-signs (**Table S1**). The remaining dogs displayed three (2 dogs) and two (3 dogs) primary signs respectively, and for one dog, PRA was the only reported primary characteristic. All of the dogs had been diagnosed with PRA, and the average age of diagnosis was 4 years and 8 months. None of the dogs were reported to have polydactyly or any other malformations of the paws, but obesity or polyphagia, renal problems, cognitive dysfunction, irregular estrous cycles, and decreased libido in males were among the reported primary signs. Many dogs were described to have a short stature relative to the standard for the breed. Partial or complete loss of the sense of smell (anosmia), worsening with age, was noticed by most of the owners (**Table S1**). Half of the individuals were also diagnosed with cataracts. At the time of this study, seven of these dogs were no longer alive. The oldest dog was reported to have died in his sleep at 10 years of age, while the other dogs had been euthanized at an average age of 7.5 years. Among the dogs in the questionnaires was the BBS-affected sib-pair (GR01 and GR02), which were further investigated in this study.

3.2. Ophthalmic examinations of the affected sib-pair

The male dog GR01 was initially diagnosed with PRA at the age of 4 years and 3 months, after which he and his female littermate GR02 were genotyped and found to be homozygous for the *TTC8^{delA}* allele and subsequently recruited for this study. The two dogs were then examined ophthalmologically on three occasions; at the age of 4.5 and 5.5 years, and finally at the age of 6 years and 1 month. At the first examination, both dogs had mildly dilated pupils in room light. Pupillary light reflexes and menace responses were considered normal, but the dazzle reflex was mildly impaired in both eyes (oculi uterque, OU). The results of the cotton ball test in room light were unremarkable for both dogs, whereas the female detected approximately 50% and the male only between 10-20% of the cotton balls under dim light conditions. On indirect ophthalmoscopy, generalized abnormal tapetal reflection going from hypo- via normo- to hyperreflection (in the male) was seen when the indirect ophthalmoscopy lens was tilted back and forth. Furthermore, retinal vascular attenuation and pigment clumping in the non-tapetal fundus were observed. Compared to the female dog, the male showed signs of more advanced retinal degeneration. Findings were symmetrical between eyes. In addition to the abnormal retinal appearance, equatorial and anterior cortical cataracts were seen in the eyes of both individuals. The male had multiple, pigmented iridociliary cysts mainly emerging through the nasal portion of the pupils (OU), but free-floating and collapsed cysts were also seen in the anterior chambers. Intraocular pressures (IOP) were normal (OU) in both dogs.

To further investigate the retinal phenotype, we performed cSLO and OCT on the affected female (GR02). Reduced fundus autofluorescence (FAF) in the entire tapetal fundus was seen on cSLO (**Figure 1a**), whereas the non-tapetal fundus appeared slightly hyperreflective indicating accumulation of lipofuscin in the degenerating retina. Retinal vascular attenuation in the affected fundus was evident, as well as islets with bright tapetal hyperreflection (**Figure 1b**), compared to the unaffected dog (**Figure 1c and d**).

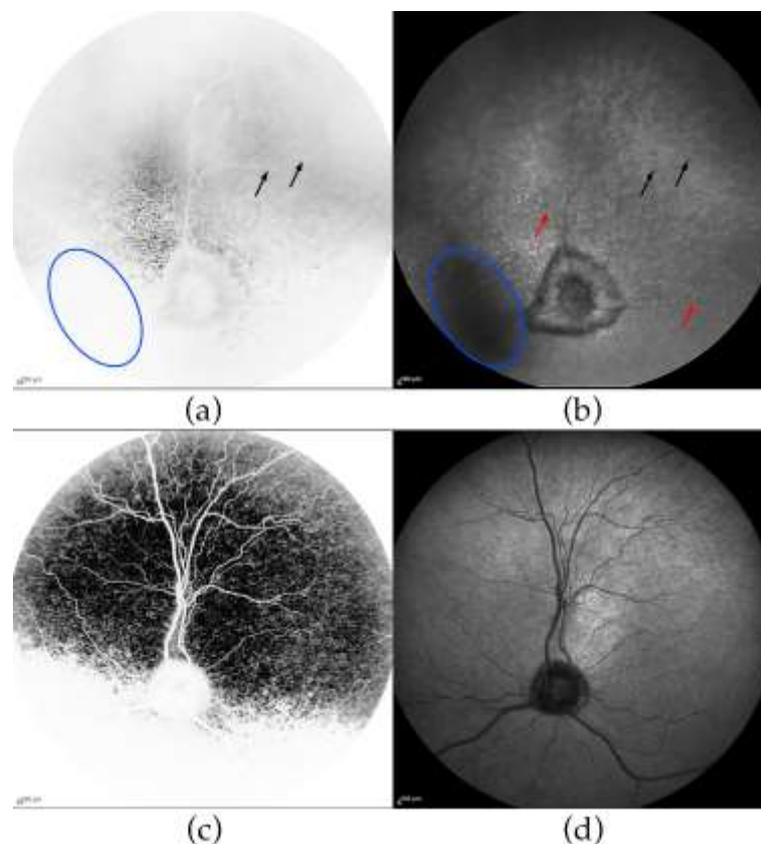

Figure 1. Fundus autofluorescence (FAF) and infrared confocal scanning laser ophthalmoscopy (IR-cSLO). cSLO – FAF- and IR-cSLOs of the left eye of GR02 (panels **a** and **b**, respectively) and age-matched, unaffected Labrador retriever LR01 (panels **c** and **d**, respectively). Both FAF-images are

inverted and hence, the tapetal reflection in GR02 (a) is remarkably faint. Detection of FAF in the tapetal fundus is difficult because of the normal, bright reflection from the tapetum lucidum. Black arrows indicate areas with bright reflection in the tapetal fundus on FAF (a), but hyporeflection on IR (b), which is suggestive of lipofuscin accumulation. The slight hyperreflection (the grey shade below the optic nerve head in the inverted image) (a) in the non-tapetal area autofluorescence indicates storage of lipofuscin. The IR-image (b) shows the large, myelinated optic nerve head often seen in the golden retriever breed, but very attenuated retinal vessels (red arrows) and islets of hyperreflectivity. Cast shadows in the cSLOs from GR02 are caused by the cataracts present in this dog (one shadowed area indicated by the blue oval).

OCT showed considerable retinal thinning (Figure 2a) compared to two unaffected dogs (LR01 and BE01). Mainly the outer retinal layers were reduced in thickness and outer retinal landmarks, such as the external limiting membrane (ELM), ellipsoid zone (EZ), and interdigitation zone (IZ), could not easily be identified in the affected dog (Figure 2b). The inner nuclear layer (INL) was thin and often fragmented, making the segmentation of the outer plexiform layer (OPL) and inner plexiform layer (IPL) difficult. In the ventral (inferior) non-tapetal fundus, retinal thickness was also reduced, but more irregular, giving a patchier appearance. Again, segmentation of the outer retinal layer on the OCT image was difficult and a distinct ONL occasionally missing. Both fragmentation and thickening of the RPE was observed (Figure 2c). The cataracts in the male (GR01) hindered the cSLO and OCT examinations.

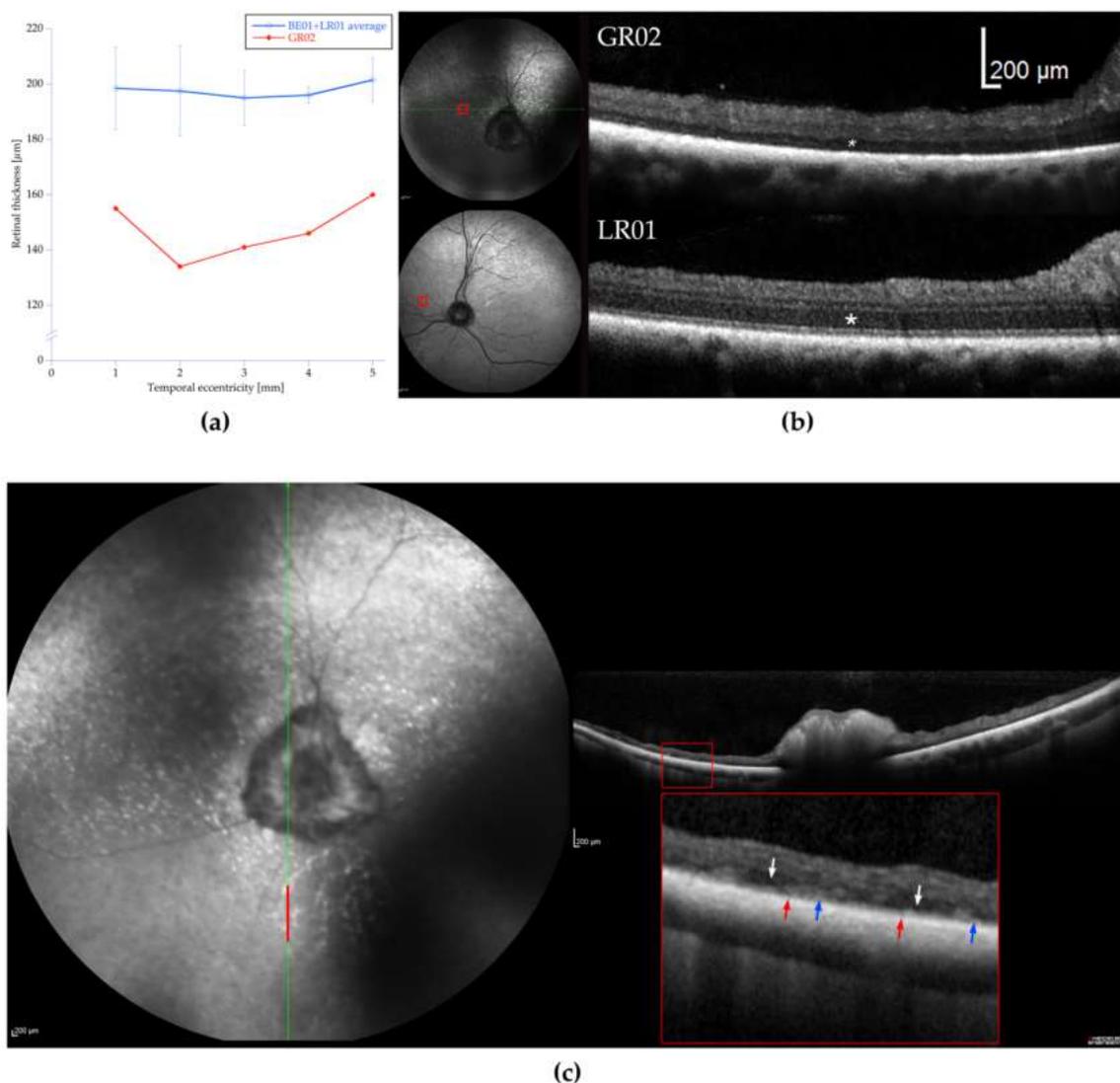

Figure 2. Retinal thickness and optical coherence tomography (OCT). (a) Total retinal thickness temporally from the optic nerve head (ONH) towards the periphery of the retina is reduced in the affected dog (GR02) compared to the thickness observed in an unaffected Labrador retriever (LR01) and a Beagle (BE01). (b) OCTs from the nasal part of the fundus (red rectangles) from the affected dog (GR02, top) and the unaffected dog (LR01, bottom) showing both the marked thinning of the outer nuclear layer (ONL) (asterisk) and less distinct segmentation of retinal layers in the affected dog. (c) Appearance of the retina in the non-tapetal, ventral fundus of GR02. The vertical red bar in the cSLO-image shows the area outlined by the red rectangle on the OCT photograph, which is then magnified below (the area inside the large red rectangle). Cast shadows on the cSLO-image were caused by cataracts. The thinned retina is more variable in thickness than in the tapetal fundus dorsal to the ONH. The RPE is occasionally fragmented (red arrows) or appears thickened (blue arrows). The segmentation of the outer retina is difficult and dark areas probably representing clusters of nuclei in the ONL are seen occasionally (white arrows).

Flash-electroretinography (FERG) was performed in the female, but not in the male because of the ophthalmoscopic signs of more advanced retinal degeneration. In the female, rod responses were non-detectable throughout the 20-minute dark adaptation. Neither was the a-wave of the mixed, dark-adapted rod-cone response discernible and the b-wave had profoundly subnormal amplitude and was dominated by the early, mainly cone-driven part. The light-adapted cone-driven transient b-wave was relatively better preserved, but biphasic with a late, second peak, whereas the a-wave was essentially missing. The cone flicker response was more abnormal, as the cone-driven responses were unable to follow the 30 Hz stimuli (**Figure 3**).

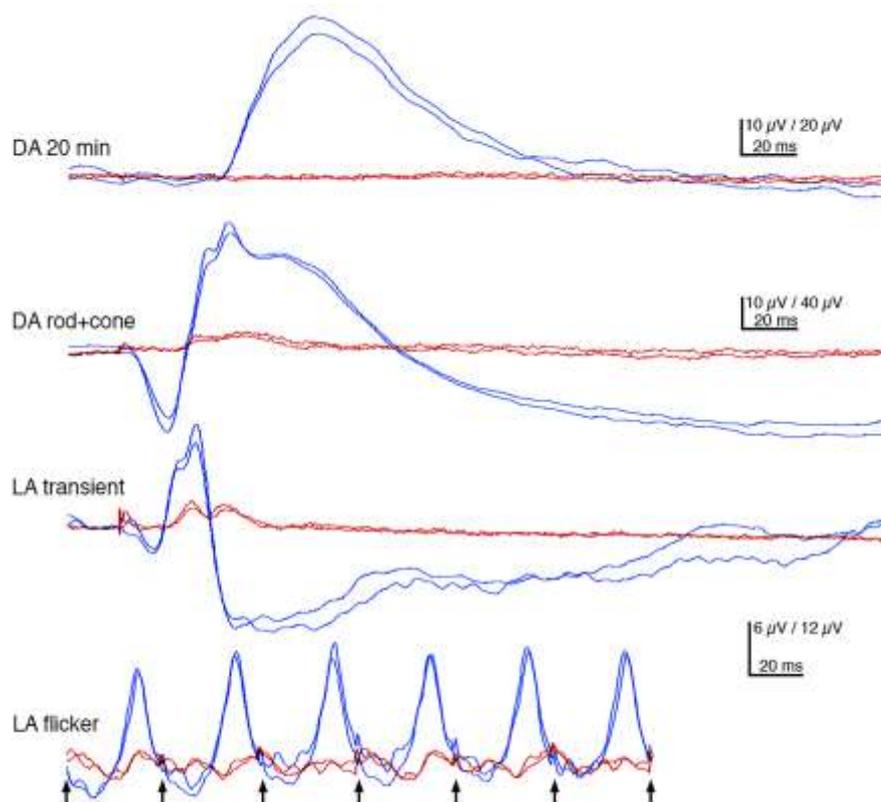

Figure 3. Flash-electroretinographs. Both dark-adapted (DA) and light-adapted (LA) responses of the FERG had subnormal amplitudes in the unaffected golden retriever (GR02) (red tracings) compared to the unaffected Labrador retriever (LR01) (blue tracings). Rod responses were essentially non-detectable and even the dark-adapted responses to the bright rod-cone stimulus seem to be mainly cone-driven. Light-adapted cone transients lacked a-wave and had a biphasic waveform. When a 30 Hz stimulus was employed, the cone responses of GR02 came out of sync and were not time-locked

to the individual stimuli. Calibrations show the time base and the different amplitude scales for GR02 and LR01.

The siblings were re-examined 11 months later at the age of 5.5 years. Pupils were now moderately to widely dilated in both dogs, pupillary light reflexes sluggish and incomplete, and dazzle reflexes impaired. The male dog showed poor menace responses and did not respond to falling cotton balls regardless of lighting, but did occasionally follow hand movements at 30 cm in bright light. Vision was less impaired in the female; menace responses were retained and approximately 50% of the falling cotton balls were perceived in room light, whereas no cotton balls were detected in dim light. Ophthalmoscopy showed generalized tapetal hyperreflexion in both dogs with a brighter hyperreflexion in the male than in the female. Retinal vascular attenuation was now moderate to advanced and the optic nerve heads appeared pale. In the non-tapetal area, pigment clumping was observed, as on the previous examination. Cataractous changes had progressed in both dogs and were seen in both the anterior and posterior cortices of both eyes, as well as in the equatorial region. Iridociliary cysts were still present in the male and his eyes were normotensive.

Both dogs were examined a third time at the age of 6 years and 1 month. At this time, the male was severely visually impaired both under daylight and dim light conditions, and had developed bilateral mature-hypermature total cataracts. In addition, the dog showed both intact and ruptured iridociliary cysts bilaterally (**Figure 4a**) and had normal IOP. However, the ocular fundi could not be examined *in vivo* because of the cataracts. *Post-mortem* gross examination of the fundi revealed bright hyper-reflectance centrally and faint colors more peripherally in the tapetal area (**Figure 4b**). The network of retinal blood vessels was severely attenuated (even to be *post-mortem*) and difficult to follow towards the periphery (**Figure 4b**). The pupils of the female dog (GR02) were dilated in room light conditions, the pupillary light reflexes (PLRs) were sluggish and incomplete, dazzle reflexes were poor, and menace responses were present in room light, but not in dim light conditions. The female was unable to detect falling cotton balls regardless of lighting. The cataractous changes had progressed (OU), particularly in the posterior than in the anterior cortex, and the tapetal hyperreflectivity and retinal vascular attenuation could now only be seen like through a haze.

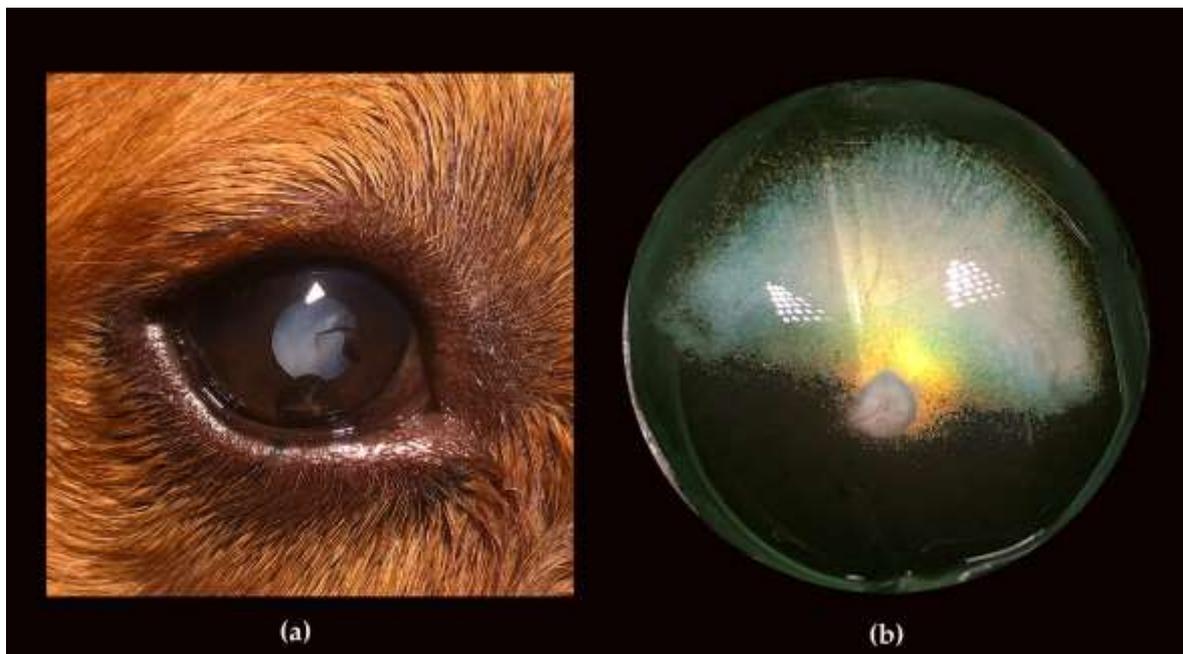

Figure 4. Iridociliary cysts and fundus imaging of the affected male (GR01). (a) Iridociliary cysts both at the posterior side of the iris and free-floating in the anterior chamber were seen in both eyes of the affected male (GR01). Pigment and remnants of ruptured cysts were seen on the anterior capsules of the cataractous lenses. (b) The eyecup of the affected male (GR01), *post-mortem*. Bright tapetal

hyperreflection is seen close to the optic nerve head (ONH), whereas the rest of the tapetum is faintly colored. The retinal vessels, including the larger venules, are almost impossible to follow.

3.3 Andrological examination

The testes of the affected male dog GR01 were both palpable in the scrotum and found to be smaller than normal for the age and breed. An ejaculate of a very small volume (<0.5 mL), and light grey in color, was obtained. The sperm concentration was $15 \times 10^6/\text{mL}$ and motility was <5%. The total sperm count could not be calculated exactly, but was estimated to be $<7 \times 10^6/\text{mL}$. There was a high proportion of spermatozoa with abnormalities, and less than 1% were considered morphologically normal. Midpiece defects were predominant (82% of spermatozoa), consisting of “Dag defect” [60], with strong folding, coiling, and fracture of the distal part of the midpiece, and “tail stump defect”, where, in place of normal tails, short “stumps” were found. Other defects were coiled tails (12%), and double bent tails (6%), as well as proximal droplets (12%), acrosome defects (4%), and nuclear pouches (20%). Head defects were detected in 36% of the spermatozoa, the most common being pear shaped (11% of spermatozoa), variable size (10%), and loose abnormal heads (7%). In addition, a large number of spermatogenic cells, inflammatory cells, and epithelial cells, as well as necrotic cells of varying sizes, were present (**Figure 5a**).

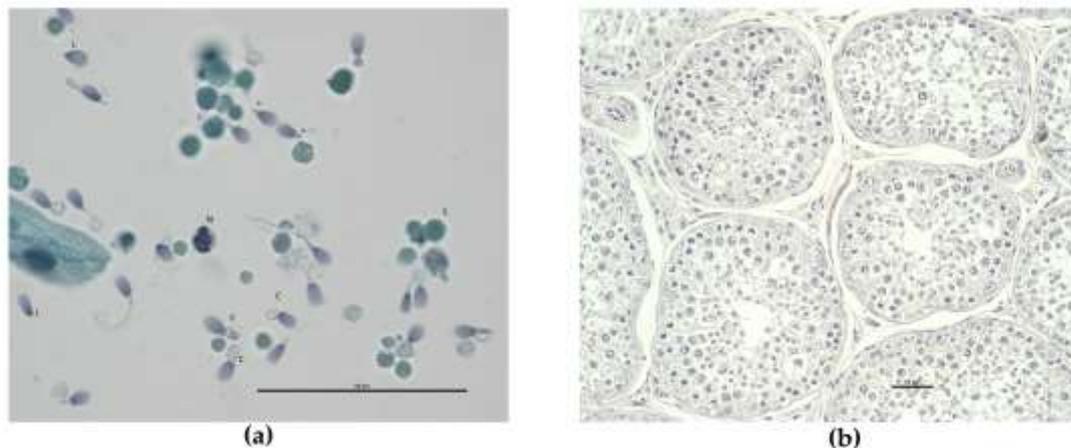

Figure 5. Light microscopy analysis of sperm and seminiferous tubules from the affected male (GR01). (a) Papanicolaou staining of semen showing several abnormal spermatozoa. Different tail defects are evident, including coiled tails (C), tail stumps (*) and loose heads (L). S: spermatogenic cell, N: neutrophil leukocyte. (b) Tubuli seminiferi in testis stained with hematoxylin and eosin, showing mainly early stages of spermatogenesis and few elongated spermatids (ES).

3.4 Cardiac examination

Both dogs (GR01 and GR02) presented normal respiratory sinus arrhythmia at a normal heart rate (between 80-90 BPM). Echocardiography showed normal cardiac morphology, dimensions, and motion in both dogs. Minimal regurgitation over the mitral valve was detected in both dogs, but valve morphology appeared normal. None of the dogs manifested *situs inversus*.

3.5 Necropsy findings

To further investigate clinical features associated with BBS, a thorough necropsy was conducted on both affected dogs. The body condition score (BCS) of the male (GR01) was estimated to be 9/9, consistent with obesity [61] in gross examination of the male, an abnormal head shape with a broadened muzzle and flat forehead was perceived, as was a low withers height. Furthermore, there was gingival hyperplasia and moderately increased interdental spaces (diastema) in both lower and

upper jaw. The testicles were also seemingly small for the dog's breed and age. Gross examination of the kidneys revealed suspected chronic infarcts bilaterally, with the most marked changes in the right kidney (**Table S3**). Mild myxomatous valvular degeneration was seen in the heart of the affected male. Body condition score (BCS) of the female (GR02) was assessed to be 7/9, consistent with heavy [61]. The interdental spaces were also moderately increased. The kidneys showed signs of mild chronic glomerulonephritis bilaterally (**Table S3**).

3.6 Histopathology findings

Next, we examined the histopathology of tissue samples collected during the necropsy. Abnormal changes were observed in the retina, kidney, and testis. The majority of the retina from the male (GR01) exhibited severe retinal thinning with complete loss of normal architecture with most pronounced degenerative changes in the non-tapetal fundus. Compared to a normal retina (**Figure S1a**), the ONL of the affected male GR01 was severely affected in the tapetal fundus and completely missing in the non-tapetal fundus (**Figure S1b-c**).

Histopathological examination of the testicles revealed only few (or no) late spermatids in the tubuli seminiferi (**Figure 5b**). A reduced number of spermatocytes was also observed. Microscopically, sections from the lesions in the right kidney of the male (GR01) corresponded to segmental areas of fibrosis, infiltrated by a moderate number of lymphocytes and plasma cells, extending from cortex to medulla (**Figure 6a-b**). In the fibrotic tissue, there were some degenerated glomeruli and lack of tubular structures. Furthermore, a disarray of occasional small glomeruli with peripheral nuclei and inapparent capillaries (fetal glomeruli), as well as atypical tubular structures outlined by pseudostratified cuboidal epithelium with large, basophilic, plump cells, were seen. No cellular atypia or mitotic activity were evident. Occasional dilated tubular structures were seen (**Figure 6b**). No chronic infarcts were confirmed histologically in the left kidney. On microscopic examination of the kidneys from the female (GR02), changes consistent with mild chronic glomerulonephritis was evident (data not shown).

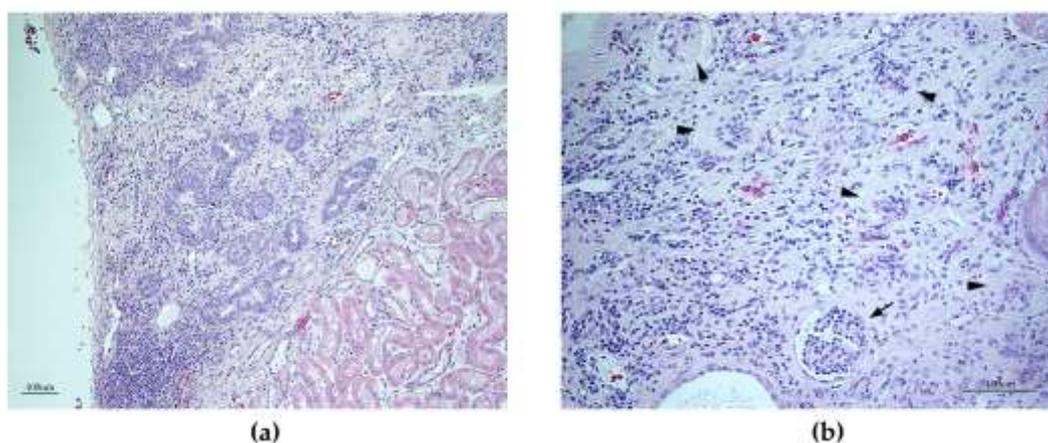

Figure 6. Renal histopathology of the affected male dog (GR01). Light microscopy of the right kidney stained with hematoxylin and eosin, showing a segmental area of fibrosis, (a) infiltrated by lymphocytes and plasma cells, extending from cortex, with the presence of a disarray of atypical tubular structures, and (b) with occasional small glomeruli with peripheral nuclei and inapparent capillaries (fetal glomeruli, marked with an arrow). Furthermore, multiple degenerated glomeruli are seen (arrowheads).

3.7 Characterization of canine *TTC8* transcripts in the retina

To comprehensively characterize the different *TTC8* transcripts expressed in the canine retina and to investigate the effect of the 1 bp deletion (*TTC8*^{delA}) in an affected dog, we performed full-length cDNA sequencing of the neural retina from the female (GR02), as well as of two 12-year-old unaffected female dogs, a beagle (BE02) and a German shepherd (GS01), using Oxford Nanopore

Technologies (ONT) for long-read sequencing. This produced 3.6M reads and 5.86 Gb of quality passed DNA sequence for GR02, 7.8M reads and 10.68 Gb for BE02, as well as 7.6M reads and 7.06 Gb for GS01 (**Table 1**).

Table 1 Full-length cDNA sequencing (ONT)

Dog	Reads produced	Bases called*	Quality passed reads	Quality passed bases*	Mean read length (bp)	N50 (bp)	Mean read quality
GR02	4,895,849	6.78	3,577,000 (73.1%)	5.86 (86.3%)	1637	2277	10.1
BE01	10,284,735	12.36	7,819,514 (76%)	10.68 (86.4%)	1365	1756	10.6
GS01	11,717,598	9.01	7,629,750 (65.1%)	7.06 (78.4%)	926	1135	9.5

*Gb of DNA sequence.

The cDNA sequence data was assembled into transcripts using reference-guided assembly. The predicted transcripts of the *TTC8* gene were then manually curated with the raw sequence data. We could not assemble any full-length *TTC8* transcripts from the sample of the affected dog (GR02) due to lack of read coverage over to the *TTC8* locus. In contrast, sequence data from the unaffected dogs (BE02 and GS01) suggested transcription of three different retinal isoforms at the *TTC8* gene, here denoted tr1, tr2, and tr3 (**Figure 7a**). Fourteen exons were detected in tr1, fifteen in tr2, and sixteen in tr3, comprising 6.5%, 76.1%, and 17.4% of the *TTC8* transcripts, respectively. In tr1, exons 1b and the retinal specific exon 2a were missing. In tr2, exon 1b was absent, whereas tr3 featured both exons 1b and 2a. The comparison of the identified transcripts to existing annotations showed that the exon-intron boundaries and sequence between the first and the last exon of tr1 corresponds to the curated NCBI RefSeq transcript NM_001284469.1, tr2 corresponds to the predicted NCBI RefSeq transcript XM_003639207.4, as well as Ensembl transcript ENSCAFT00000027700.5, and tr3 corresponds to the predicted NCBI RefSeq transcript XM_014115661.2. The exon-intron boundaries of the identified transcripts show similarity to human *TTC8* transcripts (**Figure 7b**). In all three transcripts, a putative translation initiation site (TIS) was identified in exon 1 (Chr8:60,061,732) containing an AUG start codon with an adjacent optimal (GCCRCCAUGG) Kozak consensus sequence (**Figure 7a**) [62, 63]. Using the TIS, tr1 and tr2 have an open reading frame extending to the last exon, encoding for 505 and 515 aa protein products, respectively. However, in tr3, the TIS would lead to a termination codon two exons downstream of exon 1, producing a 49 aa protein product and would lack the tetratricopeptide repeat (TPR) motifs. An alternative TIS is found at position Chr8:60,077,223 of exon 2 and, although the adjacent Kozak consensus is not optimal, it is classified as strong (NNNRNNAUGG) [63]. This alternative TIS is in-frame with the original coding sequence, and its open reading frame would produce a 455 aa protein product for all three transcripts, including the TPR motifs (**Figure 7a**). We did not observe any transcripts skipping exon 7 where the deletion Chr8:60,090,185^{delA} is located, nor any exons downstream the deletion.

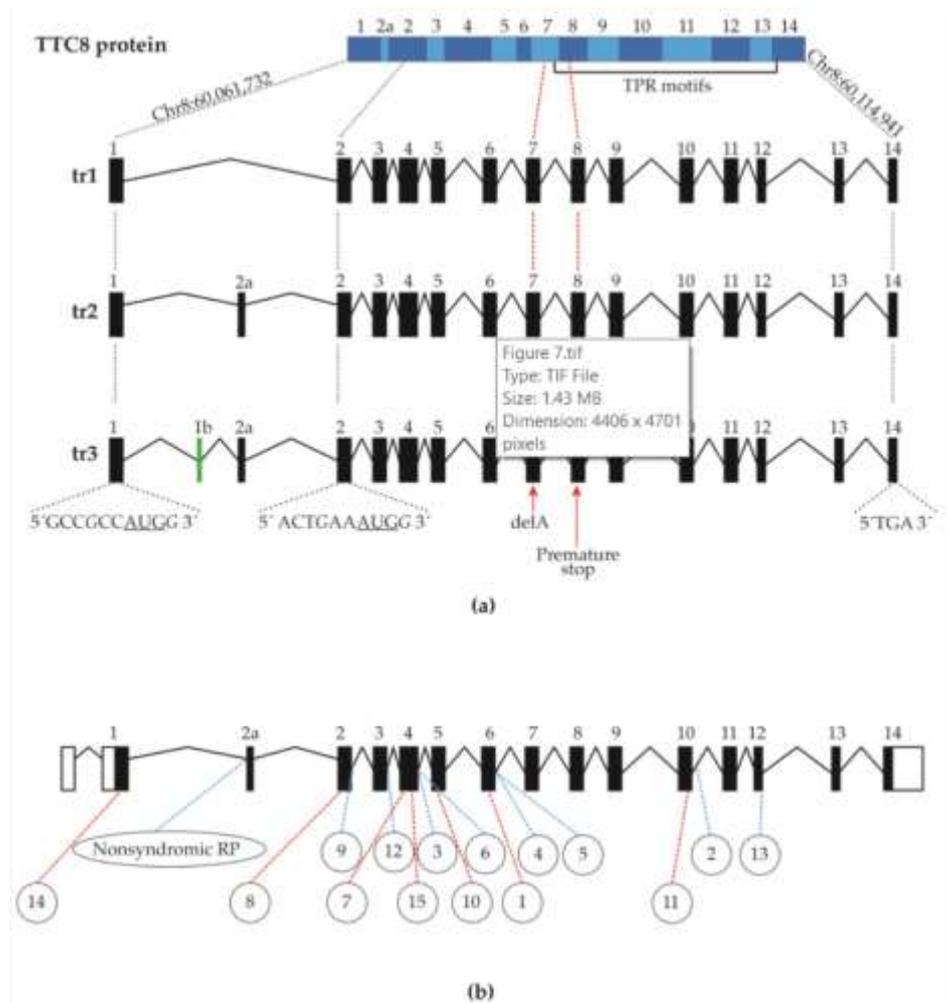

Figure 7. Retinal isoforms of canine the *TTC8* gene and human variants associated with BBS. (a) Identified transcripts of the canine *TTC8* gene and their putative protein products. The 1 bp deletion of adenine in exon 7 leads to premature stop codon in exon 8 and truncated protein product lacking the TPR motifs. Full-length protein product including the TPR motifs. Transcript 1 consists of exons 1-14 and likely encodes a protein product of 505 amino acid residues. Transcript 2 includes the retinal specific exon 2a and is the most abundant transcript in the dataset, likely coding for a 515 amino acid residue protein product including all exons. In addition to exon 2a, transcript 3 also includes a 22nt long exon 1b, which changes the reading frame and would lead to stop codon in the exon 2a if the translation initiation site (TIS) in exon 1 was used. The alternative TIS in exon 2 would lead to a 455 amino acid residue protein product including exons 2-14 in all three transcripts. (b) An overview of known human *TTC8* (ENST00000345383.9) coding variants (red dashed line) and splice-site variants (yellow dashed line), see **Table S6**. The positions of the human mutations are based on the reported positions in the original publications, and the exon numbering may therefore differ from the positions in the presented transcript. tr1: transcript 1, tr2: transcript 2, tr3: transcript 3, TPR: tetratricopeptide repeat.

Next, we compared *TTC8* gene expression levels of the unaffected BE02 and GS01 with the *TTC8* levels of the affected GR02 with 1 bp deletion in the exon 7 (**Figure 8**). We first estimated the transcript abundance for each annotated gene with Salmon (v.1.1.0) [36] using canine transcriptome from Ensembl build 100 and then summarized the level of transcript expression of each gene in the annotation. In BE02, the *TTC8* gene was expressed at a level of 99.8 transcripts per million (TPM) (856th most highly expressed gene), and in GS01 at a level of 60.6 TPM (859th most highly expressed gene). As suggested by the low read coverage of GR02 of *TTC8* transcripts, the expression levels were low in the affected dog, with 16.8 TPM (3625th most highly expressed gene). We then summarized

the expression levels of known marker genes for different cell types in the retina (**Table S4, Figure 8**). The expression of genes transcribed in the rod photoreceptor cells (*PDE6A*, *PDE6B*, *CNGB1*, *CNGA1*, and *GNAT1*) [39, 43, 64-66] accounted for 25-27% of the total marker gene expression (TPM) in both the unaffected dogs (**Figure 8a-b**). For the affected GR02, the expression was estimated to 0.2%, indicating that the sample only included a small fraction of rod cells compared to the unaffected dogs (**Figure 8c**). The rhodopsin gene (*RHO*), encoding for a specialized G protein-coupled receptor known to be expressed exclusively in rod photoreceptors, was not included in the most recent Ensembl annotation release (build 100) used in the analysis, and therefore not included in the rod marker gene list. Similarly, the POU Class 4 Homeobox 1 (*POU4F1*), marker for retinal ganglion cells [67], was not among the genes annotated in Ensembl build 100. Both *RHO* and *POU4F1* were instead included in the quantification using reverse transcription quantitative real-time PCR (see below). The expression levels of cone photoreceptor cell markers (*ARR3*, *GUCA1C*, *PDE6C*, *PDE6H*, and *OPN1LW*) [37-43] were also lower in GR02, whereas the expression levels of macroglial cell (MG) marker genes (*RLBP1*, *SLC1A3*, *GLUL*, *CLU*, and *GFAP*) [43-46] were elevated (**Figure 8a-c**). The marker gene expression levels of the horizontal cells (HC) [47, 48], retinal ganglion cells (RGC) [49-54], RPE cells [50, 55], amacrine cells (AC) [47, 56], or bipolar cells (BC) [57] did not differ drastically between the three dogs, although the proportional expression of BC and RPE cells was higher in the affected female. The complete list of marker genes and their expression values in each sample can be found in **Table S4**.

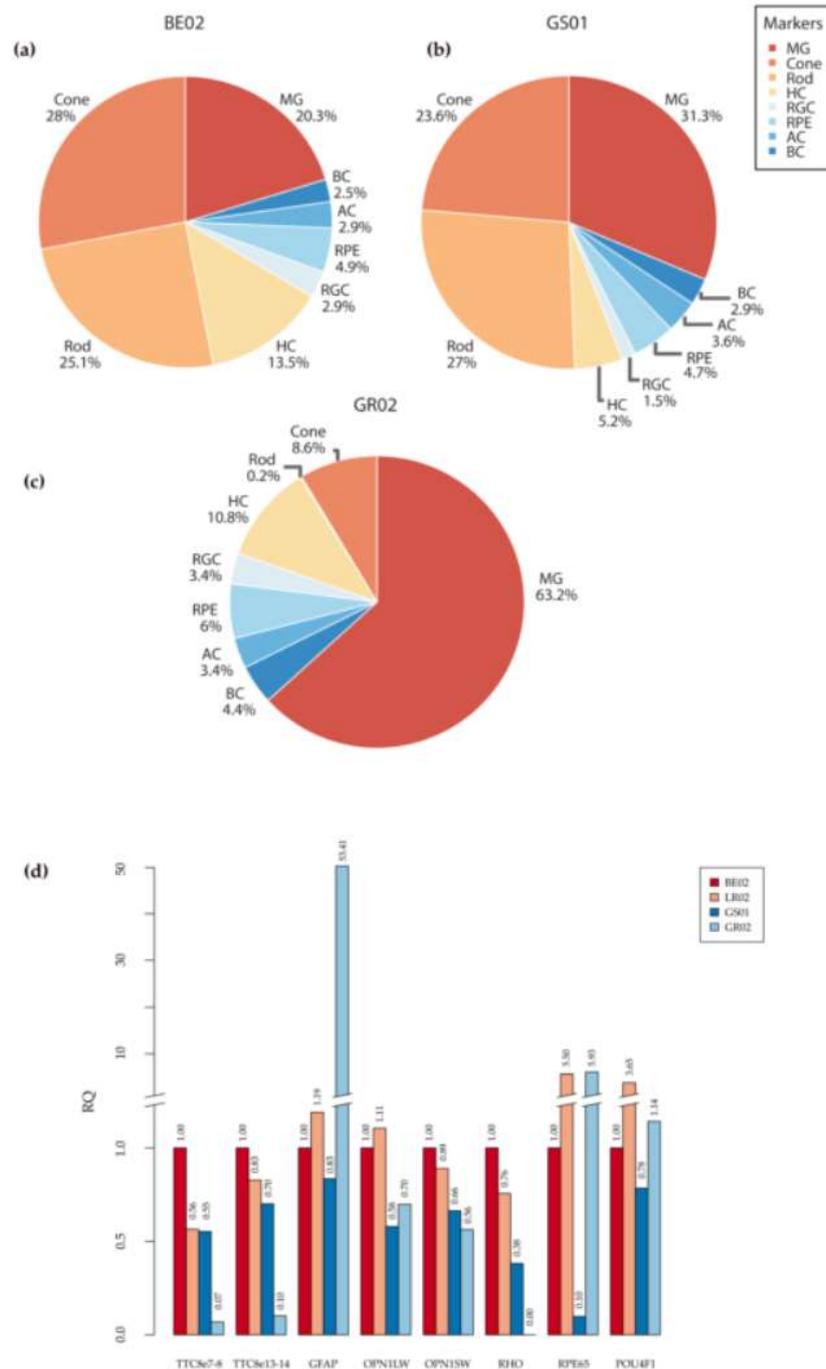

Figure 8. Expression of retinal marker genes. (a) An average expression in transcripts per million (TPM) of marker genes for each retinal cell type in the unaffected BE02 (a) and GS01 (b) dogs as well as the affected GR02 (c), based on cDNA sequencing. The expression levels of cone and rod photoreceptor cell markers were reduced, and expression of macroglial cell markers was elevated in the affected golden retriever GR02. (d) Relative mRNA expression levels by quantitative RT-qPCR in two different regions (exons 7-8 and exons 13-14) of the *TTC8* gene, *RHO* (a marker gene for rod photoreceptors), *OPN1LW* and *OPN1SW* (cone photoreceptors), *RPE65* (RPE cells), *POU4F1* (retinal ganglion cells), and *GFAP* (macroglial cells) expression in three unaffected dogs and the affected golden retriever, normalized to *GAPDH* and *ACTB* gene expression. Rod: rod photoreceptors, cone: cone photoreceptors, RGC: retinal ganglion cells, AC: amacrine cells, HC: horizontal cells, BC: bipolar cells, MG: macroglial cells, RPE: retinal pigment epithelium, GR02: affected golden retriever female, BE02: unaffected female beagle, GS01: unaffected female German shepherd.

To verify the relative differences in the expression levels of *TTC8* and retinal marker genes in the affected GR02, unaffected BE02 and GS01, as well as in an unaffected Labrador retriever (LR02; not used in the cDNA sequencing), we performed reverse transcription quantitative real-time PCR (RT-qPCR). We amplified two separate regions of the *TTC8* gene over the exons 7 to 8 and 13 to 14 (**Figure 8d**). In addition, we amplified canine long-wave (*OPN1LW*), and short-wave (*OPN1SW*) opsins expressed in cone photoreceptors, as well as, retinoid isomerohydrolase RPE65 (*RPE65*) and glial fibrillary acidic protein (*GFAP*) genes (markers for RPE and macroglia, respectively) to compare their cDNA sequencing levels to RT-qPCR. We also used *RHO* to evaluate relative rod photoreceptor levels and POU Class 4 Homeobox 1 (*POU4F1*) to evaluate retinal ganglion cells in these retinal samples. With the exception of *RPE65* expression, the RT-qPCR results reflected the cDNA sequencing quantification showing that the expression of both *TTC8* amplicons, as well as *RHO* expression, were lower in the GR02 compared to the three unaffected dogs and *GFAP* expression was higher than the unaffected dogs (**Figure 8d**).

3.8 Fluorescence histochemical analysis of the *TTC8*^{delA} retina

RT-qPCR analysis revealed low expression of markers of rod and, to a lesser extent, cone photoreceptors in the affected female (GR02; **Figure 8**), and the histopathology analysis for the affected male (GR01; **Figure S1**) and OCT analysis for the affected female (GR02; **Figure 2**) showed that both the ONL and photoreceptor layer were thinner compared to control retinas. To investigate the presence of photoreceptors in the *TTC8*^{delA} retina, we performed fluorescence histochemistry using an antibody directed against rhodopsin and fluorophore-conjugated peanut agglutinin (PNA), which binds selectively to cone photoreceptors in the retina [68]. Retinal sections from an unaffected, 10-year-old German Spaniel (GSP01) and the affected, 6-year-old female golden retriever (GR02) were analyzed (**Figure 9**). We found that the ONL and the photoreceptor layer were thinner in the GR02 retina compared to control. In the unaffected retina, both rhodopsin and PNA staining were found in the photoreceptor layer (**Figure 9a**), whilst in the affected GR02 retina, rhodopsin staining was absent and PNA labeled what appeared to be truncated cone outer segments in the photoreceptor layer (**Figure 9b**). The fluorescence data corroborate the histopathology and OCT findings.

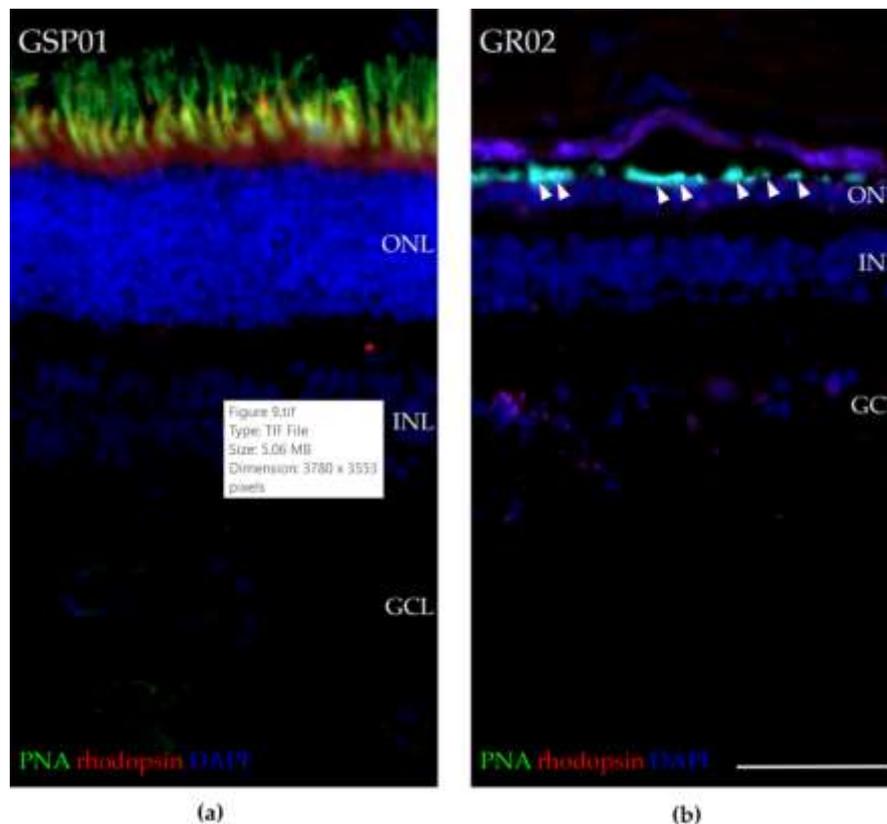

Figure 9. Fluorescence histochemistry of dog retinas for rhodopsin and cone photoreceptors. Fluorescence micrograph showing rhodopsin expression (red), Alexa™ 488-conjugated PNA (green), and DAPI (blue) in (a) a male, unaffected, 10-year-old German spaniel (GSP01) and (b) a female, affected, 6-year-old golden retriever (GR02). Note the thin ONL, lack of rhodopsin staining, and the truncated cone outer segments (exemplified with arrowheads) in the retina of the affected compared that of the unaffected dog. PNA: peanut agglutinin, ONL: outer nuclear layer, INL: inner nuclear layer, GCL: ganglion cell layer. Scale bar: 50 µm and applies to both images.

4. Discussion

When the deletion at the *TTC8* locus (*TTC8*^{delA}) in golden retrievers was discovered in 2014, there were indications that the mutation did not only lead to progressive retinal degeneration in the affected dogs, but could also cause reproductive problems, obesity, cognitive difficulties, and hyposmia or anosmia, suggesting a syndromic type of disease [1]. However, at the time, no cases were available for a thorough clinical examination apart from ophthalmoscopy, and no tissue samples could be collected. With the increasing number of genetically affected dogs detected by DNA-testing, we were able to continue the questionnaires and interviews initiated by Downs et al. The results strengthened the view that the disease in golden retrievers (generally referred to as GR_PRA2) may indeed be syndromic. In humans, mutations in the *TTC8* gene cause Bardet-Biedl syndrome (BBS) with a variable repertoire of symptoms. To diagnose BBS-patients correctly is often challenging due to the heterogeneity of the disease with symptoms that vary even between individuals within families carrying identical mutations. In addition, the symptoms overlap with other diseases, such as Laurence-Moon syndrome, which may in fact, to some extent be considered a variation of the same condition [69]. Polydactyly or similar congenital digit abnormalities can be cues in the search for a correct diagnosis. In the absence of digit malformations, the relatively early onset of retinal degeneration [6, 7], can guide clinicians towards a BBS diagnosis. Both polydactyly and retinal degeneration are primary characteristics of BBS, as well as obesity, kidney abnormalities, cognitive impairment, hypogonadism in males, and genital abnormalities in females [7]. To date, 15 mutations in the human *TTC8* gene have been reported to cause BBS [2, 17, 70-76] (Table S6; Figure 7b). These mutations include six intronic splice-site variants, as well as three exonic splice-site variants (one missense, one nonsense and one silent mutation). In addition, the identified mutations include three frameshift insertions/deletions, one complex variant, one nonsense variant, and one non-frameshift deletion in the coding sequence. Moreover, one *TTC8* splice-site variant has been associated with non-syndromic RP in humans [24]. Interestingly, one of the exonic splice-site variants (NM_144596.3: c.1347G>C; p.Gln449His) has been reported to cause both non-syndromic RP [77] and BBS [70], suggesting that the genetic background of each patient may play a significant role in the development of BBS symptoms in humans. Similar to humans, the genetic background is also likely to result in the heterogeneous clinical signs in dogs (Table S1).

The *TTC8* protein is part of the BBSome, an octameric protein complex which functions in the exit of activated G protein-coupled receptors (GPCRs) from cilia [19, 78, 79]. Thus, the underlying cause of the syndrome is malfunction of primary cilia, an organelle emanating from the cell surface of most mammalian cell types during growth arrest [80]. Primary cilia function in cell signaling during development and in homeostasis, thus explaining the multitude of organs affected in each BBS patient and the repertoire of different symptoms experienced by the patients. We compared the signs and symptoms described in the literature for 19 human BBS patients with *TTC8* mutations (Table S6, Figure 7b) with the clinical and morphological signs of the affected dogs included in the present study. Like the dog patients, all 19 human patients in the literature suffered from retinal degeneration. However, unlike the dogs, all human patients were reported to have polydactyly. Hypogonadism was common for male patients, and obesity and cognitive impairment or speech impediment were reported for 16 and 14 of the 19 patients, respectively. Renal anomalies were noted in 5/19 BBS patients. Among the commonly reported secondary BBS characteristics for these 19 patients were developmental delay and brachycephaly, both reported for 8/19 patients. Similar to the

two golden retriever siblings in this study, dental anomalies were reported for one human patient with a *TTC8* splice-site mutation [76] and for 27% of the BBS patients in general [7].

All the dogs in this study were diagnosed with PRA initially causing visual problems in dim light, later also under daylight conditions and eventually causing blindness. This is in line with syndromic BBS in human patients where retinitis pigmentosa (RP; usually considered as a human analogue of PRA) is the most frequently observed clinical sign, diagnosed in about 93% of the patients with approximately three out of four becoming legally blind by the second to third decade of life [6, 7]. The majority of BBS-patients are diagnosed with RP that is characterized by a rod-cone loss [81] although, in some patients, cone-rod dystrophy has been observed [82]. FERGs from the middle-aged female dog (GR02) showed bilateral loss of rod function as well as profoundly subnormal and delayed cone-amplitudes, supporting a diffuse rod-cone degeneration (**Figure 3**). This is similar to human patients with mutations in the *TTC8* gene, where both syndromic (BBS) and non-syndromic RP with loss of rod and cone function has been reported [24, 72, 77]. Early in the course of the disease, human BBS patients may have cone flicker responses with marked delays and near normal amplitudes that deteriorate over time [83]. *Ttc8*-knockout mouse models show both reduced rod and cone ERGs at an early age [84].

We were able to investigate the retina of the affected female using OCT, and considerable outer retinal thinning was observed at the age of 4.5 years (**Figure 2**). The abnormal appearance and thinning of the INL was judged as secondary to the photoreceptor degeneration. OCT-scans from the ventral (inferior) retina showed a more patchy degeneration with irregular RPE lining, also reported in some human patients with BBS [85], and clusters of nuclei in the ONL. Accumulation of lipofuscin, most clearly seen as increased autofluorescence in the non-tapetal fundus (**Figure 1**) has also been reported in human patients with BBS. However, the precise distribution of lipofuscin in the canine fundus is difficult to determine on cSLO because of the tapetal reflection in this species.

Our results are also similar to what has been observed in *Ttc8*-knockout mouse models which show an early degeneration of rod photoreceptor cells [84]. Interestingly, the mouse models also demonstrate that cone photoreceptor structure, function, and viability are dependent on the normal expression of *Ttc8*. A loss of the *TTC8* protein results in shortened and disorganized photoreceptor outer segments already before retinal maturation, as early as post-natal day 10 in *Ttc8*-knockout mice [84]. The lack of rhodopsin staining, and the appearance of truncated cone outer segments observed in the retina of the affected female using fluorescence histochemistry (**Figure 9**), suggests that the deletion at the *TTC8* gene (*TTC8^{delA}*) results in a photoreceptor phenotype similar to the *Ttc8*-knockout mice. Taken together, the progressive reduction of cone photoreceptors and concomitant decline of cone ERGs may not only be secondary to degeneration of rods, as the *TTC8* protein appears to be essential for normal cone function.

In addition to retinal degeneration, both the clinically investigated siblings, as well as three other affected dogs, were diagnosed with cataracts, a common secondary characteristic in human BBS [83]. In contrast to the posterior polar cataracts typically seen in human patients, both the affected male and the female developed cataracts that rather rapidly spread in the posterior, equatorial and anterior cortices. The cataracts contributed to the dogs' visual impairment. The prevalence of posterior polar cataracts in human BBS has been reported to be similar in patients with different genotypes, although none of the patients studied was diagnosed with a mutation in the *TTC8* gene [86].

The affected male was also diagnosed with iridociliary cysts (**Figure 4a**). Iridociliary cysts have previously been reported in golden retrievers with glaucoma (DEEHR AND DUBIELZIG 1998) and retinal detachments, but has not been associated with progressive retinal degenerations. Our observation of iridociliary cysts in the affected male is most likely a coincidental finding, but could possibly be a result of the deletion at the *TTC8* gene and a consequence of abnormal ciliary trafficking.

When Ansley et al. identified *TTC8* as a novel BBS gene in 2003 [2], *situs inversus* was observed in one of the patients with a *TTC8* splice-site mutation. This led to the important conclusion, that BBS is a disease caused by ciliary dysfunction. Nodal cilia are responsible for breaking the left-right symmetry during the embryogenesis, and defects in this process may cause different forms of heterotaxy such as partial or total *situs inversus*, as well as congenital heart defects [87, 88].

Manifestation of situs inversus and other forms of heterotaxy is rare in the general population (1/10,000). However, in a study of 368 participants in the Clinical Registry Investigating Bardet-Biedl Syndrome (CRIBBS), six patients (1.6%) were found to have disorders of asymmetry, suggesting a 170-fold increase compared to the general population [89]. Cardiovascular diseases and congenital heart defects have also been reported for human BBS patients [7, 90]. Of the 19 patients with *TTC8* mutations (**Table S6**), three were diagnosed with hypertension or haemophilia [2, 72, 76]. We therefore investigated the cardiac status of the two affected golden retrievers. Both dogs showed normal cardiac morphology, dimensions and motion, and a normal left-right body axis. In the post-mortem gross examination, a mild myxomatous valvular degeneration was seen in the heart tissue of the affected male. While the finding is common in dogs [91], it has recently been shown that defects of the primary cilia in the extra-cellular matrix can lead to myxomatous mitral valve disease in humans and mice [92].

Hypogonadism in males and genital abnormalities in females, are considered primary characteristics of human BBS [6, 7]. The affected male had a low total sperm count and a high number of abnormal sperm cells, mainly lacking flagellum or having other tail-defects, indicating infertility (**Figure 5**). He did not display any interest in the female dog in heat at the time of sampling. The histopathological examination of the testes revealed only a few elongated spermatids (**Figure 6c**). Severe sperm defects, including tail abnormalities as well as a low total sperm count, have previously been reported in Hungarian Puli dogs with a loss-of-function mutation in the Bardet-Biedl syndrome 4 (BBS4) gene [93]. The importance of BBS-genes for the normal formation of flagella in spermatogenesis has further been shown in mice models. Genetically modified mice for any of the genes *Bbs1* [94], *Bbs2* [95], *Bbs3* (*Arl6*) [96], *Bbs4* [97], *Bbs6* (*Mkks*) [98], or *Bbs7* [99], result in failure to form normal flagella. In a *Bbs8*-knockout mouse model, the sperm defects were not described, but the males were found to be infertile [84].

Interestingly, many of these mouse models, including the *Ttc8* knockout mouse [100], also showed partial or complete anosmia. This is a secondary characteristic experienced by many BBS patients in general [101], but it was not reported for the 19 human patients with *TTC8* mutations. This is in contrast with the present study, where most of the owners of the affected dogs (8/10) reported their dogs having poor or gradually worsening sense of smell (**Table S1**). This appears to be a characteristic that is shared between dogs and mice but not with humans. Moreover, as the dogs, none of the mouse models exhibited polydactyly, and the phenotype of dogs may therefore resemble the mouse phenotype more closely than that of human patients with *TTC8* mutations.

The histopathological changes in the right kidney of the affected male were most similar to a renal dysplasia-like lesion (**Figure 6**). The female sibling had a mild chronic bilateral glomerulonephritis, but such mild chronic inflammatory changes are an unspecific finding, which probably did not affect the animal clinically. In total, four of the ten dogs included in this study had renal problems (**Table S1**), suggesting that, as in humans, mutations in the *TTC8* gene, may result in variable renal phenotypes. Among the ten golden retrievers included in this study (**Table S1**), one dog was reported to be euthanized due to kidney failure. Other reasons for euthanasia included gastrointestinal problems (2 dogs), as well as problems related to sensory deprivation (visual and olfactory impairments; 2 dogs) and neoplastic disease (1 dog). Interviews indicated a rather low average lifespan of the affected golden retrievers, 7 years and 8 months for the nine dogs in the questionnaires (one of the ten dogs is still alive as of preparing this manuscript, 5 years of age). Data from 1995-2002 show that almost 90% of golden retrievers survive to 8 years of age and more than 80% to the age of 10 [102]. The 1 bp deletion in the canine *TTC8* gene had detrimental effects on the dogs' health and longevity. In human BBS patients, kidney failure is a frequent cause of death and the average survival of the patients overall is substantially reduced [103]. Taken together, the deletion in the canine *TTC8* gene is associated with additional clinical features apart from PRA in the affected dogs, such as obesity, renal and genital anomalies, anosmia, short stature, and dental anomalies that are similar to human BBS.

The major isoforms of the *TTC8* protein are predicted to consist of approximately 500 amino acid residues, and the exon-intron structure is well conserved between human, dog, and mouse. Two

canine retinal transcripts were previously predicted to exist based on Sanger sequencing of cDNA by Downs et al (2014), one with and one without the retinal specific exon termed 2a. The transcript with the retinal specific exon was originally reported in humans [24]. It was shown that an in-frame splice-site mutation leading to the skipping of exon 2a is sufficient to cause a non-syndromic retinal degeneration in humans. In mice, the retinal specific exon 2a was found to be exclusively expressed in the ocular tissue, having the highest expression in the outer segments (OS) of both rod and cone photoreceptor cells [24, 104]. In addition to retinal photoreceptor cells, exon 2a has also been found expressed in pinealocytes of rat pineal gland, and it has been suggested that these two cell types have evolved from a common precursor photodetector cell [105]. In our study, we used Oxford Nanopore Sequencing Technology for long-read sequencing, capable of reading through full-length transcripts and therefore enhancing the detection of different splice sites. Notably, the data only gave support for three different transcripts expressed in the retinal tissue (**Figure 7**), while the Ensembl annotation (release 100) predicts the existence of seven canine transcripts, of which only one (ENSCAFT00000027700.5 corresponding to tr2) was identified in this study. The six additional Ensembl canine transcripts are either skipping exon(s): E5 (ENSCAFT00000043691.2), E6 (ENSCAFT00000050179.3), E5-6 (ENSCAFT00000093101.1), E2a-10 (ENSCAFT00000070341.1), E1-2a (ENSCAFT00000086744.1), or E1-5 (ENSCAFT00000087482.1). We found no evidence for the presence of these other transcripts in our data from the canine retina.

As expected, the tr2 transcript, which includes the retinal specific exon 2a, was found to be the most highly expressed of the three identified transcripts. We also identified a short transcript (tr1) without the retinal specific exon 2a, with low expression in the dog retina. In mice, despite having a lower expression than the retinal specific transcript, the short transcript lacking the exon 2a is expressed throughout the retinal cell layers and shows the highest expression in the RPE [24]. The retinal samples investigated in this study did not exclusively include photoreceptor cells, but also consisted of other neural cells and RPE cells (**Figure 8**), which likely express the short transcript tr1. In addition to these two previously identified canine retinal transcripts, we also found evidence for a third transcript (tr3) including both exon 2a as well as a short exon with 22 nucleotides, here denoted 1b. A transcript similar to tr3 is also reported in GenBank (XM_014115661.2), likely annotated by an *ab initio* prediction detecting an open reading frame of sufficient length, but likely without supporting alignment (The NCBI Eukaryotic Genome Annotation Pipeline; https://www.ncbi.nlm.nih.gov/genome/annotation_euk/process/ 20200601). A translation initiation site (TIS) with an optimal Kozak consensus sequence was identified in exon 1, but in tr3 this would extend an ORF of 147 nucleotides over the exons 1b and 2a, and reach a stop codon in exon 2 (**Figure 7**). This short transcript would likely be degraded by nonsense-mediated decay (NMD) [106]. If an alternative TIS was used in exon 2, tr3 would be in-frame with the other transcripts and produce a protein product of 455 amino acid residues featuring the complete TPR motif, which is involved in protein-protein interaction [107]. It is yet to be defined if this transcript is translated into a protein product, and if its expression is tissue specific.

The expression levels for all three *TTC8* transcripts found in this study were markedly reduced in the affected female dog. This was seen in the quantification of the cDNA sequencing data (**Figure 8a-c**), but also by the lack of read coverage of transcripts mapping to the *TTC8* locus in the dog reference genome sequence when manually inspecting the data in IGV. The highest read depth in the locus was 13X (TPM = 16.8), while the read coverage for the two unaffected dogs (250-500X, TPM = 60.6 and 99.8, respectively) was clearly higher than in the affected female. The reads detected in the affected dog appeared to be only partly spliced and none of the reads reached full-length over all exons. The low levels of *TTC8* transcripts in the affected dog was further supported by RT-qPCR (**Figure 8d**). The data suggested that the deletion in exon 7 (*TTC8*^{delA}) and the subsequent premature stop codon in exon 8 lead to degradation of the *TTC8* transcripts in the affected individual. To estimate the cell type constitution of the samples, we also studied the expression levels of retinal marker genes in the affected female compared to the two unaffected female dogs. As suggested by the histological sectioning of the affected male retina (**Figure S1**) and the fluorescence histochemistry of the affected female (**Figure 9**), the sequencing results showed a drastically lower expression of rod

photoreceptor cell-specific genes, and cone photoreceptor cell marker expression was only one third compared to the levels detected in the two other dogs (**Figure 8a-c**, **Table S4**). The same pattern was observed in the RT-qPCR, where we quantified the relative expression of *RHO* and *OPN1LW* genes (**Figure 8d**). The retinal degeneration of both of these dogs (GR01 and GR02) was therefore likely to be advanced. BBSome deficiency has been shown to cause defects in the transport of phototransduction proteins between the inner and outer segments of the photoreceptors and, ultimately, these defects lead to photoreceptor cell death [95, 108]. In addition to aberrant photoreceptor marker gene expression, our data also suggested that the expression of macroglial genes (Müller glia and astrocytes) was higher in the affected dog (**Figure 8**), most notably clusterin (*CLU*) and glial fibrillary acidic protein (*GFAP*) expression (**Table S4**), both of which are known to be upregulated under retinal stress and retinal degeneration [109-112].

5. Conclusions

The *TTC8* gene encodes for one of the proteins forming the BBSome, and has in humans been implicated in Bardet-Biedl syndrome (BBS). Long-read cDNA sequencing of non-affected dogs suggested the expression of three retinal *TTC8* transcripts and that the 1 bp deletion is a loss-of-function mutation. Golden retriever dogs homozygous for the deletion develop an autosomal recessive form of RP-like retinal degeneration (PRA), but it has hitherto been unclear if the affected dogs develop a non-syndromic PRA or a syndromic ciliopathy similar to human BBS. In addition to PRA, we have shown that the loss-of-function mutation indeed causes additional clinical features such as obesity, renal and genital anomalies, anosmia, short stature, and dental anomalies. We therefore conclude that the deletion can result in a canine form of BBS. As in humans, BBS in dogs appear to be a heterogeneous disorder with variable severity of clinical and morphological signs. A canine model for BBS may be of importance for novel therapeutic management of human patients. Canine models have successfully been used to establish protocols for gene-therapy of other inherited retinal diseases, and a *TTC8*-dog model could potentially be developed to restore vision and improve the quality of life for BBS-patients.

Supplementary Materials: The following are available online at www.mdpi.com/xxx/s1, Figure S1: Retinal changes associated with *TTC8*^{delA}, Table S1: Primary and secondary characteristics, Table S2: List of dogs, Table S3: Macroscopic and microscopic examination, Table S4: Marker gene expression, Table S5: Primers, Table S6: Human *TTC8* mutations.

Author Contributions: Conceptualization, S.M. and T.B.; methodology, S.M, M.H., A.D.H, E.A., E.T., B.S.H., J.H., I.L., C.M., F.H., G.A., B.E. and T.B.; software, S.M.; validation, S.M. and A.D.H.; formal analysis, S.M, M.H., A.D.H, E.A., E.T., B.S.H., B.E and T.B.; investigation, S.M, M.H., A.D.H, E.A., E.T., B.S.H., J.H., I.L., C.M., F.H., G.A., B.E. and T.B.; resources, S.M, M.H., E.A., E.T., B.S.H., J.H., I.L., F.H., G.A., B.E. and T.B.; data curation, S.M, M.H., E.A., E.T., B.S.H., J.H., I.L., F.H., G.A., B.E. and T.B.; writing—original draft preparation, S.M and T.B.; writing—review and editing, S.M, M.H., A.D.H, E.A., E.T., B.S.H., J.H., I.L., C.M., F.H., G.A., B.E. and T.B.; visualization, S.M, M.H., A.D.H, E.A., E.T., B.S.H., F.H., B.E. and T.B.; supervision, C.M., F.H., G.A., B.E. and T.B.; project administration, G.A. and T.B. ; funding acquisition, G.A. and T.B. All authors have read and agreed to the published version of the manuscript.

Funding: This study was funded by “The Swedish Research Council for Environment, Agricultural Sciences and Spatial Planning” (FORMAS; <http://formas.se>), grant number: 221-2014-1005) and by the “Agria and SKK Research Fund” (<https://www.skk.se/sv/Agria-SKK-Forskningsfond/>), grant numbers: P2015-0012, N2016-0015, N2017-0016, N2018-0013.

Acknowledgments: The authors would like to acknowledge the support of the National Genomics Infrastructure (NGI) / Uppsala Genome Center and UPPMAX for providing computational infrastructure and the Swedish Bioinformatics Infrastructure Sweden at SciLifeLab for bioinformatics advice. We would also like to acknowledge Sofia Ryberg at the Department of Clinical Sciences, SLU for assisting in the ophthalmic examinations and support of the dedicated dog owners who allowed their dogs to take part in this study.

Conflicts of Interest: The authors declare no conflict of interest. The funders had no role in the design of the study; in the collection, analyses, or interpretation of data; in the writing of the manuscript, or in the decision to publish the results”.

References

- [1] L. M. Downs, B. Wallin-Håkansson, T. Bergström, and C. S. Mellersh, "A novel mutation in TTC8 is associated with progressive retinal atrophy in the golden retriever," *Canine Genetics and Epidemiology*, vol. 1, p. 4, 04/16 11/27/received 01/14/accepted 2014, doi: 10.1186/2052-6687-1-4.
- [2] S. J. Ansley *et al.*, "Basal body dysfunction is a likely cause of pleiotropic Bardet-Biedl syndrome," (in eng), *Nature*, vol. 425, no. 6958, pp. 628-33, Oct 9 2003, doi: 10.1038/nature02030.
- [3] E. M. Stone *et al.*, "Clinically Focused Molecular Investigation of 1000 Consecutive Families with Inherited Retinal Disease," (in eng), *Ophthalmology*, vol. 124, no. 9, pp. 1314-1331, Sep 2017, doi: 10.1016/j.ophtha.2017.04.008.
- [4] G. Bardet, "Sur un syndrome d'obesite infantile avec polydactylie et retinite pigmentaire (contribution a l'etude des formes cliniques de l'obesite hypophysaire)," Paris, No. 479., 1920.
- [5] A. Biedl, "Ein Geschwisterpaar mit adiposo-genitaler Dystrophie," *Deutsche Medizinische Wochenschrift*, vol. 48, p. 1630, 1922.
- [6] E. Forsythe and P. L. Beales, "Bardet-Biedl syndrome," *Eur J Hum Genet*, vol. 21, no. 1, pp. 8-13, Jan 2013, doi: 10.1038/ejhg.2012.115.
- [7] P. L. Beales, N. Elcioglu, A. S. Woolf, D. Parker, and F. A. Flintner, "New criteria for improved diagnosis of Bardet-Biedl syndrome: results of a population survey," *J Med Genet*, vol. 36, no. 6, pp. 437-46, Jun 1999. [Online]. Available: <https://www.ncbi.nlm.nih.gov/pubmed/10874630>.
- [8] E. Forsythe and P. L. Beales, "Bardet-Biedl Syndrome," in *GeneReviews((R))*, M. P. Adam *et al.* Eds. Seattle (WA): University of Washington, Seattle University of Washington, Seattle. GeneReviews is a registered trademark of the University of Washington, Seattle. All rights reserved., 1993.
- [9] V. Niederlova, M. Modrak, O. Tsyklauri, M. Huranova, and O. Stepanek, "Meta-analysis of genotype-phenotype associations in Bardet-Biedl syndrome uncovers differences among causative genes," *Hum Mutat*, vol. 40, no. 11, pp. 2068-2087, Nov 2019, doi: 10.1002/humu.23862.
- [10] O. Wormser *et al.*, "SCAPER localizes to primary cilia and its mutation affects cilia length, causing Bardet-Biedl syndrome," *European Journal of Human Genetics*, vol. 27, no. 6, pp. 928-940, 2019/06/01 2019, doi: 10.1038/s41431-019-0347-z.
- [11] E. Forsythe, J. Kenny, C. Bacchelli, and P. L. Beales, "Managing Bardet-Biedl Syndrome-Now and in the Future," (in eng), *Frontiers in pediatrics*, vol. 6, p. 23, 2018, doi: 10.3389/fped.2018.00023.
- [12] A. Lindstrand *et al.*, "Recurrent CNVs and SNVs at the *NPHP1* Locus Contribute Pathogenic Alleles to Bardet-Biedl Syndrome," *The American Journal of Human Genetics*, vol. 94, no. 5, pp. 745-754, 2014, doi: 10.1016/j.ajhg.2014.03.017.
- [13] A. Lindstrand *et al.*, "Copy-Number Variation Contributes to the Mutational Load of Bardet-Biedl Syndrome," (in eng), *American journal of human genetics*, vol. 99, no. 2, pp. 318-36, Aug 4 2016, doi: 10.1016/j.ajhg.2015.04.023.
- [14] C. Stoetzel *et al.*, "BBS10 encodes a vertebrate-specific chaperonin-like protein and is a major BBS locus," (in eng), *Nature genetics*, vol. 38, no. 5, pp. 521-4, May 2006, doi: 10.1038/ng1771.

- [15] N. Katsanis, "The oligogenic properties of Bardet–Biedl syndrome," *Human Molecular Genetics*, vol. 13, no. suppl_1, pp. R65-R71, 2004, doi: 10.1093/hmg/ddh092.
- [16] K. Mykytyn *et al.*, "Identification of the gene (BBS1) most commonly involved in Bardet-Biedl syndrome, a complex human obesity syndrome," (in eng), *Nature genetics*, vol. 31, no. 4, pp. 435-8, Aug 2002, doi: 10.1038/ng935.
- [17] C. Stoetzel *et al.*, "BBS8 is rarely mutated in a cohort of 128 Bardet-Biedl syndrome families," (in eng), *Journal of human genetics*, vol. 51, no. 1, pp. 81-84, 2006, doi: 10.1007/s10038-005-0320-2.
- [18] A. V. Loktev *et al.*, "A BBSome subunit links ciliogenesis, microtubule stability, and acetylation," (in eng), *Developmental cell*, vol. 15, no. 6, pp. 854-65, Dec 2008, doi: 10.1016/j.devcel.2008.11.001.
- [19] M. V. Nachury *et al.*, "A core complex of BBS proteins cooperates with the GTPase Rab8 to promote ciliary membrane biogenesis," (in eng), *Cell*, vol. 129, no. 6, pp. 1201-13, Jun 15 2007, doi: 10.1016/j.cell.2007.03.053.
- [20] H. Jin *et al.*, "The conserved Bardet-Biedl syndrome proteins assemble a coat that traffics membrane proteins to cilia," (in eng), *Cell*, vol. 141, no. 7, pp. 1208-19, Jun 25 2010, doi: 10.1016/j.cell.2010.05.015.
- [21] P. R. Pretorius *et al.*, "Identification and functional analysis of the vision-specific BBS3 (ARL6) long isoform," (in eng), *PLoS genetics*, vol. 6, no. 3, p. e1000884, Mar 19 2010, doi: 10.1371/journal.pgen.1000884.
- [22] A. Estrada-Cuzcano *et al.*, "BBS1 Mutations in a Wide Spectrum of Phenotypes Ranging From Nonsyndromic Retinitis Pigmentosa to Bardet-Biedl Syndrome," *Archives of Ophthalmology*, vol. 130, no. 11, pp. 1425-1432, 2012, doi: 10.1001/archophthalmol.2012.2434.
- [23] E. Shevach *et al.*, "Association Between Missense Mutations in the BBS2 Gene and Nonsyndromic Retinitis Pigmentosa," *JAMA Ophthalmology*, vol. 133, no. 3, pp. 312-318, 2015, doi: 10.1001/jamaophthalmol.2014.5251.
- [24] S. A. Riazuddin *et al.*, "A splice-site mutation in a retina-specific exon of BBS8 causes nonsyndromic retinitis pigmentosa," (in eng), *American journal of human genetics*, vol. 86, no. 5, pp. 805-812, 2010, doi: 10.1016/j.ajhg.2010.04.001.
- [25] R. Ofri and B. Ekesten, "Baseline retinal OCT measurements in normal female beagles: The effects of eccentricity, meridian, and age on retinal layer thickness," *Veterinary Ophthalmology*, vol. 23, no. 1, pp. 52-60, 2020/01/01 2020, doi: 10.1111/vop.12683.
- [26] L. Karlstam *et al.*, "A slowly progressive retinopathy in the Shetland Sheepdog," *Vet Ophthalmol*, vol. 14, no. 4, pp. 227-238, 2011, doi: doi:10.1111/j.1463-5224.2010.00866.x.
- [27] B. Ekesten, A. M. Komáromy, R. Ofri, S. M. Petersen-Jones, and K. Narfström, "Guidelines for clinical electroretinography in the dog: 2012 update," *Doc Ophthalmol*, journal article vol. 127, no. 2, pp. 79-87, October 01 2013, doi: 10.1007/s10633-013-9388-8.
- [28] A. Bane, "Acrosomal abnormality associated with sterility in a boar.," in *Proceedings of the 4th International Congress of Animal Reproductives.*, The Hague, The Netherlands,, 1961, pp. 810–817.
- [29] W. P. Thomas *et al.*, "Recommendations for standards in transthoracic two-dimensional echocardiography in the dog and cat. Echocardiography Committee of the Specialty of Cardiology, American College of Veterinary Internal Medicine," (in eng), *Journal of veterinary internal medicine*, vol. 7, no. 4, pp. 247-52, Jul-Aug 1993, doi: 10.1111/j.1939-1676.1993.tb01015.x.
- [30] C. C. Cornell *et al.*, "Allometric scaling of M-mode cardiac measurements in normal adult dogs," (in eng), *Journal of veterinary internal medicine*, vol. 18, no. 3, pp. 311-21, May-Jun 2004, doi: 10.1892/0891-6640(2004)18<311:asomcm>2.0.co;2.

- [31] K. Hansson, J. Haggstrom, C. Kwart, and P. Lord, "Left atrial to aortic root indices using two-dimensional and M-mode echocardiography in cavalier King Charles spaniels with and without left atrial enlargement," (in eng), *Veterinary radiology & ultrasound : the official journal of the American College of Veterinary Radiology and the International Veterinary Radiology Association*, vol. 43, no. 6, pp. 568-75, Nov-Dec 2002, doi: 10.1111/j.1740-8261.2002.tb01051.x.
- [32] S. Kovaka, A. V. Zimin, G. M. Pertea, R. Razaghi, S. L. Salzberg, and M. Pertea, "Transcriptome assembly from long-read RNA-seq alignments with StringTie2," *Genome Biology*, vol. 20, no. 1, p. 278, 2019/12/16 2019, doi: 10.1186/s13059-019-1910-1.
- [33] J. T. Robinson *et al.*, "Integrative genomics viewer," *Nat Biotechnol*, vol. 29, no. 1, pp. 24-26, 2011, doi: 10.1038/nbt.1754.
- [34] H. Thorvaldsdóttir, J. T. Robinson, and J. P. Mesirov, "Integrative Genomics Viewer (IGV): high-performance genomics data visualization and exploration," *Briefings in Bioinformatics*, vol. 14, no. 2, pp. 178-192, 2013, doi: 10.1093/bib/bbs017.
- [35] H. Li, "Minimap2: pairwise alignment for nucleotide sequences," *Bioinformatics*, vol. 34, no. 18, pp. 3094-3100, 2018, doi: 10.1093/bioinformatics/bty191.
- [36] R. Patro, G. Duggal, M. I. Love, R. A. Irizarry, and C. Kingsford, "Salmon provides fast and bias-aware quantification of transcript expression," *Nature Methods*, vol. 14, no. 4, pp. 417-419, 2017/04/01 2017, doi: 10.1038/nmeth.4197.
- [37] S. Kim *et al.*, "Generation, transcriptome profiling, and functional validation of cone-rich human retinal organoids," *Proceedings of the National Academy of Sciences of the United States of America*, vol. 116, no. 22, pp. 10824-10833, May 28 2019, doi: 10.1073/pnas.1901572116.
- [38] S. Kohl *et al.*, "A nonsense mutation in PDE6H causes autosomal-recessive incomplete achromatopsia," *American journal of human genetics*, vol. 91, no. 3, pp. 527-32, Sep 7 2012, doi: 10.1016/j.ajhg.2012.07.006.
- [39] K. Nordstrom, T. A. Larsson, and D. Larhammar, "Extensive duplications of phototransduction genes in early vertebrate evolution correlate with block (chromosome) duplications," *Genomics*, vol. 83, no. 5, pp. 852-72, May 2004, doi: 10.1016/j.ygeno.2003.11.008.
- [40] S. L. Renninger, M. Gesemann, and S. C. Neuhauss, "Cone arrestin confers cone vision of high temporal resolution in zebrafish larvae," *Eur J Neurosci*, vol. 33, no. 4, pp. 658-67, Feb 2011, doi: 10.1111/j.1460-9568.2010.07574.x.
- [41] A. Terakita, "The opsins," *Genome Biol*, vol. 6, no. 3, p. 213, 2005, doi: 10.1186/gb-2005-6-3-213.
- [42] F. M. Mowat *et al.*, "Topographical characterization of cone photoreceptors and the area centralis of the canine retina," *Mol Vis*, vol. 14, pp. 2518-27, 2008. [Online]. Available: <https://www.ncbi.nlm.nih.gov/pubmed/19112529>.
- [43] R. Kaewkhaw *et al.*, "Transcriptome Dynamics of Developing Photoreceptors in Three-Dimensional Retina Cultures Recapitulates Temporal Sequence of Human Cone and Rod Differentiation Revealing Cell Surface Markers and Gene Networks," *Stem Cells*, vol. 33, no. 12, pp. 3504-18, Dec 2015, doi: 10.1002/stem.2122.
- [44] H. Chen and A. J. Weber, "Expression of glial fibrillary acidic protein and glutamine synthetase by Muller cells after optic nerve damage and intravitreal application of brain-derived neurotrophic factor," *Glia*, vol. 38, no. 2, pp. 115-25, Apr 15 2002, doi: 10.1002/glia.10061.
- [45] T. Rauen, W. R. Taylor, K. Kuhlbrodt, and M. Wiessner, "High-affinity glutamate transporters in the rat retina: a major role of the glial glutamate transporter GLAST-1 in transmitter clearance," *Cell Tissue Res*, vol. 291, no. 1, pp. 19-31, Jan 1998, doi: 10.1007/s004410050976.

- [46] K. Roesch *et al.*, "The transcriptome of retinal Muller glial cells," *J Comp Neurol*, vol. 509, no. 2, pp. 225-38, Jul 10 2008, doi: 10.1002/cne.21730.
- [47] E. Z. Macosko *et al.*, "Highly Parallel Genome-wide Expression Profiling of Individual Cells Using Nanoliter Droplets," *Cell*, vol. 161, no. 5, pp. 1202-1214, May 21 2015, doi: 10.1016/j.cell.2015.05.002.
- [48] S. Siegert *et al.*, "Transcriptional code and disease map for adult retinal cell types," *Nat Neurosci*, vol. 15, no. 3, pp. 487-95, S1-2, Jan 22 2012, doi: 10.1038/nn.3032.
- [49] C. J. Barnstable and U. C. Drager, "Thy-1 antigen: a ganglion cell specific marker in rodent retina," *Neuroscience*, vol. 11, no. 4, pp. 847-55, Apr 1984, doi: 10.1016/0306-4522(84)90195-7.
- [50] L. Erkman *et al.*, "Role of transcription factors Brn-3.1 and Brn-3.2 in auditory and visual system development," *Nature*, vol. 381, no. 6583, pp. 603-6, Jun 13 1996, doi: 10.1038/381603a0.
- [51] R. T. Fremeau, Jr., S. Voglmaier, R. P. Seal, and R. H. Edwards, "VGLUTs define subsets of excitatory neurons and suggest novel roles for glutamate," *Trends Neurosci*, vol. 27, no. 2, pp. 98-103, Feb 2004, doi: 10.1016/j.tins.2003.11.005.
- [52] W. Huang, J. Fileta, Y. Guo, and C. L. Grosskreutz, "Downregulation of Thy1 in retinal ganglion cells in experimental glaucoma," *Curr Eye Res*, vol. 31, no. 3, pp. 265-71, Mar 2006, doi: 10.1080/02713680500545671.
- [53] A. R. Rodriguez, L. P. de Sevilla Muller, and N. C. Brecha, "The RNA binding protein RBPMS is a selective marker of ganglion cells in the mammalian retina," *J Comp Neurol*, vol. 522, no. 6, pp. 1411-43, Apr 15 2014, doi: 10.1002/cne.23521.
- [54] J. Ruiz-Ederra, M. Garcia, D. Hicks, and E. Vecino, "Comparative study of the three neurofilament subunits within pig and human retinal ganglion cells," *Mol Vis*, vol. 10, pp. 83-92, Feb 10 2004. [Online]. Available: <https://www.ncbi.nlm.nih.gov/pubmed/14961007>.
- [55] A. J. Carr *et al.*, "The expression of retinal cell markers in human retinal pigment epithelial cells and their augmentation by the synthetic retinoid fenretinide," *Mol Vis*, vol. 17, pp. 1701-15, 2011. [Online]. Available: <https://www.ncbi.nlm.nih.gov/pubmed/21738400>.
- [56] T. J. Cherry, J. M. Trimarchi, M. B. Stadler, and C. L. Cepko, "Development and diversification of retinal amacrine interneurons at single cell resolution," *Proceedings of the National Academy of Sciences of the United States of America*, vol. 106, no. 23, pp. 9495-500, Jun 9 2009, doi: 10.1073/pnas.0903264106.
- [57] K. Shekhar *et al.*, "Comprehensive Classification of Retinal Bipolar Neurons by Single-Cell Transcriptomics," *Cell*, vol. 166, no. 5, pp. 1308-1323 e30, Aug 25 2016, doi: 10.1016/j.cell.2016.07.054.
- [58] A. Untergasser *et al.*, "Primer3—new capabilities and interfaces," *Nucleic Acids Research*, vol. 40, no. 15, pp. e115-e115, 06/21 04/27/received
05/21/revised
05/26/accepted 2012, doi: 10.1093/nar/gks596.
- [59] T. Koressaar and M. Remm, "Enhancements and modifications of primer design program Primer3," (in eng), *Bioinformatics*, vol. 23, no. 10, pp. 1289-91, May 15 2007, doi: 10.1093/bioinformatics/btm091.
- [60] E. Blom, "A new sterilizing and hereditary defect (the "Dag defect") located in the bull sperm tail," *Nature*, vol. 209, no. 5024, pp. 739-40, Feb 12 1966, doi: 10.1038/209739a0.
- [61] D. Laflamme, "Development and validation of a body condition score system for dogs," *Canine practice*, vol. 22, no. 4, pp. 10-15, 1997.
- [62] M. Kozak, "An analysis of vertebrate mRNA sequences: intimations of translational control," *Journal of Cell Biology*, vol. 115, no. 4, pp. 887-903, 1991, doi: 10.1083/jcb.115.4.887.

- [63] G. Hernández, V. G. Osnaya, and X. Pérez-Martínez, "Conservation and Variability of the AUG Initiation Codon Context in Eukaryotes," (in eng), *Trends in biochemical sciences*, vol. 44, no. 12, pp. 1009-1021, Dec 2019, doi: 10.1016/j.tibs.2019.07.001.
- [64] D. Chakraborty, S. M. Conley, S. J. Pittler, and M. I. Naash, "Role of RDS and Rhodopsin in Cngb1-Related Retinal Degeneration," *Investigative ophthalmology & visual science*, vol. 57, no. 3, pp. 787-797, 2016, doi: 10.1167/iovs.15-18516.
- [65] G. B. Downes and N. Gautam, "The G protein subunit gene families," *Genomics*, vol. 62, no. 3, pp. 544-552, Dec 15 1999, doi: 10.1006/geno.1999.5992.
- [66] P. A. Winkler *et al.*, "A large animal model for CNGB1 autosomal recessive retinitis pigmentosa," *PLoS One*, vol. 8, no. 8, p. e72229, 2013, doi: 10.1371/journal.pone.0072229.
- [67] V. Jain, E. Ravindran, and N. K. Dhingra, "Differential expression of Brn3 transcription factors in intrinsically photosensitive retinal ganglion cells in mouse," *J Comp Neurol*, vol. 520, no. 4, pp. 742-55, Mar 1 2012, doi: 10.1002/cne.22765.
- [68] D. Damiani *et al.*, "Dicer inactivation leads to progressive functional and structural degeneration of the mouse retina," *J Neurosci*, vol. 28, no. 19, pp. 4878-87, May 7 2008, doi: 10.1523/JNEUROSCI.0828-08.2008.
- [69] S. J. Moore *et al.*, "Clinical and genetic epidemiology of Bardet-Biedl syndrome in Newfoundland: a 22-year prospective, population-based, cohort study," *Am J Med Genet A*, vol. 132A, no. 4, pp. 352-60, Feb 1 2005, doi: 10.1002/ajmg.a.30406.
- [70] A. Ullah *et al.*, "Sequence variants in four genes underlying Bardet-Biedl syndrome in consanguineous families," (in eng), *Mol Vis*, vol. 23, pp. 482-494, 2017. [Online]. Available: <https://pubmed.ncbi.nlm.nih.gov/28761321>
<https://www.ncbi.nlm.nih.gov/pmc/articles/PMC5524433/>.
- [71] N. Smaoui *et al.*, "Screening of the eight BBS genes in Tunisian families: no evidence of triallelism," (in eng), *Investigative ophthalmology & visual science*, vol. 47, no. 8, pp. 3487-95, Aug 2006, doi: 10.1167/iovs.05-1334.
- [72] S. Sato, T. Morimoto, K. Hotta, T. Fujikado, and K. Nishida, "A novel compound heterozygous mutation in TTC8 identified in a Japanese patient," (in eng), *Human genome variation*, vol. 6, p. 14, 2019, doi: 10.1038/s41439-019-0045-y.
- [73] S. Janssen *et al.*, "Mutation analysis in Bardet-Biedl syndrome by DNA pooling and massively parallel resequencing in 105 individuals," (in eng), *Human genetics*, vol. 129, no. 1, pp. 79-90, Jan 2011, doi: 10.1007/s00439-010-0902-8.
- [74] C. Redin *et al.*, "Targeted high-throughput sequencing for diagnosis of genetically heterogeneous diseases: efficient mutation detection in Bardet-Biedl and Alström syndromes," (in eng), *J Med Genet*, vol. 49, no. 8, pp. 502-12, Aug 2012, doi: 10.1136/jmedgenet-2012-100875.
- [75] H. M. Harville *et al.*, "Identification of 11 novel mutations in eight BBS genes by high-resolution homozygosity mapping," (in eng), *J Med Genet*, vol. 47, no. 4, pp. 262-7, Apr 2010, doi: 10.1136/jmg.2009.071365.
- [76] O. M'Hamdi *et al.*, "Clinical and genetic characterization of Bardet-Biedl syndrome in Tunisia: defining a strategy for molecular diagnosis," *Clin Genet*, vol. 85, no. 2, pp. 172-7, Feb 2014, doi: 10.1111/cge.12129.
- [77] S. Goyal, M. Jager, P. N. Robinson, and V. Vanita, "Confirmation of TTC8 as a disease gene for nonsyndromic autosomal recessive retinitis pigmentosa (RP51)," *Clin Genet*, vol. 89, no. 4, pp. 454-460, Apr 2016, doi: 10.1111/cge.12644.

- [78] M. V. Nachury, "The molecular machines that traffic signaling receptors into and out of cilia," (in eng), *Current opinion in cell biology*, vol. 51, pp. 124-131, Apr 2018, doi: 10.1016/j.ceb.2018.03.004.
- [79] F. Ye, A. R. Nager, and M. V. Nachury, "BBSome trains remove activated GPCRs from cilia by enabling passage through the transition zone," (in eng), *The Journal of cell biology*, vol. 217, no. 5, pp. 1847-1868, May 7 2018, doi: 10.1083/jcb.201709041.
- [80] P. Satir, L. B. Pedersen, and S. T. Christensen, "The primary cilium at a glance," *Journal of Cell Science*, vol. 123, no. 4, p. 499, 2010, doi: 10.1242/jcs.050377.
- [81] A. Praidou, R. Hagan, H. Nayak, and A. Chandna, "Multifocal electroretinogram contributes to differentiation of various clinical pictures within a family with Bardet-Biedl syndrome," *Eye (Lond)*, vol. 28, no. 9, pp. 1136-42, Sep 2014, doi: 10.1038/eye.2014.150.
- [82] A. Berezovsky, D. M. Rocha, P. Y. Sacai, S. S. Watanabe, N. N. Cavascan, and S. R. Salomao, "Visual acuity and retinal function in patients with Bardet-Biedl syndrome," *Clinics (Sao Paulo)*, vol. 67, no. 2, pp. 145-9, 2012, doi: 10.6061/clinics/2012(02)09.
- [83] J. F. Rizzo, 3rd, E. L. Berson, and S. Lessell, "Retinal and neurologic findings in the Laurence-Moon-Bardet-Biedl phenotype," *Ophthalmology*, vol. 93, no. 11, pp. 1452-6, Nov 1986, doi: 10.1016/s0161-6420(86)33546-2.
- [84] T. L. Dilan *et al.*, "Bardet-Biedl syndrome-8 (BBS8) protein is crucial for the development of outer segments in photoreceptor neurons," *Hum Mol Genet*, vol. 27, no. 2, pp. 283-294, Jan 15 2018, doi: 10.1093/hmg/ddx399.
- [85] T. Bek and T. Rosenberg, "Clinical pathology and retinal vascular structure in the Bardet-Biedl syndrome," *Br J Ophthalmol*, vol. 79, no. 1, pp. 76-80, Jan 1995, doi: 10.1136/bjo.79.1.76.
- [86] A. B. Daniels, M. A. Sandberg, J. Chen, C. Weigel-DiFranco, J. Fielding Hejtmancic, and E. L. Berson, "Genotype-phenotype correlations in Bardet-Biedl syndrome," *Arch Ophthalmol*, vol. 130, no. 7, pp. 901-7, Jul 2012, doi: 10.1001/archophthalmol.2012.89.
- [87] S. Nonaka, H. Shiratori, Y. Saijoh, and H. Hamada, "Determination of left-right patterning of the mouse embryo by artificial nodal flow," *Nature*, vol. 418, no. 6893, pp. 96-9, Jul 4 2002, doi: 10.1038/nature00849.
- [88] S. Nonaka *et al.*, "Randomization of left-right asymmetry due to loss of nodal cilia generating leftward flow of extraembryonic fluid in mice lacking KIF3B motor protein," *Cell*, vol. 95, no. 6, pp. 829-37, Dec 11 1998, doi: 10.1016/s0092-8674(00)81705-5.
- [89] A. J. Olson, A. D. Krentz, K. M. Finta, U. C. Okorie, and R. M. Haws, "Thoraco-Abdominal Abnormalities in Bardet-Biedl Syndrome: Situs Inversus and Heterotaxy," *J Pediatr*, vol. 204, pp. 31-37, Jan 2019, doi: 10.1016/j.jpeds.2018.08.068.
- [90] K. Elbedour, N. Zucker, E. Zalstein, Y. Barki, and R. Carmi, "Cardiac abnormalities in the Bardet-Biedl syndrome: echocardiographic studies of 22 patients," *Am J Med Genet*, vol. 52, no. 2, pp. 164-9, Aug 15 1994, doi: 10.1002/ajmg.1320520208.
- [91] P. R. Fox, "Pathology of myxomatous mitral valve disease in the dog," *J Vet Cardiol*, vol. 14, no. 1, pp. 103-26, Mar 2012, doi: 10.1016/j.jvc.2012.02.001.
- [92] K. A. Toomer *et al.*, "Primary cilia defects causing mitral valve prolapse," *Sci Transl Med*, vol. 11, no. 493, May 22 2019, doi: 10.1126/scitranslmed.aax0290.
- [93] T. Chew *et al.*, "A Coding Variant in the Gene Bardet-Biedl Syndrome 4 (BBS4) Is Associated with a Novel Form of Canine Progressive Retinal Atrophy," (in eng), *G3 (Bethesda)*, vol. 7, no. 7, pp. 2327-2335, 2017, doi: 10.1534/g3.117.043109.

- [94] R. E. Davis *et al.*, "A knockin mouse model of the Bardet-Biedl syndrome 1 M390R mutation has cilia defects, ventriculomegaly, retinopathy, and obesity," *Proceedings of the National Academy of Sciences of the United States of America*, vol. 104, no. 49, pp. 19422-7, Dec 4 2007, doi: 10.1073/pnas.0708571104.
- [95] D. Y. Nishimura *et al.*, "Bbs2-null mice have neurosensory deficits, a defect in social dominance, and retinopathy associated with mislocalization of rhodopsin," (in eng), *Proceedings of the National Academy of Sciences of the United States of America*, vol. 101, no. 47, pp. 16588-93, Nov 23 2004, doi: 10.1073/pnas.0405496101.
- [96] Q. Zhang *et al.*, "Bardet-Biedl syndrome 3 (Bbs3) knockout mouse model reveals common BBS-associated phenotypes and Bbs3 unique phenotypes," *Proceedings of the National Academy of Sciences of the United States of America*, vol. 108, no. 51, pp. 20678-83, Dec 20 2011, doi: 10.1073/pnas.1113220108.
- [97] K. Mykytyn *et al.*, "Bardet-Biedl syndrome type 4 (BBS4)-null mice implicate Bbs4 in flagella formation but not global cilia assembly," *Proceedings of the National Academy of Sciences of the United States of America*, vol. 101, no. 23, pp. 8664-9, Jun 8 2004, doi: 10.1073/pnas.0402354101.
- [98] M. A. Fath *et al.*, "Mkks-null mice have a phenotype resembling Bardet-Biedl syndrome," *Hum Mol Genet*, vol. 14, no. 9, pp. 1109-18, May 1 2005, doi: 10.1093/hmg/ddi123.
- [99] Q. Zhang *et al.*, "BBS7 is required for BBSome formation and its absence in mice results in Bardet-Biedl syndrome phenotypes and selective abnormalities in membrane protein trafficking," *J Cell Sci*, vol. 126, no. Pt 11, pp. 2372-80, Jun 1 2013, doi: 10.1242/jcs.111740.
- [100] A. L. D. Tadenev, H. M. Kulaga, H. L. May-Simera, M. W. Kelley, N. Katsanis, and R. R. Reed, "Loss of Bardet-Biedl syndrome protein-8 (BBS8) perturbs olfactory function, protein localization, and axon targeting," *Proceedings of the National Academy of Sciences*, vol. 108, no. 25, p. 10320, 2011, doi: 10.1073/pnas.1016531108.
- [101] H. M. Kulaga *et al.*, "Loss of BBS proteins causes anosmia in humans and defects in olfactory cilia structure and function in the mouse," (in eng), *Nature genetics*, vol. 36, no. 9, pp. 994-8, Sep 2004, doi: 10.1038/ng1418.
- [102] B. N. Bonnett and A. Egenvall, "Age patterns of disease and death in insured Swedish dogs, cats and horses," (in eng), *Journal of comparative pathology*, vol. 142 Suppl 1, pp. S33-8, Jan 2010, doi: 10.1016/j.jcpa.2009.10.008.
- [103] D. O'Dea, P. S. Parfrey, J. D. Harnett, D. Hefferton, B. C. Cramer, and J. Green, "The importance of renal impairment in the natural history of Bardet-Biedl syndrome," (in eng), *American journal of kidney diseases : the official journal of the National Kidney Foundation*, vol. 27, no. 6, pp. 776-83, Jun 1996, doi: 10.1016/s0272-6386(96)90513-2.
- [104] D. Murphy, R. Singh, S. Kolandaivelu, V. Ramamurthy, and P. Stoilov, "Alternative Splicing Shapes the Phenotype of a Mutation in BBS8 To Cause Nonsyndromic Retinitis Pigmentosa," (in eng), *Mol Cell Biol*, vol. 35, no. 10, pp. 1860-1870, 2015, doi: 10.1128/MCB.00040-15.
- [105] D. C. Klein, "The 2004 Aschoff/Pittendrigh Lecture: Theory of the Origin of the Pineal Gland — A Tale of Conflict and Resolution," *Journal of Biological Rhythms*, vol. 19, no. 4, pp. 264-279, 2004/08/01 2004, doi: 10.1177/0748730404267340.
- [106] S. Lykke-Andersen and T. H. Jensen, "Nonsense-mediated mRNA decay: an intricate machinery that shapes transcriptomes," *Nat Rev Mol Cell Biol*, Review Article vol. 16, no. 11, pp. 665-677, 09/23/online 2015, doi: 10.1038/nrm4063

<https://www.nature.com/articles/nrm4063#supplementary-information>.

- [107] G. L. Blatch and M. Lassel, "The tetra-trico-peptide repeat: a structural motif mediating protein-protein interactions," *Bioessays*, vol. 21, no. 11, pp. 932-9, Nov 1999, doi: 10.1002/(SICI)1521-1878(199911)21:11<932::AID-BIES5>3.0.CO;2-N.
- [108] M. M. Abd-El-Barr *et al.*, "Impaired photoreceptor protein transport and synaptic transmission in a mouse model of Bardet-Biedl syndrome," (in eng), *Vision research*, vol. 47, no. 27, pp. 3394-407, Dec 2007, doi: 10.1016/j.visres.2007.09.016.
- [109] G. P. Lewis and S. K. Fisher, "Up-Regulation of Glial Fibrillary Acidic Protein in Response to Retinal Injury: Its Potential Role in Glial Remodeling and a Comparison to Vimentin Expression," in *International Review of Cytology*, vol. 230: Academic Press, 2003, pp. 263-290.
- [110] C. Jomary, A. Ahir, N. Agarwal, M. J. Neal, and S. E. Jones, "Spatio-temporal pattern of ocular clusterin mRNA expression in the rd mouse," (in eng), *Brain research. Molecular brain research*, vol. 29, no. 1, pp. 172-6, Mar 1995, doi: 10.1016/0169-328x(94)00252-a.
- [111] P. Wong *et al.*, "Increased TRPM-2/clusterin mRNA levels during the time of retinal degeneration in mouse models of retinitis pigmentosa," (in eng), *Biochemistry and cell biology = Biochimie et biologie cellulaire*, vol. 72, no. 9-10, pp. 439-46, Sep-Oct 1994, doi: 10.1139/o94-058.
- [112] P. V. Sarthy, M. Fu, and J. Huang, "Developmental expression of the glial fibrillary acidic protein (GFAP) gene in the mouse retina," (in eng), *Cellular and molecular neurobiology*, vol. 11, no. 6, pp. 623-37, Dec 1991, doi: 10.1007/bf00741450.