

Supplementary Appendix (SA)

- 1) **Supplementary Table 1** – Clinical Laboratory Results.
- 2) **Supplementary Figure 1** - Chest Computerized Tomography: Admission (day1)  
and Recovery (day14)

<b>Variable</b>	<b>Reference Range</b>	<b>Day 1 after Onset of Symptoms</b>	<b>Day 14 after Onset of Symptoms</b>
C-reactive protein (mg/L)	< 5.0	<5.0	<5.0
Sodium (mmol/L)	136-145	142	139
Potassium (mmol/L)	3.5-5.0	3.9	4.1
Blood urea nitrogen (mg/dL)	9-23	22	20
Creatinine (mg/dL)	0.7-1.2	1.1	1.0
Glucose (mg/dL)	80-99	98	94
White-cell count (per mm <sup>3</sup> )	3600-11000	3200	3600
Hemoglobin (g/dL)	13.2-17.0	13.9	13.8
Hematocrit (%)	39-50	39.3	39.0
Platelet count (per mm <sup>3</sup> )	150000-400000	263000	286000
Absolut neutrophil count (per mm <sup>3</sup> )	1900-7400	4200	4000
Absolute lymphocyte count (per mm <sup>3</sup> )	1000-4500	1300	2100

**Supplementary Table 1 – Clinical Laboratory Results**

DAY 1

A



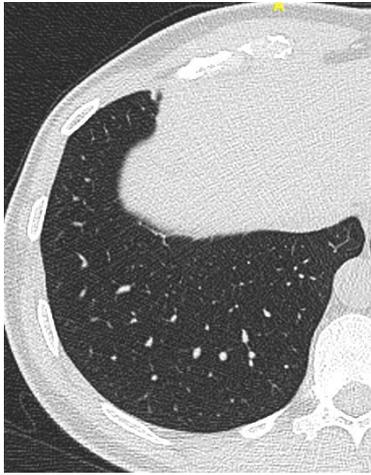

DAY 14

B

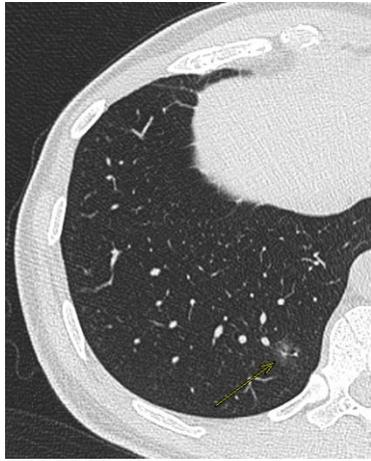

C



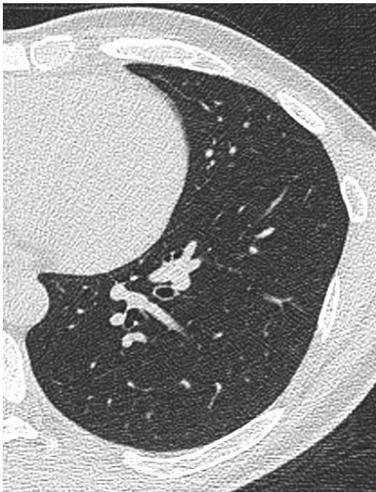

D



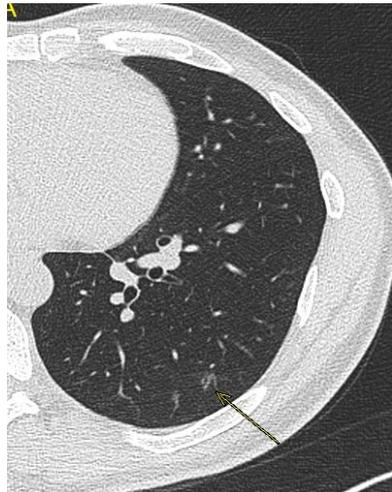

**E**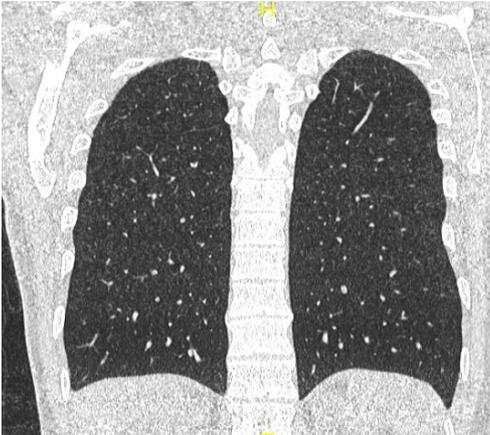 **F**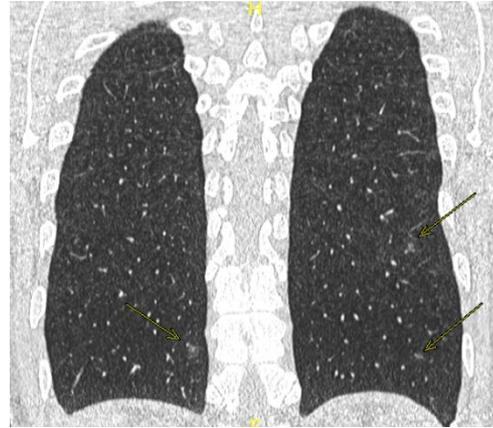 **G**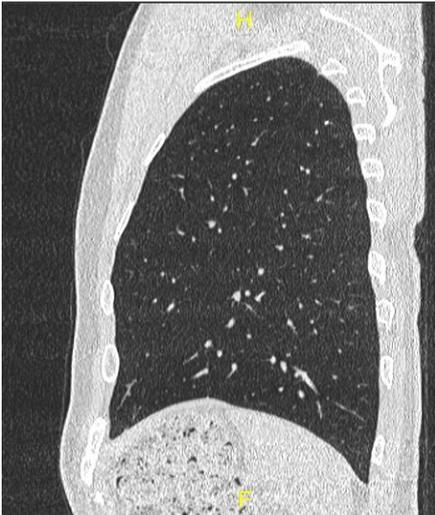 **H**

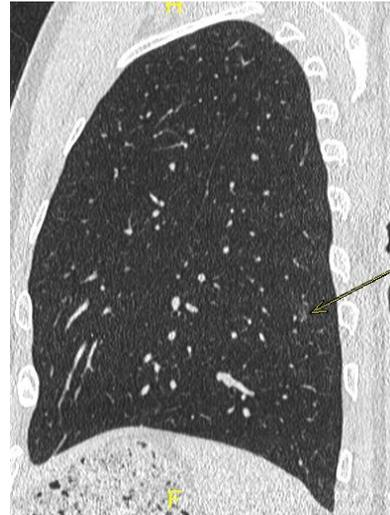

**Supplementary Figure 1 - Chest High Resolution Computed Tomography Images of a 47-Years-Old man with Sars-Cov-2.** Axial (A-D), Coronal (E-F), and Sagittal (G-H) images show discrete focal ground-glass opacities in the lower lobes on day 14 (arrows) and a normal pattern on day 1.