

Review

Not peer-reviewed version

Endodontic Regeneration Therapy: Current Strategies and Tissue Engineering Solutions

[Moe Sandar Kyaw](#) , [Yuya Kamano](#) ^{*} , Yoshio Yahata , Toshinori Tanaka , [Nobuya Sato](#) , [Fusami Toyama](#) ,
Tomose Noguchi , Marina Saito , Masato Nakano , Futaba Harada , Masahiro Saito

Posted Date: 5 February 2025

doi: 10.20944/preprints202502.0318.v1

Keywords: Pulp; Apical periodontitis; bone regeneration; tissue engineering



Preprints.org is a free multidisciplinary platform providing preprint service that is dedicated to making early versions of research outputs permanently available and citable. Preprints posted at Preprints.org appear in Web of Science, Crossref, Google Scholar, Scilit, Europe PMC.

Copyright: This open access article is published under a Creative Commons CC BY 4.0 license, which permit the free download, distribution, and reuse, provided that the author and preprint are cited in any reuse.

Review

Endodontic Regeneration Therapy: Current Strategies and Tissue Engineering Solutions

Moe Sandar Kyaw, Yuya Kamano *,Yoshio Yahata, Toshinori Tanaka, Nobuya Sato, Fusami Toyama, Tomose Noguchi, Marina Saito, Masato Nakano, Futaba Harada and Masahiro Saito

Department of Restorative Dentistry, Division of Operative Dentistry, Graduate School of Dentistry, Tohoku University, Sendai 980-8575, Japan

* Correspondence: yuya.kamano.e7@tohoku.ac.jp; Tel.: (+81)-22-717-8343

Abstract: With increasing life expectancy and an aging population, the demand for dental treatments that preserve natural teeth has grown significantly. Among these treatments, endodontic therapies for pulpitis and apical periodontitis play a vital role not only in keeping occlusal function, but also in preventing the exacerbation of systemic diseases. Both pulpitis and apical periodontitis are primarily caused by infections of the oral pathobiont within the root canal, leading to inflammation and destruction of the pulp, apical periodontal tissue and bone. Standard root canal therapy aims to remove the infection source and facilitate natural tissue healing through the body's regenerative capacity. However, challenges remain, including limited tooth functionality after complete pulp removal in pulpitis and insufficient recovery of the large bone defect in apical periodontitis. To address these limitations, endodontic regenerative therapies have emerged as promising alternatives. Pulp regeneration therapy seeks to restore the functionality of dental pulp, while bone regeneration therapy aims to repair and regenerate large bone defects affected by apical periodontal tissue.

Keywords: Pulp; Apical periodontitis; bone regeneration; tissue engineering

1. Introduction

The dental pulp is a specialized connective tissue located in the core of the tooth and surrounded by a rigid dentin structure. It is composed of fibroblasts, odontoblasts, immune cells, blood vessels, and a dense network of nerves, making it highly responsive to physiological and pathological stimuli [1,2]. The pulp plays a crucial role in maintaining dental health, contributing to dentin formation through odontoblast activity, supplying nutrients to maintain tooth vitality, and transmitting sensory signals [2].

Pulpitis is an inflammatory condition of the dental pulp caused by various irritants, including oral pathobiont invasion due to dental caries, trauma, or restorative procedures. It can be classified as either reversible or irreversible, depending on the extent of damage and inflammation [3]. Reversible pulpitis is characterized by mild inflammation, allowing for recovery when the underlying cause is removed [4]. In contrast, irreversible pulpitis is associated with severe inflammation and tissue damage [5]. If left untreated, pulpitis can progress to more severe pulp-related conditions, such as pulp necrosis, apical periodontitis and endo-perio lesions, with allowing bacterial infections [6].

Apical periodontitis (AP) occurs when bacterial or inflammatory by-products from the root canal spread beyond the apex of the tooth [7]. This process often leads to the destruction of surrounding periapical structures such as bone, periodontal ligament and the formation of periapical abscesses [8]. If left untreated, the inflammatory process may extend further bone destruction and affect the periodontium, contributing to the development of endo-perio lesions [9].

Endo-perio lesions can be caused by endodontic infections, periodontal diseases, or a combination of both. These lesions are characterized by deep periodontal pockets, periapical radiolucency, tooth mobility, and extensive bone defects, posing significant challenges for healing [10]. Understanding the etiology and progression of these diseases is crucial for effective diagnosis and treatment. The treatment of AP such as root canal therapy (RCT) focuses primarily on the removal of the diseased pulp tissue including the pathological infection and preventing reinfection [11,12]. However, these methods often result in the loss of pulp vitality, which compromises the tooth's natural defense and repair mechanisms [13]. As a result, the affected tooth becomes more susceptible to fractures, which is one of the main causes of tooth extractions [13]. In addition, patients with systemic diseases such as diabetes, cardiovascular diseases, or autoimmune disorders may develop therapy-resistant apical periodontitis, which increases the risk of large bone defects and further complicates treatment outcomes [14].

Recent advances in endodontic regenerative therapy have created new opportunities to maintain or restore pulp vitality in pulpitis and promote bone regeneration in large defects caused by therapy-resistant conditions or endo-perio lesions [15]. Regenerative approaches include stem cell therapy [16,17], biomaterials and modulation of molecular signaling [18]. By focusing on pulp preservation and regeneration, modern dentistry aims to maintain the function and longevity of teeth while minimizing invasive procedures. In addition, the focus on bone regeneration not only includes bone regeneration using stem cells and biomaterials, but also addresses inflammatory conditions in the jawbone, which can be exacerbated by systemic diseases. This review highlights the current state of endodontic regeneration therapy, emphasizing its potential to reshape the future of endodontic research and clinical practice (Figure 1).

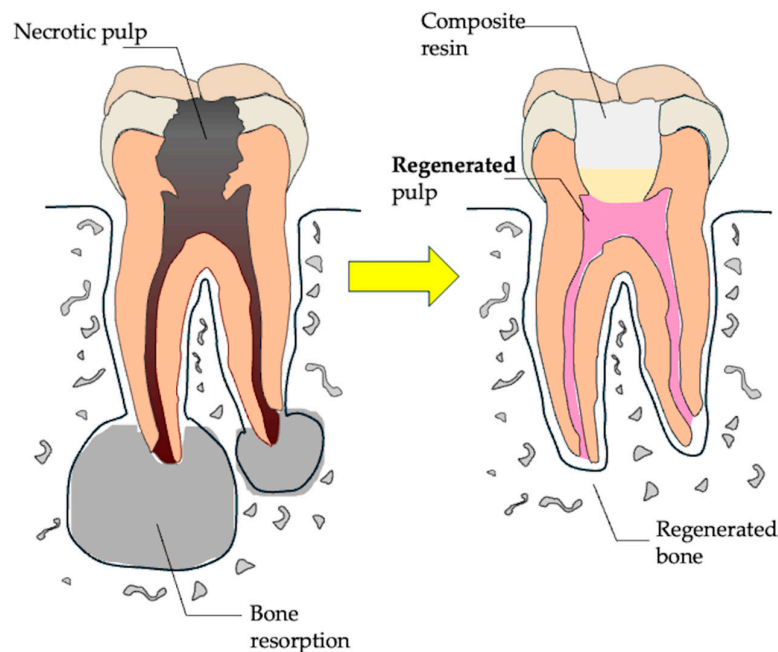

Fig. 1 Regeneration therapy for pulpitis and apical periodontitis.

Necrotic dental pulp can be treated through pulp regeneration, which is characterized by the reconstruction of the pulpodentinal complex through angiogenesis, neurogenesis, and dentin formation, ultimately resolving bone resorption and restoring physiological tooth function.

2. Current Endodontic Therapy for Promoting Pulp Wound Healing

The treatment strategy for pulpitis depends on its classification—whether it is reversible or irreversible pulpitis—as well as the extent of the inflammation and damage to the pulp. **Reversible pulpitis** occurs when the pulp becomes partially inflamed but not permanently damaged. Vital pulp therapy or vital pulp treatment (VPT) focuses on removing the irritant and protecting the pulp to restore normal tooth function [19]. This typically involves the removal of carious tissue and the application of biocompatible pulp-capping agents, such as calcium hydroxide or mineral trioxide aggregate (MTA), to promote healing of the dentin-pulp complex [20]. In contrast, **irreversible pulpitis** involves severe inflammation and permanent damage to the pulp. Treatment generally requires removing the infected pulp through RCT, where the canals are cleaned, disinfected, and sealed with a biocompatible filling material to prevent reinfection. Recent advances in **regenerative endodontic therapy (RET)** offer promising alternatives, particularly for young patients with immature teeth [21]. These techniques aim to revitalize the pulp tissue, promote continued root development, and restore the functional properties of the pulp.

2.1. Vital Pulp Therapy

VPT is a general term encompassing procedures aimed at preserving exposed dental pulp by managing inflammation and preventing infection. This approach preserves all or part of the pulp tissue and is expected to promote root formation, closure of apical foramen, and an increase in the thickness of the tooth structure, particularly in immature permanent teeth [19]. Recently, the European Society of Endodontology [22] and the American Association of Endodontists [23] have published position statements on VPT, and the pulp preservation approach is now widely accepted as a treatment option. VPT consists of three types of procedures: direct pulp capping, partial pulpectomy, and complete pulpectomy (Figure 2 a). In each case, a pulp capping material is applied after the removal of carious or inflamed pulp tissue to facilitate the formation of a dentin bridge or reparative dentin [24]. Traditionally, VPT was indicated for the treatment of trauma or accidental pulp exposure during tooth preparation in young, immature permanent teeth. However, in recent years, VPT has also been successfully used for the management of carious pulp exposures in mature permanent teeth, even in cases where there are clinical signs and symptoms suggestive of irreversible pulpitis [25,26]. This is mainly due to the emergence of MTA, which has high biocompatibility and excellent sealing properties [27,28]. Despite these advancements, histological analysis has not confirmed true pulp regeneration. Therefore, the primary goal of VPT is to promote the healing and repair of pulp tissue, rather than regenerating it to its original state.

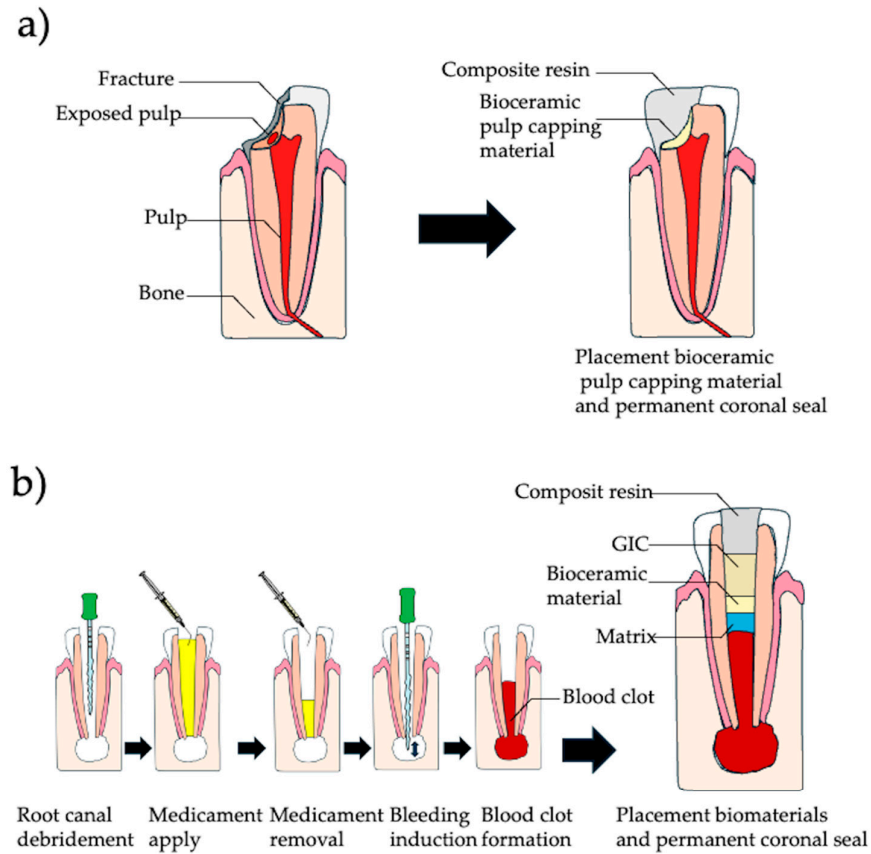

Fig. 2: Current regeneration therapy in endodontics.

(a) Vital pulp therapy: The diseased or inflamed pulp is removed, and a biocompatible pulp-capping material is applied to promote healing and protect the remaining pulp. (b) Regenerative endodontic procedure for an immature tooth with pulp necrosis or apical periodontitis: The procedure begins with intracanal debridement, followed by the application of a medicament. After the medicament is removed, a file is used to induce a blood clot within the canal, facilitating the migration of endogenous cells into the root canal. Once the blood clot is established, a permanent coronal seal is placed to protect and isolate the regenerative site.

2.2. Regenerative Endodontics

On the other hand, the regeneration of dental pulp tissue is being explored. The ultimate goals of treatment are the regeneration of pulp tissue, the restoration of sensory nerve response, the formation of secondary dentin, and ultimately the longevity of the tooth. There are three approaches to regenerative endodontic treatment: the cell-free approach, the cell-based approach, and the cell-homing approach [29]. The cell-free approach aims to induce vascularization of the root canal system by inducing the proliferation of soft tissue from periapical tissue or bleeding from the root apex, a process also called revascularization [30].

The first case report [31] describes the treatment of an immature permanent tooth with pulp necrosis caused by a fracture of the central tubercle. Instead of the traditional apexification procedure, which was typically used for such cases, they employed a novel approach. The tooth was treated with root canal irrigation and antimicrobial medication, followed by sealing of the access cavity once soft tissue formation was observed in the canal. Follow-up observation confirmed increased root length, closure of the apical foramen, and obliteration of the pulp chamber. This case marked a significant shift in the treatment of immature teeth with pulp necrosis and the importance of this treatment is

the presence of the apical papilla (Figure 2 b)[32,33]. Huang et al. [33] suggested that the healing pattern differs according to the vital state of the apical papilla which contains stem cells for root development and regeneration. When the apical papilla is necrotic, healing may result in infiltration of cementum-like tissue and periodontal ligament into the root canal space [34]. Therefore, this cell-free approach is thought to be due to the healing and repair of the remaining dental papilla, similar to VPT [35].

The cell-homing approach is a cell-free regenerative strategy in which the endogenous stem cells are recruited into the root canal through physical or biological stimuli in order to regenerate the dental pulp tissue [30]. In cell homing, the blood clot formed by physical stimuli, such as periapical-induced bleeding, is primarily used as a scaffold. However, other scaffolds, such as PRP (platelet-rich plasma), platelet-rich Fibrin (PRF), and collagen membranes, have also been utilized.

PRP (Platelet-Rich Plasma) is a first-generation platelet concentrate prepared using a double centrifugation process and mixed with anticoagulants [36]. PRF (Platelet-Rich Fibrin), on the other hand, is a second-generation platelet concentrate with a simpler preparation method compared to PRP, requiring only a single round of centrifugation and no addition of anticoagulants or other chemicals. PRF forms a fibrin network that can slowly release growth factors and cytokines, promoting tissue regeneration and accelerating wound healing [37]. Injectable platelet-rich fibrin (i-PRF) has also been utilized, and it is a 100% autologous biomaterial prepared without anticoagulants or additives [38]. Its preparation involves lower centrifugation speeds and shorter durations, allowing gradual fibrin formation and the creation of a flexible, dynamic hydrogel. The regenerative capabilities of i-PRF and PRP were tested on sixty-two immature maxillary incisors, with or without periapical lesions. After a 12-month follow-up period, no changes were observed in root canal diameter, length, or pulp sensibility as assessed by an electric pulp tester. However, i-PRF showed a significant improvement in apical canal constriction compared to PRP [38].

Collagen membranes have also been investigated as a scaffold material to improve dentin formation in immature teeth. A recent study [39] treated eighty non-vital immature teeth with REPs with and without a collagen membrane (Bio-Gide; Geistlich Pharma AG). The group with the collagen membrane showed a significant increase in dentin deposition in the middle third compared to the blood clot-only group. Moreover, the length of the root increased by 14%, and the thickness of the dentin wall increased by 25% compared to pre-treatment measurements, although there was no significant difference between the groups [39].

In conclusion, the cell-homing approach in regenerative endodontics holds significant promise as an innovative strategy for restoring pulp vitality and function. However, this approach comes with a number of advantages and challenges, as it depends primarily on the recruitment of endogenous stem cells through cell migration mechanisms. Cell-free approaches are effective to a certain extent, they do not regenerate complete dental pulp tissue. Therefore, the development and implementation of cell-based approaches using stem cells are crucial to achieve tissue regeneration and advance the field further.

3. Dental Pulp Regeneration Therapy

Cell-based approaches, involving the transplantation of mesenchymal stem cells, have demonstrated successful regeneration of vascularized pulp-like tissue and reinnervation in limited clinical trials [40]. This method offers the potential for more predictable and complete regeneration of pulp and dentin. To understand the regeneration of dental pulp, it is necessary to understand tooth development [41].

3.1. Tooth Development

The interaction between the dental mesenchyme and the dental epithelium is central to the tooth development process [42]. The process begins during embryogenesis with signals from the dental epithelium initiating the condensation of mesenchymal cells derived from neural crest origins. This reciprocal interaction triggers a cascade of signaling pathways, including BMP, FGF, Wnt, and Shh,

which regulate tooth morphogenesis and cellular differentiation during these processes [43]. During the bud stage, epithelial cells proliferate into the mesenchyme, giving rise to the dental epithelium and dental mesenchyme, which together form the tooth germ. In the cap stage, the dental epithelium develops into the enamel organ, while the dental mesenchyme differentiates into the dental papilla and dental follicle. During the subsequent bell stage, the dental papilla develops into odontoblasts and pulp tissue, while the dental follicle forms periodontal tissues, including cementum, alveolar bone, and periodontal ligament. Ameloblasts, differentiated from the inner enamel epithelium, and odontoblasts, derived from the dental papilla, form enamel and dentin respectively, through strictly regulated signaling pathways. These epithelial-mesenchymal interactions not only govern the morphogenesis of the tooth but also play a critical role in regenerative therapies [44] (Figure 3 upper panel).

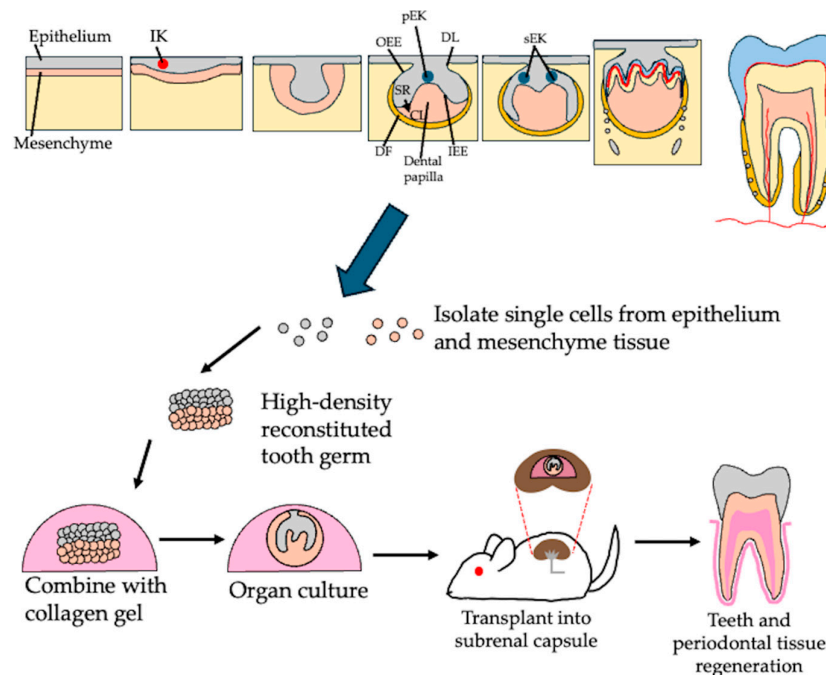

Fig. 3 Bioengineered tooth germ technology based on tooth germ development

(A) Stages of tooth development: Tooth development progresses through the dental placode formation, bud stage, cap stage, and bell stage. Following the bell stage, the dental follicle and enamel organ continue to develop and differentiate into a mature tooth. (B) Bioengineered tooth germ technology: This approach is based on the reconstruction of dental mesenchyme and dental epithelium to generate functional tooth structures.

Modern tooth regeneration technologies aim to replicate the natural developmental process by utilizing cells derived from the cap stage of the tooth germ. These technologies focus on mimicking the signaling interactions between mesenchyme and epithelium to bioengineer teeth with fully functional structures. Understanding these interactions provides a basis for developing innovative therapies to restore lost or damaged teeth, moving regenerative dentistry closer to clinical applications.

3.2. Tissue Engineering Technology of Tooth Regeneration

Bioengineered tooth regeneration technology has been developed leveraging the principles of tooth development to create fully functional bioengineered teeth [45]. This approach involves the precise manipulation of dental epithelial and dental mesenchymal cells isolated from cap stage

mouse tooth germs to mimic the natural processes of odontogenesis. Bioengineered tooth germs have demonstrated successful regeneration of teeth that are capable of integrating into the jawbone with proper physiological functions, including sensation, mastication, and occlusion. A key innovation in this approach is the use of three-dimensional organ germ engineering, in which epithelial and mesenchymal cells are cultivated to re-establish their reciprocal interactions. They then undergo natural development and erupt as fully functional teeth after implantation in the alveolar bone (Figure 3 Lower panel). This technology has also highlighted the potential to restore not only tooth structure but also periodontal tissue, demonstrating the regenerative capacity of this approach in the treatment of tooth loss. These advances mark a significant step toward the clinical application of bioengineered teeth and represent a promising alternative to traditional dental implants and prosthetics in the future of regenerative dentistry. Although these technologies have demonstrated success in mouse models, questions remain regarding their applicability to human systems, including the generation of human dental mesenchyme and dental epithelium.

3.3. Cell-Based Approaches for Pulp Regeneration

Regeneration of the dental pulp tissue involves reconstruction of the pulpodental complex, including blood vessels, nerve fibers, and dentin structure, following injury or disease. The process of pulp tissue engineering relies on three critical components: stem cells, biomaterials and growth factors [46]. Stem cells possess multidirectional differentiation potential and are responsible for tissue healing and regeneration [47]. Especially, dental pulp stem cells (DPSCs) are multipotent mesenchymal stem cells residing in the dental pulp that possess remarkable self-renewal capacity and the ability to differentiate into various cell types, including odontoblasts, osteoblasts, and neurons, making them a promising source for regenerative therapies in dentistry and beyond [48].

Answer from Perplexity: pplx.ai/share Biomaterials can provide a three-dimensional growth space for cells and regulate stem cell function. Growth factors can enhance the regenerative effects and regulatory functions of stem cells [49]. Successful pulp regeneration requires the creation of a suitable reparative environment through the optimal combination of these three components. Resolution of clinical signs and symptoms, further maturation of the root, and neurogenesis are the 3 outcomes expected by these procedures (Figure 4).

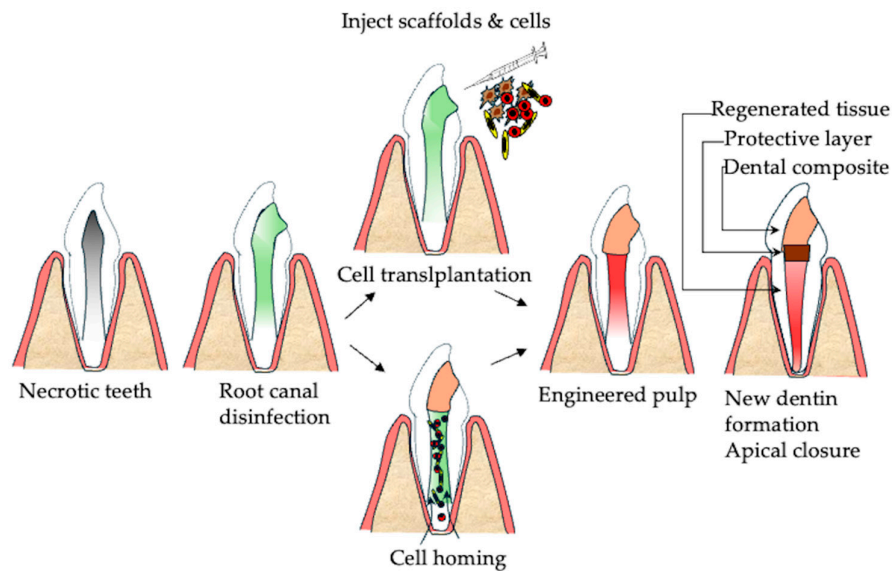

Fig. 4: Schematic representation of the regeneration of irreversibly diseased dental pulp tissue using two methods.

Cell transplantation involves the direct injection of stem cells and scaffolds into the root canal, while cell homing promotes periapical bleeding to facilitate the migration of endogenous cells into the root canal.

In a clinical study [50], human exfoliated deciduous dental pulp stem cells (SHEDs) were used to treat traumatic immature incisors with pulp necrosis. After a 12-month follow-up, increased vascular formation was observed by laser Doppler flowmetry. CBCT analysis also revealed an increase in root length and a decrease in the width of the apical foramen [50]. Allogeneic bone marrow-derived mesenchymal stromal cells were also used in a recent study [51] to treat immature non-vital teeth. After a 12-month observation period, healing and tooth sensitivity were observed, which were verified by electrical and cold tests. Moreover, 60% of the teeth showed sensitivity similar to the control group, while 40% were below the threshold. Constriction or reduction of the apical foramen was observed in 93% of the treated teeth [51].

Regenerative therapy is also used to regenerate pulp tissue in mature teeth. A previous study [52] tested autologous mobilized dental pulp stem cells with granulocyte colony-stimulating factors (G-CSF) and atelocollagen sponge, which were then implanted into mature single-root canals with irreversible pulpitis. Pulp sensitivity was restored after 12 months in 4 out of 5 patients, as assessed by the electric pulp test. MRI signal intensity was comparable between test and control teeth, while CBCT revealed lateral dentin formation in 3 out of 5 cases. In another study [53], allogeneic human umbilical cord mesenchymal stem cells (UC-MSCs) and platelet-poor plasma were used to treat mature teeth with pulp necrosis or apical periodontitis (n=18). The test groups showed increased positive pulp responses and perfusion units via Laser Doppler Flowmetry after a 12-month monitoring period [53].

Direct pulp tissue transplantation involves the direct transplantation of dental pulp stem cells, avoiding complex in vitro procedures. In a recent study [54], six mature necrotic permanent teeth were treated with minced pulp tissue grafts after apical-induced bleeding. After 19 to 42 months, the periapical lesions had resolved in all teeth both clinically and radiographically, with one tooth regaining sensitivity. However, three teeth showed calcification during the follow-up period [54].

In summary, cell-based regeneration has shown promising results in both immature and mature teeth, demonstrating the potential for healing and revitalization (Table 1). However, long-term observations were needed to evaluate the functional outcomes of pulp regeneration, including restored pulp sensitivity, root development, apical foramen constriction and root canal calcification.

Despite the challenges, continued advances in the field of pulp tissue engineering hold great promise for improving the management of pulp diseases and injuries, with the ultimate goal of restoring full pulp function and vitality.

Author	Transplant group	Origin of the cells	Type of transplantation	Outcome
Nakashima et al. 2017	Irreversible pulpitis of mature single root canal (n=5)	Autologous mobilized dental pulp stem cells (Mobilized DPSCs) from permanent dental pulp	Mobilized DPSCs + granulocyte colony-stimulating factor (G-CSF) + atelocollagen sponge	Pulp sensibility was restored in 4 out of 5 patients via EPT. MRI signal intensity was comparable between test and control teeth, while CBCT revealed lateral dentin formation in 3 out of 5 cases.
Xuan et al. 2018	Traumatic immature incisor with pulp necrosis (n=26)	Autologous Stem cells from Human Exfoliated Deciduous dental pulp (SHEDs)	SHED (1 × 10 ⁸ cells) were implanted into injured teeth	Dental pulp tissue regeneration after 12 months follow up. Increase vascular formation by laser Doppler flowmetry. Increased root length and reduced the width of the apical foramen by CBCT analysis.
Brizuela et al. 2020	Mature teeth with pulp necrosis or apical periodontitis (n=18)	Allogenic human umbilical cord mesenchymal stem cells (UC-MSCs)	Encapsulated UC-MSCs + platelet poor plasma	Test groups showed increased positive pulp responses and perfusion units via Laser Doppler Flowmetry at 12 months follow up.
Gomez-Sosa et al. 2024	Immature teeth with pulp necrosis or apical periodontitis (n=15)	Allogenic Bone marrow mesenchymal stem cells (BM-MSCs)	BM-MSCs + autologous platelet-rich plasma (PRP)	Clinical and radiographic evaluation of the treated teeth showed periapical lesion healing, sensitivity to cold and electricity, decreased width of the apical foramen, and mineralization within the canal space.
Kim et al. 2025	Mature teeth with pulp necrosis or apical periodontitis (n=6)	Autologous Dental pulp stem cells from permanent dental pulp	Autologous minced pulp grafting in teeth	After 19 to 42 months, periapical lesions were resolved in all teeth both clinically and radiographically, with one tooth regaining sensibility, while three out of six teeth showed calcification.

4. Bone Regeneration Therapy for Apical Periodontitis

Apical periodontitis results in inflammatory bone resorption and can lead to complications such as abscess formation, cyst formation, or systemic infections. Treatment generally focuses on eliminating the source of infection, either by RCT to clean and seal the root canal system or by endodontic surgery to remove bone lesions. However, in endo-perio lesions with extensive bone defects, tooth extraction may be necessary due to insufficient bone support. In such instances, a combination of RCT and bone regenerative therapies plays a critical role in addressing progressive bone destruction and restoring the health of periapical tissues. To overcome these challenges, it is essential to develop effective bone tissue engineering strategies that integrate insights from the pathology of apical periodontitis, materials science, and stem cell biology.

4.1. Pathology of Apical Periodontitis

The formation of apical periodontitis is believed to occur by the following mechanisms: (1) Microbial infection within the root canal or around the root apex, mechanical damage to the physiological root apex, or chemical injury can trigger an acute inflammatory response in the apical tissue. (2) This leads to the secretion of inflammatory cytokines, resulting in increased permeability of the surrounding capillaries. (3) As inflammation progresses, immune cells such as macrophages and lymphocytes migrate to the site of the lesion. (4) These immune cells further release pro-inflammatory mediators that activate osteoclasts, leading to progressive bone resorption around the root apex. If the infection persists, the acute inflammation progresses into a chronic state, in which macrophages become the dominant immune cells within the lesion. In response, the host initiates a repair process characterized by the production of new cells, blood vessels, and connective tissue fibers, leading to the formation of granulation tissue (Figure 5).

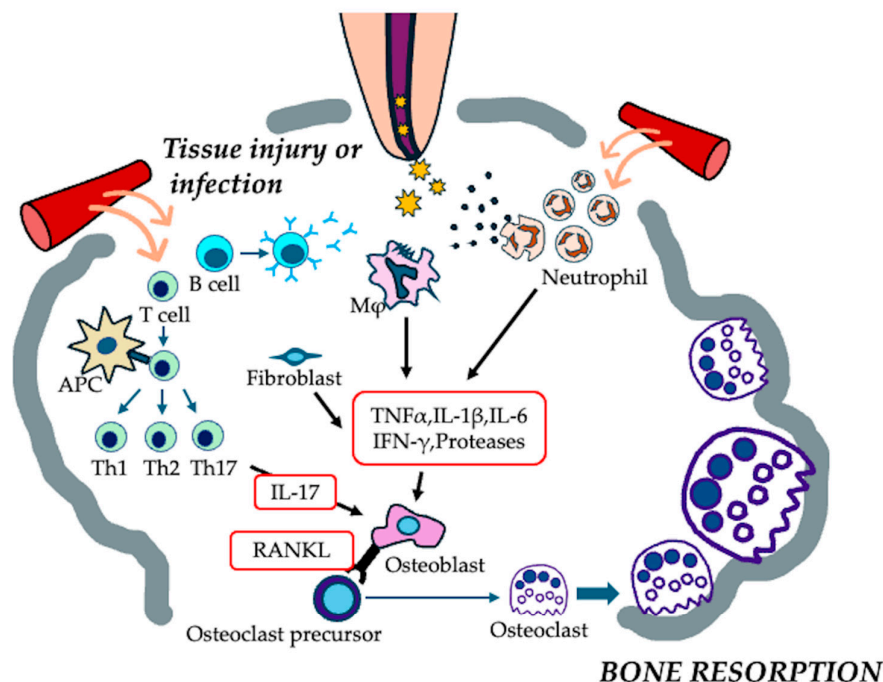

Fig. 5: Pathogenesis of apical periodontitis.

Microbial infection or tissue injury within the root canal system triggers an acute inflammatory response, leading to the recruitment of immune cells, primarily neutrophils, macrophages, and lymphocytes. These immune cells release pro-inflammatory cytokines, including TNF- α , IL-1 β , IL-6, IL-17, and RANKL, which stimulate osteoclast formation and activation, ultimately resulting in bone resorption at the root apex.

These inflammatory reactions are believed to be resolved by eliminating the source of infection [55]. However, in older patients or patients with pre-existing conditions, inflammation at the root apex may persist even after removal of the source of infection, leading to persistent tissue destruction and treatment-resistant condition. Recent studies have shown a correlation between apical periodontitis and systemic disease, suggesting that inflammation in other organs influences the healing potential of apical periodontitis [56]. Therefore, it is important to understand the relationship between apical periodontitis and systemic diseases (Figure 6). Inflammation and alterations in the immune response in systemic diseases can be associated with genetic polymorphisms [57]. These polymorphisms subsequently affect the functions of key cells involved in inflammation and healing,

including macrophages, neutrophils, lymphocytes, fibroblasts, and osteoblasts. Several studies have identified associations between specific genetic polymorphisms and the development of treatment-resistant apical periodontitis [58].

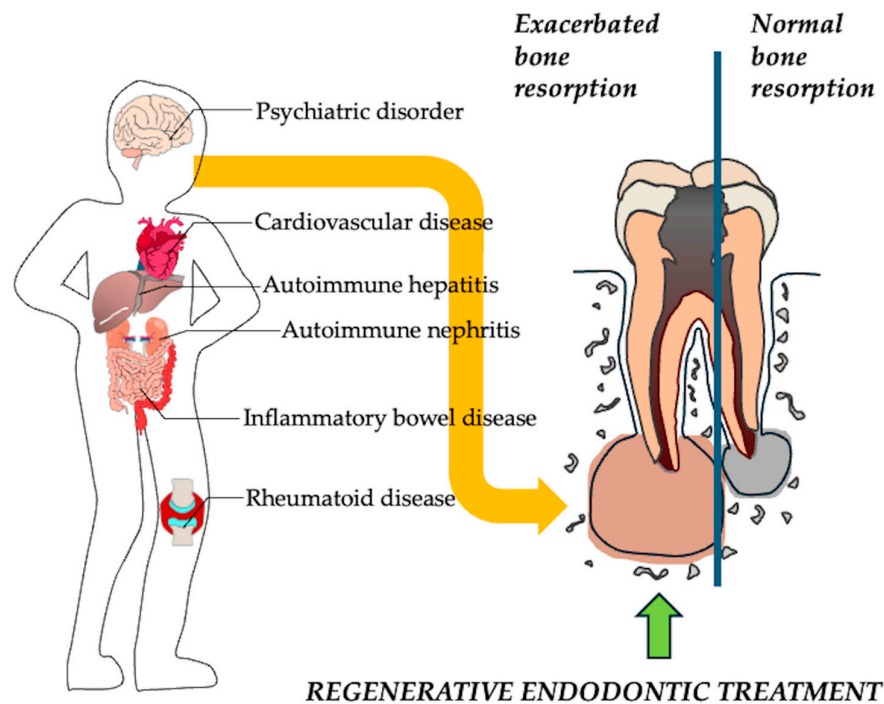

Fig. 6 Apical periodontitis accompanied with systemic disease exacerbate bone destruction.

Systemic diseases alter immune responses, affecting macrophages, neutrophils, lymphocytes, fibroblasts, and osteoblasts, and subsequently increase pro-inflammatory cytokines, enhancing osteoclast activity and increase bone loss in the periapical region.

In particular, polymorphisms in genes related to bone metabolism, such as the genes that regulate osteoclast differentiation (RANK and RANKL) [59]. Additionally, single nucleotide polymorphisms in genes related to bone formation, such as BMP2, BMP4, SMAD6, and RUNX2, have been associated with treatment-resistant apical periodontitis [60]. These findings suggest that therapeutic strategies aimed at reducing systemic disease-related inflammatory responses and promoting bone regeneration play a crucial role in the management of apical periodontitis. This approach is particularly important in cases with large bone defects, such as through-and-through lesions or those larger than 5 mm.

4.2. Current Approach for Promoting Bone Healing of Apical Periodontitis

The primary approach in the treatment of apical periodontitis is to eliminate the source of infection, especially the bacteria, that can cause inflammatory bone destruction around the root apex. However, the complexity of the root canal system and the host's immune system can sometimes interfere with the healing process, leading to treatment failure and continued apical bone destruction. Root-end microsurgery has emerged as a reliable treatment option with high success rates [61,62]. This procedure involves the use of operating microscopes and advanced surgical instruments, such as ultrasonic tips for conservative root-end preparation, micromirrors, and biocompatible root-end filling materials. In this procedure, a small osteotomy and root end resection are performed to remove infected tissue from the area of bone resorption. The healing process after root-end

microsurgery can be lengthy, and take between 1 and 6 years, with poor healing outcomes, especially in larger lesions (>5 mm) [63,64] and through-and-through lesions [65]. Therefore, the resulting cavity can either heal naturally or be filled with various synthetic materials to improve bone regeneration. However, synthetic bone substitutes may have limitations such as bio-incompatibility and interference with post-surgical evaluation. To overcome these limitations and improve healing in cases of severe bone resorption, various techniques have been explored, including guided tissue regeneration [66] and the use of platelet-rich plasma (PRP) [67], which contains beneficial growth factors and anti-inflammatory compounds.

A newer alternative, concentrated growth factor (CGF), represents an advancement over PRP. It contains an equivalent or higher amount of growth factors [49] and has a protective gel-like structure. CGF is obtained from the patient's own blood, which avoids the risk of cross-contamination and compatibility issues [68]. Several studies have reported the successful use of CGF in root-end microsurgery [69–71]. A multicenter, randomized controlled trial conducted at four dental universities demonstrated that CGF significantly improved lesion volume reduction, achieving a rate of 75.6% compared to 61.0% in the control group [71]. Therefore, a combined approach that focuses on reducing infection and promoting bone regeneration could be particularly beneficial for patients with systemic diseases, who often experience slower healing (Figure 7).

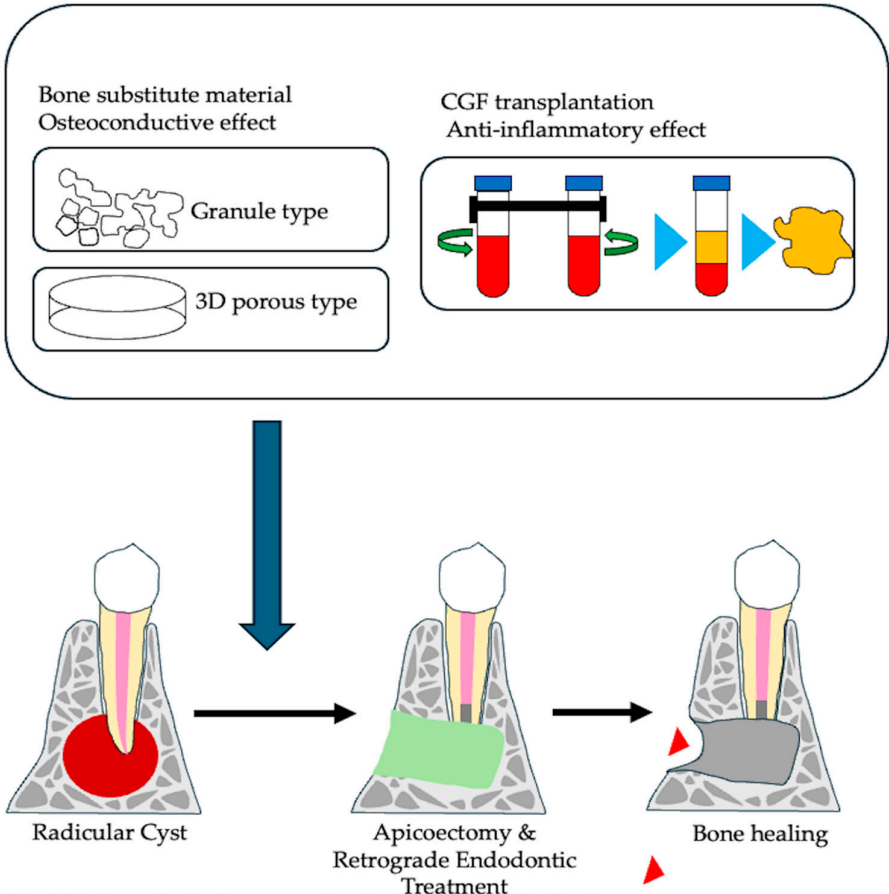

Fig. 7 Strategy of apical surgery using tissue engineered technology.
A small osteotomy and root-end resection were performed to remove infected tissue from the bone resorption area. The resulting cavity can be left to heal naturally or filled with various regenerative materials. Synthetic bone substitute materials, platelet-rich plasma (PRP), or concentrated growth factor (CGF), which contain beneficial growth factors and anti-inflammatory compounds, can be used to promote regeneration.

5. Bone Tissue Engineering of Apical Periodontitis

5.1. Bone Substitute Material

Regenerative technologies and bone graft materials are widely used in endodontic surgery to create a favorable microenvironment for tissue and bone regeneration [72]. The most commonly used bone substitutes in endodontic surgery are calcium phosphate, hydroxyapatite and demineralized, freeze-dried bone allograft (DFDBA) material [73–75]. A meta-analysis showed that bovine hydroxyapatite could lead to a better outcome after endodontic procedures, especially in medium or large periapical lesions. Furthermore, synthetic granular bone grafts, including hydroxyapatite (HA), β -tricalcium phosphate (β -TCP), and calcium sulfate, have been used to treat bone defects and have proven their efficacy.

Hydroxyapatite (HA), the primary inorganic component of bone and teeth, has been extensively studied for clinical applications since the 1970s [76]. This calcium phosphate material possesses osteophilic, osteoconductive and osteointegrative properties, allowing it to bond directly to bone through the natural bone remodeling process [77]. Although HA exhibits osteoconductive properties and excellent biocompatibility, it requires a longer period of time for complete bone substitution. β -tricalcium phosphate (β -TCP) is a widely used and highly effective synthetic bone graft substitute, known for its osteoconductive properties and osteoinductive potential. These properties, along with its cell-mediated resorption, contribute to the complete regeneration of bone defects [78]. Various bone substitutes, including β -TCP, have already been implemented in clinical practice [79], but further development of bone substitute materials that enable faster and more reliable bone healing is expected. Calcium sulfate (CS), which has been introduced as a filler material, has been reported to be biocompatible, biodegradable, osteoconductive, angiogenic, and hemostatic. Its natural abundance and widespread use in both industrial and medical applications make CS a highly relevant material in various technologies [80]. However, CS presents several limitations in terms of regenerative properties, including a rapid resorption rate, a large surface area, and limited regenerative capacity [81]. However, the bone-healing properties of these substitute materials remained a challenge.

To address this limitation, a three-dimensional bone graft was developed by combining granular ceramic bone grafts with collagen fibers. This innovation has made it possible to achieve sufficient regeneration in small bone defects using these bone grafts alone. A bone substitute with a porous three-dimensional structure, primarily composed of collagen and ceramic materials, has been approved in Japan. One such material is octacalcium phosphate (OCP) in combination with atelocollagen (OCP/collagen) [82–85]. The bone regeneration potential of this material was evaluated by transplanting it into a large bone defect after apical root resection and periapical cyst removal [86]. Successful bone healing was observed after six months. These findings emphasize the effectiveness of three-dimensional structured bone grafting materials in facilitating bone regeneration during endodontic surgery.

Three-dimensional bone substitutes are also available as hydroxyapatite (HAp) and collagen (Col) composites, synthesized by a simultaneous titration co-precipitation process using $\text{Ca}(\text{OH})_2$, H_3PO_4 , and porcine atelocollagen. Such a material, which is marketed under the name Refit-Dental, has a self-organized nanostructure like natural bone, which is formed by chemical interactions between HAp and Col [87–89]. The consolidated composite, which was subjected to a cold isostatic pressure of 200 MPa, exhibited approximately one-fourth of the mechanical strength of the bone. Additionally, it demonstrated biological properties comparable to those of grafted bone. It was resorbed by phagocytosis by osteoclast-like cells while guiding osteoblasts to facilitate new bone formation in the surrounding area [90]. Another synthetic bioresorbable bone void filler, ReBOSSIS-85 (RB-85), was developed for the repair of bone defects and has similar handling properties to glass wool or cotton ball [91]. ReBOSSIS has been successfully used in the harvesting of trabecular bone grafts from the calcaneus and has achieved satisfactory clinical results [92].

Autologous bone has traditionally been considered as the gold standard in bone grafting due to its high regenerative capacity and proven efficacy. However, a major challenge when using autologous bone for large bone defects is the invasive nature of the procedure at the donor site, where

the pelvic bone and surrounding anatomical structures are significantly disturbed. Freeze-dried bone and demineralized freeze-dried bone from human cadavers have been shown to be effective in promoting new bone formation. However, they are associated with immunological and ethical concerns, as well as the risk of viral infection [93]. Bovine-derived xenogeneic bone consists of carbonate-containing apatite, which shares the same primary component as natural bone, giving it high biocompatibility. However, the success of bone healing with this material is influenced by the experimental conditions [94–96].

5.2. Application of Skeletal Stem Cells as a Bone Forming Cells

Bone regeneration is a lengthy process, typically taking six months to a year, and it is well-established that the structure of bone substitute materials can collapse before sufficient bone formation has occurred [92,93]. These limitations may hinder bone healing in the case of vertical bone regeneration. To overcome this challenge, research has focused on combining bone substitute materials with cells that have osteogenic potential, with the aim of promoting bone regeneration before the structure of the substitute material collapses [94].

Traditionally, mesenchymal stem cells (MSCs) from bone marrow or adipose tissue are used for bone regeneration. However, clinical studies combining MSCs with bone substitutes have emphasized their anti-inflammatory and immunotolerant properties, but they have not consistently shown a direct bone-forming effect. Currently, there are no regenerative medicine products that effectively repair large bone defects or reliably promote new bone formation [97].

It has recently been recognized that human skeletal stem cells (SSCs) make a crucial contributor to bone development and regeneration. These SSCs are characterized by the markers Lin – PDPN+CD146 – CD73+CD164+. SSCs are tissue-resident stem cells with multipotent differentiation potential within the skeletal system. They have been identified at various anatomical sites, including the periosteum, skull, vertebrae, and femur. These cells have the capacity for self-renewal and can differentiate into osteogenic lineages [93,94]. Considerable efforts have been made to identify the cellular origins of non-hematopoietic lineages in skeletal tissues, such as bone, cartilage, vascular endothelium, and stroma. However, the lack of reliable cell surface markers, standardized tissue dissociation protocols, and functional stem cell assays has hindered the identification of presumptive stem cells within the human skeleton [98–102]. Recently, a research group succeeded in isolating SSC from the growth plate of a 17-week-old human fetal femur [103]. Moreover, SSCs have been reported to induce endochondral ossification when transplanted under the renal capsule of immunodeficient mice [95,96,103].

Notably, SSCs have also been discovered in the human mandible. Recent studies have demonstrated that SSCs isolated from adult mandibles possess regenerative capacity when combined with gelatin-based scaffolds, resulting in successful bone regeneration in a rat mandibular defect model [104]. These findings emphasize the promising potential of SSCs in improving and enhancing bone regeneration therapies, especially for challenging anatomical areas like the mandible (Figure 8).

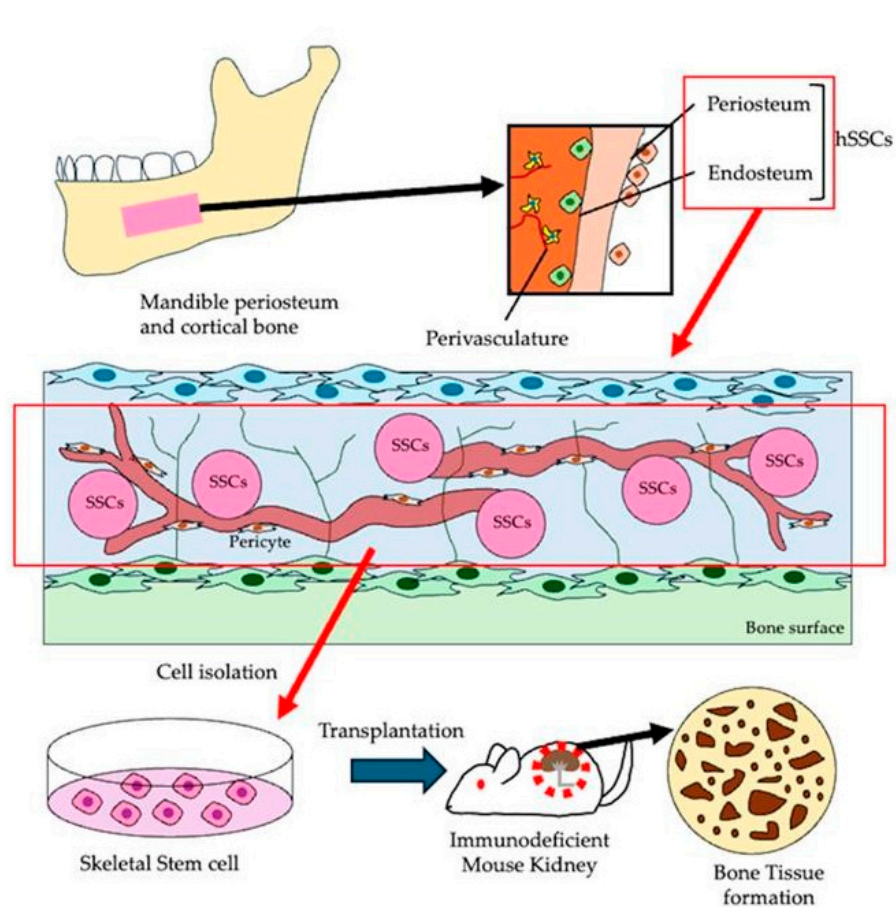

Fig. 8 Skeletal stem cell served as a bone forming cells

Skeletal stem cells (SSCs) primarily derived from the periosteum and endosteum, possess significant regenerative potential, as well as the self-renewal and differentiation abilities required for bone regeneration therapies. These cells can be isolated from the mandibular periosteum and utilized for bone regeneration.

In a recent study [105], human immature alveolar bone osteoblast-like cells (HAOB) were successfully isolated from the jawbone during wisdom tooth extraction. Using a unique enzymatic digestion method, these cells can be isolated, cultured and used for regeneration purposes. Their bone-forming potential has been observed in an autologous transplantation model [105].

Previous studies have also demonstrated the effectiveness of vertical bone formation using mouse calvaria-derived immature osteoblast-like cells (MCOB), which were isolated and cultured from the mouse calvaria bone using a method similar to HAOB. When combined with a polylactic acid scaffold and after autologous transplantation into a mouse jawbone defect model, these cells successfully regenerated bone with a strength comparable to that of natural bone [103].

Many current cell transplantation treatments for bone regeneration face challenges due to the limited osteogenic potential of the transplanted cells. A promising solution to these problems is jawbone-derived skeletal stem cells (SSCs) with high osteogenic potential. However, further advancements in bone tissue engineering are necessary to effectively integrate osteogenic cells, such as SSCs or HAOB, with suitable scaffolding materials. Additionally, the establishment of a reliable grafting technique for SSCs could facilitate their combination with three-dimensional bone substitute materials. This approach holds great potential for enhancing early healing in apical periodontitis with large bone defects (Figure 9).



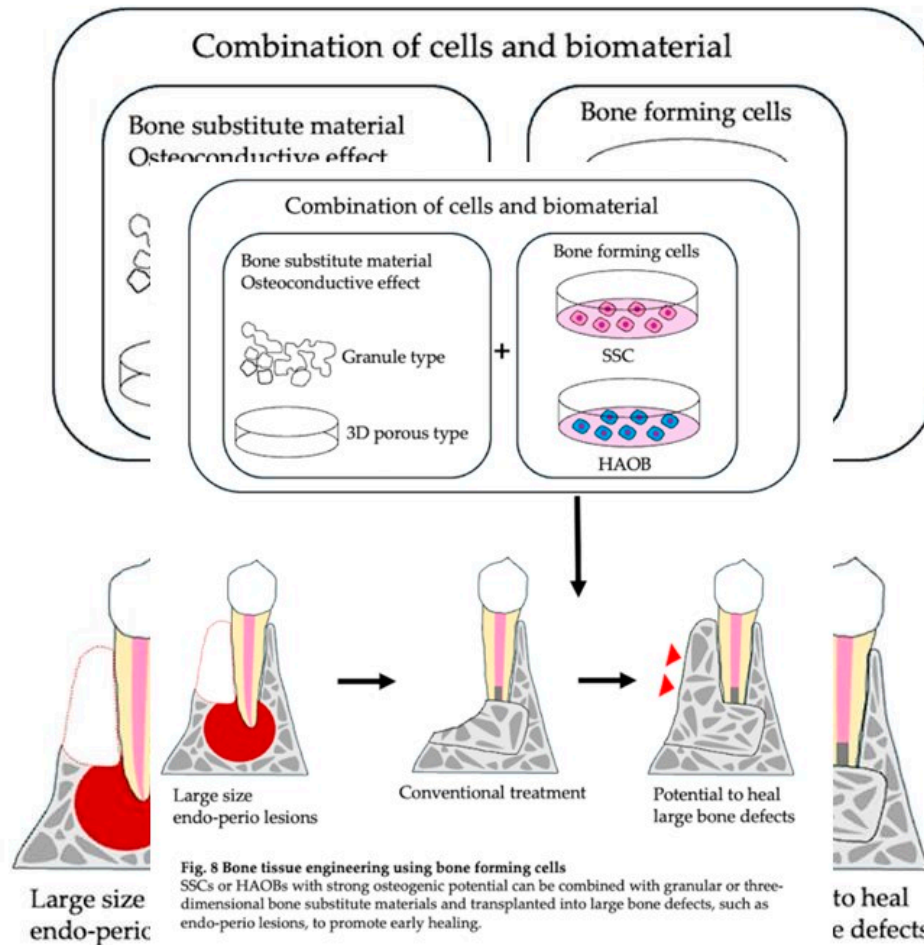

6. Conclusions

The cell-based and cell-homing approach to pulp regeneration shows promising potential for the future of dental treatment of immature and mature teeth through the strategic combination of stem cells, biomaterials, and growth factors. Clinical studies have demonstrated the successful application of various stem cell sources, including SHEDs, bone marrow-derived mesenchymal stromal cells, and dental pulp stem cells, in promoting vascularization, root maturation, and nerve regeneration. Moreover, the use of biomaterials such as PRP, PRF, atelocollagen sponges and collagen membranes has proven effective in creating a supportive environment for tissue regeneration. However, future improvements should focus on enhancing stem cell isolation and expansion techniques and designing biocompatible and biodegradable scaffolds suitable for pulp regeneration.

The development of endodontic regeneration therapy to restore dental pulp and bone has the potential to reduce the systemic health risks associated with chronic dental infections such as AP. This approach is particularly beneficial for patients with systemic diseases such as diabetes, autoimmune diseases, and cardiovascular disease, as it addresses both local and systemic complications. By prioritizing the development of endodontic regeneration strategies, clinicians can more effectively address both local and systemic health issues. Ongoing research and refinement of

techniques will be critical to establishing biologically integrated, functional treatments as the cornerstone of future dentistry.

Refractory cases of apical periodontitis are often accompanied by large bone defects. Although bone grafting materials with a porous three-dimensional structure, mainly consisting of collagen and ceramic materials, have been developed, the treatment of large bone defects that require vertical bone formation without support from the surrounding bone remains a major challenge. To address this problem, the ability of these materials to regenerate bones must be improved beyond their inherent properties.

One of the major hurdles in bone tissue engineering using materials and cells has been the inability to demonstrate a clear superiority in the bone-forming ability of transplanted cells. To overcome this, techniques need to be developed for the clinical application of skeletal stem cells (SSCs) that have an intrinsic ability to form bone-forming ability. By combining SSCs with bone fillers that have a three-dimensional structure, it may become possible to treat large bone defects and manage apical periodontitis with a high degree of predictability.

The regeneration of large bone defects has long been a critical challenge in dentistry. Successfully addressing this issue through advanced bone tissue engineering could significantly improve a patient's quality of life and contribute to extending healthy life expectancy. As a first step, our focus is on developing bone regeneration techniques for three-wall defects with supporting bone. Once this goal is achieved, we aim to extend our efforts to horizontal bone defects without surrounding bone support.

Author Contributions: Conceptualization, M.S.K, Y.K, and M.S.; Investigation, M.S.K, F.T, T.N, and M.S.; Data curation, M.N and F.H.; Writing original draft preparation, M.S.K, Y.K, Y.Y, T.T, and M.S.; Review and editing, M.S.K, Y.K, N.S, and M.S. All authors have read and agreed to the published version of the manuscript.

Funding: This research received no external funding

Institutional Review Board Statement: Not applicable

Informed Consent Statement: Not applicable

Data Availability Statement: Data sharing is not applicable to this article.

Conflicts of Interest: The authors declare no conflict of interest.

References

1. Tjäderhane, L.; Carrilho, M.R.; Breschi, L.; Tay, F.R.; Pashley, D.H. Dentin basic structure and composition—an overview. *Endo Topics*. **2009**, *20*, 3-29.
2. Yu, C. and P.V. Abbott. An overview of the dental pulp: its functions and responses to injury. *Aust. Dent. J.* **2007**, *52*, S4-S6.
3. Park, S.H.; Ye, L.; Love, R.M.; Farges, J.C.; Yumoto, H. Inflammation of the Dental Pulp. *Mediators Inflamm.* **2015**, *2015*, 980196.
4. Bjørndal, L. Dentin and pulp reactions to caries and operative treatment: biological variables affecting treatment outcome. *Endo Topics*. **2002**, *2*, 10-23.
5. Abbott, P. and C. Yu. A clinical classification of the status of the pulp and the root canal system. *Aust. Dent. J.* **2007**, *52*, S17-S31.
6. Sabeti, M.; Tayeedy, H.; Kurtzman, G.; Abbas, F.M.; Ardakani, M.T. Histopathological investigation of dental pulp reactions related to periodontitis. *Eur. Endod. J.* **2021**, *6*, 164.
7. Buonavoglia, A.; Latronico, F.; Pirani, C.; Greco, M.F.; Corrente, M.; Prati, C. Symptomatic and asymptomatic apical periodontitis associated with red complex bacteria: clinical and microbiological evaluation. *Odontology* **2013**, *101*, 84-88.
8. Nair, P. On the causes of persistent apical periodontitis: a review. *Int Endod J.* **2006**, *39*, 249-281.
9. Ardila, C.M. and A.M. Vivares-Builes. Clinical Efficacy of Treatment of Endodontic-Periodontal Lesions: A Systematic Scoping Review of Experimental Studies. *Int. J. Environ. Res. Public Health*. **2022**, *19*, 13649.

10. Herrera, D.; B. Retamal-Valdes; B. Alonso; and M. Feres. Acute periodontal lesions (periodontal abscesses and necrotizing periodontal diseases) and endo-periodontal lesions. *J. Clin. Periodontol.* **2018**, *45*, S78-S94.
11. Friedman, S. and C. Mor. The success of endodontic therapy—healing and functionality. *J Calif Dent Assoc.* **2004**, *32*, 493-503.
12. Imura, N.; E.T. Pinheiro; B.P. Gomes; A.A. Zaia; C.C. Ferraz; and F.J. Souza-Filho. The outcome of endodontic treatment: a retrospective study of 2000 cases performed by a specialist. *J. Endod.* **2007**, *33*, 1278-1282.
13. Kamboozia, A. and A. Punnia-Moorthy. The fate of teeth in mandibular fracture lines: A clinical and radiographic follow-up study. *Int. J. Oral Maxillofac. Surg.* **1993**, *22*, 97-101.
14. Ye, L.; L. Cao; W. Song; C. Yang; Q. Tang; and Z. Yuan. Interaction between apical periodontitis and systemic disease. *Int. J. Mol. Med.* **2023**, *52*, 1-19.
15. Sabeti, M.; D. Ghobrial; M. Zanjir; B.R. da Costa; Y. Young; and A. Azarpazhooh. Treatment outcomes of regenerative endodontic therapy in immature permanent teeth with pulpal necrosis: A systematic review and network meta-analysis. *Int Endod J.* **2024**, *57*, 238-255.
16. Yan, H.; G. De Deus; I.M. Kristoffersen; E. Wiig; J.E. Reseland; G.F. Johnsen; E.J. Silva; and H.J. Haugen. Regenerative endodontics by cell homing: a review of recent clinical trials. *J. Endod.* **2023**, *49*, 4-17.
17. Xie, Z.; Z. Shen; P. Zhan; J. Yang; Q. Huang; S. Huang; L. Chen; and Z. Lin. Functional dental pulp regeneration: basic research and clinical translation. *Int. J. Mol. Sci.* **2021**, *22*, 8991.
18. AlJasser, R.; S. Bukhary; M. AlSarhan; D. Alotaibi; S. AlOraini; and S.R. Habib. Regenerative therapy modality for treatment of true combined endodontic-periodontal lesions: a randomized controlled clinical trial. *Int. J. Environ. Res. Public Health.* **2021**, *18*, 6220.
19. Aguilar, P. and P. Linsuwanont. Vital pulp therapy in vital permanent teeth with cariously exposed pulp: a systematic review. *J. Endod.* **2011**, *37*, 581-587.
20. Witherspoon, D.E. Vital pulp therapy with new materials: new directions and treatment perspectives—permanent teeth. *Pediatr. Dent.* **2008**, *30*, 220-224.
21. Murray, P.E.; F. Garcia-Godoy; and K.M. Hargreaves. Regenerative endodontics: a review of current status and a call for action. *J. Endod.* **2007**, *33*, 377-390.
22. by.; E.S.o.E.d.; H. Duncan; K. Galler; P. Tomson; S. Simon; I. El-Karim; R. Kundzina; G. Krastl; T. Dammaschke; and H. Fransson. European Society of Endodontology position statement: Management of deep caries and the exposed pulp. *Int Endod J.* **2019**, *52*, 923-934.
23. AAE Position Statement on Vital Pulp Therapy. *J Endod.* **2021**, *47*, 1340-1344.
24. Holiel, A.A.; E.M. Mahmoud; W.M. Abdel-Fattah; and K.Y. Kawana. Histological evaluation of the regenerative potential of a novel treated dentin matrix hydrogel in direct pulp capping. *Clin. Oral Investig.* **2021**, *25*, 2101-2112.
25. Santos, J.M.; J.F. Pereira; A. Marques; D.B. Sequeira; and S. Friedman. Vital pulp therapy in permanent mature posterior teeth with symptomatic irreversible pulpitis: a systematic review of treatment outcomes. *Medicina.* **2021**, *57*, 573.
26. Taha, N.A.; A.M. Abuzaid; and Y.S. Khader. A randomized controlled clinical trial of pulpotomy versus root canal therapy in mature teeth with irreversible pulpitis: Outcome, quality of life, and patients' satisfaction. *J. Endod.* **2023**, *49*, 624-631. e2.
27. Parirokh, M. and M. Torabinejad. Mineral trioxide aggregate: a comprehensive literature review—part I: chemical, physical, and antibacterial properties. *J. Endod.* **2010**, *36*, 16-27.
28. Torabinejad, M. and M. Parirokh. Mineral trioxide aggregate: a comprehensive literature review—part II: leakage and biocompatibility investigations. *J. Endod.* **2010**, *36*, 190-202.
29. Kim, S.; M. Malek; A. Sigurdsson; L. Lin; and B. Kahler. Regenerative endodontics: a comprehensive review. *Int Endod J.* **2018**, *51*, 1367-1388.
30. Yan, H.; G. De Deus; I.M. Kristoffersen; E. Wiig; J.E. Reseland; G.F. Johnsen; E. Silva; and H.J. Haugen. Regenerative Endodontics by Cell Homing: A Review of Recent Clinical trials. *J Endod* **2023**, *49*, 4-17.
31. Iwaya, S.i.; M. Ikawa; and M. Kubota. Revascularization of an immature permanent tooth with apical periodontitis and sinus tract. *Dental traumatol.* **2001**, *17*, 185-187.

32. Banchs, F. and M. Trope. Revascularization of immature permanent teeth with apical periodontitis: new treatment protocol? *J. Endod.* **2004**, 30, 196-200.
33. Huang, G.T.-J.; W. Sonoyama; Y. Liu; H. Liu; S. Wang; and S. Shi. The hidden treasure in apical papilla: the potential role in pulp/dentin regeneration and bioroot engineering. *J. Endod.* **2008**, 34, 645-651.
34. Lin, L.; D. Ricucci; and G.J. Huang. Regeneration of the dentine-pulp complex with revitalization/revascularization therapy: challenges and hopes. *Int Endod J.* **2014**, 47, 713-724.
35. Diogenes, A.; N.B. Ruparel; Y. Shiloah; and K.M. Hargreaves. Regenerative endodontics: a way forward. *J Am Dent Assoc.* **2016**, 147, 372-380.
36. Dohan Ehrenfest, D.M.; M. Del Corso; A. Diss; J. Mouhyi; and J.B. Charrier. Three-dimensional architecture and cell composition of a Choukroun's platelet-rich fibrin clot and membrane. *J. Periodontol.* **2010**, 81, 546-555.
37. Ehrenfest, D.M.D.; L. Rasmusson; and T. Albrektsson. Classification of platelet concentrates: from pure platelet-rich plasma (P-PRP) to leucocyte-and platelet-rich fibrin (L-PRF). *Trends Biotechnol.* **2009**, 27, 158-167.
38. Abo-Heikal, M.M.; J.M. El-Shafei; S.A. Shouman; and N.N. Roshdy. Evaluation of the efficacy of injectable platelet-rich fibrin versus platelet-rich plasma in the regeneration of traumatized necrotic immature maxillary anterior teeth: A randomized clinical trial. *Dent Traumatol* **2024**, 40, 61-75.
39. Jiang, X.; H. Liu; and C. Peng. Continued root development of immature permanent teeth after regenerative endodontics with or without a collagen membrane: A randomized, controlled clinical trial. *Int J Paediatr Dent.* **2022**, 32, 284-293.
40. Gomez-Sosa, J.F.; D. Diaz-Solano; O. Wittig; and J.E. Cardier. Dental pulp regeneration induced by allogenic mesenchymal stromal cell transplantation in a mature tooth: a case report. *J. Endod.* **2022**, 48, 736-740.
41. Li, J.; C. Parada; and Y. Chai. Cellular and molecular mechanisms of tooth root development. *Development* **2017**, 144, 374-384.
42. Manjunatha, B. and G. Kumar. Epithelial-mesenchymal interactions in odontogenesis: Part-2. *J. Oral Maxillofac. Pathol.* **2005**, 9, 55-58.
43. Thesleff, I. Epithelial-mesenchymal signalling regulating tooth morphogenesis. *J. Cell Sci.* **2003**, 116, 1647-1648.
44. Santosh, A.B.R. and T.J. Jones. The epithelial-mesenchymal interactions: insights into physiological and pathological aspects of oral tissues. *Oncology reviews* **2014**, 8.
45. Oshima, M.; M. Mizuno; A. Imamura; M. Ogawa; M. Yasukawa; H. Yamazaki; R. Morita; E. Ikeda; K. Nakao; and T. Takano-Yamamoto. Functional tooth regeneration using a bioengineered tooth unit as a mature organ replacement regenerative therapy. *PloS one* **2011**, 6, e21531.
46. Shi, X.; X. Hu; N. Jiang; and J. Mao. Regenerative endodontic therapy: From laboratory bench to clinical practice. *J Adv Res.* **2024**.
47. Siddiqui, Z.; A.M. Acevedo-Jake; A. Griffith; N. Kadinceme; K. Dabek; D. Hindi; K.K. Kim; Y. Kobayashi; E. Shimizu; and V. Kumar. Cells and material-based strategies for regenerative endodontics. *Bioact Mater.* **2022**, 14, 234-249.
48. Gronthos, S.; J. Brahimi; W. Li; L. Fisher; N. Cherman; A. Boyde; P. DenBesten; P.G. Robey; and S. Shi. Stem cell properties of human dental pulp stem cells. *J. Dent. Res.* **2002**, 81, 531-535.
49. Masuki, H.; T. Okudera; T. Watanebe; M. Suzuki; K. Nishiyama; H. Okudera; K. Nakata; K. Uematsu; C.-Y. Su; and T. Kawase. Growth factor and pro-inflammatory cytokine contents in platelet-rich plasma (PRP), plasma rich in growth factors (PRGF), advanced platelet-rich fibrin (A-PRF), and concentrated growth factors (CGF). *Int. J. Implant Dent.* **2016**, 2, 1-6.
50. Xuan, K.; B. Li; H. Guo; W. Sun; X. Kou; X. He; Y. Zhang; J. Sun; A. Liu; and L. Liao. Deciduous autologous tooth stem cells regenerate dental pulp after implantation into injured teeth. *Sci. Transl. Med.* **2018**, 10, eaaf3227.
51. Gomez-Sosa, J.F.; J.E. Cardier; O. Wittig; D. Diaz-Solano; E. Lara; K. Duque; and G. Ramos-Gonzalez. Allogeneic Bone Marrow Mesenchymal Stromal Cell Transplantation Induces Dentin Pulp Complex-like Formation in Immature Teeth with Pulp Necrosis and Apical Periodontitis. *J Endod* **2024**, 50, 483-492.

52. Nakashima, M.; K. Iohara; M. Murakami; H. Nakamura; Y. Sato; Y. Arijji; and K. Matsushita. Pulp regeneration by transplantation of dental pulp stem cells in pulpitis: a pilot clinical study. *Stem Cell Res Ther.* **2017**, 8, 61.
53. Brizuela, C.; G. Meza; D. Urrejola; M.A. Quezada; G. Concha; V. Ramirez; I. Angelopoulos; M.I. Cadiz; R. Tapia-Limonchi; and M. Khoury. Cell-Based Regenerative Endodontics for Treatment of Periapical Lesions: A Randomized, Controlled Phase I/II Clinical Trial. *J Dent Res* **2020**, 99, 523-529.
54. Kim, U.; S. Kim; S.M. Choi; M.K. Kang; I. Chang; and E. Kim. Regenerative endodontic procedures with minced pulp tissue graft in mature permanent teeth: a clinical study. *J. Endod.* **2025**, 51, 43-53. e2.
55. Wince, C.; C.T. Kassa; J. Insper; D. Amzallag; W. Consonlandich; A.C.A. Tortamano; F.D. Magalhães; V. Lestido; C. Pavani; and R.A. Prates. Antimicrobial photodynamic therapy effects mediated by methylene blue in surfactant medium as an adjuvant treatment of teeth with apical periodontitis and presence of fistula—Protocol for randomized, controlled, double-blind clinical trial. *PloS one* **2024**, 19, e0315169.
56. Halboub, E.; A. Al-Maswary; M. Mashyakh; G. Al-Qadhi; S.A. Al-Maweri; R. Ba-Hattab; and S. Abdulrab. The Potential Association Between Inflammatory Bowel Diseases and Apical Periodontitis: A Systematic Review and Meta-Analysis. **2023**.
57. Wu, H.; D. Zheng; L. Zhou; Q. Wang; T. Wang; and S. Liang. Genetic association between immune-mediated inflammatory diseases and peripheral artery disease: A Mendelian Randomization Study. *Sci. Rep.* **2025**, 15, 3891.
58. Petty, L.E.; R. Silva; L.C. de Souza; A.R. Vieira; D.M. Shaw; J.E. Below; and A. Letra. Genome-wide association study identifies novel risk loci for apical periodontitis. *J. Endod.* **2023**, 49, 1276-1288.
59. Hsu, Y.-H.; T. Niu; H.A. Terwedow; X. Xu; Y. Feng; Z. Li; J.D. Brain; C.J. Rosen; N. Laird; and X. Xu. Variation in genes involved in the RANKL/RANK/OPG bone remodeling pathway are associated with bone mineral density at different skeletal sites in men. *Human genetics* **2006**, 118, 568-577.
60. Küchler, E.C.; N.D. Hannegraf; R.M. Lara; C.L.B. Reis; D.S.B. de Oliveira; J.F. Mazzi-Chaves; K.M.R. Andrades; L.F. de Lima; A.G. Salles; and L.A.A. Antunes. Investigation of genetic polymorphisms in BMP2, BMP4, SMAD6, and RUNX2 and persistent apical periodontitis. *J. Endod.* **2021**, 47, 278-285.
61. Setzer, F.C.; S.B. Shah; M.R. Kohli; B. Karabucak; and S. Kim. Outcome of endodontic surgery: a meta-analysis of the literature—part 1: comparison of traditional root-end surgery and endodontic microsurgery. *J. Endod.* **2010**, 36, 1757-1765.
62. Tsesis, I.; E. Rosen; S. Taschieri; Y.T. Strauss; V. Ceresoli; and M. Del Fabbro. Outcomes of surgical endodontic treatment performed by a modern technique: an updated meta-analysis of the literature. *J. Endod.* **2013**, 39, 332-339.
63. Von Arx, T.; M. Peñarrocha; and S. Jensen. Endodontic surgery prognostic factors. *J. Endod* **2010**, 36, 957-973.
64. Shinbori, N.; A.M. Grama; Y. Patel; K. Woodmansey; and J. He. Clinical outcome of endodontic microsurgery that uses EndoSequence BC root repair material as the root-end filling material. *J. Endod.* **2015**, 41, 607-612.
65. Skoglund, A. and G. Persson. A follow-up study of apicoectomized teeth with total loss of the buccal bone plate. *Oral Maxillofac. Pathol.* **1985**, 59, 78-81.
66. Taschieri, S.; S. Corbella; I. Tsesis; M. Bortolin; and M. Del Fabbro. Effect of guided tissue regeneration on the outcome of surgical endodontic treatment of through-and-through lesions: a retrospective study at 4-year follow-up. *Oral Maxillofac Surg.* **2011**, 15, 153-159.
67. Dhamija, R.; S. Tewari; P. Sangwan; J. Duhan; and S. Mittal. Erratum to Impact of Platelet-rich Plasma in the Healing of Through-and-through Periapical Lesions Using 2-dimensional and 3-dimensional Evaluation: A Randomized Controlled Trial [J Endod (2020) 1167-1184]. *J. Endod.* **2021**, 47, 336-338.
68. Rodella, L.F.; G. Favero; R. Boninsegna; B. Buffoli; M. Labanca; G. Scari; L. Sacco; T. Batani; and R. Rezzani. Growth factors, CD34 positive cells, and fibrin network analysis in concentrated growth factors fraction. *Microsc Res Tech.* **2011**, 74, 772-777.
69. Sureshbabu, N.M.; A. Ranganath; and B. Jacob. Concentrated growth factor—surgical management of large periapical lesion using a novel platelet concentrate in combination with bone graft. *Ann. Maxillofac. Surg.* **2020**, 10, 246-250.

70. Malli Sureshbabu, N.; K. Selvarasu; J.K. V; M. Nandakumar; and D. Selvam. Concentrated growth factors as an ingenious biomaterial in regeneration of bony defects after periapical surgery: a report of two cases. *Case rep. dent.* **2019**, 2019, 7046203.
71. Yahata, Y.; K. Handa; N. Ohkura; M. Okamoto; J. Ohshima; S. Itoh; N. Kawashima; T. Tanaka; N. Sato; and Y. Noiri. Autologous concentrated growth factor mediated accelerated bone healing in root-end microsurgery: A multicenter randomized clinical trial. *Regen. Ther.* **2023**, 24, 377-384.
72. Bashutski, J.D. and H.-L. Wang. Periodontal and endodontic regeneration. *J. Endod.* **2009**, 35, 321-328.
73. Laurencin, C.; Y. Khan; and S.F. El-Amin. Bone graft substitutes. *Expert Rev. Med. Devices.* **2006**, 3, 49-57.
74. Vaishnavi, C.; B. Mohan; and L.L. Narayanan. Treatment of endodontically induced periapical lesions using hydroxyapatite, platelet-rich plasma, and a combination of both: An: in vivo: study. *J. Conserv. Dent.* **2011**, 14, 140-146.
75. Kurmanalina, M.A.; R.M. Uraz; A. Skagers; J. Locs; A.A. Taganiyazova; and A.E. Omargali. Radiological evaluation of endodontic treatment of chronic apical periodontitis using biphasic calcium phosphate biomaterial. *Eurasian J Anal Chem.* **2018**.
76. Hulbert, S.; F. Young; R. Mathews; J. Klawitter; C. Talbert; and F. Stelling. Potential of ceramic materials as permanently implantable skeletal prostheses. *J. Biomed. Mater. Res.* **1970**, 4, 433-456.
77. Jarcho, M. Biomaterial aspects of calcium phosphates: properties and applications. *Dent. Clin. N. Am.* **1986**, 30, 25-47.
78. Bohner, M.; B.L.G. Santoni; and N. Döbelin. β -tricalcium phosphate for bone substitution: Synthesis and properties. *Acta biomaterialia*, **2020**, 113, 23-41.
79. Kokubo, T.; H.-M. Kim; and M. Kawashita. Novel bioactive materials with different mechanical properties. *Biomaterials* **2003**, 24, 2161-2175.
80. Mukherji, A. and S.K. Rath. Calcium sulfate in periodontics: A time tested versatile alloplast. *J. sci. soc.* **2016**, 43, 18-23.
81. Sukumar, S.; I. Drízhal; V. Paulusová; and J. Bukac. Surgical treatment of periodontal intrabony defects with calcium sulphate in combination with beta-tricalcium phosphate: clinical observations two years post-surgery. *Acta Medica (Hradec Kralove)* **2011**, 54, 13-20.
82. Sasaki, T.; K. Niizuma; A. Kanoke; K. Matsui; S. Ogita; S. Rashad; T. Kawai; M. Watanabe; H. Endo; and T. Takahashi. Octacalcium phosphate collagen composite (OCP/Col) enhance bone regeneration in a rat model of skull defect with dural defect. *Heliyon* **2020**, 6.
83. Miura, K.i.; Y. Sumita; F. Kajii; H. Tanaka; S. Kamakura; and I. Asahina. First clinical application of octacalcium phosphate collagen composite on bone regeneration in maxillary sinus floor augmentation: A prospective, single-arm, open-label clinical trial. *J. Biomed. Mater. Res.* **2020**, 108, 243-252.
84. Yamaki, D.; S. Fukuba; M. Okada; S. Takeuchi; S. Hoshi; T. Matsuura; and T. Iwata. Octacalcium phosphate collagen composite for periodontal regeneration in a canine one-wall intrabony defect. *J. Periodontal Res.* **2024**.
85. Kaida, N.; S. Matsunaga; C. Tachiki; Y. Otsu; K. Sugahara; N. Kasahara; S. Abe; A. Katakura; H. Yamamoto; and Y. Nishii. Ridge preservation using octacalcium phosphate collagen to induce new bone containing a vascular network of mainly Type H vessels. *Sci. Rep.* **2024**, 14, 25335.
86. Kibe, T.; A. Maeda-Iino; T. Takahashi; S. Kamakura; O. Suzuki; and N. Nakamura. A follow-up study on the clinical outcomes of alveolar reconstruction using octacalcium phosphate granules and atelocollagen complex. *Oral Maxillofac Surg.* **2021**, 79, 2462-2471.
87. Tsuchiya, A.; S. Sotome; Y. Asou; M. Kikuchi; Y. Koyama; T. Ogawa; J. Tanaka; and K. Shinomiya. Effects of pore size and implant volume of porous hydroxyapatite/collagen (HAp/Col) on bone formation in a rabbit bone defect model. *J. Med Dent. Sci* **2008**, 55, 91-99.
88. Maehara, H.; S. Sotome; T. Yoshii; I. Torigoe; Y. Kawasaki; Y. Sugata; M. Yuasa; M. Hirano; N. Mochizuki; and M. Kikuchi. Repair of large osteochondral defects in rabbits using porous hydroxyapatite/collagen (HAp/Col) and fibroblast growth factor-2 (FGF-2). *J. Orthop. Res.* **2010**, 28, 677-686.
89. Sato, T.; Y. Shirosaki; S. Oshima; K. Tsuru; Y. Koyama; M. Aizawa; and M. Kikuchi. Initial bone tissue reactions of hydroxyapatite/collagen - (3-glycidoxypopyl) trimethoxysilane injectable bone paste. *J. Biomed. Mater. Res.* **2024**, 112, e35451.

90. Kikuchi, M.; S. Itoh; S. Ichinose; K. Shinomiya; and J. Tanaka. Self-organization mechanism in a bone-like hydroxyapatite/collagen nanocomposite synthesized in vitro and its biological reaction in vivo. *Biomaterials* **2001**, 22, 1705-1711.
91. Nepola, J.C.; E.B. Petersen; N. DeVries-Watson; N. Grosland; and D.C. Fredericks. Electrospun PLGA and β -TCP (Rebossis-85) in a Lapine posterolateral fusion model. *Iowa orthop. j.* **2019**, 39, 9.
92. Noguchi, T.; H. Kitaura; A. Marahleh; A.Z. Agista; Y. Ohsaki; H. Shirakawa; and I. Mizoguchi. Fermented Rice Bran Supplementation Inhibits LPS-Induced Osteoclast Formation and Bone Resorption in Mice. *Nutrients* **2023**, 15, 3044.
93. Sato, N.; K. Handa; V.S. Venkataiah; T. Hasegawa; M.M. Njuguna; Y. Yahata; and M. Saito. Comparison of the vertical bone defect healing abilities of carbonate apatite, β -tricalcium phosphate, hydroxyapatite and bovine-derived heterogeneous bone. *Dent. Mater. J.* **2020**, 39, 309-318.
94. YildirimM, S. Maxillary sinus augmentation using xenogenic bone substitute material Bio-Oss in combination with venous blood. *Clin Oral Impl Res.* **2000**, 11, 217-229.
95. Artzi, Z.; H. Tal; and D. Dayan. Porous bovine bone mineral in healing of human extraction sockets: 2. Histochemical observations at 9 months. *J. Periodontol.* **2001**, 72, 152-159.
96. Merckx, M.; J. Maltha; and P. Stoelinga. Assessment of the value of anorganic bone additives in sinus floor augmentation: a review of clinical reports. *Int. J. Oral Maxillofac. Surg.* **2003**, 32, 1-6.
97. Schlegel, K.A.; G. Fichtner; S. Schultze-Mosgau; and J. Wiltfang. Histologic findings in sinus augmentation with autogenous bone chips versus a bovine bone substitute. *Int J Oral Maxillofac Implants.* **2003**, 18.
98. Chan, C.K.F.; G.S. Gulati; R. Sinha; J.V. Tompkins; M. Lopez; A.C. Carter; R.C. Ransom; A. Reinisch; T. Wearda; M. Murphy; R.E. Brewer; L.S. Koepke; O. Marecic; A. Manjunath; E.Y. Seo; T. Leavitt; W.-J. Lu; A. Nguyen; S.D. Conley; A. Salhotra; T.H. Ambrosi; M.R. Borrelli; T. Siebel; K. Chan; K. Schallmoser; J. Seita; D. Sahoo; H. Goodnough; J. Bishop; M. Gardner; R. Majeti; D.C. Wan; S. Goodman; I.L. Weissman; H.Y. Chang; and M.T. Longaker. Identification of the Human Skeletal Stem Cell. *Cell.* **2018**, 175, 43-56.e21.
99. Marecic, O.; R. Tevlin; A. McArdle; E.Y. Seo; T. Wearda; C. Duldulao; G.G. Walmsley; A. Nguyen; I.L. Weissman; and C.K. Chan. Identification and characterization of an injury-induced skeletal progenitor. *Proc Natl Acad Sci U S A.* **2015**, 112, 9920-9925.
100. Méndez-Ferrer, S.; T.V. Michurina; F. Ferraro; A.R. Mazloom; B.D. MacArthur; S.A. Lira; D.T. Scadden; A. Ma'ayan; G.N. Enikolopov; and P.S. Frenette. Mesenchymal and haematopoietic stem cells form a unique bone marrow niche. *nature* **2010**, 466, 829-834.
101. Worthley, D.L.; M. Churchill; J.T. Compton; Y. Tailor; M. Rao; Y. Si; D. Levin; M.G. Schwartz; A. Uygur; and Y. Hayakawa. Gremlin 1 identifies a skeletal stem cell with bone, cartilage, and reticular stromal potential. *Cell* **2015**, 160, 269-284.
102. Zhou, B.O.; R. Yue; M.M. Murphy; J.G. Peyer; and S.J. Morrison. Leptin-receptor-expressing mesenchymal stromal cells represent the main source of bone formed by adult bone marrow. *Cell stem cell.* **2014**, 15, 154-168.
103. Chan, C.K.; E.Y. Seo; J.Y. Chen; D. Lo; A. McArdle; R. Sinha; R. Tevlin; J. Seita; J. Vincent-Tompkins; and T. Wearda. Identification and specification of the mouse skeletal stem cell. *Cell* **2015**, 160, 285-298.
104. Wang, Z.; K. Wang; Y. Yu; J. Fu; S. Zhang; M. Li; J. Yang; X. Zhang; X. Liu; and F. Lv. Identification of human cranio-maxillofacial skeletal stem cells for mandibular development. *Science Advances* **2025**, 11, eado7852.
105. Suzuki, S.; V.S. Venkataiah; Y. Yahata; A. Kitagawa; M. Inagaki; M.M. Njuguna; R. Nozawa; Y. Kakiuchi; M. Nakano; and K. Handa. Correction of large jawbone defect in the mouse using immature osteoblast-like cells and a 3D polylactic acid scaffold. *PNAS nexus.* **2022**, 1, pgac151.

Disclaimer/Publisher's Note: The statements, opinions and data contained in all publications are solely those of the individual author(s) and contributor(s) and not of MDPI and/or the editor(s). MDPI and/or the editor(s) disclaim responsibility for any injury to people or property resulting from any ideas, methods, instructions or products referred to in the content.